

THE
SURGICAL CLINICS
OF
NORTH AMERICA

DECEMBER, 1930
VOLUME 10—NUMBER 6

PHILADELPHIA NUMBER

INDEX NUMBER

PUBLISHED BI MONTHLY
W. B. SAUNDERS COMPANY
PHILADELPHIA AND LONDON

Copyright, 1930, W. B. SAUNDERS COMPANY. ALL RIGHTS RESERVED.
Published bi-monthly (six numbers a year), by W. B. SAUNDERS COMPANY, 1916 Washington
Square, Philadelphia. Price per year, \$15.00.

Entered as second-class matter January 6, 1917, at the Post Office at Philadelphia,
Pennsylvania, under the Act of March 3, 1879.

PRINTED IN U. S. A.

A New Note in Surgical Literature

GRAHAM'S SURGICAL DIAGNOSIS



the great surgical advances which have been made—the great advances now in the making—all become vastly more valuable, practical, and understandable to the physician who has at hand Graham's Surgical Diagnosis. This work strikes a new and happy note in surgical literature, because it gives you, for the first time, a cross-section of America's surgical judgment.

Dr. Evarts A. Graham, an authority conscious of just what diagnostic problems come to the surgeon, has brought

the best in the field of surgical diagnosis—orthopedics, peripheral nerves, and so on, each specialty covered by an authority equally well qualified.

inestimable assistance in planning operations, the surgeon decide on the wisdom or necessity of operation.

There are 1281 illustrations in the work—wash-drawings, line-drawings, photographs, x-rays, frozen sections, etc.

By 42 American Authors. Edited by EVARTS A. GRAHAM, A. B., M. D., Bushy Professor of Surgery, School of Medicine, Washington University, St. Louis. Three octavo volumes totalling 2834 pages, with 1281 illustrations. Per set Cloth, \$85.00 net. Separate Index 1 volume \$1.00.

Published by W. B. SAUNDERS COMPANY

THE
SURGICAL CLINICS
OF
NORTH AMERICA

DECEMBER, 1930

VOLUME 10—NUMBER 6

PHILADELPHIA NUMBER

INDEX NUMBER

PHILADELPHIA AND LONDON
W. B. SAUNDERS COMPANY

COPYRIGHT 1930 W. B. SAUNDERS COMPANY. ALL RIGHTS RESERVED.
PUBLISHED BI-MONTHLY (SIX NUMBERS A YEAR) BY W. B. SAUNDERS COMPANY, WEST WASHINGTON
SQUARE, PHILADELPHIA.

MADE IN U. S. A.

CONTRIBUTORS TO THIS NUMBER

W. WAYNE BABCOCK, M.D. Professor of Surgery and Clinical Surgery Temple University Surgeon to Temple University Hospital.

JOHN BERTON CARNETT, M.D. Professor of Surgery Graduate School of Medicine University of Pennsylvania.

EDWARD T. CROSSAN, M.D. Associate Surgeon Episcopal Hospital Assistant Surgeon Orthopedic Hospital Instructor in Surgery University of Pennsylvania.

LAWRENCE CURTIS, D.D.S., M.D. Assistant Professor of Maxillo-Facial Surgery University of Pennsylvania.

JOHN E. DEAVER, M.D. Surgeon in Charge Lankenau Hospital.

ELDRIDGE L. ELIASON, M.D. Surgeon University of Pennsylvania Philadelphia General Hospital Mt. Sinai and Delaware County Hospitals Professor of Clinical Surgery University of Pennsylvania School of Medicine and University of Pennsylvania Graduate School.

TEMILF FAY, M.D. Professor of Neurosurgery Temple University School of Medicine Neurosurgeon to the Episcopal Jewish Orthopedic and Philadelphia General Hospitals.

L. KRADER FFRUGUSON, M.D. Assistant Surgeon Hospital of the University of Pennsylvania and Philadelphia General Hospital.

ROBERT H. IVY, M.D., D.D.S. Professor of Maxillo-Facial Surgery University of Pennsylvania Plastic Surgeon Graduate Hospital Consulting Plastic Surgeon Children's Hospital.

CHIVALIER JACKSON, M.D., F.A.C.S. Professor of Bronchoscopy and Esophagoscopy Temple University Bronchoscopy to the Temple University Hospital.

EDWARD J. KLOPP, M.D. Assistant Professor of Surgery Jefferson Medical College Assistant Surgeon Jefferson Hospital Surgeon and Chief of the Outpatient Clinical Pennsylvania Hospital Surgeon to the Delaware County Hospital and Memorial Hospital Roxborough.

JOHN W. KLOEP, M.D. Clinical Assistant in Surgery Episcopal Hospital Assistant Surgeon St. Christopher's Hospital for Children and Municipal Hospital.

GEORGE P. MULLER, M.D. Professor of Clinical Surgery University of Pennsylvania Surgeon to University and Medical Hospitals.

JOHN PAUL NORTH, M.D. Hunter Fellow in Surgery University of Pennsylvania Assistant Surgeon University Hospital.

ELIJAH P. PENDERGRASS, M.D. Assistant Roentgenologist Hospital of University of Pennsylvania Assistant Professor of Roentgenology University of Pennsylvania.

NORMAN S. ROTHSCHILD, M.D. Assistant Professor of Surgery Graduate School of Medicine University of Pennsylvania.

THOMAS J. RYAN, M.D. Surgeon Misericordia Hospital.

V. W. MURRAY WRIGHT, M.D. In Charge of Fracture Clinic of the Hospital of the University of Pennsylvania Assistant Surgeon Philadelphia General Hospital Instructor of Surgery University of Pennsylvania Medical School Assistant Surgeon Outpatient Department University of Pennsylvania and Mt. Sinai Hospital.

CONTENTS

Clinic of Dr. John B. Deaser, Lankenau Hospital		1245
A CLINICAL LECTURE ON CANCER OF THE RECTUM		1245
Bronchoscopy and General Surgical Clinic of Drs. Chevalier Jackson and W. Wayne Babcock, Temple University Hospital		
DISEASES OF THE ESOPHAGUS ONE-STAGE OPERATION WITH ESOPHAGOSCOPIC ASSISTANCE	1249	
CORONARY AIR EMBOLISM	1265	
KLEINERG TUMOR WITH MASSIVE HYPERPLASIA OF BREASTS	1271	
ACROIC HEPATOSIS CESSION OF BILARY FUNCTION OF THE LIVER FROM CHRONIC	1273	
.		
.	1279	
.	1283	
.	1287	
Clinic of Dr. John H. Johnson, Dr. Norman S. Rothschild, Associate Surgeon, Graduate Hospital, University of Pennsylvania		
OPEN SAFETY PIN IN FOETAL PORTION OF DILATED	1289	
CHRONIC EMPYEMA TREATED BY THE MELDFORD SPACE (KELLER) METHOD	1293	
CARCINOMA OF THE COLON TREATED BY THE MILESIE TECHNIC	1301	
Clinic of Dr. John Berton Carnett, Graduate Hospital, University of Pennsylvania		
SO-CALLED "SEBACOMIAL" BERNITIS	1309	
CHRONIC ANAL STRIKING AS A CAUSE OF CONSTIPATION	1319	
A CASE OF GYANDROIS PSYCHORETHMOPERIODISM	1325	
A CASE OF INTERCOSTAL NEURALGIA INITIATING AN ACUTE INTRA-ABDOMINAL CATARACT	1329	
Clinic of Drs. Eldridge L. Elliston and V. W. Murray Wright, University of Pennsylvania Hospital		
PATHOLOGIC FRACTURES	1335	
Clinic of Dr. George P. Muller, University of Pennsylvania Hospital		
SPREXECTOMY IN PATIENT PREVIOUSLY ANESTHETIZED	1337	
Clinic of Dr. Edward J. Klop, Service of Dr. John H. Gibbon, Jefferson and Pennsylvania Hospitals		
INTESTINAL TUMORS	1339	
Clinic of Drs. Robert H. Ivy and Lawrence Curtis, From the Hospital of the Graduate School of Medicine, University of Pennsylvania		
COMPLICATED FRACTURES OF THE MANDIBLE	1411	
Neurological Clinic of Dr. Temple Fay, Temple University Hospital		
THE MANAGEMENT OF TUMORS OF THE POSTERIOR FOAM BY THE TRANSTENTORIAL APPROACH	1427	
Clinic of Dr. Eugene P. Pendergrass, From the Department of Roentgenology Hospital of the University of Pennsylvania		
THE VALUE OF AND INDICATIONS FOR ENCEPHALOGRAPHY AND VENTRICULOGRAPHY WITH DEVELOPMENT OF THE TECHNIC	1461	
Clinic of Dr. Edward T. Crosson, Service of Dr. A. P. C. Ashhurst, Episcopal Hospital		
FRACTURES OF THE TARSAL SCAPHOID AND OF THE OS CALCIS	1477	
Clinic of Dr. Astley P. C. Ashhurst, Dr. John W. Klop (Clinical Assistant, Episcopal Hospital)		
THREE COMMON SURGICAL DISEASES OF THE RECTUM: HEMORRHOIDS, PROLAPSE OF THE RECTUM IN CHILDREN AND FISTULA IN ANO	1489	
Clinic of Dr. Thomas J. Ryan, Mimiordia Hospital		
ACUTE SUPPURATIVE OSTEOMYELITIS	1491	
Clinic of Drs. L. Kramer Ferguson and John Paul North, From the Surgical Service of Dr. E. J. Elsick Hospital of the University of Pennsylvania and Philadelphia General Hospital		
EXPERIENCES WITH THE USE OF SPINAL AND SPINAL ANESTHESIA FOR UPPER DOMINAL OPERATIONS A STUDY OF 150 CASES	1511	
INDEX TO VOLUME 10		1520

THE SURGICAL CLINICS OF NORTH AMERICA

Volume 10

Number 6

CLINIC OF DR. JOHN B. DEAVER

LANKENAU HOSPITAL

A CLINICAL LECTURE ON CANCER OF THE RECTUM

IN the war against cancer which is occupying so much attention at this time the battle cry is early treatment which of course means early diagnosis. Cancer of the rectum forms no exception to this rule. With the present day improved technic in the surgery of the rectum early operation should provide a somewhat brighter page in the dark history of cancer. Unfortunately early diagnosis is hampered by the fact that like cancer elsewhere in the body the disease may develop and progress to a serious stage before it presents any urgent symptoms. While this circumstance represents one cause for the failure to seek advice early in the disease a second more controllable and I may say inexcusable cause is failure to recognize the conditions that carry with them the possibility of cancer of the large bowel. That is to say failure to make a rectal examination as a routine in cases of unusual constipation associated with rectal discomfort a sense of incomplete evacuation especially if the patient is past middle life.

Etiologically cancer of the rectum shows the same preference as does malignancy in general for the later decades of life between the fiftieth and sixtieth year although it has been known to occur as early as the fourteenth year and as late as the eightieth or the ninetieth year. It shows no marked preference for sex and predominance however being in favor of the male. Its incidence in general is estimated at about

4 per cent of all cancers. It conforms to cancer elsewhere in the body in that irritation is the one etiologic factor about which certainty exists at this time. Rectal carcinoma occurs most frequently at the rectosigmoid juncture, a point of marked irritation in the intestinal tract. In this connection the rôle of benign disease of the rectum as an initiative factor and, therefore, as a precursor of cancer, must ever be kept in mind. Prominent among such processes are chronic ulcer, fistulas, fissures, nonmalignant strictures, simple tumors, etc. Any of these may be the starting point of the epithelial proliferation that eventuates in cancer. According to Lockhart-Mummery, in the majority of cases cancer of the rectum begins as a simple adenoma. In fact, he goes so far as to say that "If it were only possible for the rectum to be examined periodically and any simple adenomata removed, many cases of cancer of the alimentary tract would be prevented."

If most of the cases that come to the surgeon are late cases it is because the early symptoms are not impressive. As a rule, when the chief complaint, stubborn constipation, brings the majority of patients to the surgeon, obstruction has already progressed too far to allow complete removal of the neoplasm and all that can be done is palliative surgery in the form of a colostomy. At the same time the results of this form of treatment are satisfactory as far as prolonging life in comparative comfort is concerned.

The importance of diagnosis thus looms large and justifies detailed consideration. In most cases the history is that of a comparatively prolonged, stubborn attack of constipation occurring a year or so before repeated attacks, or other urgent symptoms cause alarm and induce the patient to seek advice. After the first attack there may be an interval of three to six months of freedom, followed by renewed and more stubborn constipation associated with gradually increasing diarrhea with marked urgency and numerous small evacuations, in reality, constipation or as it is sometimes called, spurious diarrhea. In other words a history of alternating constipation and diarrhea in an otherwise healthy person, especially in one past middle life, demands a

rectal examination since it carries with it the possibility of cancer as the cause of the disturbance even though objective symptoms are wanting. This is all the more important since one of the characteristics of cancer of the rectum is this latent period after the bowel disturbance has apparently subsided and before the appearance of the significant objective signs of blood and mucus in the stools. Bleeding from the rectum occurs either in the form of hemorrhage or as blood mixed with the feces, while mucus occurs either as slime or casts in the stools. Both these signs however are dependent upon the type and variety of the tumor and its location.

The predominant type of cancer of the rectum is adenocarcinoma of the papilliferous or the adenoid or the mucoid variety the frequency being in the order named. Each of these three varieties may occur at any of the sites the rectosigmoid, the ampulla, the anal canal (in which cancer develops) and each variety at one or the other site presents certain characteristic features that help to establish the diagnosis. It is a general observation that the most frequent site of rectal cancer is at the rectosigmoid junction. A tumor at this site especially if papilliferous rapidly involves the entire circumference of the bowel and produces stenosis. It also causes profuse mucous secretion often suggesting a mucous colitis and attacks of progressively increasing diarrhea occasionally with blood tinged stools. The diarrhea gradually subsides and is followed sooner or later by symptoms of obstruction due to intussusception of the stenosed portion of the bowel or impacted feces above the stenosis. Pain is not apt to be present.

In contrast to this in the adenoid cancer obstruction is usually the first urgent symptom without any preceding bleeding or diarrhea. This is explained by the rapid infiltration of the entire circumference of the bowel causing almost complete obstruction and its concomitant symptoms pain, distension, visible peristalsis etc. These symptoms one might say fortunately are so urgent as to force the patient to seek relief so that most of these cases are operable when first seen.

The least frequent site of cancer of the rectum is at the

4 per cent of all cancers. It conforms to cancer elsewhere in the body in that irritation is the one etiologic factor about which certainty exists at this time. Rectal carcinoma occurs most frequently at the rectosigmoid juncture, a point of marked irritation in the intestinal tract. In this connection the rôle of benign disease of the rectum as an initiative factor and, therefore, as a precursor of cancer, must ever be kept in mind. Prominent among such processes are chronic ulcer, fistulas, fissures, nonmalignant strictures, simple tumors, etc. Any of these may be the starting point of the epithelial proliferation that eventuates in cancer. According to Lockhart-Mummery, in the majority of cases cancer of the rectum begins as a simple adenoma. In fact, he goes so far as to say that "If it were only possible for the rectum to be examined periodically and any simple adenomata removed, many cases of cancer of the alimentary tract would be prevented."

If most of the cases that come to the surgeon are late cases it is because the early symptoms are not impressive. As a rule, when the chief complaint, stubborn constipation, brings the majority of patients to the surgeon, obstruction has already progressed too far to allow complete removal of the neoplasm, and all that can be done is palliative surgery in the form of a colostomy. At the same time the results of this form of treatment are satisfactory as far as prolonging life in comparative comfort is concerned.

The importance of diagnosis thus looms large and justifies detailed consideration. In most cases the history is that of a comparatively prolonged, stubborn attack of constipation occurring a year or so before repeated attacks, or other urgent symptoms cause alarm and induce the patient to seek advice. After the first attack there may be an interval of three to six months of freedom, followed by renewed and more stubborn constipation associated with gradually increasing diarrhea with marked urgency and numerous small evacuations, in reality, constipation or, as it is sometimes called, spurious diarrhea. In other words a history of alternating constipation and diarrhea in an otherwise healthy person, especially in one past middle life, demands a

is low down it is questionable whether the tumor in its most frequent site at the rectosigmoid junction is always within reach of the examining finger. Be this as it may the findings should be verified by the proctoscope or the sigmoidoscope.

Treatment is surgical. The operability of all cases however is another question. Due to the highly insidious nature of cancer of the rectum and the importance of its lymphatic dissemination most cases (75 to 83 per cent according to Lockhart Mummery) come for treatment with the disease well advanced beyond or almost beyond the stage for successful radical surgery. All that can be done is a colostomy. Colostomy however in spite of its unpleasantness has some advantages. When done early it diverts the fecal matter from the neoplasm thus removing a constant source of irritation, controls the diarrhea and bleeding to some extent may even affect the rapidity of the spread of the disease and by providing for freer evacuation reduces the toxic condition of the patient. Many patients wear the colostomy bag with comfort and perfect cleanliness, grateful for the relief it provides. Furthermore if done early it is a prophylactic measure which prevents the necessity of using it as an emergency operation when obstruction has advanced and the general condition of the patient is already precarious.

In the past ten years (since the establishment of the follow up system) a total of 56 cases of cancer of the rectum were treated in our clinic at the Lankenau Hospital. Colostomy was done twenty three times because of the advanced stage of the disease. There were four operative deaths three cardiac and one from peritonitis. One patient male aged forty seven years is in splendid condition thirty six months after operation. Twelve patients survived on an average of 10.2 months the longest posthospital period being twenty five months and the shortest one month. Of five others who reported to the follow up clinic two were very comfortable for twelve months and two others in only fair condition seven and five months respectively after operation. All these four failed to reply to various forms of further inquiry. The fifth patient was very well for one year.

anus. It occurs in this location in only 5 to 7 per cent of the cases. A growth at this site naturally produces early symptoms: pain and bleeding, the latter due to early ulceration as the result of constant friction of the sphincter. The pain attending each bowel movement and persisting for some time after is very much like that of fissure-in-ano, a diagnosis that is often made, especially if the examiner neglects to make a careful rectal examination.

Cancer of the ampulla, intermediate both as to site and frequency, is, comparatively speaking, the most insidious rectal cancer in its onset and progress. This can be explained by the large lumen of the central portion of the rectum and by the fact that its mucosa is less sensitive than elsewhere in the gut. The neoplasm may be present for several months before it manifests itself by the common sign of blood-streaked stools. A papilliferous growth in this location acts much as it does when in the rectosigmoid, that is, gradual invasion of the lumen of the bowel, causing a sensation of fulness in the rectum associated with a sensation of incomplete evacuation of the bowel. This early sign, however, is not present if the tumor is of the adenoid or mucoid variety. These types of neoplasm may exist for several months without giving any signs of their presence, which usually is manifested by a prolonged attack of constipation followed by a latent preulcerative period, and finally by recurrence with the typical diarrhea for which the patient usually seeks advice. There is no pain at this time or, in fact even later on, until ulceration has taken place, the pain even then is not marked, although loss of weight and more or less excessive bleeding are significant. But, as Miles judiciously remarks, "except in the case of growths situated at the rectosigmoid junction, alternating attacks of constipation supervene only when the disease has passed beyond the stage of operability, and, therefore, if a rectal examination in search of cancer be postponed until this particular sign has developed a large number of operable growths will be missed."

The importance of a rectal examination is self-evident. While digital examination may suffice when the suspected growth

Operative treatment of rectal cancer naturally takes into consideration not only the site of the growth but the lymphatic extension of the proliferating process. While the results of surgery are not such as to arouse great enthusiasm, for the present it is the only method that promises relief, for radiation is still less satisfactory. According to Reimann, the pathologist of the Lankenau Research Institute, among the types of malignant tumors which radium does not in any way affect adenocarcinoma stands preeminent. Since this is the predominant type of rectal cancer, we have one apparently good explanation for the inefficacy of radium therapy. The main surgical procedures at our disposal at present, besides a palliative colostomy, are simple excision of the tumor, the Kraske resection of the rectum, the Miles abdominoperineal operation, the Jones modification of and more radical than Miles operation, and Lockhart-Mummery's perineal operation. Each of these has its special indications and its special advocates according to the site of the growth, the age and general condition of the tumor. Simple excision naturally applies to the easily accessible tumor at the lower end of the rectum, usually a papilloma. In the Lankenau Clinic series of 56 cases, 10 were treated by simple excision. There was no operative mortality. The patients ranged in age from seventy eight to thirty three years, the average age being 53.3 years. The duration of symptoms before coming to operation averaged 21.8 months, the longest period being eight years and the shortest two weeks. Of the ten patients five required no further treatment. Two are living and well thirty nine months after the operation, one of these forty seven years old at time of operation is the patient with a history of only two weeks of bleeding from the rectum, attributed to hemorrhoids of long standing; he is now "feeling fine", the other with a history of eight years of bleeding and pain from a large protrusion from the anus has been coming to the clinic regularly for thirty nine months. She was seventy one years old at the time of the operation. She still occasionally bleeds from the rectum but otherwise is remarkably vigorous for a woman of her age. Two other patients are thirty three and sixty-one years of age respec-

but now, twenty months after operation, is in great distress. One patient was never seen or heard from after the operation.

The lymphatic system of the rectum is of utmost importance in the surgical treatment of rectal cancers. The lymphatics present two distinct systems: one in the mucosa and the other between the muscular layers. The systems communicate by a series of short canals which enter the circular muscle fibers. The intramural lymph plexus communicates with the lymphatics of the pelvic colon above and with those of the external sphincter muscle below, and indirectly with the lymph plexus in the skin of the anus and the anal canal, and also with the inguinal and subinguinal glands. Enlargement of the inguinal glands, therefore, is often present and should be looked for when making the physical examination. The intraperitoneal portion of the rectum has a lymph plexus, while a lymph sinus running between the perirectal layer of fat and its external muscular coat supplies the extraperitoneal portion of the rectum. The extramural lymphatic system consists of the anorectal glands of Gerota and an extensive plexus of collecting branches which sends efferent branches upward, downward, and laterally. It is through these efferent branches that cancer spreads outside the rectal wall. The downward branches pass through the layers of ischio-rectal fat and thus come in relation with the nodes near the exit of Alcock's canal and finally empty into the internal iliac nodes. Further ramifications and relations with other plexuses establish communications with the retroperitoneal glands, the pelvic mesocolon, the glands at the left of the common iliac artery, the paracolic gland at the mesenteric border of the pelvic colon, and the median lumbar glands. This extensive and intimate lymphatic communication, together with the peculiar circular and longitudinal disposition of the vessels, largely accounts for the rapid extension of rectal carcinoma and its encircling characteristic. If the lymph nodes are extensively involved, early metastasis through the lymph stream is to be expected. Metastasis may also take place through the blood vessels, means of emboli breaking through the portal vein. This explains the frequency of metastasis to the liver.

Operative treatment of rectal cancer naturally takes into consideration not only the site of the growth but the lymphatic extension of the proliferating process. While the results of surgery are not such as to arouse great enthusiasm for the present it is the only method that promises relief for radiation is still less satisfactory. According to Reimann the pathologist of the Lankenau Research Institute among the types of malignant tumors which radium does not in any way affect adenocarcinoma stands preeminent. Since this is the predominant type of rectal cancer we have one apparently good explanation for the inefficacy of radium therapy. The main surgical procedures at our disposal at present besides a palliative colostomy are simple excision of the tumor, the Kraske resection of the rectum, the Miles abdominoperineal operation, the Jones modification of and more radical than Miles operation and Lockhart Mummery's perineal operation. Each of these has its special indications and its special advocates according to the site of the growth, the age and general condition of the tumor. Simple excision naturally applies to the easily accessible tumor at the lower end of the rectum usually a papilloma. In the Lankenau Clinic series of 56 cases 10 were treated by simple excision. There was no operative mortality. The patients ranged in age from seventy eight to thirty three years the average age being 53 3 years. The duration of symptoms before coming to operation averaged 21 8 months the longest period being eight years and the shortest two weeks. Of the ten patients five required no further treatment. Two are living and well thirty nine months after the operation one of these forty seven years old at time of operation is the patient with a history of only two weeks of bleeding from the rectum attributed to hemorrhoids of long standing he is now feeling fine the other with a history of eight years of bleeding and pain from a large protrusion from the anus has been coming to the clinic regularly for thirty nine months. She was seventy-one years old at the time of the operation. She still occasionally bleeds from the rectum but otherwise is remarkably vigorous for a woman of her age. Two other patients are thirty three and sixty one years of age respec-

tively; the former reported himself living and well, no bleeding from rectum twenty-four months after operation, but has not been heard from since then. The other one, twenty-six months after operation, was in fairly good health. She had no pain, but was bleeding from the rectum. She was readmitted for further treatment and had a small carcinomatous polyp removed from the rectum. When seen again four months later (thirty months after the first operation) she was still bleeding slightly after each bowel movement, otherwise was in good health. One patient of the series could not be traced.

The radical operations are, all of them, formidable procedures, attended by a rather high mortality, although in the hands of their respective originators, that is, Miles, Jones, Lockhart-Mummery, each claims a comparatively low operative mortality for his particular procedure.

The Kraske resection is based on a procedure introduced by Kocher in 1875 at a time when the advent of antisepsis and asepsis held out a reasonable hope for improved operative results. Before this time surgery of the rectum was not only restricted, but the results were uniformly bad because of the impossibility of keeping the operative field reasonably clean. In the history of the surgery of the cancerous rectum Kocher's method was the first to attain any degree of success. He sewed up the anus and excised the rectum as if it were a closed tube, opened the peritoneum, so that the end of the rectum, and if necessary, even the pelvic colon could readily be mobilized. Kraske extended the procedure by removing the coccyx and part of the sacrum, beginning below the left third sacral foramen. Like Kocher, he avoided disturbing either the anal skin or the external sphincter, and divided the levatores ani close to the rectum, avoiding the pelvic peritoneum, and finally resected the rectum about 25 cm above the tumor, and then brought the proximal end of the severed bowel down and sutured it to the anus, thus providing a new rectum. Modifications of this procedure were devised to provide for easier access to growths higher up by removing wider areas of the bone. These more radical procedures, however, had the disadvantage of weakening

the pelvic floor and carry with them the danger of septic inflammation of the sacral bone. This last danger was later avoided by various methods of osteoplastic resection of the coccyx and sacrum.

In our series of cases the Kraske operation with certain modifications was the procedure of choice in 17 cases. In two instances it was the only operation. One male aged thirty-four years was known to be living and well twenty-four months after operation but could not be traced after that. The other female aged thirty-four years is enjoying excellent health forty-eight months after operation. Her bowels move regularly without laxatives. She is leading a very active life as a buyer in a large department store. Four patients required a subsequent colostomy two-nine months, one-six months, and one-twelve months after the resection. Two of these, both females, were enjoying perfect health ninety-five and fifty-two months after the Kraske. The former forty-one years old at the first operation had the colostomy done nine months later and the other forty-nine years of age came for the colostomy twelve months later.

Of the other two patients, one a male thirty-three years old, showed signs of recurrence in five months and had the colostomy done nine months after the Kraske. His subsequent history is not known. The other male aged sixty-seven years was reoperated in six months and died seventeen months after the first operation. A fifth patient in the series of seventeen required dilation of a rectal stricture in seven months and died sixteen months after the first intervention. The Kraske was combined with colostomy six times. Three of the patients died while in the hospital, one of heart failure, one of shock, and the third of inanition.

A preliminary colostomy was done in five instances and a preliminary cecostomy once. The latter has never been heard from. Of the former group one female aged thirty-two years was entirely relieved when seen six months after operation but later developed recurrent symptoms and died one year after the intervention. The third female aged fifty-six years lived in

perfect comfort for eight months. She could not be traced later until her death, in thirty-three months, was reported to us. There were two operative deaths, one of shock, and one two months after operation of inanition. One patient had a preliminary application of radium. Only five months have elapsed since his operation, but thus far the patient, a male fifty-two years of age, is doing well.

In deciding on the merits of one or another procedure the main point to be kept in mind is the best remote result, that is, *preservation of life in comparative comfort*. We believe we can make that claim for our Kraske operation. Leaving out of consideration the 5 desperate cases which required a preliminary colostomy, our records show that of twelve patients, five, or 41.7 per cent, are living and leading normal lives at an average of more than four years after operation, and three (25 per cent) were comfortable for at least one year. While we admit the figures are too slight to justify any very definite conclusions, we believe the results justify our preference for this method among the radical procedures.

The Kraske operation as performed in the Lankenau Clinic is as follows: A median incision is made from the promontory of the sacrum to within 2.5 cm. of the margin of the anus, the skin and superficial fascia are reflected laterally, the coccyx with two or three segments of the sacrum, are removed exposing the perirectal fat. A bougie is then carried into the anus up to or above the growth and an incision is carried medially the fat reflected, and the sheath of the rectum exposed. The rectum is now separated from its attachments except above and below disturbing the levatores ani muscles as little as possible. This dissection, as a rule, is easily made and the bowel readily mobilized, especially if the growth is distal to the rectosigmoid junction. However, if there is invasion of the tissues around the bowel some difficulty may be encountered. In such circum-

the incision for dividing the rectum is governed by the position

of the growth. When the growth is high up it will be necessary to open the peritoneal cavity in order to bring down the sigmoid so as to get as far away from the neoplasm as possible and to have sufficient bowel to make an end to end anastomosis. When the growth is low down the work is much simplified. The union having been made the colon tube is introduced and fastened to the side of the anus the wound is packed with gauze and allowed to heal by granulation. These cases practically never heal without the formation of a temporary fistula which however closes in due time and the patient then has full control of the bowel movements.

The operation is done under spinal (spinocaine) anesthesia. For some reason or other these patients are kept under the anesthesia with remarkable ease compared with some other types of cases. Sometimes gas oxygen is added when the patient seems nervous or for obvious reasons when it is desirable to discuss the case. The patient is placed on his abdomen resting on pads the buttock being at the edge of the table with the feet hanging over the dropped end of the table the head end of the table is placed in the Trendelenburg position.

Miles' method in its present development represents the results of years of observation on the incidence the mode of lymphatic extension and the site of recurrences. His first operation was restricted to exposing the coccyx excision of the perianal skin ischiorectal fat and dividing the levatores muscles close to their rectal attachment and sectioning the bowel at about 2.5 cm above the growth. Recurrences occurred in over 93 per cent of cases within twelve months. In later modifications he extended the operation with no better end results until he finally planned his procedure to include all the tissues within the zone of the paths of extension of the cancerous process—upward downward and lateralward. This called for a combined abdominoperineal operation with removal of the following structures the entire pelvic colon (except the portion needed for the colostomy) the entire rectum included in its sheath of fascia proper the entire pelvic mesocolon the peritoneal lining of the floor and the walls of the true pelvis and a strip of peritoneum.

perfect comfort for eight months. She could not be traced later until her death, in thirty-three months, was reported to us. There were two operative deaths, one of shock, and one two months after operation of inanition. One patient had a preliminary application of radium. Only five months have elapsed since his operation, but thus far the patient, a male fifty-two years of age, is doing well.

In deciding on the merits of one or another procedure the main point to be kept in mind is the best remote result, that is, preservation of life in comparative comfort. We believe we can make that claim for our Kraske operation. Leaving out of consideration the 5 desperate cases which required a preliminary colostomy, our records show that of twelve patients, five, or 41.7 per cent, are living and leading normal lives at an average of more than four years after operation, and three (25 per cent) were comfortable for at least one year. While we admit the figures are too slight to justify any very definite conclusions, we believe the results justify our preference for this method among the radical procedures.

The Kraske operation as performed in the Lankenau Clinic is as follows: A median incision is made from the promontory of the sacrum to within 2.5 cm. of the margin of the anus, the skin and superficial fascia are reflected laterally, the coccyx, with two or three segments of the sacrum, are removed, exposing the perirectal fat. A bougie is then carried into the anus up to or above the growth and an incision is carried medially, the fat reflected, and the sheath of the rectum exposed. The rectum is now separated from its attachments except above and below, disturbing the levatores ani muscles as little as possible. This dissection, as a rule, is easily made and the bowel readily mobilized, especially if the growth is distal to the rectosigmoid junction. However, if there is invasion of the tissues around the bowel some difficulty may be encountered. In such circumstances careful dissection is required, the rectum below is divided between two clamps and the dissection made so as not to damage either the prostate or the vagina and the bladder. The site of the incision for dividing the rectum is governed by the position

of the growth. When the growth is high up it will be necessary to open the peritoneal cavity in order to bring down the sigmoid so as to get as far away from the neoplasm as possible and to have sufficient bowel to make an end to end anastomosis. When the growth is low down the work is much simplified. The union having been made the colon tube is introduced and fastened to the side of the anus the wound is packed with gauze and allowed to heal by granulation. These cases practically never heal without the formation of a temporary fistula which however closes in due time and the patient then has full control of the bowel movements.

The operation is done under spinal (spinocaine) anesthesia. For some reason or other these patients are kept under the anesthesia with remarkable ease compared with some other types of cases. Sometimes gas-oxygen is added when the patient seems nervous or for obvious reasons when it is desirable to discuss the case. The patient is placed on his abdomen resting on pads the buttock being at the edge of the table with the feet hanging over the dropped end of the table the head end of the table is placed in the Trendelenburg position.

Miles' method in its present development represents the results of years of observation on the incidence the mode of lymphatic extension and the site of recurrences. His first operation was restricted to exposing the coccyx excision of the perianal skin ischiorectal fat and dividing the levatores muscles close to their rectal attachment and sectioning the bowel at about 25 cm above the growth. Recurrences occurred in over 93 per cent of cases within twelve months. In later modifications he extended the operation with no better end results until he finally planned his procedure to include all the tissues within the zone of the paths of extension of the cancerous process—upward downward and lateralward. This called for a combined abdominoperineal operation with removal of the following structures the entire pelvic colon (except the portion needed for the colostomy) the entire rectum included in its sheath of fascia proper the entire pelvic mesocolon the peritoneal lining of the floor and the walls of the true pelvis and a strip of peritoneum.

perfect comfort for eight months. She could not be traced later until her death, in thirty-three months, was reported to us. There were two operative deaths, one of shock, and one two months after *operation of inanition*. One patient had a preliminary application of radium. Only five months have elapsed since his operation, but thus far the patient, a male fifty-two years of age, is doing well.

In deciding on the merits of one or another procedure the main point to be kept in mind is the best remote result, that is, preservation of life in comparative comfort. We believe we can make that claim for our Kraske operation. Leaving out of consideration the 5 desperate cases which required a preliminary colostomy, our records show that of twelve patients, five, or 41.7 per cent, are living and leading normal lives at an average of more than four years after operation, and three (25 per cent) were comfortable for at least one year. While we admit the figures are too slight to justify any very definite conclusions, we believe the results justify our preference for this method among the radical procedures.

The Kraske operation as performed in the Lankenau Clinic is as follows: A median incision is made from the promontory of the sacrum to within 2.5 cm. of the margin of the anus; the skin and superficial fascia are reflected laterally; the coccyx with two or three segments of the sacrum, are removed, exposing the perirectal fat. A bougie is then carried into the anus up to or above the growth and an incision is carried medially the fat reflected, and the sheath of the rectum exposed. The rectum is now separated from its attachments except above and below disturbing the levatores ani muscles as little as possible. This dissection, as a rule, is easily made and the bowel readily mobilized, especially if the growth is distal to the rectosigmoid junction. However, if there is invasion of the tissues around the bowel some difficulty may be encountered. In such circumstances careful dissection is required, the rectum below is divided between two clamps and the dissection made so as not to damage either the prostate or the vagina and the bladder. The site of the incision for dividing the rectum is governed by the position

the liver at operation. Again we must make the comment that this formidable procedure is not adapted for general use but like its prototype is distinctly a surgical specialty. Jones more recently describes a one stage combined abdominoperineal operation applicable to growths of a certain known grade of malignancy above the sphincter. In this the sigmoid is brought down through the sphincter. He prefers this to end to end suture because a greater amount of tissue which may be infected is removed and the bowel is sectioned further from the growth. While interference to the blood supply presents the danger of necrosis the danger of a fistula is obviated.

Much less formidable and more adaptable to the average case of enfeebled patients that generally comprise the group with carcinoma of the rectum is the Lockhart Mummery perineal operation. This consists of a colostomy without any dissection followed a few days or several weeks later by perineal amputation of the rectum and the adjacent zones of downward and lateral spread and the lower part of the upward zone of spread. Lockhart Mummery claims a mortality of 5 per cent in his most recent series and about 41 per cent of five year cures but his figures evidently represent a highly selected group. Be this as it may the operation is probably the best in most cases of cancer of the rectum in the hands of the average surgeon since its technic while not easy is more readily acquired and consumes less time than the more radical procedures. These advantages naturally redound to the patient in reducing shock.

An operation devised by William J. Mayo in 1912 is of particular value for rectosigmoid growths in very poor risks. In this the sigmoid and rectum together with their mesentery and perirectal fat and the bowel are sectioned below the growth. The proximal end of the sigmoid is brought out for a permanent colostomy and the proximal end of the rectum is invaginated with a double row of chromic catgut. The sphincter is cut with the idea of preventing the collection of secretions in the rectum.

Radium treatment of cancer of the rectum naturally has its advocates but a review of the literature on the subject reveals a lack of enthusiasm in fact a sense of disappointment at the

on either side of the origin of the pelvic mesocolon, both levatores ani muscles and as much of the ischiorectal fat and perianal skin as possible. Miles himself calls this "a surgical procedure of the first magnitude and importance," but does not think it too difficult for any one with average surgical skill. He reports a mortality of 10 per cent in his latest series with 29.5 per cent recurrences as against 94.4 per cent recurrences after his former most extensive perineal operation. However, except in his and similarly expert hands the operative mortality is high. Even the most ardent advocates of this radical abdominoperineal operation recognize it as "a highly specialized procedure," not adapted to general use.

The Jones operation is planned on the same principles as the Miles method, but it is usually done in two stages. The abdominal portion of the operation is the same as in the one-stage method, except that the bowel is not severed, but the upper sigmoid or lower part of the descending colon is brought into the wound for a lateral colostomy. The arches of the vessels of the sigmoid are kept intact in order to supply the bowel below the colostomy. The rectum and most of the sigmoid and its mesentery are placed in the pelvis and are covered with peritoneal fat. The perineal portion of the operation is carried out from five to seven days later. As in the one-stage operation, the rectum is removed from below after the sigmoid is clamped, sectioned, and invaginated at the peritoneal floor. Jones recognizes the unpleasantness of a two-stage operation and also acknowledges the possibility of implantation of cancer cells during the interval between the two operations, due to the dissection of the pelvis and leaving the growth *in situ* for that time. His statistics, however, show that the duration of life is practically the same as for the one-stage operation. In 1922 he reported a 10.6 per cent mortality for the two-stage, and 5.3 per cent for the one stage, or a combined mortality of 8 per cent. In a later series of twenty-four operations the mortality was nil, six posterior and eighteen abdominoperineal operations. He reports 33 per cent cures forty-nine months after operation, 23 per cent of the total having had metastasis in the regional glands and

BRONCHOSCOPIC AND GENERAL SURGICAL CLINIC
OF DRs CHEVALIER JACKSON AND
W WAYNE BABCOCK

TEMPLE UNIVERSITY HOSPITAL

DIVERTICULOSIS OF THE ESOPHAGUS ONE-STAGE
OPERATION WITH ESOPHAGOSCOPIC ASSISTANCE

It is desired today to present 7 cases of diverticulum of the hypopharynx from the bronchoscopic clinic for which a one stage operation has been used. While the one stage operation with the technic that we have developed has thus far been uniformly successful and has saved the patients the many inconveniences, and more disfiguring scar of the multiple stage operation, it has potential dangers that should always be carefully considered. The single stage operation may be selected when the operator feels reasonably sure that he can protect the patient against secondary leakage and infection.

Case I—Mr S. K. S. age forty nine years white sales manager admitted January 14, 1930 complaining of regurgitation of food and liquids occurring several hours after meals with the lodgment of food in the throat. There has been no pain on swallowing. The patient for years has been a hasty eater does not masticate his food well and is accustomed to drinking hot liquids. The patient is taking a large piece of food and has a soreness in the deglutition with food.

u u

Laboratory studies

Examination of the larynx was over the posterior surface of the cricoid protuber-

results, although theoretically the rectum should be ideal for the use of radium. I have already referred to Reimann's explanation of a possible cause of failure of this mode of treatment.

In our series 3 cases were treated by radium. One, a female, sixty-three years of age, is living and well six years and four months after radium treatment; a second, male, aged thirty-eight years, lived for three years and then died of recurrence, and the third, female, aged fifty-eight years, is reported bedfast three months after the application. I mention these cases merely for the sake of completeness and not for any informative value they may represent.

I do not stand alone in advising surgery for all operable cases. Even the enthusiasts for radiation advocate radical surgery as an adjunct to radiation therapy. The operation of choice is a matter of individual preference and experience, especially as to end-results. The great trouble is that too many cases when first seen are already advanced, if not inoperable. Cancer of the rectum can be cured. Of that there is no doubt. But like all malignancy, it must be diagnosed early and treated in its early stage by the most suitable method for each particular case. The fact that surgery, as a rule, demands a colostomy has been held against the surgical treatment of cancer. But I venture to say that a colostomy that can be and is kept clean is much less of a handicap than most people think. To use a modern slogan, "Ask the man who owns one." The day may come when radium treatment will entirely supplant surgery for rectal cancer. But until that time, I repeat, a cure is possible by early surgical treatment of the early case.

BRONCHOSCOPIC AND GENERAL SURGICAL CLINIC
OF DRs CHEVALIER JACKSON AND
W WAYNE BABCOCK

TEMPLE UNIVERSITY HOSPITAL

DIVERTICULOSIS OF THE ESOPHAGUS ONE-STAGE
OPERATION WITH ESOPHAGOSCOPIC ASSISTANCE

It is desired today to present 7 cases of diverticulum of the hypopharynx from the bronchoscopic clinic for which a one stage operation has been used. While the one stage operation with the technic that we have developed, has thus far been uniformly successful and has saved the patients the many inconveniences, and more disfiguring scar of the multiple stage operation, it has potential dangers that should always be carefully considered. The single stage operation may be selected when the operator feels reasonably sure that he can protect the patient against secondary leakage and infection.

Case I—Mr S. K. S. age forty nine years white sales manager ad

regular
and sore
deglutti
For the last few weeks there was no
for

h
fl.

Laboratory studies were negative

ance. A silk thread with attached shot as a guide was swallowed January 16, 1930, and on January 17th Dr. Stull by roentgen examination found the shot at the level of the sacrum.

Diterticulectomy, 1/18/30—external one-stage method with esophagoscopic assistance by Dr. Jackson. Removal of a 4 by 5 cm. sac from the posterior esophageal wall. The sac was not adherent, was 2 mm. in thickness, and food was aspirated from it during the operation. Wound entirely closed except for a small split tube to the esophagus. At the completion of the operation a duodenal tube was introduced into the stomach and brought out through the nose. Three days after operation the small split tube drain



Fig. 513—Case I S K S. Roentgenogram (Dr. Manges) showing small diverticulum of the hypopharynx in the midline at the level of the seventh cervical vertebra—capacity 15 to 20 cc.

Case II—Mr. R. D. F., white, age fifty-nine years, farmer (Canadian), admitted January 21, 1930, complaining of dysphagia, regurgitation of food some time after eating, intermittent huskiness of voice, desire to clear the throat with consciousness of obstruction, and dyspnea while lying down.

Roentgen report (Dr Manges), January 20, 1930—small diverticulum at the level of the seventh cervical vertebra 2.5 cm in diameter to the right of the esophageal stream, swallowing function normal and no other gross lesion found in the neck or chest

Medical and laboratory examinations were negative except for myocardial sclerosis

Diagnostic esophagoscopy, January 22, 1930, revealed a pulsion diverticulum measuring 2 by 3 cm when not filled, with an orifice in the hypopharynx. January 23d a guide thread with attached shot was swallowed. The shot later was located by roentgen ray in the small intestine



Fig 514—Case II R D F. Roentgenogram (Dr Manges) showing diverticulum of the hypopharynx—about 2.5 cm in diameter opposite the seventh cervical vertebra

Operation—Diverticulectomy, January 27, 1930 external one stage method with esophagoscopic assistance by the Jackson technic. A thin walled nonadherent diverticulum containing food, without evidence of inflammation of the sac was removed. The small split tube drain was removed three days after operation and the provisional suture tied. Postoperative feeding was conducted by a duodenal feeding tube through the nose. The wound healed without reaction by first intention and the patient was discharged symptom free ten days after the operation.

Case III—Mrs J C P., age fifty years, white admitted March 17, 1930, complaining of difficulty in swallowing with the lodgment of solid food in the throat requiring forcible regurgitation to obtain relief, dyspnea on exertion, coughing, hoarseness of voice and vascular hypertension. For the past three years the patient has had a nervous irritation referred to the throat after coughing. One year ago food began to lodge in the throat necessitating immediate regurgitation for relief. During eating audible sounds arise from the throat, embarrassing the patient so that she refrains from eating except in private. A fluoroscopic examination in August, 1929 was negative except

for pause of the bolus in the upper part of the throat, and a diagnosis of cardio-spasm was made. In December, 1929, the condition was diagnosed as of mental origin, but a second fluoroscopic examination revealed a diverticulum and the patient was referred to Dr. Chevalier Jackson.

Roentgenograms by Dr. Manges, March 17, 1930, showed a diverticulum of the esophagus at the level of the fifth cervical vertebra, 4 cm wide, round, smooth, and directly in the midline.

Medical examination indicated neurasthenic tendencies, possibly due to early artificial menopause from the implantation of radium and a marked vascular hypertension. Laboratory studies were practically negative.



Fig. 515—Case III. J. C. P. Roentgenogram (Dr. Manges) showing midline diverticulum of the hypopharynx—about 4 cm in width opposite the sixth cervical vertebra.

Diagnostic esophagoscopy, March 19, 1930, showed a large pouch consisting of almost all of the bottom of the pharynx. The subdiverticular orifice was found on the anterior wall of the hypopharynx. Thread and shot were swallowed March 21, 1930, and the shot was later located by roentgen ray opposite the body of the fourth lumbar vertebra.

Operation—Diverticulectomy, March 24, 1930, one stage external method with esophagoscopic assistance by the Jackson technic. As the thread and shot pulled out under traction the esophagoscope was not introduced into the esophagus after the sac was isolated and a feeding tube was not introduced. The diverticulum was thin walled, measuring 3 by 4 cm, and was readily exposed lying to the left of the esophagus. For five days after operation the patient was fed by proctoclysis with glucose and water.

Case IV.—Mr L J P, age sixty three years, white occupation railroad clerk admitted May 19, 1930, complaining of a productive cough which had lasted five years, difficulty in swallowing solids for five years, difficulty in swallowing liquids for one year, coughing spells during meals, regurgitation after meals a constant desire to clear the throat with expectoration of much clear frothy mucus, dyspnea upon exertion and gurgling sounds in the throat. For the past five years swallowed food seemed to lodge in the throat because of the mucus present, and when the patient attempted to clear the throat of mucus the food would be regurgitated. One year ago a sense of strangulation developed on swallowing liquids associated with severe coughing spells and regurgitation of water through the mouth and nose. Gurgling sounds were heard from the throat when taking liquids. The patient has been treated for the cough and expectoration.

Roentgen report, May 13, 1930 (Dr Stull) Large esophageal diverticulum opposite first and second thoracic vertebra

Fig 516—Case IV L J P Roentgenogram (Dr Stull) showing diverticulum of hypopharynx opposite first and second thoracic vertebrae

diverticulum slightly bifid forming an extension from the bottom of the pharynx with a slightly eroded but not ulcerated surface. A shotted thread was swallowed May 20, 1930 and the following day the shot was located in the pyloric end of the stomach, and two days later the shot had reached the ileum.

Operation—Diverticulectomy, May 23, 1930 external one stage method with esophagoscopic assistance. Diverticulum with walls $1\frac{1}{2}$ mm thick ex

cised. Complete wound closure with exception of small split tube drain. Feeding tube introduced through the nose. Drain removed four days after operation. Food and tube removed on day 11.

Case V.—Mr. H. B. W., age fifty-one years, retired, admitted May 29, 1930, for regurgitation of solid food, dry cough, thickness of voice and loss of 7 kilos in weight during the past year. There was no dyspnea. The patient smokes excessively and used alcohol freely in his early manhood. He has always been a slow eater, has avoided hot foods, gives no history of having swallowed caustics. The swallowing function was normal until about a year ago, when some delay occurred in his attempts to swallow solid or soft foods. Liquids are swallowed without difficulty. For the past four months there has been regurgitation of food immediately after going to bed, preceded by fulness in the throat and coughing. The returned food is never



Fig. 517—Case V. H. B. W. Roentgenogram of diverticulum of hypopharynx measuring about 5 x 4 cm.

ing in the hypopharynx and extending downward about 4 cm. The width of the pouch is about 4 or 5 cm. The sac contains secretion but no food. A swallowed shotted thread was located apparently in the small intestine on June 12th and apparently in the cecum on June 13th.



Fig. 518—Case V. Excised diverticulum of hypopharynx.

Operation June 14 1930 diverticulectomy by one stage method with esophagoscopic assistance by the Jackson technic. Wound closed except for small split tube drainage small nasal tube introduced to stomach for feeding. Wound healed by first intention and without leakage. Feeding tube removed June 21 1930 patient discharged June 25 1930 free from symptoms.

Case VI—Mr G. M. plumber white sixty three years widower admitted June 9 1930 complaining of inability to swallow anything but liquids without pain but with some regurgitation. Cough for one week and slight hoarseness. Patient has not been a rapid eater nor has he taken hot food. The medical study indicates very rapid loss of weight evidence of starvation acidosis and a suggestion of malignant disease. Patient has had an enlarged liver with some jaundice. Present illness began about two years ago with an attack of hoarseness which cleared in about a week and was followed by difficulty in swallowing with lodgment of solid food in the throat. This in

Roentgen study on swallowing

Roentgen study (Dr. Manges), June 10, 1930 showed a diverticulum of the esophagus at the level of the seventh cervical and first dorsal vertebra slightly irregular in shape with a tendency to a double sac formation. There is evidence of a somewhat localized bronchitis and a healed apical tuberculosis. There is a narrowing and irregularity of the upper esophageal lumen.

Operation, June 16, 1930—After demonstrating the diverticulum through the incision in the neck, the shotted thread is introduced, the esophagoscope passed through the subdiverticular orifice upon the guiding thread revealed a papillary malignant growth of the esophagus extending into the upper mediastinum. The growth was too extensive for surgical excision, the hypopharynx was therefore sutured with resection of the diverticulum and larger drains than usual introduced to the level of the esophageal opening. On



Fig. 519—Case VI G. M. Roentgenogram (Dr. Manges) showing diverticulum of hypopharynx with irregularity of esophagus due to carcinoma

account of the esophageal occlusion due to the carcinoma it was necessary

Case VII.—A. T. N., male, fifty-six years of age, white, had accidentally

Wassermann negative

Roentgenogram (Dr. Manges)—Diverticulum of the esophagus about 5 cm. in diameter about the level of the sixth cervical vertebra. The patient can voluntarily empty the sac of the barium mixture when it becomes dis-

tended with air. *Endoscopy* shows a rather large diverticulum of the hypopharynx with chronic inflammation of the mucous lining.

Operation July 10 1930 after the previous swallowing of a shotted thread. one stage diverticulectomy with esophagoscopic assistance. Wound



Fig. 520—Case VII. A. T. N. Roentgenogram (Dr. Manges) showing middle diverticulum of hypopharynx from which barium mixture may be involuntarily regurgitated by patient.

closed except for small split tube drain which was removed on the third day. Primary union without leakage. highest temperature 100½ F. Uninterrupted recovery. Patient was discharged free from symptoms eleven days after operation.

Comment—At the beginning of the esophagus opposite the cricoid cartilage there is an area of weakness of the posterior wall. For a space of about $2\frac{1}{2}$ cm. the external longitudinal muscular fibers of the esophagus diverge and pass forward to an anterior attachment to the vertical ridge of the cricoid leaving a lozenge-shaped area of the hypopharynx unsupported except by a thin layer of circular muscular fibers. Not infrequently this thin wall yields under the repeated stress of swallowing a bolus of food from failure of the cricopharyngeal pinchcock to open co-ordinately in the deglutition cycle (Jackson). Then there is formed the common pulsion diverticulum of the hypopharynx usually called diverticulum of the esophagus. A second variety of diverticulum, the traction diverticulum, as a rule, develops from the pull of an adherent tuberculous lymph node about the level of the bifurcation of the trachea and is smaller,

much less common and less troublesome. Chevalier Jackson has called attention to a third type, congenital in origin, found in the hypopharynx and in the cervical and thoracic portions of the esophagus. In the pulsion diverticulum the posterior wall of the hypopharynx yields posteriorly and often toward the left side, forming a sac from a few centimeters in diameter to one that may cause a projection on the side of the neck or even enter the thoracic cavity. Ordinarily as in these 7 cases the sac is about the size of an English walnut or an egg. Except at the neck, where a layer of muscular fibers may be present, the sac is usually thin or about 1 mm. in thickness and consists mainly of a smooth lining layer of mucous membrane, covered by a thin external coat of connective tissue.

Etiology.—But one of the 7 cases presented is a woman, 80 per cent of these diverticuli occur in men. The respective ages were forty-nine, fifty-nine, fifty, sixty-three, fifty-one, sixty-three, and fifty-six years. The condition is not common before the age of fifty. The diverticulum may originate from the gulping of a large bolus of food, as with the first patient, who noticed his first symptom after attempting to swallow a large piece of hot sausage. Doubtless an anatomical factor exists in an individual weakness of the supports, but the chief etiologic factor (Chevalier Jackson) is the obstruction ahead of the bolus, due to failure of the muscular pinchcock to open coordinately at the approach of the bolus. The bottom of the hypopharynx is always tonically closed by the cricopharyngeal muscle, just as the buret tube in the laboratory is pinched shut by a pinchcock. Normally, it opens coordinately with the contraction of the inferior constrictor. Two of the patients were well nourished, one being fairly obese. As the condition progresses a reduction in the ability to swallow leads to loss of flesh and strength. The symptoms vary somewhat with the individual patient. Dysphagia, eructation of gas, regurgitation of food, cough, and expectoration of tenacious mucus are common symptoms. As in Case IV the cough and expectoration may lead the attending physician to treat the patient for bronchial or pulmonary disease. Fetid odor to the breath from decomposition of food within the sac and

splashing or gurgling sensation may be annoying. If an external swelling is present, it may be made to disappear by external pressure. None of these seven patients showed this. Hoarseness from pressure on recurrent nerve and Horner's syndrome of unilateral ptosis, miosis or mydriasis and unilateral flushing sweating or pallor of the face has been observed, especially if inflammation, ulceration or carcinomatous change has occurred in the sac. In one of this series of cases a carcinoma had developed at the cricopharyngeal pinchcock.

As the patient attempts to eat the sac first fills and only the overflow passes into the esophagus. The patient therefore lives upon the overflow from the diverticulum. The mouth of the esophagus may be so narrowed that all food is regurgitated and the patient starves. The diverticulum is, as a rule, readily entered by a bougie, but it may be very difficult, even with the aid of a string guide, to locate and enter the puckered opening of the esophagus. The blind introduction of tube or bougie may perforate the sac and lead to a fatal mediastinitis and, of course, should not be attempted. The esophagoscope in the hands of a trained endoscopist is the only safe method of examination. In esophagoscopic examination a previously swallowed string is used for quickly finding the subdiverticular opening. From the irritation and infection from decomposed food retained in the sac, inflammation, ulceration, perforation or malignant degeneration may occur. The entrance of fetid contents from the sac into the lung may lead to pneumonia or pulmonary abscess.

In examination of the patient anteroposterior and lateral or oblique roentgenograms should first be made after the swallowing of a suspension of barium. The sac should then be carefully inspected through an esophagoscope for ulceration or malignant change.

Treatment. With a small diverticulum esophagoscopic dilation of the narrowed mouth of the esophagus and the wearing of an esophageal thread occasionally will give long periods of relief. Usually, more radical measures are necessary. When ever the sac is so well formed that it holds and retains food, it is such a menace to the health of the patient that it should be re-

much less common and less troublesome. Chevalier Jackson has called attention to a third type, congenital in origin, found in the hypopharynx and in the cervical and thoracic portions of the esophagus. In the pulsion diverticulum the posterior wall of the hypopharynx yields posteriorly and often toward the left side, forming a sac from a few centimeters in diameter to one that may cause a projection on the side of the neck or even enter the thoracic cavity. Ordinarily as in these 7 cases the sac is about the size of an English walnut or an egg. Except at the neck, where a layer of muscular fibers may be present, the sac is usually thin or about 1 mm. in thickness and consists mainly of a smooth lining layer of mucous membrane, covered by a thin external coat of connective tissue.

Etiology.—But one of the 7 cases presented is a woman, 80 per cent of these diverticuli occur in men. The respective ages were forty-nine, fifty-nine, fifty, sixty-three, fifty-one, sixty-three, and fifty-six years. The condition is not common before the age of fifty. The diverticulum may originate from the gulping of a large bolus of food, as with the first patient, who noticed his first symptom after attempting to swallow a large piece of hot sausage. Doubtless an anatomical factor exists in an individual weakness of the supports, but the chief etiologic factor (Chevalier Jackson) is the obstruction ahead of the bolus, due to failure of the muscular pinchcock to open coordinately at the approach of the bolus. The bottom of the hypopharynx is always tonically closed by the cricopharyngeal muscle, just as the buret tube in the laboratory is pinched shut by a pinchcock. Normally, it opens coordinately with the contraction of the inferior constrictor. Two of the patients were well nourished one being fairly obese. As the condition progresses a reduction in the ability to swallow leads to loss of flesh and strength. The symptoms vary somewhat with the individual patient. Dysphagia, eructation of gas, regurgitation of food, cough, and expectoration of tenacious mucus are common symptoms. As in Case IV the cough and expectoration may lead the attending physician to treat the patient for bronchial or pulmonary disease. Fetal odor to the breath from decomposition of food within the sac and

guide. The operation is not attempted until the shot are shown by roentgenograms to be in the ileum. A transverse 7 cm. incision is made from the midline of the neck to about the middle of the left sternomastoid muscle, directly over the cricoid cartilage. While this incision gives the operator less room than the conventional incision, it leaves an inconspicuous scar. The skin and superficial fascia and platysma are divided transversely, and the few small vessels encountered are ligated with fine catgut. The left pretracheal muscles with the upper part of the thyroid gland and the adjacent trachea and recurrent nerve are retracted medially, the common vascular sheath of the carotid laterally. The superior thyroid artery and the omohyoid muscle, as a rule, need not be divided. The middle layer of the deep cervical fascia is separated medial to the vascular sheath, the longus colli is exposed beneath the vessels and the left wall of the esophagus reached. This part of the operation which is nearly bloodless and divides no important structures may be quickly and easily done. The sac as a rule, is not easily demonstrated without the maneuver of Dr. Jackson, who at this stage introduces an esophagoscope into the sac, aspirates any residual liquid or food and pushes the sac up into the wound, where with the light from the end of the esophagoscope it glows like a miniature electric globe. In only one of these patients was the diverticulum recognized before Dr. Jackson had demonstrated it by his esophagoscope. The sac is now grasped by forceps and the esophagoscope withdrawn from the sac and, guided by the swallowed thread, is passed for a short distance down the esophagus as a guide to prevent undue constriction of the esophagus in suturing and as a means for aspirating secretions. The sac is now carefully freed from adventitious tissue back to its neck taking great care not to perforate or lacerate the walls, which often are thin and delicate. With a very fine curved eye or arterial needle traction sutures of fine black silk are placed in the upper and lower margins of the neck of the diverticulum, and with iris or similar scissors the sac is cut away at its neck. The esophagoscope may now be withdrawn. Under the traction the mucous margins remain in contact and are immediately wiped with small

moved. The splitting of the common wall between the pouch and the esophagus was used by Mosser in 7 cases, with death in the seventh from mediastinitis. The wall of the sac may be grasped by a forceps, passed through the esophagoscope and inverted into the pharynx. This method, while simple, is not without danger to life; it is likely to be followed by recurrence and it does not always give subjective relief. An external incision is therefore preferred. The danger of leakage and mediastinitis following the operation has led to a very general use of a two- or three-stage operation. In the first stage the sac is liberated, brought to the skin and either opened or left until adhesions have formed. At later stages the sac is either excised or the lining mucosa destroyed by caustic or cautery. The reported mortality from these operations has been about 7 per cent. In 203 diverticuli of the esophagus personally studied by Dr. Jackson and later subjected to multiple or single-stage operation by various surgeons, the mortality has gradually decreased from 10 to 4 per cent or less. It is hoped that with present methods the mortality will be still further reduced. It is our opinion that with a delicate technic it is possible in many cases to do a single-stage operation with a very low mortality and with a great saving in time and disability for the patient. Perhaps final decision as to whether the operation is to be done in one or more stages would be best postponed until the sac is dissected free.

Technic.—The anesthesia has been a combination of local anesthesia with one or more injections of scopolamine 0.005 Gm., and morphine 0.01 Gm., used in conjunction with an

from secretion, but it may be associated with an undesirable rigidity of the jaws. Regional infiltration with 1 per cent procaine adrenalin and nerve blocking of the third and fourth cervical nerves at the cervical spines is combined to complete the anesthetic effect. Two or three days before the operation a thread with three or four shot on the end is swallowed as a

served by Dr Jackson include injury to the recurrent laryngeal nerve resection of a part of the wall of the esophagus in mistake for the diverticulum secondary infection sloughing and death from secondary hemorrhage secondary stricture of the esophagus from removal of an excessive amount of tissue recurrent diverticulum from removal of insufficient tissue pharyngeal fistula infection of the wound and especially to be dreaded mediastinitis which usually is fatal

At the completion of the operation a small duodenal tube is carried into the stomach and brought out through one nostril. The patient is given a 2 quart enema containing 2 ounces of glucose which under the narcosis is usually retained. Food is given through the duodenal tube every four hours beginning if there is no nausea with water and glucose three or four hours after the operation. If a duodenal tube cannot be safely introduced into the esophagus rectal or subcutaneous feeding with glucose or lactose solution using an open ebb and flow method may be employed. If healing without local reaction occurs the swallowing of small quantities of thin liquids is permitted after the sixth day. The drain is removed at the end of forty eight hours. The Fowler position is used early and the patient permitted out of bed on the fourth day if there is no unfavorable reaction. With the exception of the patient with the extensive carcinoma of the esophagus who had more extensive drainage primary union with little wound reaction has been uniformly obtained and the clinical results have been excellent in the small series in which this technic has been used. Soft food such as thin gruels junket gelatin coddled eggs are permitted after the twelfth day but the heavier types of food even if thoroughly masticated are reserved until at least six weeks have elapsed. If facilities for a very accurate closure of the esophagus without gross contamination of the wound are not available this type of operation is not advised.

cotton swabs wet with 3½ per cent tincture of iodine. The adjacent wound surfaces are protected by gauze moistened with .5 per cent hydrochloric acid in saline solution to stimulate early plastic adhesion and to prevent infection. With the constant aspiration through the esophagoscope there should be no escape of liquid from the esophagus. With a delicate curved arterial or eye needle and a continuous through-and-through fine black silk suture the edges of the sac are very carefully united with the finesse of an arterial closure. The union should be absolutely air- and water-tight. Care is taken not to explore into the esophagus, nor to crush or traumatize the delicate esophageal tissues.

We believe that an important cause of mortality from the operation has been the devitalization from crushing or ligating the neck of the sac or the crude or imperfect closure of the opening, which has resulted in secondary leakage and infection. The first row of sutures is now inverted by a row of interrupted sutures of fine black silk or No 000 chromic catgut and the suture lines thoroughly supported by uniting the adjacent esophageal fascia by a third row of interrupted sutures of No 000 chromic catgut. A small split rubber tube drain is introduced to the side of the esophagus below the line of suture, and the platysma united by fine catgut and the skin by interrupted horsehair.

The points of the operation are the use of a small transverse incision giving an inconspicuous scar, the limited traumatism and exposure of tissue in the wound, the fact that no important structures are divided, the accurate very delicate suture of the neck of the sac, with an anesthesia and technic to reduce the chance of wound contamination. The neck of the sac should not be explored, transfixed, crushed, ligated, or pinched, and the needle used should be so small that leakage through needle holes will not occur. Of the greatest value in facilitating operation, reducing manipulation in the wound, and preventing the escape of esophageal secretions is the associated use of the bronchoscope as developed by Dr. Jackson.

Complications following diverticulectomy that have been

served by Dr. Jackson include injury to the recurrent laryngeal nerve, resection of a part of the wall of the esophagus in mistake for the diverticulum, secondary infection, sloughing and death from secondary hemorrhage, secondary stricture of the esophagus from removal of an excessive amount of tissue, recurrent diverticulum from removal of insufficient tissue, pharyngeal fistula, infection of the wound and especially to be dreaded, mediastinitis, which usually is fatal.

At the completion of the operation a small duodenal tube is carried into the stomach and brought out through one nostril. The patient is given a 2 quart enema containing 2 ounces of glucose which under the narcosis is usually retained. Food is given through the duodenal tube every four hours, beginning, if there is no nausea, with water and glucose three or four hours after the operation. If a duodenal tube cannot be safely introduced into the esophagus, rectal or subcutaneous feeding with glucose or lactose solution, using an open ebb and flow method, may be employed. If healing without local reaction occurs, the swallowing of small quantities of thin liquids is permitted after the sixth day. The drain is removed at the end of forty eight hours. The Fowler position is used early and the patient permitted out of bed on the fourth day if there is no unfavorable reaction. With the exception of the patient with the extensive carcinoma of the esophagus who had more extensive drainage primary union with little wound reaction has been uniformly obtained and the clinical results have been excellent in the small series in which this technic has been used. Soft food such as thin gruels, junket, gelatin, coddled eggs, are permitted after the twelfth day, but the heavier types of food, even if thoroughly masticated are reserved until at least six weeks have elapsed. If facilities for a very accurate closure of the esophagus without gross contamination of the wound are not available this type of operation is not advised.

CORONARY AIR EMBOLISM

Case VIII.—*Pulmonary Abscess Recurrent Hemoptysis with Expectoration of Fragments of Rib Following Empyema and Osteomyelitis of Ribs Coronary Air Embolism During Operation for Removal of Bone from Within Lung*—B, male, age twenty three years. At the age of nine following an injury this patient developed a staphylococcal osteomyelitis of the right femur. This was followed by multiple chronic discharging sinuses of the thigh, ankylosis of the knee, secondary osteomyelitic foci in other long bones and evidence of amyloid disease. The humerus, clavicle, ribs and left thigh were involved. At the age of fifteen the patient was referred by Dr. William Schwalm for the closure of the multiple osteomyelitic sinuses of the right femur, which had then persisted despite repeated operations for six years. Protecting the general circulation by tourniquet, the sinuses were sterilized by injecting a saturated solution of zinc chloride, delineated by the injection of a solution of methylene blue and the necrotic tissue, bone and sinus tracts carefully excised by knife and sharp chisel, as has been previously described (Jour Amer Med Assoc, 1919). The wound was then closed without drainage and aseptic union followed. During the convalescence, however, an osteomyelitis of the ribs and an empyema involving the left thorax developed and required operation. Secondary thoracic sinuses and occasional osseous flare ups persisted despite various forms of treatment until in 1928 at the age of twenty-one when after an extensive resection of ribs and removal of sequestra, the patient for the first time in twelve years became free from all external discharging purulent foci. During these years thirty one operations had been performed and the boy had repeatedly been in a desperate condition. In May 1928 the patient raised through the mouth a piece of necrotic rib and following this recurrent hemoptysis occurred which in December 1928 was so severe as to cause him to enter the hospital. For the bleeding rest in the Fowler position ice bags locally and full doses of atropine were used. A free hemorrhage again occurred in October 1929. In January, 1930 about a pint of blood was expectorated. In February he entered the hospital for another attack of hemoptysis and two minor attacks occurred before he again entered the hospital in April 1930. During this time although for the most part the patient was free from cough or expectoration three small pieces of necrotic rib had been expectorated. Roentgen studies due to the irregular regeneration of resected ribs were not elucidative. The patient was in constant fear of death from hemorrhage. Dr. Chevalier Jackson advised against bronchoscopy while there was a tendency to free pulmonary hemorrhage. The wisdom of this opinion was confirmed later.

April 19 1930 under rectal anesthesia by avertin, the chest was reopened medial to the left scapula in the area of the old sinus tract. A tubular cavity was found about 15 mm in diameter extending from the pleura to a large bronchus near the hilum of the lung. The cavity was apparently lined by



the air may be churned to a froth in the cavities of the heart and as the elastic froth is compressed and expanded with systole and diastole the heart no longer acts as an efficient pump and the circulation is arrested. A great number of air bubbles entering the pulmonary circulation may also block the pulmonary capillaries interrupting the circulation to the left heart. Note however that air entering the systemic veins and passing through the right heart is filtered out by the pulmonary capillaries and unless in considerable quantity may produce no symptoms. Much more serious is the presence of air in the pulmonary veins. No capillaries intervene to filter out the air before it enters the left heart and a few bubbles of air may cause serious symptoms or sudden death by obstructing the cerebral or coronary arteries. There is much more danger therefore from air entering the pulmonary veins than from air entering the circulation proximal to the pulmonary capillaries. With the negative pressure upon the pulmonary veins especially during inspiration the open vessel tends to aspirate air and the clinical symptoms from the air embolism resulting were formerly interpreted as due to pleural shock. Cerebral air embolism under such circumstances is usually characterized by respiratory failure, cyanosis and convulsions with secondary failure of circulation. Coronary air embolism causes a sudden arrest of the heart in systole instead of the usual diastole of circulatory failure with pallor or ashy color without convulsions and with secondary respiratory failure. Both are very dangerous but the coronary occlusion brings a nearly hopeless resuscitation problem. With a heart relaxed and arrested in diastole contraction may be started by the intravascular injection of epinephrine by cardiac massage or other measure. With a heart arrested and firmly contracted in systole such stimulative measures are useless. In the laboratory experiments bubbles of air may be seen in the coronary arteries and by removing these by means of a very fine needle and a small hypodermic syringe the circulation has been restored. It is essential of course that the heart does not stop beating more than seven minutes as in this time the cells of the cerebral cortex essential to life die if unsupplied with blood. In

mucous membrane and contained pus and a small fragment of bone. Near the hilum there could be felt with the finger a fixed fragment of bone, lying upon a large pulsating artery. It was feared that the bone had partially embedded itself in the arterial wall and that an attempt to dislodge it might be followed by violent hemorrhage. For better access the opening at the pleural margin of the lung was therefore slightly enlarged by a scalpel, which divided a small vessel from which blood was feebly ejected in intermittent spurts. This vessel was immediately clamped, but almost instantly cessation of the hitherto excellent pulse occurred, without cyanosis or convulsions and with arrest of the heart in systole. Respiratory movements soon ceased, but by artificial respiration brief periods of voluntary respiratory movement were for a short time produced. Intravenous and intracardiac injections and cardiac massage evoked no response from the firmly contracted heart. The delay occasioned by other resuscitative measures, before the diagnosis of coronary air embolism was made, eliminated any hope of resuscitation by exposure of the heart and aspiration of air from the coronary vessels.

Comment.—“Pleural Shock.” Air Embolism of the Cerebral and Coronary Arteries During Intrapleural Operations—For many years surgeons have noted and have feared the sudden death that at times occurs when the pleura or lung is penetrated. It has followed the puncture of the pleura by a needle, the introduction of air into the pleural sac, the irrigation of an empyemic cavity, an operation upon the lung. The older surgeons called it “pleural shock” and warned against the irrigation or manipulation of the pleura. More recently, local anesthetization of the pleura has been advised as a prophylactic measure. The present concept is that under certain conditions air is aspirated into the pulmonary vessels and air emboli passing through the left heart lodge in the cerebral or coronary vessels. Considerable quantities of air may be slowly introduced into the peripheral vessels without the production of symptoms. In a fair-sized dog 60 to 80 cc of air may be slowly introduced into the femoral vessels without the appearance of dangerous symptoms. A number of times I have injected from 2 to 10 cc of air into varicose veins of the leg to increase the action of sclerosing solutions without any ill effect. Air bubbles from the peripheral veins pass through the right heart, are filtered out by the lungs, and soon absorbed and do no apparent harm. When a considerable quantity of air rapidly enters a vein close to the right heart, as through a large opening in a vein of the neck,

thoracic surgery which may be briefly discussed at this time. With an open pleural cavity, or after a thoracoplasty under certain conditions the lung on the affected side expands during the expiratory movement of the thorax and collapses during the inspiratory movement, the air in part at least passing back and forth from the opposite lung. Sucking wounds of the chest and mediastinal flutter may be associated with this movement. In acute empyema, even with closed drainage and often during or after an extrapleural thoracoplasty, the condition may cause a serious postoperative complication. After thoracoplasty paradoxical breathing is to be corrected by splinting the mobilized side by strapping and by fastening the arm to the side. After a tube thoracostomy serious symptoms are prevented by clamping the tube to better immobilize the lung and mediastinum, until physiologic adjustments have taken place, just as all sucking wounds of the chest should promptly be plugged or closed. Not a few patients who have died of supposed shock after thoracic injury or operation have died from the lack of attention to paradoxical breathing which has been permitted to continue.

this patient, unfortunately, seven minutes were used in other resuscitative measures and the necessity of needle aspiration of the coronaries was not realized until too late to be of service. With a primary cessation of the heart during an intrapleural operation air embolism of the coronary veins should immediately be considered. With a primary respiratory failure, with cyanosis and convulsion, during an operation within the chest, the possibility of cerebral air embolism should be considered and artificial respiration and methods to maintain the circulation are needful. Often the patient after minutes, hours, or even a day of coma and paralysis will more or less completely recover. The air has been absorbed from the vessels in the brain and the local circulation is resumed. Even more important is the prophylaxis of air embolism. The lung should only be invaded under conditions that will prevent a negative pressure in the divided veins. This may be accomplished by: First, positive intrapulmonary pressure by inversion of the patient and the use of a face mask or intratracheal tube with the introduction of air or other gas under pressure throughout the operation; second, preliminary ligation or the clamping of the portion of the lung to be incised, third, cautery division of the lung. The cautery is not a positive protection, as in its use veins may be imperfectly sealed against the entrance of air. Only a few days ago, as we were slowly cauterizing without anesthetic a small area in the exposed stump of a lung after a previous partial lobectomy for bronchiectasis, the patient suddenly became faint, then unconscious and convulsed with dilated pupils, deviation of the eyes, cyanosis, involuntary defecation. Irregular muscular movements continued and later there was evident weakness of the right side of the body. The coma continued until death about thirty-six hours after the cauterization. In this case slight hemorrhage was observed but not until after the patient developed the first symptoms. Gauze plugging was immediately used and the gauze moistened with glycerin to more surely seal the vessel against the entrance of air. Evidently air entered the burned vessel before it began to escape.

Paradoxical breathing is another serious complication of

thoracic surgery which may be briefly discussed at this time. With an open pleural cavity, or after a thoracoplasty under certain conditions the lung on the affected side expands during the expiratory movement of the thorax and collapses during the inspiratory movement, the air in part at least passing back and forth from the opposite lung. Sucking wounds of the chest and mediastinal flutter may be associated with this movement. In acute empyema even with closed drainage and often during or after an extrapleural thoracoplasty the condition may cause a serious postoperative complication. After thoracoplasty paradoxical breathing is to be corrected by splinting the mobilized side by strapping and by fastening the arm to the side. After a tube thoracostomy serious symptoms are prevented by clamping the tube to better immobilize the lung and mediastinum, until physiologic adjustments have taken place, just as all sucking wounds of the chest should promptly be plugged or closed. Not a few patients who have died of supposed shock after thoracic injury or operation have died from the lack of attention to paradoxical breathing which has been permitted to continue.

this patient, unfortunately, seven minutes were used in other resuscitative measures and the necessity of needle aspiration of the coronaries was not realized until too late to be of service. With a primary cessation of the heart during an intrapleural operation air embolism of the coronary veins should immediately be considered. With a primary respiratory failure, with cyanosis and convulsion, during an operation within the chest, the possibility of cerebral air embolism should be considered and artificial respiration and methods to maintain the circulation are needful. Often the patient after minutes, hours, or even a day of coma and paralysis will more or less completely recover. The air has been absorbed from the vessels in the brain and the local circulation is resumed. Even more important is the prophylaxis of air embolism. The lung should only be invaded under conditions that will prevent a negative pressure in the divided veins. This may be accomplished by. First, positive intrapulmonary pressure by inversion of the patient and the use of a face mask or intratracheal tube with the introduction of air or other gas under pressure throughout the operation; second, preliminary ligation or the clamping of the portion of the lung to be incised, third, cautery division of the lung. The cautery is not a positive protection, as in its use veins may be imperfectly sealed against the entrance of air. Only a few days ago, as we were slowly cauterizing without anesthetic a small area in the exposed stump of a lung after a previous partial lobectomy for bronchiectasis, the patient suddenly became faint, then unconscious and convulsed, with dilated pupils, deviation of the eyes, cyanosis, involuntary defecation. Irregular muscular movements continued, and later there was evident weakness of the right side of the body. The coma continued until death about thirty-six hours after the cauterization. In this case slight hemorrhage was observed, but not until after the patient developed the first symptoms. Gauze plugging was immediately used and the gauze moistened with glycerin to more surely seal the vessel against the entrance of air. Evidently air entered the burned vessel before blood began to escape.

Paradoxical breathing is another serious complication of

KRUKENBERG TUMOR WITH MASSIVE HYPERPLASIA OF BREASTS

Case IX.—Mrs. H. P., age fifty years colored referred by Dr. Frank Boston. Illness began in August 1929 with loss of weight, appetite and strength, dyspnea, enlargement of the breasts especially the right, abdominal enlargement, dysuria. The patient was able to work until April 1930, her previous weight was 230 pounds and she has lost 80 pounds in nine months. The right breast shows whitish scars from previous ulcers and is so large



Fig. 521.—Case IX. Massive enlargement of breast from metastatic Krukenberg tumor. The primary growth was in the stomach and the left ovary was also involved.

and heavy as to be greatly in the patient's way when lying sitting or standing. The abdomen was distended by bloody fluid and diffuse peritoneal malignancy was found on a limited abdominal exploratory operation. The patient died from the progress of the disease June 6, 1930.

ACHOLIC HEPATITIS. CESSATION OF BILIARY FUNCTION OF THE LIVER FROM CHRONIC OBSTRUCTIVE JAUNDICE FOLLOWING CHOLECYSTECTOMY

Case X.—Mrs. X. Z., white, age twenty seven years, had severe gall bladder colic at the age of twenty. Two years later, after a second severe attack a cholecystectomy was done. The operation is said to have been complicated by severe hemorrhage from two anomalous arteries, a violent anaphylactic reaction from a blood transfusion, pulmonary congestion and, seven weeks later, an empyema requiring costatectomy. Three months



Fig. 522.—Case X. Acholic jaundice after cholecystectomy showing proliferation of fibrous tissue about the bile ducts at A and irregular proliferation of duct epithelium at B (Dr. F. W. Konzelman).

patient was confined to bed for seven months. She was admitted to this hospital May 14, 1930, having had intermittent attacks of jaundice with or without chills and fever and clay-colored stools for two years. For the past two months the jaundice has been permanent, the stools have been clay-colored constantly, the urine bile stained. The blood shows hemoglobin 38 per cent reds 2,400,000, whites 5950, polymorphonuclears 39, small lymphocytes 55, platelets 180,000, calcium 15, coagulation time 7.5, hardly improved by daily intravenous injections of calcium chloride. Transfusion

Comment.—This patient entered the hospital solely for the removal of large heavy discommodeing breasts. On examination hemorrhagic ascites due to peritoneal carcinoma was found. The patient was in very poor condition from advanced malignant disease, and only palliative and diagnostic measures were used. The necropsy by Dr Konzelman revealed a much contracted stomach containing a carcinoma with the characteristic mucoid degeneration and signet ring cells of the Krukenberg tumor. Similar growths, evidently metastatic, were found in the left ovary and the right mammary gland.

About 80 cases of Krukenberg tumor have been reported. The primary growth in the stomach or other part of the alimentary tract is usually small and unrecognized during life, attention being first directed to the ovarian metastasis. In this case metastasis to the mammary gland occurred with such massive enlargement that the patient asked to have the breast removed. The case is presented on account of the diagnostic features and the rarity of the disease.

empty, and on exploratory probing not a trace of bile was found. On incision the slightly enlarged and blackish green liver showed no bile staining. The contemplated anastomosis of bile ducts to the duodenum was impossible, the liver had ceased to secrete bile. An irremediable and hopeless condition was present. The patient passed through the operation in fairly good condition, but some hours later died. The removed liver showed no evidence of bile. A pathologic study by Dr. Konzelman showed marked biliary sclerosis and no evidence of recent bile formation.

Case XI.—Mrs. M. B., age fifty-five years at the age of forty-eight, after eighteen months of recurrent biliary colic had a cholecystectomy for a mucopurulent cholecystitis and cholelithiasis. During the operation a rent was made in what was supposed to be an hepatic duct. A catheter was introduced into the duct and a biliary fistula with absence of bile from the stools continued until October, 1922 when the patient was referred by Dr. J. N. Coombs for operation. After delineating the sinus by injecting a solution of



Fig. 525.—Case XI. Acholic jaundice showing interlobular fibrosis. The bile ducts have largely disappeared but inspissated masses of bile are found lying in ductlike spaces at A. Note diffuse cellular infiltration (Dr. F. W. Konzelman).

methylene blue it was dissected free at the outer part and anastomosed into the first part of the duodenum. The immediate result of the operation was satisfactory. There was no further external discharge of bile. A number of months later however indigestion and attacks of colic with some jaundice recurred. The jaundice finally became persistent and intense and the patient gradually failed and died about seven years after the cholecystectomy. Necropsy showed a granular pigmented deposit in the biliary ducts which were collapsed and free from bile.

was refused by the patient, as she had nearly died from a previous one. In May, 1930, under spinal and local anesthesia, the old scar was excised, adhesions separated, and a careful search for the hepatic and common ducts made well into the separated notch of the liver. The exposed ducts were small,



Fig. 523.—Case X. Acholic jaundice. Nodular collection of mononuclear cells in the vicinity of a bile duct (Dr. F. W. Konzelman).



suppression of biliary function may follow an obstructive jaundice. Dilated ducts or ducts containing bile were not demonstrated at the operation or at the autopsy, and in the first patient not only did no bile escape on cutting into the liver during operation, but on blotting the cut surface no yellow staining was observed. The condition is a lamentably hopeless one. It emphasizes the importance of early operative relief for obstructive jaundice and the desirability of reoperations should obstructive symptoms develop after operations involving the biliary ducts.

Comment.—Here are two tragedies due to cholecystectomy. The great potential dangers of this operation have not been sufficiently emphasized. Hundreds of serious accidents are unrecorded—accidents which are not uncommon with the tyro in biliary surgery, but which also occur at the hands of the expert surgeon. What surgeon of experience has not had them? The first cholecystectomy was by a surgeon of large experience who had devoted years to the study of the biliary tract, yet violent hemorrhage during what promised to be a simple operation upon a thin young woman nearly resulted in a death upon the operating table, led to a number of dangerous postoperative complications and at last to adhesions that obstructed biliary flow and finally obliterated all biliary secretion. The second accident was probably due to the inexperience of an operator doing one of his first cholecystectomies. The first lesson is that with or without experience and skill the operation of cholecystectomy should not be regarded lightly. The second lesson, and this comes to me personally at this time, is not to delay reoperation when jaundice occurs after cholecystectomy or an anastomosis for biliary obstruction. To save the liver from an irretrievable loss of function I should have urged operation for the first patient when the jaundice returned, and the formation of a new anastomosis between the bile ducts and the gastro-intestinal tract. In obstructive jaundice the operator expects to find dilated or thickened bile ducts. That he may find empty atrophic ducts, useless for purposes of anastomosis, is shown by the above 2 cases. With obstruction of the ureter two things may happen. If the obstruction is complete and permanent, urinary excretion ceases and degeneration, atrophy, and permanent loss of function of the kidney occurs. If the obstruction is partial or intermittent, the type of urinary excretion may be modified, but the pelvis of the kidney and the proximal portion of the ureter usually show marked dilatation and hyperplasia. Similar changes occur in glandular organs having ducts. For example, ligature of Stenon's duct has been used to arrest the function of the parotid gland. This secondary loss of function is not generally appreciated in regard to liver. These cases illustrate that a fatal

ARTERIOVENOUS COMMUNICATION BETWEEN THE FEMORAL ARTERY AND VEIN. INCREASE IN SYMPTOMS, HEMORRHAGES AND THREATENED GANGRENE FOLLOWING THREE OPERATIONS INCLUDING LIGATION OF THE FEMORAL ARTERY AND OF THE VEIN. QUADRUPLE LIGATION AND EXCISION WITH GREAT IMPROVEMENT; SECONDARY TROUBLE-SOME VARICES RELIEVED BY SCLEROSING INJECTIONS

Case XII.—C. D., male age twenty three years. In 1923 when the patient was sixteen years old an automatic pistol he was carrying in his front trouser pocket discharged the bullet passing through the left thigh. An arteriovenous aneurysm formed for which an operation was done. A year later the leg was swollen and cyanotic and a hemorrhagic ulcer had formed at the junction of the middle and lower third of the leg. At a second hospital two operations were performed with increase in the symptoms and four hemorrhages from the ulcers of the leg have occurred. In November 1923 the patient entered the Temple University Hospital. The left leg was greatly swollen, cyanotic, and ulcerated. There was marked pulsation extending from the middle of the thigh to the toes. The patient had been unable to walk upon the leg since the second operation. The left border of the heart was 25 cm. lateral to the midclavicular line the right border about 12 mm. lateral to the right sternal line. The apex beat was in the fifth interspace

arteriovenous varix between femoral artery and vein excised. Evidence found of previous ligation of femoral artery proximal to the opening and of the femoral vein distal to the opening. The leg which was about three times the normal size had reduced one half at the completion of the operation. The patient had an uncomplicated convalescence and was discharged on the tenth day after operation. In May 1930 the patient returned complaining of pain and swelling in the legs on exertion due to large varicose veins. There was no evidence of an arteriovenous communication. Under sclerosing injections of dichloride of mercury and quinine and urethane without confinement to bed the condition has rapidly improved and as you now observe the patient is able to walk about without discomfort and the leg although pigmented is free from swelling.

Comment. This case well illustrates operative errors not infrequently made in treating arteriovenous communications,

from a failure to appreciate the hydrodynamics of the condition. Side to side arteriovenous communications result in dilatation of the communicating veins with or without the production of a true or false intervening sac. Endothelium from the vein soon lines the communicating channel so that coagula within the sac or in the dilated veins are unusual. There is little tendency toward spontaneous cure. The arteriovenous fistula causes a marked fall in blood pressure and a decrease in pulse rate (Bramham's bradycardia). These factors together with the greatly increased capacity of the dilated veins result in a compensatory increase in the total blood volume and an enlargement of the heart as is well shown in this patient. From the larger fistulas a dilatation of the heart which progresses to myocardial failure is not unusual. Leriche and Stulz have shown that even after closure of the fistulous opening the enlarged heart does not return to normal. It is evident therefore that the abnormal communication should be eliminated as soon as possible to prevent serious damage to the heart. An end to end communication of an artery and vein lying in the direction of vascular flow is not however followed by enlargement of the vein or artery nor does it appear to produce a strain upon the heart. This type rarely results from accident. The local symptoms of a side to side arteriovenous communication are a thrill and bruit, which are most intense during systole and directly over the site of the lesion. When the fistula is closed by digital compression there is a transient rise in blood pressure and fall in pulse rate. Blood removed from the tributary veins shows of course a relatively high oxygen content. The affected limb increases greatly in size. The temperature of the part is higher than normal near the fistula and lower distally. The veins greatly dilate and thicken their valves become incompetent and they carry a marked pulsation to the fingers or toes. Varying degrees of pruritis are present and as the normal circulation is reversed by the forcing back of the venous blood in the veins degenerative and fibrotic changes occur and may result in ulceration, hemorrhage, necrosis and gangrene. If as in the patient presented the artery is ligated proximal to the anastomosis arterial blood

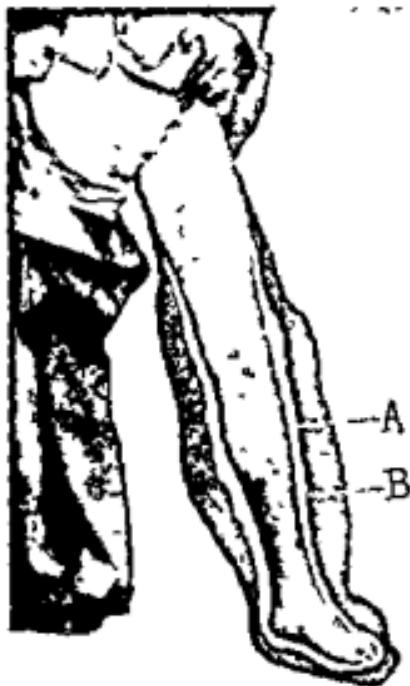

Fig. 526—Case XII. Arteriovenous communication from gunshot wound of the thigh, the dark area illustrating the enormous swelling of the leg following ligation of the femoral artery and vein. *A*, The residual swelling from varicose veins after radical excision of the aneurysm, and *B*, the final condition, after injecting sclerosing solutions into the veins.

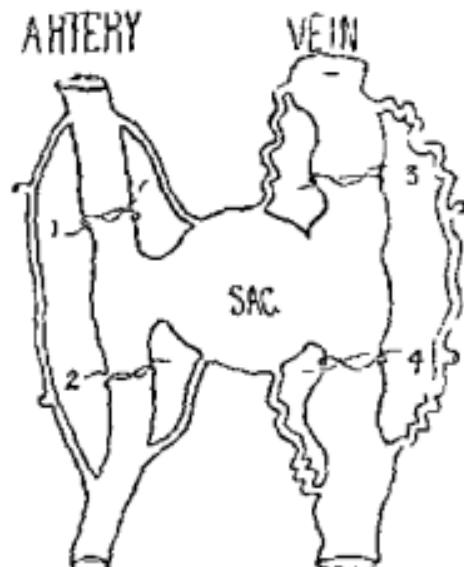

Fig. 527—Case XII. Diagram of arteriovenous aneurysm showing the relations of the sac to the artery and vein. The numbers in this case were 1, 2, 3, 4, and 5.

from a failure to appreciate the hydrodynamics of the condition. Side to side arteriovenous communications result in dilatation of the communicating veins with or without the production of a true or false intervening sac. Endothelium from the vein soon lines the communicating channel so that coagula within the sac or in the dilated veins are unusual. There is little tendency toward spontaneous cure. The arteriovenous fistula causes a marked fall in blood pressure and a decrease in pulse rate (Brigham's bradycardia). These factors together with the greatly increased capacity of the dilated veins result in a compensatory increase in the total blood volume and an enlargement of the heart as is well shown in this patient. From the larger fistulas a dilatation of the heart which progresses to myocardial failure is not unusual. Leriche and Stutz have shown that even after closure of the fistulous opening the enlarged heart does not return to normal. It is evident, therefore, that the abnormal communication should be eliminated as soon as possible to prevent serious damage to the heart. An end to end communication of an artery and vein lying in the direction of vascular flow is not however followed by enlargement of the vein or artery, nor does it appear to produce a strain upon the heart. This type rarely results from accident. The local symptoms of a side to side arteriovenous communication are a thrill and bruit, which are most intense during systole and directly over the site of the lesion. When the fistula is closed by digital compression there is a transient rise in blood pressure and fall in pulse rate. Blood removed from the tributary veins shows of course a relatively high oxygen content. The affected limb increases greatly in size. The temperature of the part is higher than normal near the fistula and lower distally. The veins greatly dilate and thicken their valves become incompetent and they carry a marked pulsation to the fingers or toes. Varying degrees of pain are present and as the normal circulation is reversed by the forcing back of the venous blood in the veins degenerative and fibrotic changes occur and may result in ulceration, hemorrhage, necrosis and gangrene. If as in the patient presented the artery is ligated proximal to the anastomosis arterial blood

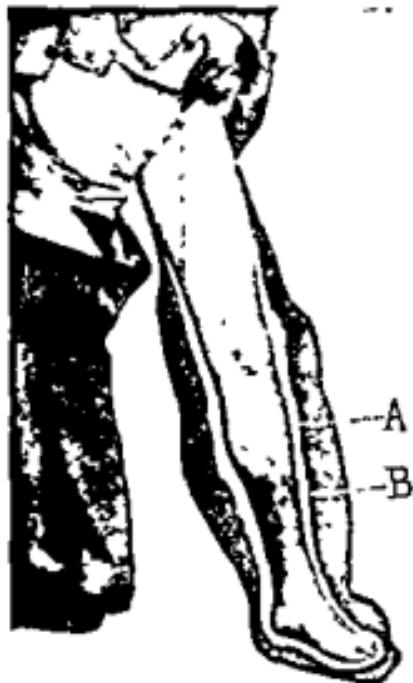

Fig 526—Case XII Arteriovenous communication from gunshot wound of the thigh, the dark area illustrating the enormous swelling of the leg following ligation of the femoral artery and vein. A, The residual swelling from varicose veins after radical excision of the aneurysm, and B, the final condition, after injecting sclerosing solutions into the veins

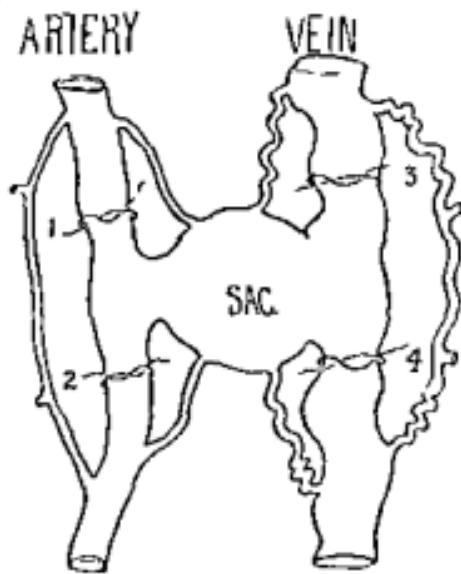

Fig 527—Case XII Diagram of arteriovenous aneurysm showing collateral circulation and illustrating why the symptoms in this case were not improved by a ligation at 1 and increased by a ligation at 4. It is obvious that the condition would not be relieved by ligations at 1, 2, 3 and 4

from a failure to appreciate the hydrodynamics of the condition. Side to side arteriovenous communications result in dilatation of the communicating veins with or without the production of a true or false intervening sac. Endothelium from the vein soon lines the communicating channel so that coagula within the sac or in the dilated veins are unusual. There is little tendency toward spontaneous cure. The arteriovenous fistula causes a marked fall in blood pressure and a decrease in pulse rate (Branham's bradycardia). These factors together with the greatly increased capacity of the dilated veins result in a compensatory increase in the total blood volume and an enlargement of the heart as is well shown in this patient. From the larger fistulas a dilatation of the heart which progresses to myocardial failure is not unusual. Larche and Stulz have shown that even after closure of the fistulous opening the enlarged heart does not return to normal. It is evident therefore that the abnormal communication should be eliminated as soon as possible to prevent serious damage to the heart. An end to end communication of an artery and vein lying in the direction of vascular flow is not however followed by enlargement of the vein or artery, nor does it appear to produce a strain upon the heart. This type rarely results from accident. The local symptoms of a side to side arteriovenous communication are a thrill and bruit, which are most intense during systole and directly over the site of the lesion. When the fistula is closed by digital compression there is a transient rise in blood pressure and fall in pulse rate. Blood removed from the tributary veins shows of course a relatively high oxygen content. The affected limb increases greatly in size. The temperature of the part is higher than normal near the fistula and lower distally. The veins greatly dilate and thicken their valves become incompetent and they carry a marked pulsation to the fingers or toes. Varying degrees of pain are present and as the normal circulation is reversed by the forcing back of the venous blood in the veins degenerative and fibrotic changes occur and may result in ulceration, hemorrhage, necrosis and gangrene. If as in the patient presented the artery is ligated proximal to the anastomosis arterial blood

entering the artery by collateral channels distal to the opening passes in the line of least resistance, back into the veins through the false opening and returns to the body. The limb, therefore, is continuously bled of arterial blood, the veins continue to engorge, and the venous circulation is largely blocked. Obviously the tendency toward gangrene is increased by the ligation. A single proximal ligation of the involved artery, therefore, should never be used. The ligation of the vein distal to the opening is also without merit, owing to the widespread venous anastomoses.

The prognosis of the condition without operation is unfavorable. While rarely with a small fistula spontaneous closure may occur in the early months, the tendency is to enlargement of the opening, progressive embarrassment of circulation, and finally death from failure of the dilated heart. The perforation of a small aneurysm of the base of the aorta into the contiguous descending vena cava may even be followed by death from cerebral change in seven to nine days.

The ideal treatment of an arteriovenous communication is to separate the artery and vein, carefully close the two openings by suture, and to interpose a layer of living soft tissue between the vessels to prevent recurrence. Matas suggested that the opening be exposed by an incision in the vein, closed by suture, and the edges of the opening in the vein finally united. Another method is to resect the involved portions of the artery and vein with end-to-end arterial and venous anastomosis. As a rule, these more ideal methods are difficult or not very feasible in the individual case, and the usual operative treatment has been a quadruple ligation of the artery and vein, the ligatures being

^{REVISION}
has given satisfactory results and, as Makins has emphasized, there is less danger of gangrene when the vein as well as the artery

is ligated than when the artery alone is tied. It should be remembered that the elimination of a fistula may precipitate cardiac decompensation from overdistention of an already dilated heart so that the surgeon during the course of the operation should be prepared for a prompt venesection to remove the excess of blood which has accumulated in the body during the period of existence of the fistula. As the diastolic pressure increases after closure of the fistula prolonged care to prevent secondary myocardial strain is also advisable.

To avoid infection and possible secondary hemorrhage three months if possible should elapse after closure of the original wound before the operation is attempted. At times to avoid delay, a granulating wound surface may be sterilized as we have previously described by a saturated solution of zinc chloride excised and the operation then completed without infection and with little delay.

The possibility of residual disability from the great dilatation of veins and their incompetent valves is well illustrated in this patient. Sclerosing injections here proved very helpful. To obliterate varicose veins we have for a number of years used with satisfaction a 1:1000 solution of bichloride of mercury. If not over 10 cc (0.1 Gm $\frac{1}{6}$ grain) of the bichloride are used at one time no ill effect from the mercury is to be expected. Unless leakage outside of the vein occurs the injection is painless and the secondary local reaction is mild in character. For the larger veins 1 cc of a 1:100 solution of the bichloride may be injected under protection of elastic bands. For huge veins the quinine urethane solution (quinine hydrochloride 0.26 urethane 0.13 distilled water to make 2 cc) is a more powerful coagulant but produces a more intense secondary reaction. From 0.25 to 2 cc are injected.

HYPEREXTENSION OF HAND AND FINGERS FROM A BURN. CORRECTION BY A SINGLE PEDICLED SKIN AND FASCIAL FLAP FROM ANTERIOR ABDOMINAL WALL

Case XIII—Miss M. K., age thirty two years. In February 1929 while working in a laundry the left hand and forearm were caught in an automatic electric presser producing a third degree burn involving the dorsum of the hand and forearm. This injury resulted in a broad keloid scar extending from the upper third of the forearm to the fingers. By cicatricial contraction the hand and fingers were hyperextended at a right angle to the forearm. The wrist was fixed. Two fingers were partially dislocated. With the exception of limited movement in the little finger the patient could not move the fingers. A limited degree of abduction of the thumb was present. In September 1929 excision of the scar with plastic sliding of the adjacent skin reduced, but



Fig. 528—Case XIII. Single pedicled flap from abdomen to hand for deformity and dislocation of two fingers due to the deep scars from a burn.

did not overcome the deformity. By persistent elastic traction the wrist became straight and 20 to 30 degree extension and flexion were obtained. There was no motion in the proximal joints of the fingers and the hand remained useless as far as work was concerned. In April 1930 the scar was excised in a large broad flap pedicled above raised from the upper abdomen and sutured over the defect. The flap united perfectly and the pedicle of the flap was divided in about ten days.

Comment—Deep burns involving the back of the hand are not unusual in laundresses, who have their hands caught be-

tween the heated rollers of a mangle. The extensor apparatus of the fingers and hand usually is involved and the joints may be invaded. The elasticity of a large thick pedicled flap from the abdomen may be utilized to replace the destroyed tendons, restoring by its elasticity extensor power to the fingers. We have also seen motion return even to the small opened joints of the fingers under such a flap. In this case the extensor tendons were not destroyed, but were unable to properly function under the scar.

PIGMENTATION OF THE FACE FROM THE INSTILLATION OF ARGYROL IN THE CONJUNCTIVAL SAC

Case XIV—Miss M. G. age twenty-one years had a right sided dacryocystitis at the age of six which was treated by incision and the instillation of argyrol. After several days a large dark stain was observed on the lower lid which has persisted without apparent change for the past fifteen years.



Fig. 529—Case XIV. Illustrating the pigmentation of the skin of the face from the use of argyrol in the treatment of dacryocystitis.

Comment This patient with the large bluish pigmentation of the right lower lid illustrates the danger from instillation of silver preparations into the conjunctival sac or in wounds about the face. The oxidized silver may be permanently fixed in the skin and subcutaneous tissues. The patient gives the appearance of a chronic black eye. By tattooing with certain destructive chemicals which already has been tried in this case, the superficial particles may be removed and the intensity of the discoloration reduced. The pigment however lies deep in the subcutaneous fascia and for complete obliteration of the stain

we will infiltrate the subcutaneous tissues with a 1 per cent solution of procaine, excise the pigmented portion of the skin of the lower lid and, with wide undercutting to avoid tension or ex-tropion, slide the adjacent skin margins over the pigmented subcutaneous tissue and unite them by interrupted sutures of fine horsehair. To avoid the lachrymal duct we will not attempt to excise the deeper pigmented tissues

Note.—Part of the stitches were removed on the third day and part about the sixth day, and a nonpigmented linear scar remained.

CLINIC OF DR JOHN H JOPSON

DR NORMAN S ROTHSCHILD ASSOCIATE SURGEON,
GRADUATE HOSPITAL, UNIVERSITY OF PENNSYLVANIA

OPEN SAFETY PIN IN FOURTH PORTION OF DUODENUM

This patient Y S, ten months old was referred from the Chevalier Jackson Bronchoscopic Clinic of the Graduate Hospital with the history of having 'swallowed' an open safety pin on July 30, 1928. The open pin went on down the throat and her mother noticed some redness around the eyes, as though there was some slight discomfort in swallowing the object. A physician was consulted who suggested a "dry diet," which would probably help in the passage of the pin. This was of no avail. Five days after the accident an x-ray examination revealed what was diagnosed as an open safety pin in the stomach about one inch above the navel. This diagnosis was made from films showing the anteroposterior view only. At weekly intervals x-ray examinations were made showing the pin in the same position. No symptoms developed except cough and the child seems to be perfectly normal and healthy. The child was then sent to Dr Jackson with the above diagnosis.

x-Ray examination on September 24 1928 at this hospital by Dr J G Cohen revealed an open medium sized safety pin in the duodenum just at the duodenojejunal junction the clasp pointed cephalad and the spring caudad.

On September 26 1928 Dr Cohen reported 'Examination made today reveals the safety pin to be practically in the same identical position as examination of the films shows that were made August 4 1928 elsewhere. These findings would indicate that there has been no change in the position of the pin since the first examination (Fig 530)

On September 28, 1928, under ether anesthesia, an upper right rectus incision $2\frac{1}{2}$ inches in length was made into the peritoneal cavity. The stomach and transverse colon were lifted upward, the duodenum was located and the pin palpated in its distal portion just proximal to the duodenojejunal flexure. The first portion of the jejunum was drawn forward and to the left, a thin veil of peritoneum was divided at its base to partly

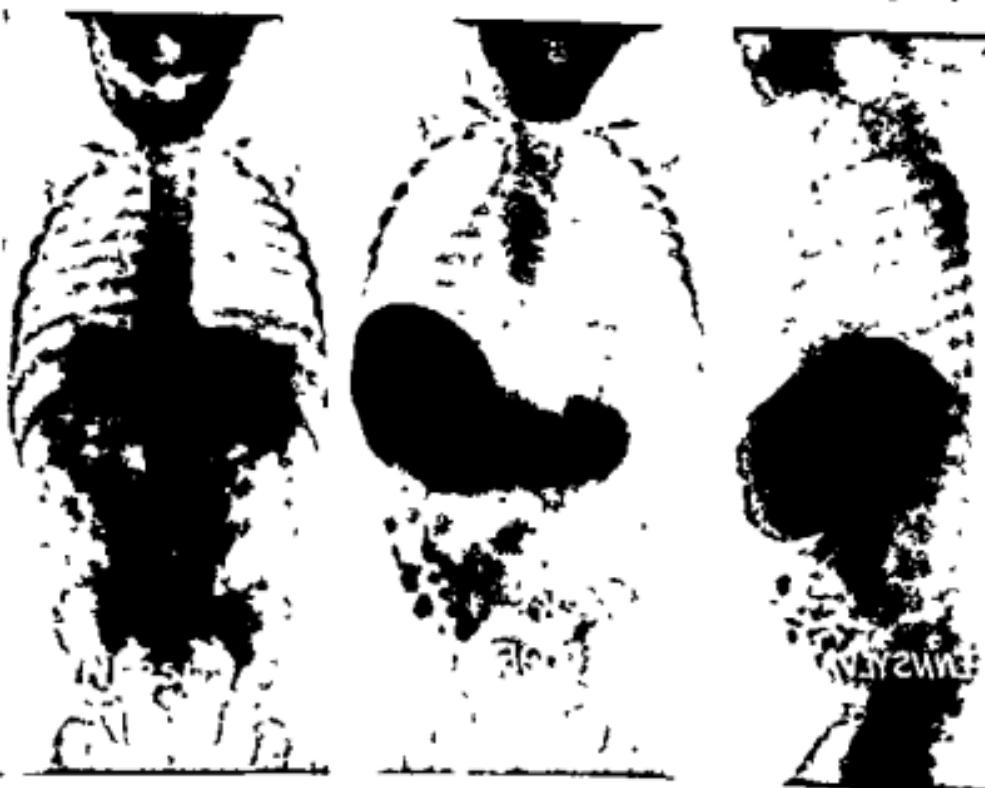

Fig. 530.—X-Rays of safety pin in the duodenum

mobilize it, the pin was coaxed downward by gentle manipulation into the jejunum, 3 to 4 inches below its junction with the duodenum. The pin was then snapped shut in the unopened bowel, its closed end pressed against the wall of the intestine. A fine linen purse string suture was inserted into the wall at this point. The wall was nicked over the pin, which was extracted with forceps and the purse string suture tied. Another transverse line of fine linen suture was applied over the opening in the bowel. The abdominal wound was closed without drainage.

Postoperative convalescence was uneventful and the patient was discharged fifteen days after operation.

Three points may be stressed. First, repeated x-ray examination in two planes, anteroposterior and lateral were necessary to determine the exact location of the pin. Although it was thought to be in the stomach before admission to this hospital this was definitely excluded by our x-ray examination, and its correct position determined. Second the longer an object, as a pin remains in the intestinal tract the greater is the probability of it causing ulceration and perforation. This is especially true if it is lodged. This is a real danger, as Dr Jackson stressed in this case. Third the removal of the pin should be done through the jejunum if the pin be in the duodenum because of the difficulty of approach to, and exposure of the duodenum in its retroperitoneal portion and the possibility of a duodenal leakage resulting from an opening in this region.

On September 28, 1928, under ether anesthesia, an upper right rectus incision $2\frac{1}{2}$ inches in length was made into the peritoneal cavity. The stomach and transverse colon were lifted upward, the duodenum was located and the pin palpated in its distal portion just proximal to the duodenojejunal flexure. The first portion of the jejunum was drawn forward and to the left, a thin veil of peritoneum was divided at its base to partly



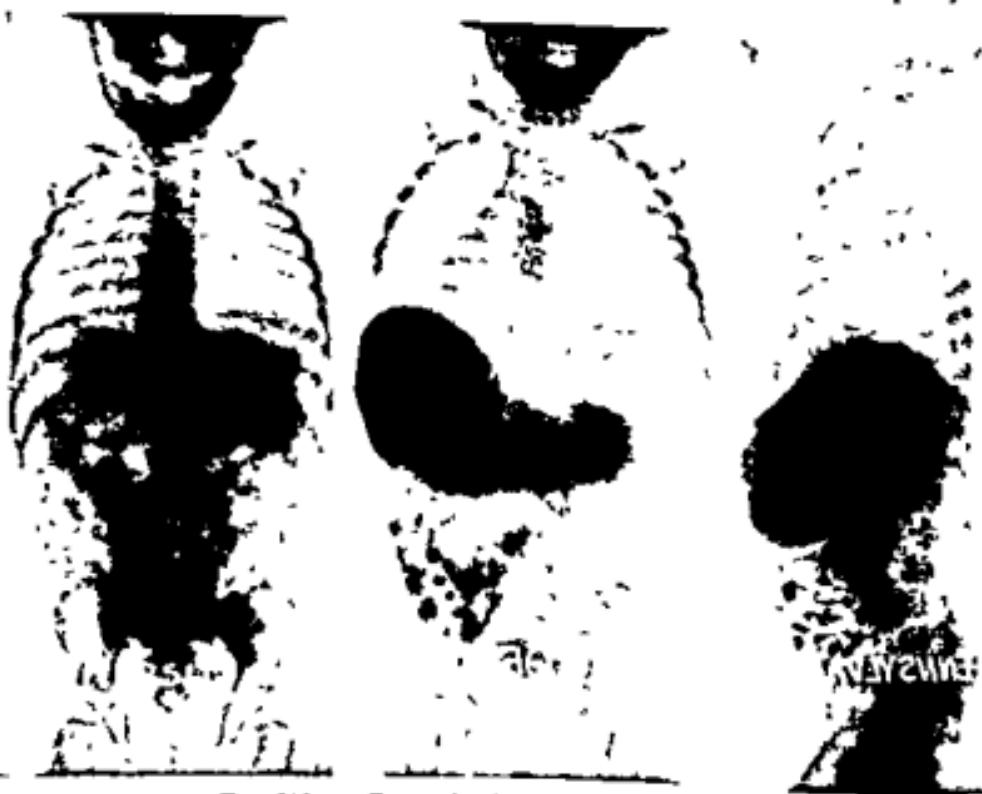

Fig. 530.—X-Rays of safety pin in the duodenum

mobilize it, the pin was coaxed downward by gentle manipulation into the jejunum, 3 to 4 inches below its junction with the duodenum. The pin was then snapped shut in the unopened bowel, its closed end pressed against the wall of the intestine. A fine linen purse string suture was inserted into the wall at this point. The wall was nicked over the pin, which was extracted with forceps and the purse string suture tied. Another transverse line of fine linen suture was applied over the opening in the bowel. The abdominal wound was closed without drainage.

Postoperative convalescence was uneventful and the patient was discharged fifteen days after operation.

Three points may be stressed. First, repeated x-ray examination in two planes anteroposterior and lateral, were necessary to determine the exact location of the pin. Although it was thought to be in the stomach before admission to this hospital, this was definitely excluded by our x-ray examination, and its correct position determined. Second, the longer an object as a pin remains in the intestinal tract, the greater is the probability of it causing ulceration and perforation. This is especially true if it is lodged. This is a real danger, as Dr. Jackson stressed in this case. Third, the removal of the pin should be done through the jejunum if the pin be in the duodenum because of the difficulty of approach to, and exposure of the duodenum in its retroperitoneal portion and the possibility of a duodenal leakage resulting from an opening in this region.

CHRONIC EMPYEMA TREATED BY THE MULTIPLE STAGE (KELLER) METHOD

This patient B B nineteen years old was transferred from the Jackson service with the following medical history. Four years ago patient had pneumonia which was followed by an empyema of the left pleural cavity. Two years later she developed an empyema necessitatis pointing in the third interspace 1 inch to the left of the sternal border. Resection of the eighth rib posterior axillary line was performed then. How long it drained the patient is unable to say.

On examination the patient is a thin white female weighing 72 pounds the picture of a victim of long standing suppurative process. The chest is badly deformed with a marked retraction of the left side. Thoracotomy scar at left base. Internally a draining sinus in the third interspace 1 inch from the left sternal border. Expansion of the left chest is practically absent. Tactile fremitus absent posteriorly and over lower half of anterior chest. Percussion note over left lung flat except at left upper anterior portion which shows dull tympany (compressed lung). Breath sounds absent over flat area. Harsh bronchovesicular sounds over compressed lung. Right chest shows dull percussion note harsh bronchovesicular breathing and many rales from apex to base. Posteriorly below the angle of the right scapula is an area of either consolidation around a terminal bronchus or a small cavity. The heart is markedly displaced to the right. The apex is found in the fourth interspace the right border is 10 cm to the right of the midsternal line. The left border could not be determined. Muscle quality toxic no irregularities no murmurs pulmonic second sound accentuated.

Abdominal examination shows slightly enlarged liver probably amylo 1. The kidneys and spleen could not be palpated. The fingers and toes were markedly clubbed.

The blood count showed a moderate anemia while the urine

was negative. A smear from the sinus of the empyema necessitatis showed nonhemolytic streptococcus and *Bacilli coli*.

x-Ray examination by Dr. J. G. Cohen was as follows: "There is an empyema of the left pleural cavity with very marked thickening of the pleura, compression of whatever lung structure there is left, mostly in the upper lobe, and deviation of the heart, trachea, and mediastinum to the right. There is also probably a purulent bronchitis of the right lower lobe bronchi. There is



Fig. 531.—Chronic empyema before operation. The heart is in the right side of the chest.

a section of the rib removed from the ninth rib posteriorly in the midaxillary line, approximately 6 cm in length. There is a small amount of air present also in the lower portion of the left pleural cavity. There is a swelling just to the left of the lower portion of the sternum, which has probably resulted in an osteomyelitis of the sternum, but which we cannot demonstrate roentgenologically (Fig. 531)."

This type of chronic nontuberculous empyema has been treated by us by the method described by Col W. F. Keller. It is a graded operation, combining the advantages of this type of operation with open treatment of the infected cavity, Carrel Dakin sterilization, plus blood transfusion, heliotherapy, etc., as indicated.

It is done in multiple stages. The first stage consists of resection of one or two ribs in the posterior axillary line with exploration of the empyema cavity. Pockets are broken through



Fig. 532.—The Ira nage tube and Dakin tubes in the cavity.

and allowed to drain into the main cavity. Tubes are inserted into the cavity and the cavity is dakinized (Fig. 532). Smears and cultures are taken at intervals and when the bacterial count has fallen to a low level and the patient's condition is favorable, the second stage operation is performed. This consists of the resection of the ribs which form the roof of the cavity, removing from 6 to 8 cm. of each rib. The muscles covering the ribs are

first dissected free by a curved incision of the overlying tissues and the edges of the skin are sutured over these muscles to protect them, leaving the cavity exposed. The cavity is then packed with Dakin gauze. This is removed in forty-eight hours, Carrel-Dakin tubes are inserted, and dakinization is again started. This is continued until bacterial count is again low. Blood transfusion and other appropriate measures are used as indicated. X-Rays are taken at various times to give additional information as to lung expansion and sinus contraction. The third stage consists of the release of the muscles, freeing the skin which has been sutured to the muscles, and decortication of the lung in some cases. The muscles are allowed to drop into the cavity and are sutured to the lung if possible. The skin is closed with but a single rubber tube drain.

At times this technic has to be modified. The second stage, the resection of the ribs forming the roof of the cavity, may have to be done at two or more sittings because of the condition of the patient. All the operations are started under local anesthesia and are usually supplemented with gas and oxygen. Blood pressure estimations are made at frequent intervals during the operation.

On April 1, 1929, the first stage was performed. The ninth rib in the posterior axillary line was resected and a large amount of pus evacuated. The old anterior sinus was explored by probe and found to communicate with the main cavity. One fenestrated rubber tube was inserted into the cavity.

On June 8, 1929, the sixth, seventh, and eighth ribs were resected for a distance of 6 cm in the lateral area. The muscles were retracted and the skin sutured over the muscles. This protects them from infection and fibrosis. The cavity was treated by dakinization.

Figure 533, x-ray examination on August 21, 1929, after the injection of a sodium iodide solution and with the patient in the erect and Trendelenburg position, showed a chronic empyema cavity in the left chest, being about 20 cm long and about 3 cm in the transverse diameter and 4 cm in the horizontal dimension. The parietal pleura over the entire left lung was very

thick. There had been a very notable decrease in its size since the previous examination.

On September 23, 1929, the remaining portion of the roof of the cavity was removed, the muscles released, the lung partially decorticated and the skin freed from the muscles and sutured. One rubber tube drain was used. The patient reacted very well.



Fig. 511. This x-ray was taken in the Trendelenburg position. The lower part of the cavity contains air.

from the operation but remained in the hospital until the Christmas holidays. She had a small sinus at the site of drainage with very little discharge.

She returned on April 6, 1930, and on April 14th the small fistulous tract remaining at the drainage opening was excised and the wound sutured. The wound healed without complica-

first dissected free by a curved incision of the overlying tissues and the edges of the skin are sutured over these muscles to protect them, leaving the cavity exposed. The cavity is then packed with Dakin gauze. This is removed in forty-eight hours, Carrel-Dakin tubes are inserted, and dakinization is again started. This is continued until bacterial count is again low. Blood transfusion and other appropriate measures are used as indicated. X-Rays are taken at various times to give additional information as to lung expansion and sinus contraction. The third stage consists of the release of the muscles, freeing the skin which has been sutured to the muscles, and decortication of the lung in some cases. The muscles are allowed to drop into the cavity and are sutured to the lung if possible. The skin is closed with but a single rubber tube drain.

At times this technic has to be modified. The second stage, the resection of the ribs forming the roof of the cavity, may have to be done at two or more sittings because of the condition of the patient. All the operations are started under local anesthesia and are usually supplemented with gas and oxygen. Blood pressure estimations are made at frequent intervals during the operation.

On April 1, 1929, the first stage was performed. The ninth rib in the posterior axillary line was resected and a large amount of pus evacuated. The old anterior sinus was explored by probe and found to communicate with the main cavity. One fenestrated rubber tube was inserted into the cavity.

On June 8, 1929, the sixth, seventh, and eighth ribs were resected for a distance of 6 cm in the lateral area. The muscles were retracted and the skin sutured over the muscles. This protects them from infection and fibrosis. The cavity was treated by dakinization.

Figure 533, x-ray examination on August 21, 1929, after the injection of a sodium iodide solution and with the patient in the erect and Trendelenburg position showed a chronic empyema cavity in the left chest, being about 20 cm long and about 3 cm in the transverse diameter and 4 cm in the horizontal dimension. The parietal pleura over the entire left lung was very

thick. There had been a very notable decrease in its size since the previous examination.

On September 23, 1929 the remaining portion of the roof of the cavity was removed the muscles released the lung partially decorticated and the skin freed from the muscles and sutured. One rubber tube drain was used. The patient reacted very well.



Fig. 533.—This x-ray was taken in the Trendelenburg position. The lower portion of the cavity contains air.

from the operation but remained in the hospital until the Christmas holidays. She had a small sinus at the site of drainage with very little discharge.

She returned on April 6, 1930 and on April 14th the small fistulous tract remaining at the drainage opening was excised and the wound sutured. The wound healed without complica-



Fig. 534—x-Ray showing complete obliteration of cavity



Fig. 535—As patient appears today

tion and the patient was discharged on May 11th (Figs 534, 535)

It is well recognized that in these cases of chronic nontuberculous empyema that the compressed lung will rarely expand because of the dense adhesions and that obliteration of the cavity, with or without preliminary and continuous sterilization is the only method of cure. There are of course several well recognized standard methods of accomplishing this end. The method we have briefly sketched embracing the principle of operation in several stages graded to the strength of the patient and permitting discontinuance at any time, is of life saving importance. For a full appreciation of the problem and the methods employed to meet it one should study the contributions which Col Keller has made on this subject.



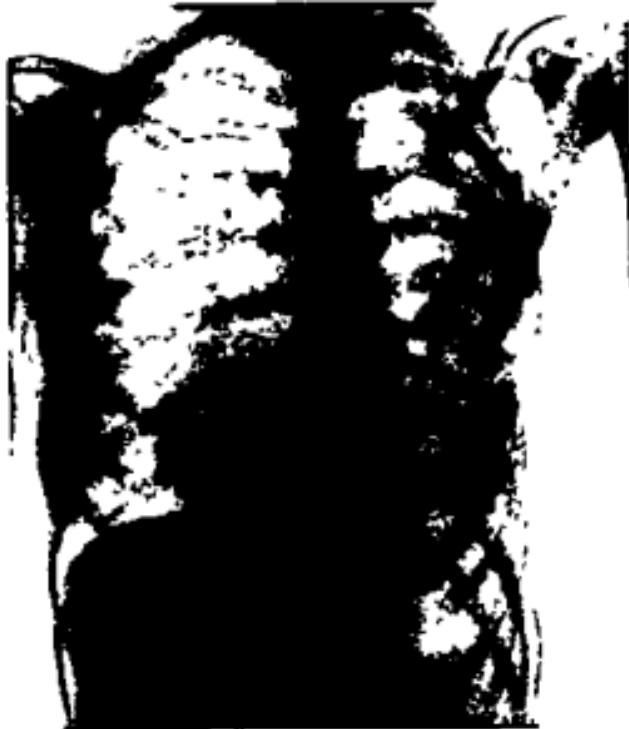

Fig. 534 —x-Ray showing complete obliteration of cavity



Fig. 535 —As patient appears today

CARCINOMA OF THE COLON TREATED BY THE MIKULICZ TECHNIC

Case I—Male forty years, transferred from the service of Dr. George Morris Piersol, with chief complaint of weakness. He stated that five months before admission he had taken some Epsom salts and had a watery stool containing blood. This was not repeated and no medical aid was sought. A month later he suffered an attack of grippe from which he never entirely recovered. Two weeks after the grippe and because of the weakness, he consulted a physician. A peptic ulcer was suspected and he was placed on a diet for three weeks. There was no improvement. With exertion he complained of dyspnea and vertigo and a tightening sensation in his abdomen. In the past three months he has had intermittent diarrhea. There is no history of loss of weight.

Physical examination reveals a well nourished male, who is exceptionally pale. The abdominal examination reveals a hypersensitive area in the epigastric region, but no palpable tumors. After the bowels had been cleansed by purgatives and enemas a tumor mass was palpable in the upper portion of the umbilical region a little to the right of the midline. The blood count was hemoglobin 55 per cent, red blood cells, 4,000,000. The stools were repeatedly positive for occult blood. The x-ray examination revealed a carcinoma of the transverse colon in the midportion. Repeated blood counts showed a progressive anemia, other laboratory findings were negative.

The history of diarrhea and the progressive anemia made one consider the diagnosis of tumor of the large intestine in the ascending or transverse colon, which was verified by the x-ray findings (Fig. 536).

After the customary preparation and colonic irrigations for two days, the first stage of the Mikulicz operation was performed on April 1, 1929. In all our cases the bowel has been resected after mobilization as part of the first

vessel

Twenty four hours after this operation the patient developed acute

distension of the abdomen.

1

1

twelve hours. The intake and the output from the stomach were carefully measured and in order to prevent alkalosis normal saline, 1,000 cc., was given hypodermically every six hours. After twenty four hours the distention and vomiting had ceased. Small quantities of water were given and retained. The *Jutte tube* was clamped and finally withdrawn after forty eight hours. The patient's general condition was excellent.

CARCINOMA OF THE COLON TREATED BY THE MIKULICZ TECHNIC

Case I.—Male, forty years transferred from the service of Dr. George Morris Piersol, with chief complaint of weakness. He stated that five months before admission he had taken some epsom salts and had a watery stool containing blood. This was not repeated and no medical aid was sought. A month later he suffered an attack of grippe from which he never entirely recovered. Two weeks after the grippe and because of the weakness he consulted a physician. A peptic ulcer was suspected and he was placed on a diet for three weeks. There was no improvement. With exertion he complained of dyspnea and vertigo and a tightening sensation in his abdomen. In the past three months he has had intermittent diarrhea. There is no history of loss of weight.

Physical examination reveals a well nourished male, who is exceptionally pale. The abdominal examination reveals a hypersensitive area in the epigastric region, but no palpable tumors. After the bowels had been cleansed

portion

od count

** were re

d a car

cinoma of the transverse colon in the midportion. Repeated blood counts showed a progressive anemia, other laboratory findings were negative.

The history of diarrhea and the progressive anemia made one consider the diagnosis of tumor of the large intestine, in the ascending or transverse

44461

Twenty four hours after this operation the patient developed acute

twelve hours. The intake and the output from the stomach were carefully measured and in order to prevent alkalosis normal saline, 1000 cc. was given

* * * * * patient's general condition was excellent

Paul's tube was removed in six days. Bowel movements were occurring daily through the proximal loop. Daily irrigations of the bowel were made. Two weeks after the first stage a Dupuytren's clamp was applied to the spur and in five days it was destroyed. Six weeks after the first operation closure of the colostomy was performed. There was slight leakage from the wound, which had been adequately drained. Four days later the patient had bowel movement per rectum. The discharge from two small sinuses in the wound



Fig. 536.—Showing the involved portion of the transverse colon

metastasis. The patient remains in perfect health and has been examined recently in this clinic.

Case II.—Female, age fifty-seven years, was admitted to the service of Dr. H. L. Bockus with the chief complaint of diarrhea. Patient stated that

she was well until two years ago, when she had several rather severe hemorrhages from the bowel. Some weeks later she had another hemorrhage, followed by diarrhea. Diarrhea was associated with gripping pain and has persisted until the present time. She has five to eight movements a day associated with severe burning. No severe hemorrhage had occurred since the onset of the diarrhea. She has not lost any weight. Examination revealed a fairly well nourished female, showing a moderate anemia. The abdomen showed no evidence of obstruction by way of distention. There is a small, hard movable tumor palpable just above Poupart's ligament on the left side. There are no palpable inguinal nodes. There is no evidence of malignancy elsewhere.

Laboratory examinations showed a moderate anemia, the urine negative, the stool plus four for occult blood. X Ray examination revealed a filling defect at the rectosigmoid junction, this corresponding to the palpable mass in the abdomen.

All the unobstructed tumors of the bowel receive castor oil followed by enemas on the two following days as part of the preoperative preparation.

The first stage of Mikulicz was performed on August 10, 1928, under gas and oxygen anesthesia. The liver was found to be negative for metastasis. The lymph nodes in the mesosigmoid were enlarged and firm. After well mobilizing the bowel the sigmoid and mesentery were resected. The tumor partially obstructed the lumen. Before removal however, the peritoneum was closed and sutured to the bowel wall. A Paul tube was inserted into the proximal loop of bowel while the lower loop was closed by a purse string suture.

Thirteen days later a Dupuytren clamp was applied to the spur and removed in six days when the spur had been cut through. Two days following there was a bowel movement per rectum. This has been noticed frequently after destruction of the spur. Daily irrigations of the bowel with normal saline were resumed and one month from the first operation the second stage of the Mikulicz was performed. The prolapsed portions of the bowel were resected along with the scar tissue of the wound. The bowel edges were brought together by interrupted sutures of catgut. This line of sutures was reinforced by sutures bringing serosa to serosa. The peritoneal cavity was then opened and the bowel dropped back. The peritoneum was then sutured and the wound closed draining the fascial space. Her recovery was uneventful and the patient was discharged three weeks after final operation.

Pathologic diagnosis Adenocarcinoma

This patient has shown some evidence of metastatic involvement of the liver for the past three months and exhibits loss of weight. She must be classified as probable recurrence.

Case III—Male age fifty nine years admitted to Dr. Jopson's service with the history that for the past year and a half he has had attacks of abdominal pain associated with vomiting and obstipation. These attacks occur about once a month. Pains are severe, lasting for a few minutes then followed by a rumbling sensation in the lower abdomen, which brings relief.

Pain occurs in both sides, formerly the left, lately in the right. The abdomen becomes "hard" during the attacks. The last attack started five days before admission and was severe, associated with heart burn and vomiting, which gave relief. However, the pain persisted. Patient has vomited variable amounts daily. The vomitus is brown and sour, never fecal. Red bloody stools were noted occasionally. Tarry stools frequently follow attacks. His physician stated that he has been suffering with stones in the bladder and had 1 per cent sugar in his urine and 180 blood sugar two years ago.

Physical examination on admission revealed a well-developed male, abdomen scaphoid, no masses palpable. Peristalsis active but not hyperactive. The abdomen is somewhat tender to palpation. The evening of the day of admission the patient became distended, the distention was more marked on the right side, which came up under the hand in waves and felt like distended cecum.

This subacute obstruction responded to repeated high compound enemas and the patient's condition permitted studies to be made. The abdomen became flat and flaccid. A small hard sensitive mass could easily be detected in the upper left quadrant.

Laboratory examination showed negative urine, normal blood sugar and normal blood. X-Ray findings were as follows. First examination failed to see barium enter any portion of the large bowel. Second examination, after a compound enema, the barium filled the dilated rectum, where it is distinctly delayed and slowly fills the area about 3 inches above the crest of the ilium, in the descending colon. Patient examined twenty-four hours later, after the barium by mouth, showed an obstruction in the descending colon, no barium being noted in the rectum. Previous films taken at another hospital and diagnosed negative show the same deformed lower portion of the descending colon. This emphasizes the importance of repeated x-ray studies in order to confirm the diagnosis of a tumor of the large bowel.

He was operated upon on October 28, 1927, and a large napkin ring tumor of the descending colon 4 inches below the splenic flexures was found. The liver was negative for metastasis. The first stage of the Mikulicz opera-

* used for the passage of intestinal contents and - , " " "

of Dr. G. M. Piersol with the history that for the past year she has been very constipated and has had several attacks of lower abdominal pain associated with vomiting. Four weeks before admission she had a severe attack of pain in the lower left quadrant associated with vomiting. The pain was very severe, colicky in character and required narcotics for relief. The vomiting continued for four days. The patient failed to regain her strength after this attack. Two days before admission she had a second attack of lower left quadrant pain with distension and vomiting. Pain was not so severe as in previous attack but moved from the lower left quadrant to the umbilical region where its greatest intensity is at present. Patient has been obstinately constipated for over a year and she has lost 7 pounds in the year



Fig. 537.—X Ray showing the site of the acute obstruction at the rectosigmoid.

Physical examination revealed an undernourished anemic and somewhat toxic appearing white female who has the definite odor of acetone on her breath. The abdomen is markedly distended and tympanitic. Hyperperistalsis is present. The temperature, pulse, and respirations are normal. The urine was negative while the leukocyte count was 16,350.

Figure 537 x ray examination by flat plate and barium enema was reported as follows: abdominal film shows very marked distension of the entire large bowel and some of the coils of the small bowel with distinct dilatation of the descending colon. Barium enema showed dilatation of the sigmoid and terminal descending colon. There is an abrupt stop near the junction of the sigmoid and descending colon. We are dealing with an absolute obstruction at this time.

Pain occurs in both sides, formerly the left, lately in the right. The abdomen becomes "hard" during the attacks. The last attack started five days before admission and was severe, associated with heart burn and vomiting, which gave relief. However, the pain persisted. Patient has vomited variable amounts daily. The vomitus is brown and sour, never fecal. Red bloody stools were noted occasionally. Tarry stools frequently follow attacks. His physician stated that he has been suffering with stones in the bladder and had 1 per cent sugar in his urine and 180 blood sugar two years ago.

Physical examination on admission revealed a well-developed male, abdomen scaphoid, no masses palpable. Peristalsis active but not hyperactive. The abdomen is somewhat tender to palpation. The evening of the day of admission the patient became distended, the distention was more marked on the right side, which came up under the hand in waves and felt like distended cecum.

This subacute obstruction responded to repeated high compound enemas and the patient's condition permitted studies to be made. The abdomen became flat and flaccid. A small hard sensitive mass could easily be detected in the upper left quadrant.

Laboratory examination showed negative urine, normal blood sugar and normal blood. X Ray findings were as follows. First examination failed to see barium enter any portion of the large bowel. Second examination, after a compound enema, the barium filled the dilated rectum, where it is distinctly delayed and slowly fills the area about 3 inches above the crest of the ilium, in the descending colon. Patient examined twenty-four hours later, after the barium by mouth, showed an obstruction in the descending colon, no barium being noted in the rectum. Previous films taken at another hospital and diagnosed negative show the same deformed lower portion of the descending colon. This emphasizes the importance of repeated x ray studies in order to confirm the diagnosis of a tumor of the large bowel.

He was operated upon on October 28, 1927, and a large napkin ring tumor of the descending colon 4 inches below the splenic flexures was found. The liver was negative for metastasis. The first stage of the Mikulicz opera-

is relieved by the passage of intestinal content and gas through the site of the incomplete obstruction, was present in this case.

Pathologic diagnosis Adenocarcinoma

This patient remains well at the present time.

Case IV.—Female, age thirty-nine years, was admitted to the service

with colicky pain. It is now well recognized that tumors of the large bowel from the cecum to the splenic flexure normally give the history of diarrhea associated with a progressive anemia and those below the splenic flexure, constipation with or without anemia.

While we have performed the Mikulicz operation in each case because we feel that the extraperitoneal resection lessens the possibility of a peritonitis. We appreciate that primary cecostomy followed by resection anastomosis will unquestionably lessen the period of hospitalization. In Case IV we would at the present time believe it better judgment to perform a cecostomy as the first step, and thereby relieve the obstruction. The choice could then be made as to resection and suture or Mikulicz technic in treatment of the tumor generally speaking. While the former is the popular procedure, there is much to be said in favor of the Mikulicz procedure in the non obstructed type. We have employed it for some years with much satisfaction.

One point in the technic is that immediate removal of the tumor mass takes place after loops of bowel have been sutured together and the peritoneum sutured to the bowel. This removes any possibility of recurrence of the growth in the wound from prolonged contact with the original tumor. The degree of mobilization and the extent of resection we employ is equally as free as if we proposed to proceed with immediate anastomosis by suture.

"The study of the history and examination of the patient suggests a chronic obstruction in the lower bowel, which has recently become complete. The history shows repeated attacks, during the last year, of abdominal pain, colicky in nature, accompanied by vomiting and associated with marked constipation. Four weeks ago she apparently had a temporary complete obstruction similar to present attack, which yielded to medical treatment. Present attack five days in duration associated with repeated vomiting, marked abdominal distension, visible peristalsis in the distended coils, hyperperistalsis on auscultation, constipation, all pointing to a low intestinal obstruction. The barium enema I think confirms this diagnosis and locates the obstruction at the junction of the sigmoid and descending colon. Operation will, in all probability, be necessary. I would advise first, two high-compound enemas with three-hour intervals, to see if temporary relief can be obtained if successful, patient can be better prepared for ordeal of operation, which will probably be a two- or three-stage one, if growth be present and permits of removal, and if metastasis is not present, otherwise, colostomy should be performed. If one or both of these compound enemas are not successful, operation should be promptly performed, preceded by gastric lavage and hypodermoclysis or intravenous glucose or saline, or both."

The enemas were not successful and the patient was operated upon at midnight, January 31, 1928. Under gas and oxygen anesthesia a left rectus incision was made into the peritoneal cavity. The napkin-ring growth in the descending colon was located and delivered into the wound. The large bowel proximal to the obstruction was distended and appeared like a distended balloon. Clamps could not be applied to it because of the size and fear of tearing. It was brought onto the abdomen and punctured, fortunately, it contained only gas. After it had emptied itself, clamps were applied and the first stage of the Mikulicz operation was performed. The patient went into profound shock on the table and further exploration of the abdominal cavity was not permitted. She responded from the shock and her condition gradually improved. Sixteen days later Dupuytren's clamp was applied to the spur and six days later it was completely destroyed. The closure was performed twelve days later and the wound healed without any leakage. Pathologic diagnosis adenocarcinoma.

The subsequent history of this patient is of great interest. She was operated upon by Dr Jopson at the Presbyterian Hospital in June, 1928, for a carcinomatous cyst of the left ovary, and in February, 1929, at the Graduate Hospital for a similar lesion in the right ovary. Following the last operation x-ray treatments were instituted. Examinations of the abdomen on these occasions showed ample lumen of the resected bowel and no evidence of recurrence at that point. Her present condition is excellent and from the report of her physician there is no evidence of the return of malignancy in the abdomen.

Comment.—Cases I and II presented the chief symptoms of diarrhea and anemia, while the obstructive cases presented constipation as their symptom of longest duration associated

CLINIC OF DR JOHN BERTON CARNETT

GRADUATE HOSPITAL, UNIVERSITY OF PENNSYLVANIA

SO CALLED 'SUBACROMIAL BURSITIS'

THE affection usually designated subacromial bursitis is a very common one and presents a distinctive clinical picture, but fails to be recognized by the majority of general practitioners. Its presence should be considered in every case of acute or chronic pain and stiffness of the shoulder. Often the pain extends to the elbow or to the hand and fingers in the form of a brachial neuralgia. The most common cause of brachial neuralgia is subacromial bursitis. In cases of brachial neuralgia or neuritis due to other causes the arm can be freely abducted at least passively if not actively. In bursitis abduction and internal rotation of the arm are always limited or painful or both. The maximal pain is usually located over the outer aspect of the lower part of the deltoid muscle. Tenderness as a rule limited to an area no larger than a silver quarter dollar is located at some point just beneath the anterior edge of the acromion process. In the great majority of the cases presenting marked symptoms a calcareous deposit is present at the site of the localized tenderness. This deposit can be shown by roentgenograms which must be taken either stereoscopically or else in both positions of extreme inward and extreme outward rotation of the humerus otherwise many deposits will fail of detection.

In two earlier papers^{1, 2} I have discussed the etiology, symptoms, diagnosis and treatment of this affection at considerable length and will not repeat those details today.

The calcareous deposit in these cases very exceptionally may rupture into the bursa but I have never seen one at operation other than on or under the tendon of the supraspinatus

CLINIC OF DR. JOHN BERTON CARNETT

GRADUATE HOSPITAL UNIVERSITY OF PENNSYLVANIA

SO CALLED 'SUBACROMIAL BURSITIS'

THE affection usually designated subacromial bursitis is a very common one and presents a distinctive clinical picture but fails to be recognized by the majority of general practitioners. Its presence should be considered in every case of acute or chronic pain and stiffness of the shoulder. Often the pain extends to the elbow or to the hand and fingers in the form of a brachial neuralgia. The most common cause of brachial neuralgia is subacromial bursitis. In cases of brachial neuralgia or neuritis due to other causes the arm can be freely abducted at least passively if not actively. In bursitis abduction and internal rotation of the arm are always limited or painful or both. The maximal pain is usually located over the outer aspect of the lower part of the deltoid muscle. Tenderness as a rule limited to an area no larger than a silver quarter dollar is located at some point just beneath the anterior edge of the acromion process. In the great majority of the cases presenting marked symptoms a calcareous deposit is present at the site of the localized tenderness. This deposit can be shown by roentgenograms which must be taken either stereoscopically or else in both positions of extreme inward and extreme outward rotation of the humerus, otherwise many deposits will fail of detection.

In two earlier papers^{1,2} I have discussed the etiology, symptoms, diagnosis and treatment of this affection at considerable length and will not repeat those details today.

The calcareous deposit in these cases very exceptionally may rupture into the bursa but I have never seen one at operation other than on or under the tendon of the supraspinatus

CLINIC OF DR. JOHN BERTON CARNETT

GRADUATE HOSPITAL, UNIVERSITY OF PENNSYLVANIA

SO-CALLED "SUBACROMIAL BURSITIS"

THE affection usually designated subacromial bursitis is a very common one and presents a distinctive clinical picture, but fails to be recognized by the majority of general practitioners. Its presence should be considered in every case of acute or chronic pain and stiffness of the shoulder. Often the pain extends to the elbow or to the hand and fingers in the form of a brachial neuralgia. The most common cause of brachial neuralgia is subacromial bursitis. In cases of brachial neuralgia or neuritis due to other causes the arm can be freely abducted at least passively if not actively. In bursitis abduction and internal rotation of the arm are always limited or painful or both. The maximal pain is usually located over the outer aspect of the lower part of the deltoid muscle. Tenderness as a rule limited to an area no larger than a silver quarter dollar is located at some point just beneath the anterior edge of the acromion process. In the great majority of the cases presenting marked symptoms a calcareous deposit is present at the site of the localized tenderness. This deposit can be shown by roentgenograms which must be taken either stereoscopically or else in both positions of extreme inward and extreme outward rotation of the humerus otherwise many deposits will fail of detection.

In two earlier papers^{1, 2} I have discussed the etiology, symptoms, diagnosis and treatment of this affection at considerable length and will not repeat those details today.

The calcareous deposit in these cases very exceptionally may rupture into the bursa but I have never seen one at operation other than on in or under the tendon of the supraspinatus

muscle. The majority of writers, through faulty observation, describe the position of the deposit as being in the bursa or in the bursal wall. It is most important for you to remember that the deposit is always outside the bursa—beneath its floor—otherwise you are apt to miss finding it in the cases you subject to operation. I believe the lesion which gives rise to the symptoms is in the tendon rather than in the bursa because in many of the operative cases the bursa is found entirely normal.

Many of the writers on bursitis ascribe the lesion to a minor strain or injury which causes a rupture of a few fibers of the supraspinatus tendon with the formation of a blood clot in which the calcium is deposited, but I believe the deposits as a rule are quiescent in their formation due to a tendonitis, local necrosis of tendon, and calcification produced by oft repeated occupational traumata squeezing the supraspinatus tendon between the tuberosity of the humerus and the acromion process or acromio-clavicular ligament. In my opinion, the deposit antedates the trauma which often inaugurates the symptoms which may be mild or vicious in onset and may pursue either a chronic or an acute course.

Mild symptoms may persist for many years. An acute primary attack or an acute exacerbation in a chronic milder case is commonly but not invariably followed in a few weeks to a few months by spontaneous absorption of the calcareous deposit probably due to the increased blood supply of the acute inflammation. I have had a number of these deposits under observation for years and I have never seen one disappear spontaneously in the absence of acute clinical symptoms.

The treatment of these cases may be either operative or nonoperative. Patients anxious to return to work at the earliest possible date usually elect operative treatment. Women who object to an unsightly scar and prefer enduring a few weeks of pain and disability select nonoperative treatment. Practically all patients ultimately recover irrespective of treatment or lack of it, but their nonoperative recovery may be delayed for months or years.

I have discussed the operative treatment of excision of the

deposit in my former papers and today I want to demonstrate to you a patient treated without operation

This patient is now forty-eight years of age. She came to me four years ago at the suggestion of her husband who is a physician to have a small fibroma removed from her left axilla under local anesthesia. Because of a little difficulty she then had in abducting her left arm to expose the axilla she explained that she had been having a touch of rheumatism in her left shoulder for the previous two years. She almost never had any spontaneous pain when the shoulder was at rest but efforts at elevation and internal rotation of the arm were a little restricted and were somewhat painful in the shoulder region. Other movements were entirely free and painless. She has continued to have the same symptoms in the left shoulder up to the present time. On examination of the shoulder four years ago she exhibited the same area of tenderness she has today just beneath the acromion process at the greater tuberosity of the left humerus.

I made a diagnosis of bursitis and made arrangements for roentgenograms to be made of both shoulders the following day. I have found that about one out of every three patients having unilateral symptoms will show deposits in both shoulders. The pictures in this instance revealed bilateral deposits. They were shown to the patient's husband and he reported to the patient concerning them before she returned to my office. When she did come in next she brought her husband's mother and his sister with her and stated she believed they both had the same trouble. They both had seen several physicians but no one had suggested bursitis. Skiagrams of their shoulders proved positive for calcareous deposits. Three patients in one family having bursitis simultaneously illustrate how very commonly this affection occurs.

This patient never had any symptoms in her right shoulder prior to Friday February 7 1930. On that date she stood on a chair to remove a heavy framed picture from the wall. In easing it to the floor she strained both shoulders. She slept very little that night because of pain in both shoulders. Pain

in left shoulder gradually subsided and disappeared in three days, but pain in right shoulder was progressively worse and kept her awake all of Saturday night. Sunday morning she called in Dr. Truman G. Schnabel and later in the day I saw the patient with him.

Pain then was absent in left shoulder, but was exquisite all the way from the neck to the hand on the right side. She refused to permit any movement of the shoulder. There was a small area of localized tenderness just below the front margin of the acromium process. The diagnosis of acute bursitis was obvious. The arm was placed in a sling and instructions were given a nurse to administer ample opiates to control the pain. I saw the patient again on Tuesday, at which time she requested operation because her pain was intolerable. Hypodermics of morphine, however, blunted the pain, but provoked vomiting. Thereafter codeine and aspirin were substituted with better results. The pain was better on Thursday and spasm of the shoulder muscles had largely subsided. On that day Dr. W. M. Brickner of New York happened to be in Philadelphia and I asked him to see the patient with me. Up to this time the patient's arm had been held in moderate abduction by a fat pillow placed between the arm and side of the chest. Dr. Brickner applied a loop of towels from the head of the bed around the patient's arm just above the elbow to bring the arm into wider abduction. The following day, Friday the pain was much less severe and I could elevate the arm straight upward from the shoulder with very little increase in pain. Thereafter the arm was allowed to hang at her side, but was brought into full abduction for a moment twice daily to combat contractures of the shoulder muscles which might otherwise occur. Unfortunately this patient's spine was not sufficiently flexible to permit her to bend over and touch the floor with her finger tips while standing with knees fully extended, or we would have had her carry out that painless maneuver to secure full abduction as first described by Dr. A. E. Codman of Boston.

By Saturday the patient had improved so much that she was able to go to a roentgenologist to have pictures taken of both

shoulders. Unfortunately the roentgenograms of four years ago had been lost but judging by the records of her case there has been no change in the appearance of the two separate deposits in her left shoulder (Fig. 538) but the single deposit in her right shoulder was considerably larger as shown by the picture (Fig. 539) taken on February 15 1930.

Two weeks after the onset of acute symptoms pain had completely disappeared from the right shoulder but movements of



Fig. 538.—Two deposits in left shoulder February 15 1930.

the arm especially elevation or internal rotation caused pain. In the next three weeks all movements became free and practically painless. Today as she expresses it she barely feels any abnormality in the extremes of internal rotation and abduction on the right side. On the left side she has moderate pain while the arm is being carried either upward or downward through the 65 to 80 degree arc of abduction. Circumduction of the arm at shoulder level causes the most distress but it is



Fig. 539—Right shoulder February 15, 1930



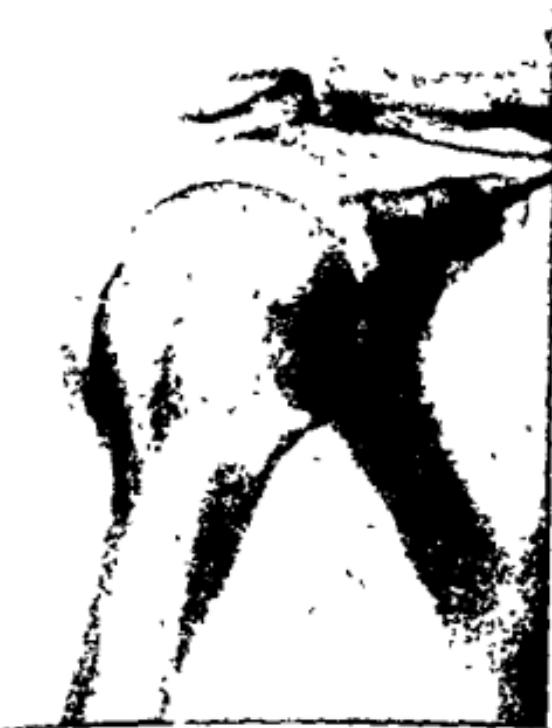

Fig. 540—Right shoulder February 24, 1930



Fig. 541—Right shoulder March 4 1930



Fig. 542—Right shoulder March 14 1930

not very severe. Subsequent roentgenograms (Figs. 540-542) disclose gradual absorption of the deposit in the right shoulder. By exercising the imagination one can detect the barest trace of the deposit in the films of March 25th, but even that trace had disappeared ten days later. The deposits in the left shoulder remain unchanged.

This case demonstrates several points characteristic of so-called "bursitis." The deposit in the right shoulder was known to have been present nearly four years before it caused any symptoms whatsoever. A slight trauma then precipitated an acute attack. In the reported cases, other than mine, roentgenograms had not been taken prior to the attack and it was assumed in each instance that a mild trauma similar to the one in this case had torn a few fibers of the supraspinatus tendon with the formation of a small hematoma and early deposition of lime salts—the latter being found when the first pictures were taken some days after the injury. My custom of having both shoulders roentgenographed even when all the symptoms are confined to one shoulder reveals many cases of deposit in the symptomless shoulder and in many of them symptoms have first developed following a trivial injury as in this patient.

In my experience spontaneous absorption of a deposit only occurs after an acute attack as in this patient's right shoulder. The physiotherapists who have reported cases of absorption of deposits under diathermia treatment, all ignore the possibility of spontaneous absorption and give the entire credit to diathermia. In a considerable experience with diathermia I find it commonly eases pain temporarily, but I am convinced it does not hasten absorption. I have had it tried on symptomless deposits without benefit. The diathermists must cause absorption of quiescent deposits before they can substantiate their claims of causing absorption of deposits giving acute symptoms.

This patient's left shoulder is a typical example of long continued—six years—mild symptoms without alteration in the deposits during the past four years.

I have recently operated on a case of parathyroid tumor with high blood calcium with loss of bone calcium. That case suggests

the possibility of administering the active hormone of the para thyroid to expedite or cause absorption of calcareous deposits as they would probably yield more readily than the bones to a blood calcium hunger

BIBLIOGRAPHY

- 1 Carnett J B Surg Gyn and Obst October 1925
- 2 Carnett J B and Case E A Surg Clin of North Amer October 1929

CHRONIC ANAL SPHINCTERISMUS AS A CAUSE OF CONSTIPATION

UNDUE tightness of the anal sphincter is a frequent cause of chronic constipation. This fact is commonly mentioned in text books on Proctology, but it is not sufficiently emphasized. It is a rare event for a general practitioner to give any thought to the possibility of constipation being due to a tight sphincter.

My own attention was first directed forcibly to the importance of sphincterismus years ago in a series of patients with acute painful fissure in ano on whom I dilated the sphincter under nitrous oxide anesthesia. The dilatation not only cured the fissure but corrected the constipation of many years duration. I then sought for any subjective symptoms which might indicate that constipation was due to an abnormally tight sphincter and found two that are fairly constant. It is very seldom that patients volunteer statements as to these two symptoms but appropriate questions promptly elicit the desired information. Practically all of them take cathartics or diets that result in a soft mushy stool and they then have no difficulty in expelling the stool. The two characteristic symptoms result when they have neglected their usual precautions. The first symptom is their feeling of a firm mass just within the sphincter which they have difficulty in expelling. The second principal symptom is the diminished caliber of the constipated stool. These two symptoms are the outstanding ones indicative of the constipation being due to a tight sphincter but on questioning one or more additional symptoms may be found in some instances. A small percentage of patients have learned to aid the expulsion of the stool after it has started through the sphincter by fingers applied in a stroking movement from the coccyx toward the anus thereby exerting pressure on the stool through the soft tissues. An occasional patient gives a history of repeated impactions in which he has had to insert a finger into the rectum to break up the stool.

before it could be passed. Many patients state that experience has taught them that if their first efforts at expulsion of the fecal mass felt low in the rectum are futile then further efforts will prove useless and they resort at once to an enema. Very exceptionally a patient with the most marked degree of sphincterismus states that he is never able to pass anything except a liquid stool and frequently or always resorts to enemas. Some patients give a history of pain or of blood streaked stools indicative of past or present fissure in ano.

All individuals pass a small calibered stool when the feces are soft, but when the feces are very hard and firm the patient with a tight sphincter passes a stool of lessened caliber—about the diameter usually of his thumb or exceptionally of his middle finger. In a few of these patients the stool is broken up into small balls. The usual cause of the narrow ribbon-shaped stool formerly ascribed to cancer of the rectum is a tight sphincter. Only in the exceptional instances of early cancer confined to the anal canal does cancer cause that type of stool.

Physiologists tell us that the sausage shape of the stool is acquired in the sigmoid where the feces are usually retained until they pass into the rectum and create the desire to go to stool. Any one at all familiar with rectal examinations is well aware of the fact that the finding of feces in the lower rectum in the absence of any desire to go to stool or even shortly after defecation is a very common event. Furthermore a large quantity of feces in the rectum assumes the shape of a ball rather than a sausage. This is shown by skiagrams as well as by the palpating finger. In my opinion the sausage shape of the stool is determined by the sphincter and the caliber of the stool by the consistency of the feces and the tightness of the sphincter. Either soft feces or a tight sphincter will result in stools of small caliber.

The subjective symptoms of (1) difficulty of expelling feces which can be felt in the rectum and (2) the passage of small calibered firm stools should be substantiated by the objective finding of a tight sphincter before ascribing constipation to this cause. Digital examination by means of a well-lubricated gloved finger by an examiner familiar with the normal tonus of this

muscle promptly discloses the undue spasticity characteristic of sphincterismus. Existing fissure or a slight scar from a previous fissure is often found as associated fissure is a common cause of sphincterismus and a tight sphincter predisposes to fissure. In many cases however no irritative lesion can be found to account for the sphincterismus. Some of my pediatric friends tell me that constipation due to a tight sphincter and relieved by stretching the sphincter is a frequent finding in children and even in young babies. I have gained the impression that a tight sphincter in childhood is a common cause for dilated colons.

I always warn a patient that constipation is due to many causes and that in his case there may be other co-existing causes but that so long as the tight sphincter persists he is bound to have constipation irrespective of the correction of any other causes. I advise vigorous manual dilatation in these cases and it is astonishing how commonly every vestige of constipation disappears.

Rectal cases should not be given an enema the day of operation nor a laxative the night before. If any cathartics are given they should be administered the second night before operation. I prefer gradual dilatation requiring five to fifteen minutes under gas oxygen anesthesia rather than an abrupt divulsion of the sphincter. The amount of force required to dilate a sphincter varies considerably as between a feeble old woman and a vigorous young athlete. It is difficult to describe to you the amount of dilatation to be employed. Except in those of feeble musculature the tendency is to dilate too little rather than too much. Any evidence of the muscle to contract on the fingers calls for more dilatation. A muscle which tends to wink at you after removing your fingers from the rectum is inadequately dilated. With complete dilatation you should be able to pass four fingers up to the vicinity of the metacarpophalangeal joints into the anus without meeting muscular resistance. It is very rarely that a properly dilated muscle ever requires a second dilatation. It is probable that stretching ruptures a large number of terminal nerve fibers and thereby lessens the likelihood of recurrence of the sphincterismus.

before it could be passed. Many patients state that experience has taught them that if their first efforts at expulsion of the fecal mass felt low in the rectum are futile then further efforts will prove useless and they resort at once to an enema. Very exceptionally a patient with the most marked degree of sphincterismus states that he is never able to pass anything except a liquid stool and frequently or always resorts to enemas. Some patients give a history of pain or of blood-streaked stools indicative of past or present fissure in ano.

All individuals pass a small calibrated stool when the feces are soft, but when the feces are very hard and firm the patient with a tight sphincter passes a stool of lessened caliber—about the diameter usually of his thumb or exceptionally of his middle finger. In a few of these patients the stool is broken up into small balls. The usual cause of the narrow ribbon-shaped stool formerly ascribed to cancer of the rectum is a tight sphincter. Only in the exceptional instances of early cancer confined to the anal canal does cancer cause that type of stool.

Physiologists tell us that the sausage shape of the stool is acquired in the sigmoid where the feces are usually retained until they pass into the rectum and create the desire to go to stool. Any one at all familiar with rectal examinations is well aware of the fact that the finding of feces in the lower rectum in the absence of any desire to go to stool or even shortly after defecation is a very common event. Furthermore a large quantity of feces in the rectum assumes the shape of a ball rather than a sausage. This is shown by skiagrams as well as by the palpating finger. In my opinion the sausage shape of the stool is determined by the sphincter and the caliber of the stool by the consistency of the feces and the tightness of the sphincter. Either soft feces or a tight sphincter will result in stools of small caliber.

The subjective symptoms of (1) difficulty of expelling feces which can be felt in the rectum and (2) the passage of small calibrated firm stools should be substantiated by the objective finding of a tight sphincter before ascribing constipation to this cause. Digital examination by means of a well lubricated gloved finger by an examiner familiar with the normal tonus of this

Another striking case was a man of fifty four years of age who had had lifelong constipation. He had taken palliative treatment for hemorrhoids for twenty years. On the death of his proctologist he came to me for bleeding hemorrhoids. For the previous three years he had taken seven compound cathartic pills every night. He had a very tight sphincter. I forced him into operation which consisted of forcible dilatation of the sphincter and excision of hemorrhoids. He was given mineral oil for two weeks and when last seen five years later he had not taken any cathartic. I ascribe the cure of his constipation to the sphincter dilatation rather than to the hemorrhoidectomy.

The milder grades of a tight sphincter may be treated by having the patient himself employ a Kelly conical metal rectal dilator for three to five minutes once or twice daily. The worst possible method of treating these patients is to administer cathartics by mouth to overcome the effects of a tight sphincter distant some 20 or 30 feet. Nourishment is rushed through the intestinal canal too rapidly to be properly digested and absorbed. One noteworthy case of this type was a woman thirty-five years of age who was referred to me by a very good internist for operation for incomplete intestinal obstruction. The patient had been operated upon for extra-uterine pregnancy ten years previously and it was assumed that pelvic adhesions had narrowed the intestinal lumen. She had been constipated for fifteen years and in recent years had been taking powerful cathartics. For the preceding five years she never had a movement even then except when she used an enema and she was in the habit of using several enemas daily to relieve the sensation of abdominal distention. She complained of constant borborygmi and gripping intestinal pains. Within the previous six months she had frequent vomiting, had begun to lose weight and was a nervous wreck. On examination, I found the tightest sphincter I ever encountered. I had to use considerable force to introduce my little finger through her sphincter. There was no evidence of any scar tissue and the constriction was due entirely to the contracted muscle. I informed her physician of my findings and expressed the opinion that the underlying cause of all her symptoms was the tight sphincter and that her hyperperistalsis was due to excessive cathartics. He doubted this point of view and we therefore sent the patient for a gastro-intestinal roentgenologic study which proved to be negative for any evidence of obstruction.

After a most vigorous dilatation the patient was given mineral oil for one month and was permitted only one enema during the first week although she clamored for more of them during the first ten days. She soon acquired a daily stool habit, lost all her obstructive symptoms, regained weight, lost her nervous irritability, and had not taken a cathartic during the succeeding two years.

A CASE OF GYNANDROUS PSEUDOHERMAPHRODITISM

THIS colored child is five years of age. She has never had an illness of any kind.

A few hours after the child was born the mother noted an abnormality of the external genitals. A small fleshy tab present at that time steadily grew larger until it now resembles a penis (Fig. 543). Thus far the child has been reared as a girl, but the



Fig. 543.—Hypertrophied clitoris simulating a penis.

penis-like ornament has begun to excite comment by girl playmates. The parents consulted Dr. Felix M. Katar and requested him to have the question of sex definitely determined. He sent the patient into the Graduate Hospital on the services of Dr. John A. Kolmer. The latter requested me to take charge of the child.

I found the pendulous penile structure has a slight groove extending from the glans to a perineal orifice from which urine

perineal orifice for a short distance and has doubled back on itself and the catheter tip is protruding. This behavior of the catheter indicates it has entered a vagina and not a hypospadias because the urethral orifice of a hypospadias is always contracted and in a five year-old child would probably not permit passage of a 15 F catheter and certainly would not permit the catheter to double back on itself as we see in this instance. A similar effort to pass a catheter before operation would no doubt have led us to the correct assumption that this child is a girl.



Fig. 544.—Postoperative appearance.

I will now do an appendectomy to save the patient from possible future trouble before closing the abdominal incision. To prevent future embarrassment I will also amputate the over developed clitoris just beneath the skin level and close the skin over it (Fig. 544).

is expelled. The adjacent conformation does not suggest either labia or scrotum.

My own experience with pseudohermaphrodites is rather limited, but I believe the case to be a male child with perineal hypospadias and bilateral cryptorchidism. A gynecologist of vast experience in pseudohermaphroditism and a urologist were requested to examine the child and they both fully concurred in my opinion.

I thereupon advised the parents there was no reasonable doubt as to the child being a boy and that henceforth he should abandon the long hair and dresses of girlhood.

The parents were not satisfied and demanded that measures be taken to eliminate every doubt as to the question of sex. They were told this could only be done by means of an exploratory laparotomy and they insisted that this step should be taken. They had learned about true hermaphrodites and further requested that if both testis and ovary were found that the former should be excised so that the child could continue life as a girl.

The patient is now under nitrous-oxide-oxygen anesthesia preparatory to our carrying out the parents' requests. You will note there are no sex characteristics in the general appearance of the child except for its braids of long hair. Authentic cases of true hermaphroditism are exceedingly rare and I do not anticipate finding this patient in one.

The suprapubic median incision discloses a bladder containing enough urine to interfere with easy exploration of the deep pelvis and I will therefore ask an interne to use a small rubber catheter to evacuate the bladder. In the meantime I am able to palpate a uterus, tubes and ovaries - all of a size unduly small even for a five-year-old child. Making further careful search I cannot find any trace of testes or *vasa deferentia*. We are therefore compelled to revise our diagnosis and now beyond all doubt declare this child to be a girl. In other words she is a pseudohermaphrodite of the gynandrous type.

The interne now calls our attention to the difficulty he has had in trying to catheterize the patient. The number 15 F soft rubber catheter which he attempted to pass entered the

A CASE OF INTERCOSTAL NEURALGIA SIMULATING AN ACUTE INTRA-ABDOMINAL CATASTROPHE

IRRITATION of the seven lower pairs of the intercostal nerves causes pain and tenderness of the anterior abdominal wall. Only a small percentage of physicians seem to realize that abdominal pain and tenderness are located in the abdominal wall itself more frequently than in the viscera. They commonly ignore the abdominal wall and place the blame upon whatever viscous underlies the area of maximum parietal pain and tenderness.

In earlier papers I have described in detail a few simple tests to demonstrate the parietal location of abdominal tenderness. The usual method of palpation only when the maximum relaxation of the abdominal muscles has been obtained is apt to prove most misleading as to the location of tenderness. Parietal tenderness is best demonstrated by palpation while the patient holds the abdominal muscles as tense as possible. The tensed muscles prevent the palpating fingers from coming into contact with the viscera and any tenderness thus revealed is necessarily parietal in location. Parietal tenderness is usually due to intercostal neuralgia and usually affects all the layers of the abdominal wall. In the presence of parietal neuralgia pinching of a liberal fold of abdominal skin and fat causes undue distress. Exceptionally skin and fat hyperesthesia may be absent when the palpation test over tensed muscles reveals tenderness in the muscles. Hence the palpation test is more reliable than the pinch test.

Depending upon the nerve or nerves involved abdominal intercostal neuralgia may simulate any intra abdominal affection which has pain and tenderness among its outstanding symptoms. In earlier papers^{1, 2, 3} I have described how neuralgia very commonly simulates acute or chronic appendicitis and acute or chronic gallbladder disease as well as gastric, colonic, and renal lesions.

A CASE OF INTERCOSTAL NEURALGIA SIMULATING AN ACUTE INTRA ABDOMINAL CATASTROPHE

IRRITATION of the seven lower pairs of the intercostal nerves causes pain and tenderness of the anterior abdominal wall. Only a small percentage of physicians seem to realize that abdominal pain and tenderness are located in the abdominal wall itself more frequently than in the viscera. They commonly ignore the abdominal wall and place the blame upon whatever viscous underlies the area of maximum parietal pain and tenderness.

In earlier papers I have described in detail a few simple tests to demonstrate the parietal location of abdominal tenderness. The usual method of palpation only when the maximum relaxation of the abdominal muscles has been obtained is apt to prove most misleading as to the location of tenderness. Parietal tenderness is best demonstrated by palpation while the patient holds the abdominal muscles as tense as possible. The tensed muscles prevent the palpating fingers from coming into contact with the viscera and any tenderness thus revealed is necessarily parietal in location. Parietal tenderness is usually due to intercostal neuralgia and usually affects all the layers of the abdominal wall. In the presence of parietal neuralgia pinching of a liberal fold of abdominal skin and fat causes undue distress. Exceptionally skin and fat hyperesthesia may be absent when the palpation test over tensed muscles reveals tenderness in the muscles. Hence the palpation test is more reliable than the pinch test.

Depending upon the nerve or nerves involved abdominal intercostal neuralgia may simulate any intra abdominal affection which has pain and tenderness among its outstanding symptoms. In earlier papers^{1, 2} I have described how neuralgia very commonly simulates acute or chronic appendicitis and acute or chronic gallbladder disease as well as gastric, colonic, and renal lesions.

As a rule irritative lesions affect only the sensory fibers of the lower intercostal nerves, but in very exceptional instances the motor fibers are also affected and then muscular rigidity will be encountered along with the abdominal pain and tenderness. I recently reported 5 cases of extensive abdominal pain, tenderness, and rigidity in the absence of an intra-abdominal lesion, and I will now discuss a similar case with you.

This patient is a Hebrew salesman twenty-nine years of age. Until recently he has never had any illness. Several weeks ago he developed vague pains in several joints. His tonsils were found to be infected and were removed under local anesthesia twelve days ago. Later that day he had postoperative hemorrhage and he was under ether that evening for two hours before the bleeding was finally checked by suturing the tonsil beds. Two days later, he had so fully recovered that at noon he was given permission to return to New York City the following day.

At five o'clock that evening (ten days ago) he suddenly developed a severe pain which remained localized in the right lumbar region about one hour and then extended over the entire abdomen, being most profound in the upper right quadrant. He vomited several times. The family physician, the laryngologist, and an orthopedic surgeon, who was a relative, were summoned. About midnight they asked me to see the patient.

The pain continued over whole abdomen, being most severe in upper right. The entire abdomen was "boardlike" with extreme rigidity in upper right quadrant. Tenderness present over whole abdomen, being more marked on right than left and most marked below the right costal margin. Thus far the history and examination indicated an acute perforation of a gastric or duodenal ulcer, but further examination cast doubt on this diagnosis.

The orthopedic surgeon, Dr. M. B. Cooperman, is familiar with intercostal neuralgia of the abdominal wall and before my arrival had found the tests for it positive. I repeated the tests and found that when the patient added voluntary tensing of the abdominal muscles his tenderness persisted over the whole ab-

domen. Pinching the skin and fat over the abdomen, chest and buttocks gave evidence of marked hyperesthesia. These findings—most marked in the right upper abdominal quadrant—indicated the presence of widespread parietal intercostal neuralgia.

The abdominal pain and tenderness are entirely subparietal in perforation in cases in which parietal neuralgia is absent and the latter is absent in the great majority of perforation cases. A very noteworthy sign in perforation in the absence of neuralgia consists in finding that the palpation tenderness elicited over the boardlike rigid muscles entirely disappears while the patient adds voluntary tension to his involuntary rigid muscles. There was no doubt as to parietal neuralgia being present in sufficiently acute form to account for this patient's pain and tenderness but we had to consider the possibility of a coincident ulcer perforation.

There was no history suggestive of previous ulcer but ulcer perforation is not uncommon in the absence of preceding indigestion symptoms. Repeated vomiting is generally regarded as a sign pointing to an intra abdominal lesion but I have encountered vomiting so frequently in parietal neuralgia that I no longer regard vomiting as of any differential significance. The patient would complain bitterly of pain in paroxysmal attacks and on two occasions he was asleep five minutes later. The intermittent let up in pain was far more suggestive of neuralgia than of peritonitis.

Many writers claim that acute ulcer perforation always causes immediate acceleration of the pulse but my experience coincides with others that the pulse rate and temperature are usually normal during the first few hours after perforation, hence this patient's pulse rate of 50 and normal temperature could not be used as an argument either for or against perforation. There was no diminution in the area of hepatic dulness such as commonly but not invariably occurs from escape of air into the general peritoneal cavity following perforation. Almost invariably patients with perforation hold the position in which they lie but this patient rolled from supine position on to his

side three times during the course of my abdominal examination—a most unlikely occurrence in the presence of perforation.

The adipose tissue on this patient was very thin and the irregularities of contracted muscles were readily visible over the abdomen. In addition, firmly contracted serratus magnus digitations on both sides of the chest were visible and palpable. I have never observed contractures of the serratus magnus due to an intra-abdominal lesion and their presence suggested that they as well as the rigidity of the abdominal muscles were due to an extra-abdominal nerve irritation.

Intense abdominal rigidity is seldom encountered in intercostal neuralgia except when the latter is due to basilar pneumonia or pleurisy. Physical examination of the chest was negative, but we decided to send the patient into the Graduate Hospital for roentgenographic examination of the chest to determine the possibility of a pulmonary embolus from the site of the tonsil operations. This immediate examination proved negative as did a physical examination of the entire chest made by Dr. G. M. Piersol. The total leukocyte count was 18,600 and 90 per cent of them were polymorphonuclears. This count was compatible with either perforation or infected tonsil beds. Urinalysis was entirely negative.

After weighing all the evidence I expressed serious doubt as to any part of the symptoms being caused by an intra-abdominal lesion of any kind. However, a visceral lesion of some variety, particularly ulcer perforation could not be absolutely excluded and I fully concurred in the consultation opinion that an immediate exploratory laparotomy should be performed. I did specify, however, that the exploration should be very limited provided a purulent exudate was not encountered immediately on opening the abdomen. The only intraperitoneal lesion that gives such widespread intense rigidity is diffuse peritonitis. The patient and his family were frankly notified that the exploration might be negative, but we feared delay might spell disaster if he did have an intraperitoneal lesion.

At three in the morning a 1½-inch right upper rectus incision

was made under gas-oxygen anesthesia. Nicking of peritoneum failed to disclose any exudate and it was then apparent no general peritonitis was present. The peritoneum was opened the full distance of the short muscle incision. Palpation of gallbladder, right kidney, and pancreas was negative. The gastroduodenal juncture was easily delivered and was found free from disease. The hepatic flexure tended to prolapse and it was brought out of the wound in the futile hope of delivering the appendix. The latter was not visualized but palpation in its vicinity was negative. The incision was closed without drainage. The entire exploration required only a few minutes.

The preoperative recognition of the parietal neuralgia saved this man from having a more extended incision and widespread exploration for some nonexistent intra abdominal lesion which might account for his symptoms. Widespread exploration in acute parietal neuralgia is usually followed by a hectic postoperative course of vomiting "gas pains" and abdominal tenderness. He did not experience these difficulties.

His pain was kept under control by an occasional hypodermic of morphine and two days after operation his rigidity began to subside continuing most marked in the upper right quadrant. In another three days all pain and rigidity ceased. His sutures have been removed and the wound is fully healed. He had fever only the day of operation and that did not go above 99.6° F. He has had a persistently slow pulse the rate today being 54. He has been out of bed the past three days and will leave for home today.

As we examine this patient we note he has the sway back, round shoulders and pot belly so characteristic of the viscerototic habitus and so frequently the underlying cause of chronic intercostal neuralgia of the interior abdominal wall. With the bad posture predisposing to neuralgia his acute attack was precipitated by the toxemia from his tonsil operations. As the operative field returned to normal his toxemia let up and all of his symptoms subsided. We have advised him to wait six or eight weeks for his incision to become firm and then take up the Goldthwait exercises of abdominal and buttock muscles to cor-

side three times during the course of my abdominal examination—a most unlikely occurrence in the presence of perforation

The adipose tissue on this patient was very thin and the irregularities of contracted muscles were readily visible over the abdomen. In addition, firmly contracted serratus magnus digitations on both sides of the chest were visible and palpable. I have never observed contractures of the serratus magnus due to an intra-abdominal lesion and their presence suggested that they as well as the rigidity of the abdominal muscles were due to an extra-abdominal nerve irritation.

Intense abdominal rigidity is seldom encountered in intercostal neuralgia except when the latter is due to basilar pneumonia or pleurisy. Physical examination of the chest was negative, but we decided to send the patient into the Graduate Hospital for roentgenographic examination of the chest to determine the possibility of a pulmonary embolus from the site of the tonsil operations. This immediate examination proved negative as did a physical examination of the entire chest made by Dr. G. M. Piersol. The total leukocyte count was 18,600 and 90 per cent of them were polymorphonuclears. This count was compatible with either perforation or infected tonsil beds. Urinalysis was entirely negative.

After weighing all the evidence I expressed serious doubt as to any part of the symptoms being caused by an intra-abdominal lesion of any kind. However, a visceral lesion of some variety, particularly ulcer perforation could not be absolutely excluded and I fully concurred in the consultation opinion that an immediate exploratory laparotomy should be performed. I did specify, however, that the exploration should be very limited provided a purulent exudate was not encountered immediately on

might be negative, but we feared delay might spell disaster if he did have an intraperitoneal lesion.

At three in the morning a 1½-inch right upper rectus incision

CLINIC OF DRs ELDRIDGE L ELIASON AND
V W MURRAY WRIGHT

UNIVERSITY OF PENNSYLVANIA HOSPITAL

PATHOLOGIC FRACTURES

Introduction—Little is said in text books about pathologic fracture, the condition being generally discussed in a rather cursory manner. Erroneously, it is often spoken of as being spontaneous in origin which infers its occurring suddenly and without apparent cause. Each so called "spontaneous fracture," however has a definite pathologic basis. Each pathologic fracture depending upon its etiology, varies as to its treatment and prognosis. Essentially, pathologic fractures caused by benign or chronic conditions have a favorable prognosis while those due to malignancy and acute suppuration have an unfavorable one.

Definition—A pathologic fracture is one occurring from an otherwise insignificant force acting upon a bone already weakened by disease one that is fragile.

TABLE I (PERSONAL SERIES)

Bone disease	Cases	Percent	Group	Group per cent
Carcinoma	18	25.7		
Sarcoma	9	12.9		
Cysts	6	8.6	38	54.3 Tumors
Myeloma	5	7.2		
Osteomyelitis	10	14.3		
Lues	1	1.4	12	17.1 Infections
Lager and septic	1	1.4		
Osteogenesis imperfecta	6	8.6		
Rickets	3	4.3	10	14.3 Nutritious
Osteomalacia	1	1.4		
Atrophy	6	8.6	6	8.6
Unknown	4	5.7	4	5.4
Total	70	100.0	70	100.0

rect his posture and thereby prevent a recurrence of acute abdominal symptoms if and when he develops another focus of acute infection.

BIBLIOGRAPHY

- 1 Carnett, J B : Amer. Jour. Med. Sci., November and December, 1927
- 2 Carnett, J B. Annals of Surg., November, 1927
- 3 Carnett, J B : Med. Jour. and Rec., January 16, 1929
- 4 Carnett, J B : Colorado Med., March, 1930

tured. The statistics of others approximate the personal ones given below.

As far as we can ascertain there are several factors causing this frequency.

The femurs bear the most body weight. The extensor flexor muscles connecting the femur to the body, are powerful. Consequently when the femur is diseased weight bearing and muscular traction tend to produce fracture in the absence of sufficient trauma.

The neck of the femur is the weakest link in the chain of the bones comprising the lower extremity. This is accentuated in elderly individuals who are most liable to malignant disease. Again it is liable to atrophic changes in the aged and bedridden patients.

In the upper extremity the majority of mechanical forces center at the shoulder joint. This includes the upper third of the humerus.

There is also an anatomico pathologic combination that makes for fracture site incidence. Bone disease which leads to pathologic fracture is found more often in the long bones than in the flat. The cancellous portions are frequently affected. Certain bone lesions tend to appear in the epiphyseal portions rather than in the shaft and consequently muscle action greatest near a joint accentuates any force upon the potentially weak part.

In an incomplete personal series we find the bones most affected by pathologic fracture to be as follows:

TABLE 2

Bone involved	Cases	Per cent
Femur	35	50
Humerus	13	18
Tibia	6	8.6
Multiple	5	7.2
Radius	4	5.7
Rib	4	5.7
Clavicle	1	1.4
Ulna	1	1.4
Acetabulum	1	1.4
Total	70	100.0

Etiology.—Fracture statistics on the whole are deficient in complete analytical figures as to the relative causes of pathologic fracture. The literature fails to give a true relation of etiologic proportion. Many cases originating as osteomyelitis, malignancy, etc., are frequently lost track of (in x-ray files for example) because of the major interest of the etiologic disease. Statistics relative to the incidence of disease in causing pathologic fractures vary, too, with the size and type of hospitals. Speed states, for example, that at the Cook County Hospital he sees a large number of pathologic fractures due to syphilis each year. His is a much higher figure than are those in smaller hospitals. Until a much larger number of these cases are available for study the knowledge of pathologic fractures will be largely individualistic. Our own small series is appended in Table 1. From this series it will be noted that bone tumors, benign and malignant, occupy the most important rôle in the production of pathologic fractures. At the same time it is unfortunate that the entire subject of bone tumors is one which is so controversial. The microscopic diagnosis of a questionable bone lesion, even in the hands of the best pathologists, is often a difficult one to make. Considerable strides, however, are being made by the Bone Registry Committee and others, and it is hoped that the near future will greatly clarify the problem.

Kellogg Speed finds malignant disease to be the most common cause of pathologic fracture in his experience. This is indirectly confirmed by Christiansen, who, analyzing 1000 cases of bone tumors (disregarding fractures for the moment), found 918, or 91.8 per cent, were malignant (Waring). From our personal series, attached, and from the observation of others, it is probably quite safe to say that bone tumors (malignant and benign) come first as the cause of pathologic fracture, inflammatory changes second, nutritional disturbances third, and neurotrophic changes fourth (see Table 1).

Incidence of Bone Involvement—The incidence of pathologic fracture is found to be greatest in the long bones connected with the trunk. The femur apparently suffers most. The humerus, fibia, and radius are the next most often frac-

in late middle and advanced life. Infectious conditions occur in the first age period—one to twenty whereas the chronic infections do not discriminate. These factors are more intimately referred to under their respective headings later. It may be well to note at this time that the prognosis as a rule is better in the younger patients than in the older ones. One might even say that the younger the patient and the earlier the disease (with but a few exceptions) the better the prognosis and the older the patient or the longer the period of the disease the more dubious is the final hoped for result.

Classification—For reference purposes we have classified the fragility of bones under three major headings. In the main fragility is generally due to a local lesion a systemic affection or a hereditary diathesis.

FRAGILITY DUE TO LOCAL LESIONS

Bone Cysts—The first under consideration is local cystic disease of bone. Under this heading are included osteitis fibrosa cystica (giant cell tumors bone cysts etc.) Blood or dentigerous cysts of the jaw hydatid and actinomycosis cysts and endochondromata of the phalanges and metacarpals are likewise included by some (French Waring). Primary cysts will be considered first. Blood cysts are found in degenerating sarcoma (French). Hydatid cysts are uncommon in America but may be present in individuals who have lived in countries where the disease is prevalent (Russia Armenia and the East). Such cysts affect the diaphyses of the long bones as a rule and convert the shaft into a thin walled tube which undergoes fracture as a result of slight trauma or muscular action. The existence of such cysts would hardly be suspected unless there were known hydatid disease elsewhere especially in the liver. Cysts of the jaw or dentigerous cysts may be the site of fracture. Landois has pointed out that cysts due to echinococcus cysticerci actinomycosis or chronic osteomyelitis of bacterial origin may result in fracture. While fracture through cysts often cures cysts (osteitis fibrosa cystica) fractures resulting from other types of cysts usually require open reduction and curettage. Treatment

Bone metastasis from organic malignant disease may occur in flat or long bones. Flat bones are seldom subjected to trauma, except by direct force. Long bones are subject to direct and indirect forces. The latter includes torsion and weight bearing as well as muscle play. As an illustration of this, one seldom sees a pathologic fracture of the skull or ilium.

Fractures of the phalanges of the hand and foot are not included in Table 2. In 10,400 fractures at the University Hospital up to 1926, the pathologic incidence was 0.35 per cent. MacDonald found the incidence of pathologic fractures at the Massachusetts General Hospital to be 0.18 per cent. This represented 24 pathologic cases in 1405 cases of fracture between the years 1910 and 1920.

Age and Sex.—Grossly, pathologic fracture occurs most often in the extremes of life and is determined largely by the disease which predisposes to the fracture. Nutritional defects as rickets and scurvy, for example, occur in youth. Sarcoma occurs in youth and early adult life more often than in the aged, while carcinoma, neurotrophic or atrophic changes occur oftenest

TABLE 3

(a) *Fragility due to local lesion*1 *Tumors*

Benign—cysts (cystic fibrosa), enchondroma, thyroid.

Malignant—carcunoma, sarcoma, hypernephroma, endothelioma, multiple myeloma

2 *Infections*

Acute—Calve-Ferthes, Kohler's, Kummell's, Kleinboch's and O'good Schlatter disease

Chronic—tuberculosis, syphilis, Paget's

3 *Chemical and pressure causes*(b) *Fragility due to general disease*1 *Neuropathic*2. *Senility*3 *Osteoporosis of disuse*4 *Osteomalacia, rickets, scurvy, etc*5 *Metabolic disturbances, diabetes, hyperparathyroidism*(c) *Fragility due to hereditary disease*1. *Osteogenesis imperfecta*2. *Osteosclerosis (marble bones)*3. *Gaucher's splenomegaly*

in late middle and advanced life. Infectious conditions occur in the first age period—one to twenty whereas the chronic infections do not discriminate. These factors are more intimately referred to under their respective headings later. It may be well to note at this time that the prognosis as a rule is better in the younger patients than in the older ones. One might even say that the younger the patient and the earlier the disease (with but a few exceptions) the better the prognosis and the older the patient or the longer the period of the disease the more dubious is the final hoped for result.

Classification—For reference purposes we have classified the fragility of bones under three major headings. In the main fragility is generally due to a local lesion a systemic affection or a hereditary diathesis.

FRAGILITY DUE TO LOCAL LESIONS

Bone Cysts—The first under consideration is local cystic disease of bone. Under this heading are included osteitis fibrosa cystica (giant cell tumors bone cysts etc.). Blood or dentigerous cysts of the jaw, hydatid and actinomycosis cysts and endochondromata of the phalanges and metacarpals are likewise included by some (French, Warng). Primary cysts will be considered first. Blood cysts are found in degenerating sarcoma (French). Hydatid cysts are uncommon in America but may be present in individuals who have lived in countries where the disease is prevalent (Russia, Armenia and the East). Such cysts affect the diaphyses of the long bones as a rule and convert the shaft into a thin walled tube which undergoes fracture as a result of slight trauma or muscular action. The existence of such cysts would hardly be suspected unless there were known hydatid disease elsewhere especially in the liver. Cysts of the jaw or dentigerous cysts may be the site of fracture. Landois has pointed out that cysts due to echinococcus, cysticerci, actinomycosis or chronic osteomyelitis of bacterial origin may result in fracture. While fracture through cysts often cures cysts (osteitis fibrosa cystica) fractures resulting from other types of cysts usually require open reduction and curettage. Treatment

Bone metastasis from organic malignant disease may occur in flat or long bones. Flat bones are seldom subjected to trauma, except by direct force. Long bones are subject to direct and indirect forces. The latter includes torsion and weight bearing as well as muscle play. As an illustration of this, one seldom sees a pathologic fracture of the skull or ilium.

Fractures of the phalanges of the hand and foot are not included in Table 2. In 10,400 fractures at the University Hospital up to 1926, the pathologic incidence was 0.35 per cent. MacDonald found the incidence of pathologic fractures at the Massachusetts General Hospital to be 0.18 per cent. This represented 24 pathologic cases in 1405 cases of fracture between the years 1910 and 1920.

Age and Sex.—Grossly, pathologic fracture occurs most often in the extremes of life and is determined largely by the disease which predisposes to the fracture. Nutritional defects as rickets and scurvy, for example, occur in youth. Sarcoma occurs in youth and early adult life more often than in the aged, while carcinoma, neurotrophic or atrophic changes occur oftenest

TABLE 3

(a) *Fragility due to local lesion*

1 Tumors

Benign—cysts (cystic fibrosis), enchondroma, thyroid

Malignant—carcinoma, sarcoma, hypernephroma, endothelioma, multiple myeloma

2 Infections

Acute—Calve-Perthes, Köhler's, Kummell's, Kleinboch's and Osgood-Schlatter disease

Chronic—tuberculosis, syphilis, Paget's

3 Chemical and pressure causes

(b) *Fragility due to general disease*

1 Neuropathic

2. Senility

3. Osteoporosis of disuse

4 Osteomalacia, rickets, scurvy, etc

5 Metabolic disturbances, diabetes, hyperparathyroidism

(c) *Fragility due to hereditary disease*

1 Osteogenesis imperfecta

2 Osteosclerosis (marble bones).

3 Gaucher's splenomegaly

in late middle and advanced life. Infectious conditions occur in the first age period--one to twenty, whereas the chronic infections do not discriminate. These factors are more intimately referred to under their respective headings later. It may be well to note at this time that the prognosis as a rule is better in the younger patients than in the older ones. One might even say that the younger the patient and the earlier the disease (with but a few exceptions) the better the prognosis and the older the patient or the longer the period of the disease the more dubious is the final hoped for result.

Classification—For reference purposes we have classified the fragility of bones under three major headings. In the main fragility is generally due to a local lesion, a systemic affection or a hereditary diathesis.

FRAGILITY DUE TO LOCAL LESIONS

Bone Cysts—The first under consideration is local cystic disease of bone. Under this heading are included osteitis fibrosa cystica (giant cell tumors, bone cysts etc.). Blood or dentigerous cysts of the jaw, hydatid and actinomycosis cysts and endochondromatous of the phalanges and metacarpals are likewise included by some (French, Waring). Primary cysts will be considered first. Blood cysts are found in degenerating sarcoma (French). Hydatid cysts are uncommon in America but may be present in individuals who have lived in countries where the disease is prevalent (Russia, Armenia and the East). Such cysts affect the diaphyses of the long bones as a rule and convert the shaft into a thin walled tube which undergoes fracture as a result of slight trauma or muscular action. The existence of such cysts would hardly be suspected unless there were known hydatid disease elsewhere especially in the liver. Cysts of the jaw or dentigerous cysts may be the site of fracture. Landois has pointed out that cysts due to echinococcus, cysticerci, actinomycosis or chronic osteomyelitis of bacterial origin may result in fracture. While fracture through cysts often cures cysts (osteitis fibrosa cystica) fractures resulting from other types of cysts usually require open reduction and curettage. Treatment

other than immobilization will depend on the treatment of the causative factor

Chondroma or Enchondroma.—A chondroma is a tumor composed of cartilage. Chondromata of bone are benign though those connected with soft tissues may develop into chondrosarcoma. They usually form at an epiphyseal line and extend distally—expanding widely as they grow (French). The phalanges are the commonest site, but the lower end of the femur, the great trochanter, and upper end of the humerus may also be



Fig. 545.—Bone cyst or *cystica fibrosa* with fracture. Boy, eight years old. Insignificant fall. x-Ray shows typical lesion of a large bone cyst involving upper third of humerus, through which there has occurred a pathologic fracture. The cyst has produced some thinning of the cortex, but shows little tendency to expansion of the bone. The apparent trabeculations are evidently fractured portions of the thin bone shell.

affected. Though usually found in the long bones, Babcock states they may locate about the hip joint, the neck of the scapula, and about the glenoid fossa. They are slow in growth, frequently multiple, and may be peripheral or central. The deformity of the tumor is quite marked and pain from nerve pressure may occur with ulceration of the overlying skin. Unless excised, the bone is gradually destroyed and a pathologic fracture results. If recurrence takes place and sarcomatous changes appear early,

amputation followed by radiotherapy is essential. There is no predilection as to sex or age except that the lesion does not usually occur after middle life. When the condition is brought to the attention of a surgeon only after a pathologic fracture has occurred, it is necessary in the larger long bones to excise the enchondroma prior to immobilization before union will take place. Shortening may result in small bones as the phalanges. When



Fig. 546.—Bone cyst with fracture and union. Same as Fig. 545 two and a half years after fracture. X Ray shows the bone practically restored to normal. There is slight deformity and some increased thickening of the cortex with sclerosis at the site of the fracture. It is interesting to note that the healed fracture site is much further down the shaft than was the cyst two and a half years previously. The photographer has reversed this print.

the shortening is sufficient to cause marked deformity or a disturbed functional and economical result amputation may be required.

Osteitis Fibrosa Cystica—By far the greatest number of pathologic fractures due to cystic disease of bone is the result of osteitis fibrosa cystica. About this term and several others

connoting the same condition (osteitis fibrosa, fibrous cysts, bone cysts, cystic disease of bone, fibrocystic disease of bones, von Recklinghausen's disease, etc) lies a certain amount of confusion. Geschickter and Copeland have recently clarified the situation somewhat. They have reviewed 400 cases of bone tumors of the giant-celled group, including giant-celled tumor,



Fig. 547.—Metastatic carcinoma. Woman aged fifty-two, primary lesion in the breast with generalized bone and visceral metastasis. Note the "decayed wood" appearance of the lesion before the fracture occurred (A). B shows the fracture eight weeks after the insignificant trauma. Abundant callus is present and union is solid.

osteitis fibrosa, solitary bone cyst, and are of the opinion that the three are one and the same condition in different stages and all due to trauma. The present writers are in accord with these views.

The condition occurs most often in youth and at the metaphyseal regions of the long bones chiefly the humerus femur tibia and radius. A fracture from slight violence is frequently the first intimation of trouble. The x ray findings are characteristic (Fig. 545). The fracture is not very painful and union occurs usually with a resultant cure of the cystic condition. Follow up reports have shown however that at least in the cases without fracture operation, curetting and destruction of the cyst and its contents followed by irradiation have given the most lasting cures.

Metastatic Carcinoma (Fig. 547) —Carcinoma of the bone is always metastatic or the result of invasion from an overlying tumor, as an ulcerating epithelioma of the jaw. It is well known that carcinoma especially of the breast etc. tends to bone metastases. Carcinoma of the stomach may also give rise to secondary deposits in the bones. Waring for example found metastasis to bones occurred in 53 cases (4.6 per cent) of 1144 autopsies upon cancerous patients. Of the 53 cases 34 or 64 per cent were carcinoma of the breast primarily. The first signs of malignant disease may be osteoporosis erosion and fracture. Usually more than one bone is involved. Unlike sarcoma the bone lesion is rarely large enough to command attention and the growth is slow. A moth eaten appearance or decayed wood construction with a compensatory periostitis results. The common sites for metastasis with fracture are the femur humerus ribs and sternum. Handley (Speed) in 329 cases of carcinoma of bone due to metastasis from carcinoma of the breast found the bone incidence as follows:

	Per cent
Sternum	9.0
Ribs	8.0
Femur	4.2
Spine	3.6
Humerus	2.7
Cranial bones	2.7

Handley states that in carcinoma union is the rule. Pancoast estimates that union occurs in probably 40 per cent of these cases with or without radiation.

connoting the same condition (osteitis fibrosa, fibrous cysts, bone cysts, cystic disease of bone, fibrocystic disease of bones, von Recklinghausen's disease, etc.) lies a certain amount of confusion. Geschickter and Copeland have recently clarified the situation somewhat. They have reviewed 400 cases of bone tumors of the giant-celled group, including giant-celled tumor,



Fig. 547.—Metastatic carcinoma. Woman aged fifty-two, primary lesion in the breast with generalized bone and visceral metastasis. Note the "decayed wood" appearance of the lesion before the fracture occurred (A). B shows the fracture eight weeks after the insignificant trauma. Abundant callus is present and union is solid.

osteitis fibrosa, solitary bone cyst, and are of the opinion that the three are one and the same condition in different stages and all due to trauma. The present writers are in accord with these views.

Waring classified sarcoma of bones into periosteal sarcoma and endosteal or central sarcoma. The first should not be confused with parosteal sarcoma which is sometimes termed 'periosteal fibrosarcoma'. This latter is not a true bone tumor but lies adjacent to bone and may by pressure affect bone without invading it.

Periosteal sarcoma is more common than endosteal. The metaphysis of long bones is the commonest site. Seventy two per cent (Babcock) involve the lower extremity and 82 per cent of these occur near the knee. The shoulder girdle is next in frequency. The humerus is usually attacked above the deltoid tubercle, the scapula in its glenoid cavity or spine and the clavicle in its outer one half. Other bones may be involved but are seldom fractured. The fact that the lower epiphyseal end of the femur and upper epiphysis of the tibia are the last to ossify may explain the predilection for this area (Babcock).

Trauma is said to precede 50 per cent of cases of osteogenic sarcoma and to develop within one month after injury in 30 per cent of cases. The bones concerned in the formation of the knee joint and shoulder girdle likewise receive a large share of trauma in the young among whom it most often appears. Strangely enough the lower end of the radius (though often injured) is rarely affected and there is no record of the distal end of the ulna ever being involved.

Males are effected in the proportion of 3 to 1 though females predominate during the first decade of life. Sarcoma of bone occurs chiefly in childhood before the age of twenty and is rather rare after the age of forty, except where it is secondary to Paget's disease. According to Codman (Babcock) 14 per cent of all patients with Paget's disease die of osteogenic sarcoma.

The x-ray picture of the lesion is generally characteristic. There is a fusiform swelling or spindle contour at the end of the bone. The joint or epiphysis is not invaded. The periosteum becomes markedly elevated with a thickened lipping of its margin. In 18 per cent there may be noted fanlike radiations which give it the so called sun rays appearance. Expansion of the shaft rarely takes place. The spindle mass is caused by pene-

The prognosis is, of course, very poor, as with other malignant bone affections. The local lesion causing the fracture is only an incidental part of the generalized malignancy. The prognosis is similar to that in sarcoma of which Ewing remarks "The surgical treatment of bone tumors is highly unsatisfactory." Amputation is seldom indicated from a curative point of view as it may be indicated in early cases of sarcoma. It may be performed for the patient's benefit to shorten his hospitalization and to free him from malodorous dressings.

Sarcoma (Fig. 548) — Sarcoma of bone is usually primary and of the osteogenic type. Pathologic fractures occur and union



Fig. 548.—Pathologic fracture of the clavicle due to sarcoma.

after fractures is possible, but rare (Babcock). Waring has seen union occur, but Bloodgood has seen only one case in which union occurred and one other questionable case. Meyerding (see Waring), analyzing 109 cases of sarcoma involving bone, found the different types to be as follows

	Cases
Mixed-celled sarcoma	51
Osteosarcoma	19
Chondrosarcoma	17
Round cell	14
Fibrosarcoma	8
	109

comfort for many months despite the presence of visceral metastasis (lungs) at the time of operation

Hypernephroma (Metastatic) (Fig. 549)—Hypernephroma (Grawitz tumor, suprarenal rest in kidney) is now considered to be a malignant adenoma or adenolipoma of the kidney. It occurs generally in young girls and in adult men. The condition is extremely malignant and metastasis occurs via the blood stream to the liver lungs and bones. The bones most often affected are the skull humerus and femur. Cases have been re-



Fig. 549.—Pathologic fracture of neck of femur due to hypernephroma. Note shortening and attempt at union. Female forty-two years old. Died seven months later. X Ray shows a large rarefied area in the upper end of the femur due to a metastasis from a hypernephroma. There has been shortening of the neck and some new bone formation as the result of a pathologic fracture through the area.

cently reported by Mazzini MacKechnie and by Broster. Rapid recurrence generally follows extirpation of the original tumor. Excision or amputation when pathologic fracture occurs offers no hope of cure. Death usually occurs in from two months to two years. Radiotherapy and Coley's fluid may be tried. The prognosis is more grave than that of a pathologic fracture due to sarcoid.

tration of the bone by the tumor and the formation of a mass around the shaft.

Treatment is more hopeless when a pathologic fracture occurs, than otherwise. By the time the surgeon sees the case the resulting trauma to the tissues has opened the blood and lymphatic vessels, thus predisposing to metastasis. The patient then dies from sarcomatosis. The mixed toxins of Coley, irradiation, and amputation have cured some cases of sarcoma, but rarely so when fracture occurs. Cases thought to be cured of their local lesion by irradiation generally die later from metastasis. By the time the bone is involved sufficiently to result in fracture, dissemination has either begun or occurs with the injury to the tissue at the time of fracture. Cordotomy and rhizotomy have been advised by some for the control of pain.

The senior author has successfully treated 2 cases by amputation. One was in the distal portion of the femur and one in the tibia. Both diagnoses were proved by the microscope. One case is alive at the end of eighteen years and the other at the termination of twelve years. There is no doubt that amputation is of value only when the condition has just begun and when it is distally located. A high amputation is then successful. Coley has recently reported 2 cases of the endothelioma type with apparently successful cures by operation and the use of Coley's fluid. One patient was well three years later and the second four and a half years after. Figure 550 illustrates a recent case of our own which was treated by excision and intramedullary graft.

comfort for many months despite the presence of visceral metastasis (lungs) at the time of operation

Hypernephroma (Metastatic) (Fig. 549)—Hypernephroma (Grawitz tumor suprarenal rest in kidney) is now considered to be a malignant adenoma or adenolipoma of the kidney. It occurs generally in young girls and in adult men. The condition is extremely malignant and metastasis occurs via the blood stream to the liver lungs and bones. The bones most often affected are the skull humerus and femur. Cases have been re-



Fig. 549.—Pathologic fracture of neck of femur due to hypernephroma. Note shortening and flattening at union. Female forty-two years old. Died seven months later. X-Ray shows a large rarefied area in the upper end of the femur due to a metastasis from a hypernephroma. There has been shortening of the neck and some new bone formation as the result of a pathologic fracture through this area.

cently reported by Mazzini MacKechnie and by Broster. Rapid recurrence generally follows extirpation of the original tumor. Excision or amputation when pathologic fracture occurs offers no hope of cure. Death usually occurs in from two months to two years. Radiotherapy and Coley's fluid may be tried. The prognosis is more grave than that of a pathologic fracture due to sarcoma.

tration of the bone by the tumor and the formation of a mass around the shaft

Treatment is more hopeless when a pathologic fracture occurs, than otherwise. By the time the surgeon sees the case the resulting trauma to the tissues has opened the blood and lymphatic vessels, thus predisposing to metastasis. The patient then dies from sarcomatosis. The mixed toxins of Coley, irradiation, and amputation have cured some cases of sarcoma, but rarely so when fracture occurs. Cases thought to be cured of their local lesion by irradiation generally die later from metastasis. By the time the bone is involved sufficiently to result in fracture, dissemination has either begun or occurs with the injury to the tissue at the time of fracture. Cordotomy and rhizotomy have been advised by some for the control of pain.

The senior author has successfully treated 2 cases by amputation. One was in the distal portion of the femur and one in the tibia. Both diagnoses were proved by the microscope. One case is alive at the end of eighteen years and the other at the termination of twelve years. There is no doubt that amputation is of value only when the condition has just begun and when it is distally located. A high amputation is then successful. Coley has recently reported 2 cases of the endothelioma type with apparently successful cures by operation and the use of Coley's fluid. One patient was well three years later and the second four and a half years after. Figure 550 illustrates a recent case of our own which was treated by excision and intramedullary graft.

Statistics show (Ewing) that nearly all osteogenic sarcomas prove fatal and while recovery seems to have occurred in rare cases "this fortunate outcome is the meager fruit of large numbers of useless amputations." It is our feeling that amputation in many instances has its advantages. It shortens the hospitalization of the patient. It relieves the patient of an incapacitating, often painful, frequently ulcerating foul-smelling lesion requiring painful dressings. Furthermore after such operations patients have been known to live with comparative

comfort for many months despite the presence of visceral metastasis (lungs) at the time of operation

Hypernephroma (Metastatic) (Fig. 549) —Hypernephroma (Grawitz tumor, suprarenal test in kidney) is now considered to be a malignant adenoma or adenolipoma of the kidney. It occurs generally in young girls and in adult men. The condition is extremely malignant and metastasis occurs via the blood stream to the liver, lungs and bones. The bones most often affected are the skull, humerus, and femur. Cases have been re-



Fig. 549.—Pathologic fracture of neck of femur due to hypernephroma. Note shortening and attempt at union. Female forty-two years old. Died seven months later. X-ray shows a large rarefied area in the upper end of the femur due to a metastasis from a hypernephroma. There has been shortening of the neck and some new bone formation as the result of a pathologic fracture through this area.

cently reported by Mazzini, MacKechnie and by Broster. Rapid recurrence generally follows extirpation of the original tumor. Excision or amputation when pathologic fracture occurs offers no hope of cure. Death usually occurs in from two months to two years. Radiotherapy and Coley's fluid may be tried. The prognosis is more grave than that of a pathologic fracture due to sarcoma.

Thyroid (Metastatic).—Bloodgood states that the majority of these lesions are metastases from a malignant adenoma of the thyroid gland, although other authorities consider the condition nonmalignant. Blumer has analyzed the reported cases and finds that 38 per cent occur in the bones of the face and cranium, 16 per cent in the vertebrae and only 15 per cent in the long bones—hence fracture is comparatively rare.

Endothelioma (Fig. 550).—An endothelioma is a tumor originating from endothelium, and resembling both sarcoma and carcinoma. It forms about 7 per cent (Babcock) of the sarcomas of bone.

It affects the long bones more often than the flat. The most common sites are the tibia, fibula, humerus, ulna, and the femur. Other small bones of the feet, ribs, vertebrae, etc., may be affected. In the latter locations it must be differentiated from multiple myelomata. The tumor widely involves the shaft of the long bones or starts in multiple areas. The tissue itself is soft, mushy, and whitish gray. While it destroys bone a regenerative process likewise takes place at the periosteal borders. Various layers are formed in the course of time giving the roentgenogram the peculiar appearance termed "onion layer" (Babcock).

The disease frequently follows trauma and is usually one of youth, 50 per cent of the cases occurring before the age of fifteen. Because of the pain, limitation of motion, slight fever, and leukocytosis, it may be mistaken for osteomyelitis. The joint is seldom involved and pathologic fracture occurs late.

Metastasis via the blood or lymphatic occurs with great rapidity in the lungs, skull, various bones, liver, spleen, and regional lymph nodes.

The prognosis is very poor as death generally occurs in from six months to two years. The disease is very sensitive to irradiation.

Treatment consists of immobilization and possibly irradiation. Union may occur as temporary improvement or retrogression takes place with radiotherapy. If the condition occurs

in an extremity and is recognized before metastasis takes place, amputation in our opinion should be employed



A

B

Fig. 550.—Male age 1 thirty two with a history of neuralgic pains in his arm and shoulder for eighteen months previous. On 1/24/30 while steering a small car he suddenly experienced a sharp pain and helplessness in his right arm. His physician diagnosed a fracture and x ray revealed the above described as a fracture through a bone cyst myeloma or giant-celled tumor. The x ray (B) taken three months later shows extensive absorption of bone with no regeneration and no union of the fracture. The diagnosis now was sarcoma or Ewing's tumor or giant-celled tumor. A cortical lesion diagnosed as bone cyst was discovered in the shaft of the ulna of the same limb other bones of the skeleton were negative for tumor evidence. The lesion of the humerus was excised and a filula transplant resulted in an excellent union now four months later. The microscopical diagnosis was angio-endothelioma.

Multiple Myeloma (Figs. 551-552).—Myelomata in comparison with the single benign myeloma of bone are multiple malignant and subject to metastases. Fortunately the condition is rare

(Waring). The bones most commonly affected are the ribs, sternum, vertebrae, cranium, ilium, and (very rarely) the long bones of the upper extremity. Often the first symptom is pain in one of the areas most affected. As the disease progresses metastases take place in other bones. When the spinal column is affected the pressure on the cord may resemble that of a spinal cord tumor. Pathologic fracture is seldom seen as the flat bones are oftenest involved. Anemia is sometimes present. Males, generally be-



Fig. 551.—Pathologic fracture at the surgical neck of the humerus due to multiple myelomata. Female, forty-six years of age. Multiple fractures occurred in both femurs. x-Ray shows a fracture through a large area of rarefaction in the upper end of the humerus. A similar rarefied area is to be seen involving the medullary cavity in the midportion of the shaft. Note the thinning of the cortex by the myelomatous tumors predisposing the bone to pathologic fractures. This patient has a dozen or more lesions demonstrable in the skeleton by x-ray. Fractures were present also in both femora. (See Fig. 552.)

tween forty and sixty years of age, are most likely to be affected. The prognosis is very poor as death usually occurs in a few months. Surgery or radiation is of little value because of the

widespread metastases. Treatment is directed to immobilization, sedatives and attending complications.

Infections.—The infectious diseases of bone leading to pathologic fracture are subdivided into the acute and chronic.



Fig. 552.—Pathologic fractures due to multiple myeloma. Same case as Fig. 551. Death occurred before union could take place. Further fractures occurred. X Ray shows numerous osteolytic areas of rarefaction within the medullary cavity of each femur. These areas are the result of bone destruction characteristic of multiple myeloma. There is a fracture through the involved portion of the left femur and multiple fractures in the right with accompanying marked deformity.

Acute Pyogenic Infections (Figs. 553-554).—Acute osteomyelitis may form a localized abscess involving a large portion of a bone and lead to fracture. As a rule however more extensive destruction takes place with a resultant periostitis, necrosis, sequestrum formation and pathologic fracture. The first two decades of life (miles particularly) are probably more often affected than any other. The condition is sometimes erroneously diagnosed rheumatism, subdeltoid bursitis, etc. This is understandable when x rays taken at the beginning of

pain may be negative for bony pathology. The treatment is essentially that of an infected compound fracture, namely, adequate drainage plus immobilization. When such cases come to the surgeon early, the prognosis is good. In neglected cases, non-union may occur, particularly when improper splinting has been applied. Union is the rule in pathologic fractures due to acute osteomyelitis where early drainage has been secured. Excessive callus is frequently seen.



Fig. 553.—Pathologic fracture due to chronic osteomyelitis of nine weeks' duration. Diagnosed rheumatism by the first physician. Abscess and fracture resulted. Condition spread to shaft and caused a second fracture. Amputation eventually performed. X-Ray shows a fracture of the surgical neck of the humerus through a rarefied area which extends for a considerable distance down the medullary cavity of the bone. A low-grade osteomyelitis showing but slight reaction to the infectious process.

Chronic Infections (Fig. 555) —*Syphilis*—Syphilitic disease of bone *per se* is seldom a cause of pathologic fracture. Such fractures, though, occur fairly often in patients with cerebro-spinal syphilis.

The local affection of bones is generally a periostitis which results in a thickened cortex and osteosclerosis. Nodular swell-

ings may occur as in "saber shin." Subperiosteal gummata may destroy bone and weaken it sufficiently to cause pathologic fracture. This is particularly true where an ulceration or infection is engrafted upon a secondary osteomyelitis. Constant has reported pathologic fractures of the femur due to syphilitic osteomyelitis. Silhol has reported a similar case with recurrence



Fig. 554.—Acute osteomyelitis of femur and pathologic fracture. Boy, thirteen years old. Hurt thigh in football. Incision revealed an abscess with a periostitis. Three weeks later present picture showed fracture. X Ray shows an oblique fracture at the junction of the middle and upper thirds of the right femur. The periosteum is elevated and thickened and there is an irregularity and mottling of the bone in the region of the fracture indicative of an acute osteomyelitis.

Achard and Walter have made a study of clavicular fractures in syphilites. Figure 555 shows a personal case.

Tuberculous Osteomyelitis—These affections are often seen in the phalangeal, tarsal and carpal bones of children as strumous

dactylitis. There is a localized fusiform swelling of a phalanx or metacarpal bone, caused by a tuberculous caseous process that breaks through the cortex. In adults, a diffuse thickening from periostitis and the formation of a central sequestrum occurs. With necrosis, a pathologic fracture may take place.

The disease attacks long bones in the region of the epiphyses. The short long bones are usually affected nearer the shaft center.



The femur, tibia, humerus, and bones of the forearm are the ones most often fractured. The ribs may be invaded by extension. Leuormant has reported pathologic fractures of ribs in tuberculous osteitis.

In America the condition is on the wane, due no doubt to better milk laws. The junior author has had occasion to see innumerable cases of tuberculous osteomyelitis in Turkey, the

Balkans and southern Russia where the majority of cows are affected with bovine tuberculosis. The condition occurred most often before the age of eighteen.

In addition to immobilization local surgical interference is generally necessary, sequestrectomy, curettage and drainage. The best results are secured by direct exposure of the bone to sun light, the administration of high grade milk in large quantities and codliver oil. In hot weather, ergosterol, viosterol, acterol etc., are better tolerated than codliver oil. In the winter the ultraviolet ray should be used locally and over the body surface. The latter seems to promote calcium absorption. Callus is generally abundant and the prognosis as to union is good. If proper attention is not paid to the underlying cause chronic osteomyelitis results.

Fig. 546.—Lager's disease with pathologic fracture of femur. Female, seventy three years old. While standing leg gave way, very slight discomfort. x Ray shows marked thickening of the cortex and irregular areas of bone density characteristic of Lager's disease. x Ray of the skull will usually confirm this diagnosis.

Paget's Disease (Figs. 556, 557) —Paget's disease is a condition of unknown origin, and very likely due to an infectious process. It is a chronic, progressive, and symmetrical disease affecting chiefly the long bones, skull, and spine. Early hyperemia, bone absorption, and softening take place. These changes are followed by bending, thickening, sclerosis, and a tendency to sarcomatous change.

Fig. 557 —United pathologic fracture due to Paget's disease. Same case as Fig. 556. Shows union ten weeks after Russell traction treatment. Note the dense callus formation. x-Ray shows a pathologic fracture in the right

There is considerable thickening of the cortex throughout. The appearance is that of Paget's disease.

According to Babcock the marrow first becomes vascular and the bone, rarefied and partially decalcified, bends under pressure. Later excessive bone formation occurs with calcification and

sclerosis. It is during this latter stage that pathologic fracture is most apt to occur.

The immediate production of fracture is generally caused by two principal factors. First in this stage of the disease the muscular structures tend to waste and are no longer capable of acting as shock absorbers. Second the overcalcified bone is like an old automobile spring that has lost its flexibility. A moderate amount of direct force or torsion with the defensive muscles now weakened results in a fracture. This is similar to the fractures occurring in "marble bones" or osteosclerosis generalisata. The bones in this latter condition are also deficient or lacking in elasticity.

The curved legs, bowed knees, kyphotic spine and anthropoid carriage attest the progress of this incurable disease. The femur and humerus are the bones most liable to fractures. The fracture line itself is characteristic, and generally is clear cut, transverse or of the "step type." Union occurs, but is slow and prolonged immobilization is required. Excessive callus is the rule.

The progress is favorable as far as eventual union is concerned but it is grave inasmuch as 14 per cent (Codman) of the patients die of a secondary osteogenic sarcoma. "If there were nonunion of a fracture in a bone evidently an example of Paget's disease I should be suspicious of secondary sarcoma and amputate at once (Bloodgood). The presence of osteogenic sarcoma in later life is almost presumptive evidence (Babcock) of Paget's disease. Recurrent fractures are apt to follow.

During the progress of the general disease the skull becomes extremely thick and the intracranial space decreases. As a result severe headache, cerebral pressure symptoms, and mental deterioration take place. In the elderly, softening of the fractured ends may develop into sarcoma.

No cure for Paget's disease has been discovered. Parathyroid thyroid, calcium therapy and irradiation have been tried but are not specific. As the condition is often ushered in with a slight fever, dull aching pains and hyperplasia of bones it is not without hope that some one may yet discover an infectious agent to be its cause and a subsequent cure result.

Paget's Disease (Figs 556, 557).—Paget's disease is a condition of unknown origin, and very likely due to an infectious process. It is a chronic, progressive, and symmetrical disease affecting chiefly the long bones, skull, and spine. Early hyperemia, bone absorption, and softening take place. These changes are followed by bending, thickening, sclerosis, and a tendency to sarcomatous change.

1

Fig 557.—United pathologic fracture due to Paget's disease. Same case as Fig 556. Shows union ten weeks after Russell traction treatment. Note the dense callus formation. x-Ray shows a pathologic fracture in the right femur junction of the middle and lower thirds. The fragments are in good position. There is considerable bone callus present at the site of the fracture. The entire shaft shows diffuse and irregular areas of increased bone density. There is considerable thickening of the cortex throughout. The appearance is that of Paget's disease.

sclerosis. It is during this latter stage that pathologic fracture is most apt to occur.

The immediate production of fracture is generally caused by two principal factors. First in this stage of the disease the muscular structures tend to waste and are no longer capable of acting as shock absorbers. Second the overcalcified bone is like an old automobile spring that has lost its flexibility. A moderate amount of direct force or torsion with the defensive muscles now weakened results in a fracture. This is similar to the fractures occurring in 'marble bones' or osteosclerosis generalisata. The bones in this latter condition are also deficient or lacking in elasticity.

The curved legs, bowed knees, kyphotic spine and anthropoid carriage attest the progress of this incurable disease. The femur and humerus are the bones most liable to fractures. The fracture line itself is characteristic and generally is clear cut, transverse or of the 'step type'. Union occurs but is slow and prolonged immobilization is required. Excessive callus is the rule.

The progress is favorable as far as eventual union is concerned but it is grave inasmuch as 14 per cent (Codman) of the patients die of a secondary osteogenic sarcoma. 'If there were nonunion of a fracture in a bone evidently an example of Paget's disease I should be suspicious of secondary sarcoma and amputate at once' (Bloodgood). The presence of osteogenic sarcoma in later life is almost presumptive evidence (Babcock) of Paget's disease. Recurrent fractures are apt to follow.

During the progress of the general disease the skull becomes extremely thick and the intracranial space decreases. As a result severe headache, cerebral pressure symptoms and mental deterioration take place. In the elderly softening of the fractured ends may develop into sarcoma.

No cure for Paget's disease has been discovered. Parathyroid, thyroid, calcium therapy and irradiation have been tried but are not specific. As the condition is often ushered in with a slight fever, dull aching pains and hyperplasia of bones it is not without hope that some one may yet discover an infectious agent to be its cause and a subsequent cure result.



Fig. 558



Fig. 559

Figs. 558, 559.—Osteochondritis juvenalis femoris girl, aged eleven. In June began limping. In August an x ray was reported negative. No pain. In December, four months later, while walking on a level pavement, the

Fragility Due to Infection of Epiphyseal Areas (Figs. 558, 559)—Recent scientific advancement has been instrumental in clearing up the etiology of obscure diseases of the past. Among this group are various afflictions of the epiphyseal areas of growing bone. While mild trauma enters into their production, systemic infection undoubtedly leads to a low grade inflammatory state that predisposes to dissolution. The following conditions fall into this category.

Osteochondritis deformans juvenilis coxae (Legg's or Calvé Perthes disease)

Pathologic separation of the epiphysis of the head of the femur results in deformity and shortening unless detected and treated early. Immobilization in a Whitman cast and prevention of too early weight bearing afterward suffice for a cure. The prognosis is good.

Epiphysitis of the tarsal scaphoid or Kohler's disease Elimination of foci of infection, attention to static requirements and immobilization bring favorable end results.

Kummell's disease or traumatic spondylitis Local trauma is often the exciting factor causing this condition though x rays at the time of injury fail to show any pathology. The patient recovers from this stage which is thought to be a hemorrhagic effusion and at a later date a pathologic compression fracture of the vertebrae develops. The treatment is immobilization of the spine by conservative methods if the deformity is slight or else by the Albee fusion operation.

Kienboch's disease of the carpal scaphoid Trauma has been found by Goldsmith and by others to enter into the causation of this condition. The original trauma however is never sufficient to produce a fracture hence the fragmentation that occurs at a later date is pathologic. Injury to the local blood supply undoubtedly causes the osteoporosis. The prognosis is fairly good. If palmar flexion splints do not effect a good functioning hand the bone should be excised.

Epiphysitis of the tibial tubercle or Osgood Schlatter disease is seen most often in adolescent boys. The treatment consists of immobilizing the knee joint in 5 to 10 degree flexion for



Fig. 558



Fig. 559

Figs. 558, 559.—Osteochondritis juvenalis femoris girl, aged eleven. In June began limping. In August an x-ray was reported negative. No pain. In December, four months later, while walking on a level pavement, the limb gave way with resultant slight pain. x-Ray at this time revealed an epiphyseal separation, with diaphyseal bone vacuolization (Fig. 558). Diag-

Fig. 558. — Osteochondritis juvenalis femoris. Girl, aged eleven.

"fibrosarcoma of soft parts causing pathologic fracture of the femur and giving an x ray appearance of penosteal sarcoma" A double fracture of the mandible predisposed by an impacted molar has been described by Crich



Fig. 561.—Pathologic fractures of the neck of both femurs due to Charcot's joints. Male aged fifty two. Slightly painful swelling for one year. No trauma. Walking on arrival. x Ray shows evidence of an old fracture of the neck of each femur with marked upward displacement of the shaft. The acetabula are shallow and rarefied. The head of each femur is flattened and also shows rarefaction. These fractures never unite.

FRAGILITY DUE TO GENERAL DISEASE

Neuropathic (Fig. 562) — There are certain diseases affecting the central nervous system in which pathologic fractures occur. The most common are tabes dorsalis, paresis, syringomyelia, spina bifida, hemiplegia and infantile paralysis.

The exact cause of predisposition to fractures in these conditions is not as yet known. No doubt there are several. It is known that injury to a nerve supplying a part causes trophic disturbances. An atrophic bone readily fractures. Allison and Brooks have shown that bone atrophy of disuse is a quantitative

approximately three weeks with guarded activities immediately afterward.

Local Pressure (Fig. 560).—Local pressure on bone may lead to necrosis and subsequent pathologic fracture. Some of these causes are: Pressure upon a contiguous tumor, pressure upon ribs, sternum, or vertebrae, pressure from a tight encircling wire



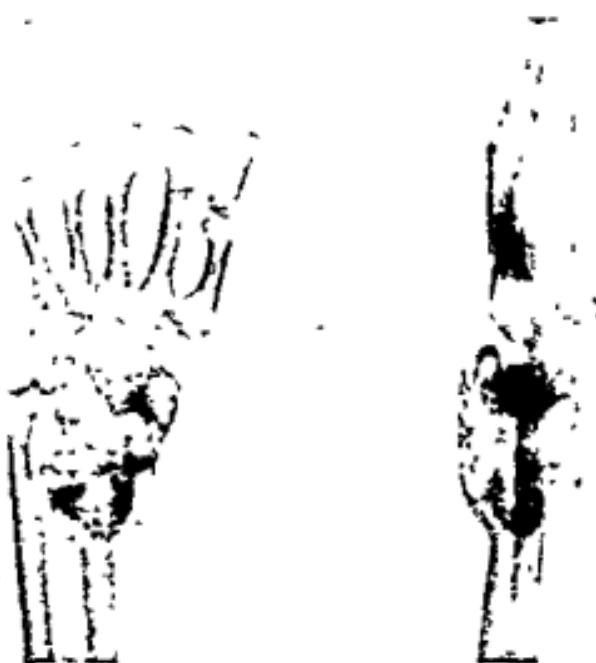

Fig. 560.—Giant-cell tumor, cystica fibrosa, chondroma or myeloma of the lower radius. Male, nineteen years old, while receiving radiotherapy had to be splinted indefinitely. Note atrophy of disuse of phalanges. Had ulnar neuritis from pressure. x-Ray shows a large tumor involving the lower portion of the radius. It has the characteristic trabeculated or "soap bubble" appearance of giant-cell tumor. There has been a gradual expansion of the cortex which is everywhere intact. Note the abruptness with which the tumor stops in its upper portion, this indicating its benign character. There is a fracture through the head of the fifth metacarpal, evidently from atrophy of disuse. Further, note the pressure absorption in the ulna opposite the radial tumor.

or metallic band. The treatment consists of removal of the cause when such is possible. A personal case is recorded in which the fracture was due to pressure necrosis resulting from the application of a Parham-Martin band in another hospital. Garr has reported a similar case. Kilgore and Chamberlain have reported

each year 12 to 15 cases of pathologic fracture or fracture dislocation in tabetics. They are usually near the joints accompanied by much bone change of a rarefying or hypertrophic character of typical Charcot joints and are quite painless. Some patients present three to five fractures at the same time.

Cotton is of the belief that 'fractures in tabetics are hardly spontaneous, they depend on incoordinate but powerful muscle action (as in fractures due to feats of strength) for, contrary to the common statement the bones of tabetics are apt to be heavy and hard rather than atrophic.'

Pathologic fractures in tabetics usually occur late in the disease when these patients are bedridden and their paralyzed extremities are in an atrophic stage. False claims (I trench) of rough handling by attendants may be made. The femur is probably most often affected occasionally the clavicle may also be affected. The diagnosis rests partly upon the history, physical findings, blood or spinal Wassermann test and the x-ray picture.

Treatment consists of proper immobilization, active anti-syphilitic treatment including large doses of iodides (Babcock) and drainage or dressings where a mixed infection osteomyelitis has occurred.

The prognosis is good as a whole particularly where the disease is local. Speed agrees that most tabetics even with Charcot's joints heal though with deformed but nevertheless functioning joints.

Syringomyelia. Fractures in this condition are usually observed in the upper extremities while tabes which simulates it somewhat generally causes fractures in the lower limbs. The patient may not recall any traumatic cause being insensible to pain. Schultze reports a baker who fractured his arm during ordinary kneading of dough. The patient felt no pain but the crepitus and shape of his arm attracted his attention. A patient of Bernhardt's also sustained a fracture of the ulna while at work but continued to break stones. The next day he even carried water before consulting a doctor. Schlesinger reports a woman who heard a crackling sound while turning a bed cover. She then found that she had fractured both bones of her fore-

rather than a qualitative chemical change. The chemical constituents of the bone making for strength and elasticity are deficient. The bone is fragile and it breaks easily. Other accessory factors, such as loss of pain and sensation, weak, atrophic musculature, and hypoplasia of bone, may play a part.



Fig. 562.—United pathologic fracture of neck of femur due to osteomalacia. Female, aged twenty-three years. Fractured hip when nine years old and femur when nineteen years of age. Concave cortex is thick. x-Ray shows an old united fracture of the neck of the femur with consequent deformity of the hip joint. There is marked decrease in density and a loss of the normal bone trabeculations as compared with the opposite femur. The shaft distal to the trochanters shows bowing with thickening of the cortex on its entire inner aspect evidently the result of faulty weight bearing in an osteoporotic bone.

Tabes Dorsalis and Paresis—The greatest number of pathologic fractures in syphilitic patients occurs in tabetics and in paretics. According to Speed "the nervous system also has on bone an influence which predisposes to fractures. Neurotrophic influences in insanities, in paralyses and particularly in tabes must be considered. In the Cook County Hospital there are

of the form of immobilization and finally economical and functional considerations. The patient is elderly and bedridden. The extremity is paralyzed and functionless with or without union. Why then restore bony alignment in a paralyzed extremity at the cost of life from complications? The time will come when useless limbs will be amputated.

Infantile Paralysis — In either infantile spinal paralysis or the cerebral paralysis of children the growth of the bones in the affected extremity does not keep pace with the normal side. Bone hypoplasia and a retardation of bone growth may accompany bony and muscular atrophy. Willard mentions bone atrophy following poliomyelitis. Hassin and his associates have reported a number of cases. The question is unsettled as to whether the lack of regenerative power of bone in cases of paralysis is due to disuse or trophic disturbances. Putzu found experimentally that nerve trunk lesions have no effect on the formation of callus. Others have reported differently. Allison and Brooks show the effects of disuse in the production of bone atrophy. Tumpeer and McNeely have recently reported 2 cases of fractures in poliomyelitis.

Delayed union and refractures are apt to occur.

Osteoporosis of Disuse — Osteoporosis of disuse is essentially bone atrophy due to prolonged immobilization or insufficient motion in a part. Bone stability is apparently due to proper nutrition supplied by an adequate circulation or tissue respiration. When either of the latter is interfered with de calcification results. Hypomotility decreases tissue respiration. This condition is frequently observed in extremities that have been over immobilized or have not functioned because of paralysis. It is encountered in the extremities of hemiplegics in flaccile paralytics, deltoid, musculospiral and circumflex paralysis etc.

The prognosis is good if there is no accompanying nerve paralysis though in the aged senile changes etc must be remembered. As a rule early mobilization, diathermy, baking massage and passive motions bring a good result. An unusual case is that of a young man (Fig. 560) who developed a pathologic

arm Schultzer finds, curiously, that the right side is seldom affected, and the lower extremities rarely.

The fractures are apt to occur only in the late stages of syringomyelia. Normally, they heal quite rapidly or may require a long time, and pseudo-arthroses may form. The callus may be normal in amount or superfluous. It is the opinion of Schultzer that because of the loss of pain and muscle sense, the patient may not be aware that he is subjecting his muscles to any excessive strain. Similar instances are seen in normal individuals performing "feats of strength." Recent articles regarding pathologic fractures occurring in this condition have been published by Koch and others.

Spina Bifida.—Pathologic fractures in the lower extremity have been noted in cases of spina bifida. Its occurrence is not common. Its cause is attributed to bone atrophy as a result of the involvement of the lower spinal nerves in the meningocele. It may, however, be due to atrophy of disuse where the lower limbs are paralyzed. Where the neurotrophic condition has affected the growth of the bone, hypoplasia of bone rather than atrophy may occur. An eight-year-old boy under our present care illustrates this.

Union may be normal or delayed. The prognosis depends upon the etiologic factor. Treatment consists of immobilization and operative correction of the meningocele.

Hemiplegia.—Fractures due to bone atrophy and disuse usually occur in elderly hemiplegics. Often they are bedridden, though a defensive movement in an ambulatory case may result in fractures. The site of fractures is usually the anatomical neck or upper shaft of the femur. Occasionally the humerus suffers. Experience has taught us that the usual treatment of the past (plaster cast) is often inadvisable. As a general rule, the Russell apparatus is the most satisfactory treatment for the femur fractures. It is best to keep the patient in semi-Fowler position.

of the form of immobilization and finally economical and functional considerations. The patient is elderly and bedridden. The extremity is paralyzed and functionless with or without union. Why, then, restore bony alignment in a paralyzed extremity at the cost of life from complications? The time will come when useless limbs will be amputated.

Infantile Paralysis—In either infantile spinal paralysis or the cerebral palsy of children the growth of the bones in the affected extremity does not keep pace with the normal side. Bone hypoplasia and a retardation of bone growth may accompany bony and muscular atrophy. Willard mentions bone atrophy following poliomyelitis. Hassin and his associates have reported a number of cases. The question is unsettled as to whether the lack of regenerative power of bone in cases of paralysis is due to disuse or trophic disturbances. Putzu found experimentally that nerve trunk lesions have no effect on the formation of callus. Others have reported differently. Allison and Brooks show the effects of disuse in the production of bone atrophy. Tumpey and McNeely have recently reported 2 cases of fractures in poliomyelitis.

Delayed union in fractures are apt to occur.

Osteoporosis of Disuse—Osteoporosis of disuse is essentially bone atrophy due to prolonged immobilization or insufficient motion in a part. Bone stability is apparently due to proper nutrition supplied by an adequate circulation or tissue respiration. When either of the latter is interfered with decalcification results. Hypomotility decreases tissue respiration. This condition is frequently observed in extremities that have been over immobilized or have not functioned because of paralysis. It is encountered in the extremities of hemiplegics in infantile paralyses, deltoid, musculospiral and circumflex paralysis etc.

The prognosis is good if there is no accompanying nerve palsy, though in the aged senile changes etc must be remembered. As a rule early mobilization, diathermy, baking massage and passive motions bring a good result. An unusual case is that of a young man (Fig. 560) who developed a pathologic

arm. Schultzer finds, curiously, that the right side is seldom affected, and the lower extremities rarely.

The fractures are apt to occur only in the late stages of syringomyelia. Normally, they heal quite rapidly or may require a long time, and pseudo-arthroses may form. The callus may be normal in amount or superfluous. It is the opinion of Schultzer that because of the loss of pain and muscle sense, the patient may not be aware that he is subjecting his muscles to any excessive strain. Similar instances are seen in normal individuals performing "seats of strength." Recent articles regarding pathologic fractures occurring in this condition have been published by Koch and others.

Spina Bifida.—Pathologic fractures in the lower extremity have been noted in cases of spina bifida. Its occurrence is not common. Its cause is attributed to bone atrophy as a result of the involvement of the lower spinal nerves in the meningocele. It may, however, be due to atrophy of disuse where the lower limbs are paralyzed. Where the neurotrophic condition has affected the growth of the bone hypoplasia of bone rather than atrophy may occur. An eight-year-old boy under our present care illustrates this.

Union may be normal or delayed. The prognosis depends upon the etiologic factor. Treatment consists of immobilization and operative correction of the meningocele.

Hemiplegia—Fracture, due to bone atrophy and disuse, usually occur in elderly hemiplegics. Often they are bedridden though a defensive movement in an ambulatory case may result in fractures. The site of fractures is usually the anatomical neck or upper shaft of the femur. Occasionally the humerus suffers. Experience has taught us that the usual treatment of the past (plaster cast) is often inadvisable. As a general rule the Russell apparatus is the most satisfactory treatment for the femur fractures. It is best to keep the patient in semi-Fowler position.

The reasons that have led us to adopt this form of treatment are: The frequent occurrence of hypostatic congestion and pneumonia, and decubitus in cases treated with a plaster cast; difficult nursing care, delayed or nonunion in many cases, regardless

of the form of immobilization and finally economical and functional considerations. The patient is elderly and bedridden. The extremity is paralyzed and functionless with or without union. Why then restore bony alignment in a paralyzed extremity at the cost of life from complications? The time will come when useless limbs will be amputated.

Infantile Paralysis —In either infantile spinal paralysis or the cerebral paralysis of children the growth of the bones in the affected extremity does not keep pace with the normal side. Bone hypoplasia and a retardation of bone growth may accompany bony and muscular atrophy. Willard mentions bone atrophy following poliomyelitis. Hassin and his associates have reported a number of cases. The question is unsettled as to whether the lack of regenerative power of bone in cases of paralysis is due to disuse or trophic disturbances. Putzu found experimentally that nerve trunk lesions have no effect on the formation of callus. Others have reported differently. Allison and Brooks show the effects of disuse in the production of bone atrophy. Tumpeer and McNeely have recently reported 2 cases of fractures in poliomyelitis.

Delayed union and refractures are apt to occur.

Osteoporosis of Disuse —Osteoporosis of disuse is essentially bone atrophy due to prolonged immobilization or insufficient motion in a part. Bone stability is apparently due to proper nutrition supplied by an adequate circulation or tissue respiration. When either of the latter is interfered with decalcification results. Hypomotility decreases tissue respiration. This condition is frequently observed in extremities that have been over immobilized or have not functioned because of paralysis. It is encountered in the extremities of hemiplegics in infantile paralytics, deltoid, musculospiral and circumflex paralysis etc.

The prognosis is good if there is no accompanying nerve palsy though in the aged senile changes etc must be remembered. As a rule early mobilization diarrhea, baking this age and passive motions bring a good result. An unusual case is that of a young man (Fig. 560) who developed a pathologic

arm. Schultzer finds, curiously, that the right side is seldom affected, and the lower extremities rarely.

The fractures are apt to occur only in the late stages of syringomyelia. Normally, they heal quite rapidly or may require a long time, and pseudo-arthroses may form. The callus may be normal in amount or superfluous. It is the opinion of Schultzer that because of the loss of pain and muscle sense, the patient may not be aware that he is subjecting his muscles to any excessive strain. Similar instances are seen in normal individuals performing "feats of strength." Recent articles regarding pathologic fractures occurring in this condition have been published by Koch and others.

Spina Bifida.—Pathologic fractures in the lower extremity have been noted in cases of spina bifida. Its occurrence is not common. Its cause is attributed to bone atrophy as a result of the involvement of the lower spinal nerves in the meningocele. It may, however, be due to atrophy of disuse where the lower limbs are paralyzed. Where the neurotrophic condition has affected the growth of the bone, hypoplasia of bone rather than atrophy may occur. An eight-year-old boy under our present care illustrates this.

Union may be normal or delayed. The prognosis depends upon the etiologic factor. Treatment consists of immobilization and operative correction of the meningocele.

Hemiplegia.—Fractures due to bone atrophy and disuse usually occur in elderly hemiplegics. Often they are bedridden, though a defensive movement in an ambulatory case may result in fractures. The site of fractures is usually the anatomical neck or upper shaft of the femur. Occasionally the humerus suffers. Experience has taught us that the usual treatment of the past (plaster cast) is often inadvisable. As a general rule the Russell apparatus is the most satisfactory treatment for the femur fractures. It is best to keep the patient in semi-Fowler position.

The reasons that have led us to adopt this form of treatment are: The frequent occurrence of hypostatic congestion and pneumonia, and decubitus in cases treated with a plaster cast, difficult nursing care, delayed or nonunion in many cases, regardless

of the form of immobilization, and finally economical and functional considerations. The patient is elderly and bedridden. The extremity is paralyzed and functionless with or without union. Why, then, restore bony alignment in a paralyzed extremity at the cost of life from complications? The time will come when useless limbs will be amputated.

Infantile Paralysis —In either infantile spinal paralysis or the cerebral paralysis of children the growth of the bones in the affected extremity does not keep pace with the normal side. Bone hypoplasia and a retardation of bone growth may accompany bony and muscular atrophy. Willard mentions bone atrophy following poliomyelitis. Hassin and his associates have reported a number of cases. The question is unsettled as to whether the lack of regenerative power of bone in cases of paralysis is due to disuse or trophic disturbances. Putzu found experimentally that nerve trunk lesions have no effect on the formation of callus. Others have reported differently. Allison and Brooks show the effects of disuse in the production of bone atrophy. Tumpey and McNeely have recently reported 2 cases of fractures in poliomyelitis.

Delayed union and refractures are apt to occur.

Osteoporosis of Disuse —Osteoporosis of disuse is essentially bone atrophy due to prolonged immobilization or insufficient motion in a part. Bone stability is apparently due to proper nutrition supplied by an adequate circulation or tissue respiration. When either of the latter is interfered with decalcification results. Hypomotility decreases tissue respiration. This condition is frequently observed in extremities that have been over immobilized or have not functioned because of paralysis. It is encountered in the extremities of hemiplegics, infantile paralytics, deltoid musculospiral and circumflex paralytics, etc.

The prognosis is good if there is no accompanying nerve paralysis though in the aged senile changes, etc. must be remembered. As a rule early mobilization, diathermy, baking, massage and passive motions bring a good result. An unusual case is that of a young man (Fig. 560) who developed a pathologic

arm. Schultzer finds, curiously, that the right side is seldom affected, and the lower extremities rarely.

The fractures are apt to occur only in the late stages of syringomyelia. Normally, they heal quite rapidly or may require a long time, and pseudo-arthroses may form. The callus may be normal in amount or superfluous. It is the opinion of Schultzer that because of the loss of pain and muscle sense, the patient may not be aware that he is subjecting his muscles to any excessive strain. Similar instances are seen in normal individuals performing "feats of strength." Recent articles regarding pathologic fractures occurring in this condition have been published by Koch and others.

Spina Bifida — Pathologic fractures in the lower extremity have been noted in cases of spina bifida. Its occurrence is not common. Its cause is attributed to bone atrophy as a result of the involvement of the lower spinal nerves in the meningocele. It may, however, be due to atrophy of disuse where the lower limbs are paralyzed. Where the neurotrophic condition has affected the growth of the bone hypoplasia of bone rather than atrophy may occur. An eight-year old boy under our present care illustrates this.

Union may be normal or delayed. The prognosis depends upon the etiologic factor. Treatment consists of immobilization and operative correction of the meningocele.

Hemiplegia. — Fractures due to bone atrophy and disuse usually occur in elderly hemiplegics. Often they are bedridden, though a defensive movement in an ambulatory case may result in fractures. The site of fractures is usually the anatomical neck or upper shaft of the femur. Occasionally the humerus suffers. Experience has taught us that the usual treatment of the past (plaster cast) is often inadvisable. As a general rule the Russell apparatus is the most satisfactory treatment for the femur fractures. It is best to keep the patient in semi-Fowler position.

The reasons that have led us to adopt this form of treatment are: The frequent occurrence of hypostatic congestion and pneumonia, and decubitus in cases treated with a plaster cast; difficult nursing care, delayed or nonunion in many cases regardless

pregnant have a poor diet and suckle their young for one to two years in the belief that pregnancy can be avoided thereby

War and famine osteomalacia was observed very often among the Central Powers during the great war. Maxwell (Peking, China) claims that osteomalacia is seen more often in India, Kashmir and Northern China than in any other country. In the latter place there are at least 40,000 to 50,000 cases mostly found in the uplands of Shansi and Shensi in the middle belt of Kansu and in Manchuria. It is occasionally found in isolated cases all over the Republic of China. Hunger or starvation osteomalacia as it is also called is due to a long continued improperly balanced diet. Lack of fresh foods containing vitamins and absorbable calcium has been found to be the cause. Recently we have observed this condition in a twenty-eight year old female dietitian who through voluntary dietary restriction to make herself thin so succeeded that her tissues were that of a case of rickets. She was nearly 6 feet tall and weighed only 100 pounds. She was devoid of subcutaneous adipose tissue and the osseous system was quite porous. The fracture sustained was an intra capsular one of the femur with practically no pain. She has made an excellent recovery through immobilization diet and ergosterol.

The condition when due to famine affects naturally both sexes and all ages. The diagnosis is generally made by x-ray. When the disease has progressed for a long time before fracture bowing of the femur and pelvic deformity may be physically observable. The roentgenogram of the fractured and other bones reveals a teoporosis. The degree of bone porosity varies with the stage or severity of the disease. The bones are lacking in calcium and the blood content of calcium may be as low as 5 to 6 mg (Mills and Leng). Bending of the long bones is often noted. It is due to weight bearing and bow string muscle action.

The prognosis is favorable. Union may be delayed if metabolic needs are not appreciated. Refracture may occur for the same reason. In addition to immobilization treatment should be directed to the causative factor. In the case of famine osteomalacia a normal diet should immediately be given. It

fracture of his fifth metacarpal as a result of prolonged immobilization of the wrist (and possibly from nerve pressure) while being given radiotherapy for a giant-cell tumor of the lower end of the radius.

Osteomalacia (Fig. 563).—Osteomalacia is an abnormal softening of the skeletal system. It affects adults primarily.



Fig. 563.—United pathologic fracture of femur due to osteomalacia. Same case as Fig. 562. Apparent bone density is due to reprint over exposure. Note bowing of femur, Wolf's jaw and Querstreffen lines. x-Ray (see last sentence in preceding illustration). Numerous Querstreffen lines are to be seen in the lower half of femur, indicating periods of arrested development.

So-called "juvenile osteomalacia" as a rule is osteogenesis imperfecta, with which it is often confused. In America, osteomalacia occurs most often in lactating women and is fairly common among those (Italian and Austrian) who are often

pregnant have a poor diet and suckle their young for one to two years in the belief that pregnancy can be avoided thereby

War and famine osteomalacia was observed very often among the Central Powers during the great war. Maxwell (Peking China) claims that osteomalacia is seen more often in India, Kashmir and Northern China than in any other country. In the latter place there are at least 40,000 to 50,000 cases mostly found in the uplands of Shansi and Shensi in the middle belt of Kansu and in Manchuria. It is occasionally found in isolated cases all over the Republic of China. Hunger or starvation osteomalacia as it is also called is due to a long continued improperly balanced diet. Lack of fresh foods containing vitamins and absorbable calcium has been found to be the cause. Recently we have observed this condition in a twenty eight year old female dietitian who through voluntary dietary restriction to make her self thin so succeeded that her tissues were that of a case of rickets. She was nearly 6 feet tall and weighed only 100 pounds. She was devoid of subcutaneous adipose tissue and the osseous system was quite porous. The fracture sustained was an intra capsular one of the femur with practically no pain. She has made an excellent recovery through immobilization diet and ergosterol.

The condition when due to famine affects naturally both sexes and all ages. The diagnosis is generally made by x ray. When the disease has progressed for a long time before fracture bowing of the femora and pelvic deformity may be physically observable. The roentgenogram of the fractured and other bones reveals osteoporosis. The degree of bone porosity varies with the stage or severity of the disease. The bones are lacking in calcium and the blood content of calcium may be as low as 5 to 6 mg (Mills and Feng). Bending of the long bones is often noted. It is due to weight bearing and bow string muscle action.

The prognosis is favorable. Union may be delayed if metabolic needs are not appreciated. Refracture may occur for the same reason. In addition to immobilization treatment should be directed to the causative factor. In the case of famine osteomalacia a normal diet should immediately be given. It

should be reinforced by such articles that can quickly make up the deficient bone regeneration. Food products rich in vitamins C and D should be given. These consist of milk, codliver oil, egg yolk, orange and lemon juice, apples, and bananas.

Administration of parathyroid (Collip) may be given a trial. New calcium, easily absorbable, must be supplied by diet. Codliver oil, viosterol, ergosterol, ultraviolet rays, or sunshine, aid in better calcium absorption and deposition. In lactating or pregnant women, it may be advisable to terminate lactation or pregnancy and immediately institute the calcium increasing treatment outlined. The fetus in osteomalacia suffers with the mother. Osteoporosis and a diminished amount of calcium in the blood and umbilical cord are generally found. Maxwell, without terminating pregnancy, has been able to treat an expectant mother, cure her during gestation, and normally deliver her of a normal child. He uses diet, codliver oil, and irradiated ergosterol.

Cases due to starvation or underfeeding have been reported by Simon, Steiner, Hahn, and by Azenes.

Rachitis.—Rickets is observed most often in infants, but it may persist to adolescence. It is due to the lack of vitamin D. Negro children are probably most often affected. It is a hypovitaminosis, due to a poor diet on the part of the mother or an improper baby-formula. In infants the fontanelles delay in closing. A rachitic rosary is often present. The epiphysis and joints are enlarged. Curving of the long bones results. The bones are deficient in calcium and phosphorus and often contain an abnormal proportionate amount of magnesium and sulphur. The bones are fragile because they are soft. Fractures are similar to those in osteogenesis imperfecta. The x-ray reveals, however, cupped epiphysis in addition to bone porosity. Multiple fractures and recurrent fractures occur when the condition is not recognized or vigorously treated. The prognosis is good under proper treatment. Excessive callus is often the rule.

The treatment consists of proper immobilization and attention to diet and vitamin requirements. If the baby is still

nursing it should be taken from the breast and placed upon a proper formula. Orange juice, codliver oil, ergosterol, viosterol, etc. should be added. Schilowzen has demonstrated that avitaminosis retard the formation of callus. When available sunshine and ultraviolet irradiation are extremely beneficial. Scurvy may attend the condition as it did a recent one of our own.

Scorbutus — Scurvy may occur at any age and in either sex. It is a hypovitaminosis and occurs when the diet is lacking in vitamin C. Imperfect osteogenesis results. Wasting, diarrhea, mucosal hemorrhages, periosteal proliferation and osteoporosis are manifestations of the condition.

While it may occur among sailors, hunters and explorers who exist largely upon canned or dried foods, pathologic fractures occur most often in infants and the young. The skull, ribs, costochondral junctions and long bones are mainly affected by the disease. Fractures occur as a rule in the thigh, leg and upper extremity. The diagnosis is made physically and by the x-ray. In the latter subperiosteal hemorrhages with proliferation or periosteal elevation is generally observed. As treatment is continued the bone porosity decreases and new layers of periosteum are noted.

The prognosis is very good. Treatment other than proper splinting consists of supplying vitamin C. This is found in oranges, lemons, apples and bananas. As the majority of fractures occur in infants or the very young, practically speaking the treatment consists of the administration of orange juice in adequate quantities.

Metabolic Disturbances — Diabetes

Pathologic fractures occur among diabetic patients very rarely. It is questionable whether the fracture is a result of the metabolic disease or to associated disuse and atrophy.

Hyperparathyroidism — Hyperplasia and also adenomatous changes of the parathyroid glands cause generalized osteoporosis. Pathologic fractures may result.

Compere has recently analyzed 12 cases of hyperparathyroidism including one of his own. Five or 42 per cent of these

developed fractures. Three or 33½ per cent had had multiple fractures when reported. A recent personal case has had multiple fractures. Fifty-eight per cent of Compere's collected cases were females. The average age was thirty-seven years, the youngest being seven and fourteen years old, and the oldest fifty-nine years of age. The majority of them had been diagnosed as osteitis fibrosa. Eight of Compere's collected cases had an adenoma of the parathyroid gland. Another was not operated, but had bilateral palpable tumors (Duken's Case No 2). The cases of Boyd, Milgram, and Stearns had a cystic adenoma. Wilder's cases had undergone malignant degeneration. The personal case proved to have a cystic adenoma of a parathyroid. The blood calcium is increased and chemical studies of the urine and feces show an excessive output of calcium. In addition to extreme generalized osteoporosis, hypotonicity of muscles and cystic degeneration of bones occur. Deformities are common.

The prognosis in the past has been hopeless, but recent operative interference has resulted in marked improvement. Without operation (parathyroidectomy) the fractures unite slowly and tend to recur.

In addition to immobilization and extirpation of the diseased parathyroid glands, the treatment should be directed toward better calcium deposition. Before operation and after operation the absorption of calcium and phosphorus may be materially benefited by the administration of irradiated ergosterol or codliver oil, heliotherapy, and diet. Future study and literature regarding this interesting subject will eventually clarify the situation.

FRAGILITY DUE TO HEREDITARY DISEASE

Osteogenesis Imperfecta (Figs. 564, 565) —Osteogenesis imperfecta is claimed to be an inherited diathesis of bone fragility, as many as 9 individuals being affected in four generations. Multiple fractures occur, more often in early life, almost exclusively before the thirtieth year.

Its etiology is little known and its terms are many. The various names confusing this condition are idiopathic osteo-

psathyrosis fragilitas ossium osteopsathyrosis, idiopathic fragilitas ossium, brittle bones with blue sclera, brittle bones congenital rickets, juvenile osteomalacia, osteogenesis imperfecta congenita osteogenesis imperfecta retarda, osteogenesis imperfecta, hereditary mesenchymic hypoplasia

Patients suffering with this disease frequently have fractures from trivial traumata or muscular action. Cases are on record



Fig. 564.—Multiple pathologic fractures of right femur and bones of both legs due to *osteogenesis imperfecta*. Thirteen month-old girl one of twins. Both suffered similarly. X Ray shows marked deformity of both lower extremities due to multiple fractures of the femora and tibiae. All the bones show the generalized decrease in bone density characteristic of *osteogenesis imperfecta*.

1. Clauzy and traction

where fractures have occurred *in utero* and during passage through the birth canal. The latter should be remembered because of its medicolegal aspects. Usually though, multiple

fractures take place after birth. The x-ray reveals (except in the postadolescent age) extreme bone porosity and frequently many photographs have to be taken to secure a fair roentgenogram of the pathology. These patients frequently have blue sclerae. The long bones of the extremities and the ribs are mainly affected. In the pre-adolescent stage, the fracture lines



Fig. 565—Same case as Fig. 564, sixteen months after intensive treatment. Both twins have had no further fracture for three and a half years. X-Ray shows practically normal lower extremities. The deformities have disappeared and there is little or no evidence remaining of the previous fractures. Note the marked increase in bone density.

have a peculiar appearance, they seem to result from a crumpling or bending action, with frequently an attempt to telescope on one surface. This peculiarity is probably due to the fact that the bone is so decalcified as to be actually softened. The bow-

string action of the powerful flexor and extensor muscles or torsion is then sufficient to crumple the softened bones. Despite the low calcium content of the bone, fractures heal quickly and with abundant callus. The blood calcium and phosphorus are usually normal or above normal as in hyperparathyroidism.

The immediate prognosis is good but recurrent fractures and premature death often result.

The authors have had occasion to observe or treat some 8 cases of this condition. In one instance multiple fractures occurred in twins thirteen months old. In one family under observation the condition has been present for four generations—a later report will follow.

Osteosclerosis Generalisata—Osteosclerosis generalisata has been described by several writers. In this condition all the bones seem to be abnormally hard or sclerotic. It is spoken of as marble bones. The bones are overcalcified (in comparison to osteogenesis imperfecta) and are entirely lacking in elasticity. The fracture line is often very straight (transverse) or steplike and resembles the breaking of limestone or marble. This condition occurs most often in the young. The etiology is not known but it has been considered to be the result of a hypervitaminosis. The x ray picture is pathognomonic as the bones are revealed to be extremely opaque to the x ray.

The immediate prognosis is good. No difficulties are encountered as a rule regarding union though it may be slightly delayed. The ultimate prognosis is guarded because recurrences are the rule. The tendency to fracture usually disappears after the age of thirty (Babcock). Merrill has recently reported a case.

Gaucher's Splenomegaly—In splenomegaly due to Gaucher's disease (at least) rarefaction of bone takes place. Practically all cases which have recently been subjected to x ray examinations have shown bone changes. The osteoporosis may be so great as to result in pathologic fracture. The lower ends of the femur seem to be most oftenest involved.

Welt et al have recently reported 6 cases of this disease 50 per cent of which developed pathologic fractures. The patients

complain of pains in the bones, stiffness, and limp. The long bones of the lower and upper extremity are chiefly affected. In addition to the splenomegaly, the symptoms may resemble osteomyelitis and be operated for the same as was the experience of Moschkowitz. The diagnosis is made by the blood findings, puncture, and x-ray examination.

The prognosis is not good. Splenectomy has aided a number of cases in relieving the anemia, hemorrhagic diathesis, and burdensome weight of the organ, but it remains to be determined how curative the procedure is.

FRAGILITY DUE TO CHEMICAL IRRITATION IN INDUSTRY

The absorption of certain chemicals in the body may lead to bony deposits of the metal and thence to necrosis. So-called "fragilitas ossium" among match dippers has been reported by Dearden. According to him, the bones of such workers contain an excess of phosphoric acid which combines with the preexisting neutral phosphate to form a slightly acid salt and thereby causing excessive brittleness of the bones, *i. e.*, phossy jaw.

Pearl-workers' disease is (DaCosta) due to an osteitis from chemical irritation. Tillmans claims that arsenic and pyrogallic acid produce a similar ossifying periostitis. Pathologic fracture due to the destruction of bone by mesothorium has been recorded by Martland. The fracture sustained was of the upper femur in a girl who painted watch dials with luminescent paint.

The treatment consists of eliminating the causative chemical when possible. The prognosis is generally good as to union, but poor as to complication.

ANALYSIS OF UNION IN PATHOLOGIC FRACTURES

Nonunion or various grades to excessive union may occur in different types of pathologic fracture or in the same disease.

The vast majority of pathologic fractures unite. Table 4 shows that union may occur in 87 per cent of the different diseases and 20 per cent may have excessive callus production.

TABLE 4

Pathologic condition	Excessive.	Normal.	Union delayed	Non	Little known
1 Cysts		x			
2 Enchondroma		x			
3 Osteitis fibrosa cystica	x		x		
4 Myeloma (benign single)	x		x		
5 Carcinoma	x		x	x	
6 Sarcoma			x	x	
7 Endothelioma				x	x
8 Hypernephroma				x	x
9 Myelomata (malignant)				x	x
10 Acute osteomyelitis	x	x	x		
11 Chronic osteomyelitis	x	x	x		
12 Local pressure		x	x		
13 Neuropathic					
14 Spina bifida		x	x		
15 Spina bifida		x	x		
16 Hemiplegia	x		x		
17 Infantile paralysis	x		x		
18 Semilysis		x	x		
19 Disuse (porosis)		x	x		
20 Osteomalacia		x	x		
21 Starvation		x	x		
22 Rickets	x	x			
23 Scurvy	x	x			
24 Diabetes		x	x		
25 Hyperparathyroidism	x	x	x		
26 Osteogenesis imperfecta	x	x			
27 Marble bones		x	x		
28 Gaucher's disease		x	x		
29 Phosphorus		x	x		
30 Radioactive		x	x		
	6	25	21	5	3
	20	83 3	70	16 6	10
per	per	per	per	per	per
cent	cent	cent	cent	cent	cent
A	B	C	D	E	

Delayed union (but union nevertheless) may take place in 70 per cent. In only 16 per cent is nonunion the rule though Blood good is aware of its occurrence in sarcoma, hypernephroma, and endothelioma. Ten per cent of this latter group are placed in the little known class as insufficient data and reported cases make this necessary.

complain of pains in the bones, stiffness, and limp. The long bones of the lower and upper extremity are chiefly affected. In addition to the splenomegaly, the symptoms may resemble osteomyelitis and be operated for the same as was the experience of Moschcowitz. The diagnosis is made by the blood findings, puncture, and x-ray examination.

The prognosis is not good. Splenectomy has aided a number of cases in relieving the anemia, hemorrhagic diathesis, and burdensome weight of the organ, but it remains to be determined how curative the procedure is.

FRAGILITY DUE TO CHEMICAL IRRITATION IN INDUSTRY

The absorption of certain chemicals in the body may lead to bony deposits of the metal and thence to necrosis. So-called "fragilitas ossium" among match dippers has been reported by Dearden. According to him, the bones of such workers contain an excess of phosphoric acid which combines with the preexisting neutral phosphate to form a slightly acid salt and thereby causing excessive brittleness of the bones, *i.e.*, phossy jaw.

Pearl-workers' disease is (DaCosta) due to an osteitis from chemical irritation. Tillmans claims that arsenic and pyrogallic acid produce a similar ossifying periostitis. Pathologic fracture due to the destruction of bone by mesothorium has been recorded by Martland. The fracture sustained was of the upper femur in a girl who painted watch dials with luminescent paint.

The treatment consists of eliminating the causative chemical when possible. The prognosis is generally good as to union, but poor as to complication.

ANALYSIS OF UNION IN PATHOLOGIC FRACTURES

Nonunion or various grades to excessive union may occur in different types of pathologic fracture or in the same disease.

The vast majority of pathologic fractures unite. Table 4 shows that union may occur in 87 per cent of the different diseases and 20 per cent may have excessive callus production.

CLINIC OF DR. GEORGE P. MULLER

UNIVERSITY OF PENNSYLVANIA HOSPITAL

SPLENECTOMY IN PRIMARY PERNICIOUS ANEMIA

With the advent of the widespread use of liver therapy and other protein extracts with or without vitamins little attention has lately been given to some of the once popular and occasionally successful measures of treatment for primary pernicious anemia. It is our purpose on this occasion to bring back to general attention a valuable method lately discarded despite its evident success within certain indications namely the use of splenectomy.

Much has been said and done in the past since splenectomy was first advised by Eppinger concerning the relative values and indications for splenectomy. Thus the literature until 1927 and the advent of liver therapy contains many a series of splenectomy cases with varying results. Since the time of Eppinger there has been a marked improvement in the technic of splenectomy so that the operative mortality has been reduced to a minimum which did not exist previously. Thus the more recently reported series the lower the operative mortality. Primary pernicious anemia before the liver therapy era presented such a hopeless and desperate prognosis that splenectomy as Krumbhaar rightly says was seized on all too often as a last resort and was greatly overdone. Thus early series revealed large operative mortalities and large numbers of unimproved cases. Nevertheless as one traces this operation through the literature there is a definite evidence that an occasional and astonishing cure can be brought about even in cases wherein all other measures fail. In 1923 in reviewing the literature again he said that the pendulum of medicine had swung the other way and that splenectomy was

SUMMARY

In fractures through benign tumors union is the rule. In cysts the fracture episode usually results in a cure of the cystic condition.

In malignant tumors union occurs. Hawley states that in carcinoma union is the rule. Bloodgood states that in metastatic carcinoma union rarely takes place. In Pancoast's experience 40 per cent of pathologic fractures due to carcinoma unite—with or without irradiation. In sarcoma Bloodgood states that union is almost unheard of, two doubtful cases in his report of twenty-one examples. In our personal series we have not sufficient data to form a conclusion. The cases usually die in bed of their metastases, the fracture being incidental.

In acute and subacute inflammatory conditions union is the general end-result, if the infection has early and adequate surgical treatment. In neglected cases, especially in adults, nonunion may occur.

In chronic inflammatory conditions union is the rule with excessive callus formation.

In fractures occurring in general disease, union is delayed or absent depending upon the course of the general disease. In rickets, osteomalacia, and scurvy proper, treatment results in union—osteomalacia frequently heals with excessive provisional callus.

Eighty-seven per cent of causative conditions are known to have union occur, in most of which union is the rule.

Yet in all cases it was larger than normal (265 to 500 Gm.) Hitzrot believes that if the spleen is palpable in pernicious anemia there is a definite indication for operation. Splenectomy is of special value he has found in patients under forty five with an anemia of the hemolytic type with hematogenous crises and periods of remission between these crises.

The greatest improvement occurred in cases with the most fragile red cells.

Schabot¹⁹ in 1927 reported 4 cases from Guy's Hospital London. Here operation was done because all other measures failed and the spleen was considerably enlarged in each. One died from subdiaphragmatic abscess this patient's condition was so serious that death was inevitable in any event. Another showed striking rise in hemoglobin to over 90 per cent but death occurred two months later from lobar pneumonia. In the other 2 cases the hemoglobin rose rapidly one case lived four years and the other was still living five years later.

The Mayo series have been several times reported the latest being by Giffin⁷ in 1927. The original 62 cases were again reported and of this group 3 patients were still living one a year and eight months 1 three years and six months and 1 ten years after operation. Approximately 75 per cent of those who recovered from the operation lived less than three years and 25 per cent lived more than three years. The average total duration of disease was seven and a half years.

Decastello⁴ in 1928 reported 19 cases in which 2 are still alive and well living for seven and a half and thirteen years. There were 6 operative deaths 8 were vastly improved of which 2 died in one year 2 died in two years 1 died after three years 1 died after four and one half years and the 2 above are still living. Five were unimproved. The author advises splenectomy early and feels that his high operative mortality is probably due to the lateness in disease at which the operations were done.

Meinertz⁶ reported 8 cases in 1928 of which 4 died of operation 1 died in three years and 3 are living at one and one half five and six and a half years postoperative. Blood curves

then neglected as much as it had previously been overdone. He presented at that time the total number of cases done, including the first report of the Mayo series, a total of 208 cases, of which 35 died within a month, or an average operative death rate of 16.8 per cent. Seventy-nine of this series died since operation, 26 were not improved, and 144 were improved. That splenectomy for this condition is at present neglected seems more true in many ways than at the time of Krumbhaar's paper, unless it can be proven conclusively that liver diet can entirely succeed it.

Since this summary by Krumbhaar many more cases have been reported, as follows:

Carr³ reported one case with good immediate result, but complete follow-up was not obtained. Larrabee¹² reported one case followed by a prolonged remission. Spangler²⁰ also reported a case with complete recovery for seven years, at which time the patient was still in good health and the red cell count had risen from 1,140,000 to 5,400,000, with color index below one and an almost normal differential.

Walterhofer and Schramm²² reported their results with splenectomy in the treatment of 16 cases of pernicious anemia. Only one patient survived as long as five years. Two others lived more than four years and 2 more for over two years. The remaining 11 patients died in from two months to two years.

Holm¹⁰ in 1922 reported a case of pernicious anemia in which after splenectomy the blood count increased from 760,000 to 1,725,000 in eleven months. He cited 85 cases compiled by Knese, in which the benefit of splenectomy in pernicious anemia was remarkably constant, also Eppinger's 18 patients, 2 of whom lived for more than four years after operation and 6 more for more than two years.

Hitzrot⁹ in 1922 reported 7 cases in which splenectomy was performed for pernicious anemia. In 3 cases death occurred within one year after operation, in 3 there was improvement for periods of one to four years, and in 1 operation was too recent to state the final result. The spleen was palpable in three of these cases, questionably palpable in two and not felt in two.

might serve to almost completely ameliorate if not cure the disease.

Indications for splenectomy in primary pernicious anemia have been much discussed. It seems a consensus of opinion at present that it should be reserved for cases with high scterus index increased fragility of red cells, with or without palpable splenomegaly. To this some of the German authors have added as an indication that splenectomy will often help when all other measures fail. If the theory of its action as advanced by Barker¹ and many others is by removing erythrophagocytes and thus decreasing destruction of already fragile red cells one can readily see that in these cases of increased fragility splenectomy must be a valuable aid to any other treatment employed.

The patient I am now showing you illustrates the unusual type in which cure occurred for a considerable time after splenectomy. This case was reported by Dr. Brill my former assistant in the Annals of Surgery 1927. She is a white woman aged fifty seven who came to the University Hospital service of Dr. Stengel in July 1926 suffering with weakness and shortness of breath. This complaint had become increasingly severe for more than a year previously. She showed no evidence of cord changes except decreased vibratory sensation and a pulling sensation in her calves. She was however mentally disoriented and confused. Physical examination showed emaciation, jaundice, a systolic murmur of heart, a palpable spleen but was otherwise negative. Clinical pathology as follows:

Fragility test Hemolysis begins 450 complete 375 Van den Bergh test Negative direct 32 units indirect

She was treated first by transfusions and liver diet. Her blood count improved at first as shown by illustration but not until after splenectomy did this improvement become at all permanent. Immediately following splenectomy and cholecystectomy her Van den Bergh became normal, fragility reached normal limits hemolysis beginning at 425 and ending at 0.300. She gained weight, her weakness disappeared and she was able to go about her work. Her blood count rose rapidly, aided perhaps by a rather inadequate liver diet. Since leaving the hospital

showed greatest increase after splenectomy in all cases, even though liver therapy was used in 1 or 2. Auxiliary measures were added in the shape of arsenic and transfusions.

Narbeshuber¹⁵ in 1928 reported 11 cases, of which 9 were improved, 1 was an operative death and 1 was unimproved. He contrasted with this surgical series a series of 60 who had received liver therapy. Of the latter, 24 were improved, 30 died and 6 were unimproved. Of the entire series 48 died before the end of one year and only 2 were alive at the time of report. Of the 33 with nonoperative treatment in which remission was secured by liver diet, 14 died within the year, 5 lived more than five years, 3 lived more than two years, 1 lived more than one year, 4 lived about one year, and the fate of 6 was unknown.

Bohm⁷ in 1928 reported one case in which splenectomy was done, who was living and well six and a quarter years later, while six similar cases without splenectomy died within a year.

These figures then, summarized from the literature and exclusive of the Mayo series show a total of 70 cases of splenectomy in pernicious anemia since the summary of 208 cases by Krumbhaar. Of these, 11 died of operation, an average operative mortality of 15.6 per cent. Of the remainder, 55 were improved and only 14 unimproved. It is of greatest interest to note that 10 cases were still alive and well when reported at intervals of one to thirteen years following splenectomy.

A contrast of these results with the similar series of cases treated by liver therapy cited above by Narbeshuber in which 48 of 60 died within a year and only 2 were still living and well is also very interesting. It leads us to the belief that splenectomy still has a definite value, and in this we are supported by statements of others. Mayo,¹⁷ for instance, says "The liver feeding treatment of primary pernicious anemia is giving such good results that splenectomy is seldom indicated, but that it has a place in the treatment of primary pernicious anemia should not be forgotten." Narbeshuber states that liver diet and therapy is not a complete cure, and that in cases where the necessary indications exist, splenectomy still has a definite value. Griffin suggested that a combination of splenectomy with other therapy

rose to hemoglobin 63 per cent red blood cells 2 940 000 When seen five years later he was symptom free and clinically cured but his count was hemoglobin 24 per cent red blood cells 1 370 000 a color index of 88 Since then he was started on liver diet His blood count rose to 5 500 000 and he is able to do all work except the most strenuous

The next case is really the most startling of all J L a white male aged forty one at time of operation was splenectomized at the University Hospital June 12 1915 at which time his chief complaint was weakness of two years duration dizziness and dyspnea with palpitation He also had occasional vomiting and edema of the feet Physical examination at that time showed yellowish pallor icteric sclera palpable spleen and liver and edema of legs His blood count was hemoglobin 25 per cent red blood cells 1 300 000 There was a marked increase of urobilin output Fragility of red cells was increased hemolysis beginning at 525 and complete at 325 The spleen after removal showed hyperplasia and excessive pigmentation After operation his urobilin output diminished to normal and the blood count rose to hemoglobin 70 per cent red blood cells 4 800 000 with a normal differential in two months On discharge the fragility of his red cells had also become normal When seen by us in June 1926 or eleven years after operation he showed absolutely no symptoms of primary pernicious anemia His blood count was hemoglobin 104 per cent red blood cell 5 160 000 and white blood cells 7400 with no abnormality in differential Bleeding and coagulation times were normal One feature remained however namely an increased fragility of red cells hemolysis beginning at 600 and complete at 375 To the best of our knowledge this man is still alive and symptom free

Besides these 3 cases I have done splenectomy on 5 more The first of these M K was a white woman of sixty three admitted to Misericordia Hospital September 9 1926 and splenectomized October 12 1923 Her chief complaint was nausea and vomiting of six months duration with numbness of one hand dyspnea on exertion and loss of weight Physical examination

the patient has been symptom free, she has gained about 100 pounds in weight, her face has become ruddy, and her count has remained up. Only occasionally has she eaten liver, no more so than the average household would use. As you see her now she is rather obese, remarkably healthy in appearance, and her blood count is high. The illustration shows the progress of her blood count.

Mrs. L. M				
Date.	R B C	W B C	Hb percent.	Fragility
7/ 3/26	1,160,000	6,900	23	0 450-0 375
7/ 4/26	Transfused 500 cc			
7/ 7/26	1,470,000	11,200	34	
7/13/26	1,660,000	4,000	37	
7/18/26	910,000	4,000	27	
7/29/26	Transfused 300 cc			
7/30/26	1,500,000	11,600	29	
8/ 7/26	Transfused 200 cc			
8/11/26	Transfused 250 cc			
8/12/26	1,850,000	3,300	30	
8/19/26	2,100,000	2,100	37	
8/27/26	Transfused 200 cc			
9/ 2/26	Transfused 500 cc			
10/ 8/26	1,640,000	4,600	40	
10/16/26	Splenectomy, cholecystectomy			
10/21/26	2,310,000	6,900	37	
10/30/26	2,620,000	6,000	51	0 425-0 300
5/22/30	3,200,000	10,700	85	0 425-0 275
5/27/30	3,600,000	11,300	80	

The next case I am now showing you is Mr. R. O., a chauffeur, white male, age forty-seven years, who was splenectomized at Misericordia Hospital November 15, 1922. His chief complaint on admission was weakness which had begun some four years before admission, gradually increasing, with increasing shortness of breath for the last month. He also complained of some dizziness. Physical examination revealed a lemon-yellow skin, palpable spleen, and systolic cardiac murmur. The blood count showed a color index of 1.43, hemoglobin 43 per cent, red cells 1,490,000 and white blood cells of 5900, with a characteristic differential count and smear. Following transfusion the count rose to hemoglobin 45 per cent, and red blood cells 2,420,000, but quickly dropped again. Following splenectomy his count

and nausea lasting one year. He also complained of dizziness whirling noises in ears tachycardia and sore tongue. Physical examination revealed pallor with yellow tinge blowing systolic murmur but no palpable masses. Clinical pathology Trace of urobilin in urine gastric analysis no free hydrochloric acid total 20. Fragility test hemolysis begins at 450 complete at 350. Blood count hemoglobin 15 per cent red blood cells 1 120 000 white blood cells 1900. Several days later vibratory sense became impaired and symptoms of cord changes became apparent. The Van den Bergh was Direct immediate and delayed biphasic indirect 144 units. The blood count rose to hemoglobin 60 per cent red blood cells 2 750 000 and white blood cells 7200 with a much more normal differential following splenectomy. However the cord changes and symptoms rapidly progressed and the patient died May 19 1925.

The seventh case E R a white woman aged thirty two was admitted to the University Hospital November 13 1925. Cholecystectomy and splenectomy were done November 14 1925. Her chief complaints were weakness loss of weight and right hypochondriac pain with nausea and vomiting all these lasting two years. Physical examination revealed a pallid yellowish skin with icteroid tinge of sclera. The spleen was not palpable. Her blood count after several transfusions was Hemoglobin 51 per cent red blood cells 3 270 000 white blood cells 8200 with a nearly normal differential. Fragility test Van den Bergh and urobilin tests were not done due to expense to the patient. The spleen at operation was enlarged to about twice normal size. Following operation this patient was considerably improved but this improvement was only temporary and the patient died February 13 1926.

The last case of this series was Mr B a white male aged fifty two who was admitted to the service of Dr Irazier March 23 1918 and splenectomized March 23 1918. His chief complaint on admission was weakness shortness of breath and palpitation. There is no record of a physical examination. Blood count showed hemoglobin 40 per cent red blood cells 1 850 000 and white blood cells 8900. There was an excess of urobilin in

revealed pallor of skin, suspicion of jaundice of the sclera, systolic cardiac murmur. The spleen was not palpable. Clinical pathology: On admission, hemoglobin 55 per cent, red blood cells 1,600,000, white blood cells 4200. There was no free hydrochloric acid in the gastric content and the total acidity did not exceed six. The fragility of the red cells was normal, the urobilin test was negative. Following splenectomy and transfusion the blood count rose to hemoglobin 60 per cent, red blood cells 2,430,000, white blood cells 5900. At operation the spleen was found to be considerably enlarged, but it contained very little extra pigment on section. This patient did not materially improve thereafter, but died of her anemia, May 10, 1924. It is to be noted, however, that she did not present the typical indications which we now consider criteria for splenectomy, namely icterus, increased fragility and urobilin excretion.

The fifth case, Mrs A. V., a white woman, aged forty-seven, was admitted to the University Hospital October 10, 1923 and splenectomized October 13, 1923. She entered the hospital with the chief complaint of progressing general weakness, soreness of the upper abdomen, lasting four years, after an acute illness with high fever, marked jaundice, nausea, vomiting, and diarrhea. Blood counts showed a progressive anemia despite transfusions. Physical examination revealed an adult white female with a lemon-yellow skin, well nourished. The heart showed a systolic murmur and the spleen was tender and palpable. The tongue showed glossitis and cord lesions were present as shown by loss of sense of position of toes and feet, and diminution of reflexes. Her blood count on admission was: Hemoglobin 38 per cent, red blood cells 1,710,000 and white blood cells 4800, with a typical picture in differential and smear. Following operation the blood count did not rise appreciably, hemoglobin 45 per cent, red blood cells 1,780,000, white blood cells 9700, and the patient died without marked symptomatic improvement December 23, 1923.

The sixth case, W. J., a white male, aged fifty-five, was admitted to the University Hospital September 4, 1924 and splenectomized October 7, 1924. His chief complaint was weakness

and nausea lasting one year. He also complained of dizziness whirling noises in ears tachycardia and sore tongue. Physical examination revealed pallor with yellow tinge blowing systolic murmur but no palpable masses. Clinical pathology Trace of urobilin in urine gastric analysis no free hydrochloric acid total 20. Fragility test hemolysis begins at 450 complete at 350. Blood count hemoglobin 15 per cent red blood cells 1 120 000 white blood cells 1900. Several days later vibratory sense became impaired and symptoms of cord changes became apparent. The Van den Bergh was Direct immediate and delayed biphasic indirect 14.4 units. The blood count rose to hemoglobin 60 per cent red blood cells 2 750 000 and white blood cells 7200 with a much more normal differential following splenectomy. However the cord changes and symptoms rapidly progressed and the patient died May 19 1925.

The seventh case E R a white woman aged thirty two was admitted to the University Hospital November 13 1925. Cholecystectomy and splenectomy were done November 14 1925. Her chief complaints were weakness loss of weight and right hypochondriac pain with nausea and vomiting all these lasting two years. Physical examination revealed a pallid yellowish skin with icteroid tinge of sclera. The spleen was not palpable. Her blood count after several transfusions was Hemoglobin 51 per cent red blood cells 3 270 000 white blood cells 8200 with a nearly normal differential. Fragility test Van den Bergh and urobilin tests were not done due to expense to the patient. The spleen at operation was enlarged to about twice normal size. Following operation this patient was considerably improved but this improvement was only temporary and the patient died February 13 1926.

The last case of this series was Mr B a white male aged fifty two who was admitted to the service of Dr Frazier March 23 1918 and splenectomized March 23 1918. His chief complaint on admission was weakness shortness of breath and palpitation. There is no record of a physical examination. Blood count showed hemoglobin 40 per cent red blood cells 1 850 000 and white blood cells 8800. There was an excess of urobilin in

the urine. Following transfusion the count rose to hemoglobin 50 per cent, red blood cells 2,650,000. The spleen, after removal, showed considerable pigment and weighed 240 Gm. Following splenectomy the blood count rose to hemoglobin 69 per cent, red blood cells 2,890,000 with an almost normal differential. On October 7, 1918 this patient was still in excellent condition with a blood count about the same. We have no further records available, and do not know if this improvement were permanent or merely temporary.

It is to be noted that in this series there are no operative deaths. Three patients are still living and well at intervals from four to fourteen years. Four died within a year after operation and the fate of one is unknown. It is also interesting to note that of the cases cured, all have been symptom free and almost completely arrested, that the addition of slight amounts of liver after splenectomy may produce astonishing results not obtainable by transfusions and liver therapy before splenectomy. In all cases, transfusion was resorted to both before and after operation, lessening the risk of operation considerably, and liver diet added to the treatment in 2 cases with good result.

Conclusions.—A summary of the literature and the series of cases presented today leads one to conclude that splenectomy still has a very real value in the treatment of primary pernicious anemia, both as a primary treatment and as auxiliary to liver therapy and transfusion. When studying end-results since splenectomy first came into vogue, we reach the conclusion that in properly selected cases it is a very satisfactory method of approach, especially in supplementing other treatments, with some rather astonishingly cured cases. It is, of course, as Todd has said, impossible to evaluate the value of any treatment on survival only, since many cases survive over long periods of time without treatment, but it is nevertheless evident that the general average survival of our cases is greater than any of the other treatments previous to liver therapy, and when combined with this in the proper type of case, splenectomy promises much in the way of a more perfect control of the disease.

BIBLIOGRAPHY

- 1 Barker L F Etiology and Treatment of Pernicious Anemia *Jour Amer Med Assoc* 87 80 1926
- 2 Bolm L Splenectomy in Pernicious Anemia *Deutsche med Wehnschr* 18 738 May 1928
- 3 Carr J G Study of 148 Cases of Pernicious Anemia *Amer Jour Med Sci* 160 737 1920
- 4 Decastello A Splenectomy in Pernicious Anemia *Med Klin* 43 October 26 1928
- 5 Denecke G and Bungel A *Brit Med Jour* 2 180 1926
- 6 Giffin Z and Szlapka T L Splenectomy in Pernicious Anemia *Jour Amer Med Assoc* 76 290 1921
- 7 Giffin H Z Splenectomy *Surg Gynec and Obst* 45 577 1927
- 8 Hanrahan E M Jr Splenic Blood Disorders A Surgical Classification *Ann Surg* 81 906 1925
- 9 Hitzrot J M Surgical Treatment of Pernicious Anemia *Ann Surg* 75 31 1922
- 10 Holm E Splenectomy in Pernicious Anemia *Ugesk f Laeger* 84 1781 1922
- 11 Krumhaar E B Hemolytopoietic System in Primary Anemias Value of Splenectomy *Amer Jour Med Sci* 166 329 1923
- 12 Larrabee R C Splenectomy Its End results and Clinical Indications *Amer Jour Med Sci* 168 47 1924
- 13 Mayo W J Pernicious Anemia with Special Reference to Spleen and Large Intestine *Ann Surg* 74 355 1921
- 14 Ibid Mortality and End results of Splenectomy *Amer Jour Med Sci* 171 313 1926 also the Interrelation of Lesions of Bone Marrow Liver and Spleen *Jour Amer Med Assoc* 87 1609 1926
- 15 Ibid Collecte i Papers of Mayo Clinic 1929 xxx
- 16 Meinertz J Splenectomy in Pernicious Anemia *Deutsches Arch f Klin Med* 162 167 1928
- 17 Morawitz P Ueber die Indikationen der Milzextirpation *Klin Wehnschr* 1 769 1922
- 18 Narbeshuber K The Results of Present Therapy in Primary Anemia *Mediz Klin* 1929 3 p 97
- 19 Schabert J W Addison's Anemia Treated by Splenectomy *Guy's Hosp Rep* 77 98 1927
- 20 Spengler G Ueber Milzextirpation bei pernizioser Anämie *Wien Klin Wehnschr* 33 86 1920
- 21 Todd A T Addisonian Anemia *Brit Med Jour* 2 180 1926
- 22 Walterhofer and Schramm Ueber einen neuen Weg zur operativen Behandlung der pernicious Anämie *Arch f Klin Chir* 118 794 1921

the urine. Following transfusion the count rose to hemoglobin 50 per cent, red blood cells 2,650,000. The spleen, after removal, showed considerable pigment and weighed 240 Gm. Following splenectomy the blood count rose to hemoglobin 69 per cent, red blood cells 2,890,000 with an almost normal differential. On October 7, 1918 this patient was still in excellent condition with a blood count about the same. We have no further records available, and do not know if this improvement were permanent or merely temporary.

It is to be noted that in this series there are no operative deaths. Three patients are still living and well at intervals from four to fourteen years. Four died within a year after operation and the fate of one is unknown. It is also interesting to note that of the cases cured, all have been symptom free and almost completely arrested, that the addition of slight amounts of liver after splenectomy may produce astonishing results not obtainable by transfusions and liver therapy before splenectomy. In all cases, transfusion was resorted to both before and after operation, lessening the risk of operation considerably, and liver diet added to the treatment in 2 cases with good result.

Conclusions.—A summary of the literature and the series of cases presented today leads one to conclude that splenectomy still has a very real value in the treatment of primary pernicious anemia, both as a primary treatment and as auxiliary to liver therapy and transfusion. When studying end-results since splenectomy first came into vogue, we reach the conclusion that in properly selected cases it is a very satisfactory method of approach, especially in supplementing other treatments, with some rather astonishingly cured cases. It is, of course, as Todd has said, impossible to evaluate the value of any treatment on survival only, since many cases survive over long periods of time without treatment, but it is nevertheless evident that the general average survival of our cases is greater than any of the other treatments previous to liver therapy, and when combined with this in the proper type of case, splenectomy promises much in the way of a more perfect control of the disease.

BIBLIOGRAPHY

- 1 Barker L F Etiology and Treatment of Pernicious Anemia *Jour Amer Med Assoc* 87 80 1926
- 2 Bohm L Splenectomy in Pernicious Anemia *Deutsche med Wechschr* 18 738 May 1928
- 3 Carr J G Study of 148 Cases of Pernicious Anemia *Amer Jour Med Sci* 160 737 1920
- 4 DeCastello A Splenectomy in Pernicious Anemia *Med Klin* 43 October 26 1928
- 5 Denecke G and Biegel A *Brit Med Jour* 2 180 1926
- 6 Giffin Z and Szlapka T L Splenectomy in Pernicious Anemia *Jour Amer Med Assoc* 76 290 1921
- 7 Cohn H Z Splenectomy *Surg Gynec and Obst* 45 577 1927
- 8 Hanrahan E M Jr Splenic Blood Disorders A Surgical Classification *Ann Surg* 81 906 1925
- 9 Hitzrot J M Surgical Treatment of Pernicious Anemia *Ann Surg* 75 31 1922
- 10 Holm E Splenectomy in Pernicious Anemia *Ugeskr f Laeger* 84 1781 1922
- 11 Krumhaar E B Hemolytopoietic System in Primary Anemias Value of Splenectomy *Amer Jour Med Sci* 166 329 1923
- 12 Larrabee R C Splenectomy Its End results and Clinical Indications *Amer Jour Med Sci* 168 47 1924
- 13 Mayo W J Pernicious Anemia with Special Reference to Spleen and Large Intestine *Ann Surg* 74 355 1921
- 14 Ibid Mortality and End results of Splenectomy *Amer Jour Med Sci* 171 313 1926 also the Interrelation of Lesions of Bone Marrow Liver and Spleen *Jour Amer Med Assoc* 87 1609 1926
- 15 Ibid Collected Papers of Mayo Clinic 1929 xxi
- 16 Menzert J Splenectomy in Pernicious Anemia *Deutsches Arch f Klin Med* 162 167 1928
- 17 Morawetz P Ueber die Indikationen der Milzextirpation *Klin Wechschr* 1 769 1922
- 18 Narbeshuber K The Results of Present Therapy in Primary Anemia *Mediz Klin* 1929 3 p 97
- 19 Schabert J W Addison's Anemia Treated by Splenectomy *Guy's Hosp Rep* 77 98 1927
- 20 Spangler G Ueber Milzextirpation bei pernizioser Anämie *Wien Klin Wechschr* 33 86 1920
- 21 Todd A T Addisonian Anemia *Brit Med Jour* 2 180 1926
- 22 Walterhofer and Schramm Ueber einen neuen Weg zur operativen Behandlung der perniziosen Anämie *Arch f klin Chir* 118 794 1921

the urine. Following transfusion the count rose to hemoglobin 50 per cent, red blood cells 2,650,000. The spleen, after removal, showed considerable pigment and weighed 240 Gm. Following splenectomy the blood count rose to hemoglobin 69 per cent, red blood cells 2,890,000 with an almost normal differential. On October 7, 1918 this patient was still in excellent condition with a blood count about the same. We have no further records available, and do not know if this improvement were permanent or merely temporary.

It is to be noted that in this series there are no operative deaths. Three patients are still living and well at intervals from four to fourteen years. Four died within a year after operation and the fate of one is unknown. It is also interesting to note that of the cases cured, all have been symptom free and almost completely arrested, that the addition of slight amounts of liver after splenectomy may produce astonishing results not obtainable by transfusions and liver therapy before splenectomy. In all cases, transfusion was resorted to both before and after operation, lessening the risk of operation considerably, and liver diet added to the treatment in 2 cases with good result.

Conclusions.—A summary of the literature and the series of cases presented today leads one to conclude that splenectomy still has a very real value in the treatment of primary pernicious anemia, both as a primary treatment and as auxiliary to liver therapy and transfusion. When studying end results since splenectomy first came into vogue, we reach the conclusion that in properly selected cases it is a very satisfactory method of approach, especially in supplementing other treatments, with some rather astonishingly cured cases. It is, of course, as Todd has said, impossible to evaluate the value of any treatment on survival only, since many cases survive over long periods of time without treatment, but it is nevertheless evident that the general average survival of our cases is greater than any of the other treatments previous to liver therapy, and when combined with this in the proper type of case, splenectomy promises much in the way of a more perfect control of the disease.

BIBLIOGRAPHY

- 1 Barker L F Etiology and Treatment of Pernicious Anemia Jour Amer Med Assoc 87 80 1926
- 2 Bohm L Splenectomy in Pernicious Anemia Deutsche med Wehnschr 18 738 May 1928
- 3 Carr J G Study of 148 Cases of Pernicious Anemia Amer Jour Med Sci 160 737 1920
- 4 Decastello A Splenectomy in Pernicious Anemia Med Klin 43 October 26 1928
- 5 Denecke G and Bingel A Brit Med Jour 2 180 1926
- 6 Giffin Z and Szlapka T L Splenectomy in Pernicious Anemia Jour Amer Med Assoc 76 290 1921
- 7 Giffin H Z Splenectomy Surg Gynec and Obst 45 577 1927
- 8 Hanrahan E M Jr Splenic Blood Disorders A Surgical Classification Ann Surg 81 906 1925
- 9 Hitzrot J M Surgical Treatment of Pernicious Anemia Ann Surg 75 31 1922
- 10 Holm E Splenectomy in Pernicious Anemia Ugesk f Laeger 84 1781 1922
- 11 Krumhhaar E B Hemolytic System in Primary Anemias Value of Splenectomy Amer Jour Med Sci 166 329 1923
- 12 Larrabee R C Splenectomy Its End results and Clinical Indications Amer Jour Med Sci 168 47 1924
- 13 Mayo W J Pernicious Anemia with Special Reference to Spleen and Large Intestine Ann Surg 74 355 1921
- 14 Ibid Mortality and End results of Splenectomy Amer Jour Med Sci 171 313 1926 also the Interrelation of Lesions of Bone Marrow Liver and Spleen Jour Amer Med Assoc 87 1609 1926
- 15 Ibid Collected Papers of Mayo Clinic 1929 xxi
- 16 Meieritz J Splenectomy in Pernicious Anemia Deutsches Arch f Klin Med 162 167 1928
- 17 Morawitz P Ueber die Indikationen der Milzextirpation Klin Wehnschr 1 769 1922
- 18 Narbeshuber K The Results of Present Therapy in Primary Anemia Mediz Klin 1929 3 p 97
- 19 Schabot J W Addison's Anemia Treated by Splenectomy Guy's Hosp Rep 77 98 1927
- 20 Spengler G Ueber Milzextirpation bei pernizioser Anämie Wien Klin Wehnschr 33 86 1920
- 21 Todd A T Addison's Anemia Brit Med Jour 2 180 1926
- 22 Walterhofer and Schramm Ueber einen neuen Weg zur operativen Behandlung der perniziosen Anämie Arch f klin Chir 118 794 1921

the urine. Following transfusion the count rose to hemoglobin 50 per cent, red blood cells 2,650,000. The spleen, after removal, showed considerable pigment and weighed 240 Gm. Following splenectomy the blood count rose to hemoglobin 69 per cent, red blood cells 2,890,000 with an almost normal differential. On October 7, 1918 this patient was still in excellent condition with a blood count about the same. We have no further records available, and do not know if this improvement were permanent or merely temporary.

It is to be noted that in this series there are no operative deaths. Three patients are still living and well at intervals from four to fourteen years. Four died within a year after operation and the fate of one is unknown. It is also interesting to note that of the cases cured, all have been symptom free and almost completely arrested, that the addition of slight amounts of liver after splenectomy may produce astonishing results not obtainable by transfusions and liver therapy before splenectomy. In all cases, transfusion was resorted to both before and after operation, lessening the risk of operation considerably, and liver diet added to the treatment in 2 cases with good result.

Conclusions.—A summary of the literature and the series of cases presented today leads one to conclude that splenectomy still has a very real value in the treatment of primary pernicious anemia, both as a primary treatment and as auxiliary to liver therapy and transfusion. When studying end-results since splenectomy first came into vogue, we reach the conclusion that in properly selected cases it is a very satisfactory method of approach, especially in supplementing other treatments, with some rather astonishingly cured cases. It is, of course, as Todd has said, impossible to evaluate the value of any treatment on survival only, since many cases survive over long periods of time without treatment, but it is nevertheless evident that the general average survival of our cases is greater than any of the other treatments previous to liver therapy, and when combined with this in the proper type of case, splenectomy promises much in the way of a more perfect control of the disease.

CLINIC OF DR EDWARD J KLOPP

SERVICE OF DR JOHN H GIBBON

JEFFERSON AND PENNSYLVANIA HOSPITALS

INTESTINAL TUMORS

THERE are a sufficient number of interesting and unusual facts concerning most of the 5 cases of intestinal tumors herewith presented to warrant our discussion. The first 4 cases are carcinoma 3 of the colon 1 of the rectum. The 3 colon cases were under the care of physicians for months before operation. All except Case IV were operated upon fairly promptly when they came under the care of the surgeon.

Metastasis occurs relatively late in cancer of the colon. Butlin states that 55 per cent of the patients die while the cancer is still local death being due to acute obstruction or infection. Cancers of the right half of the colon are comparatively benign and metastasize later than those of the left colon. There are two reasons for this. The tumors generally are soft and less malignant than the usual hard or scirrhus found on the left side. Secondly the lymphatics are less well developed on the right side. Metastasis to the liver is found infrequently in carcinoma of the right colon.

Symptoms—Increasing obstipation, associated with colicky pain in the abdomen and alternating attacks of constipation and diarrhea is the history often obtained in these cases. Diarrhea is more apt to be found in distal colon carcinoma. Obstruction becomes evident earlier in left-sided lesions because of the formed intestinal contents and the growth itself which is often a hard tumor involving the circumference of the bowel not unlike a cotton spool. When obstruction does exist in right-sided

CLINIC OF DR EDWARD J KLOPP

SERVICE OF DR JOHN H GIBBON

JEFFERSON AND PENNSYLVANIA HOSPITALS

INTESTINAL TUMORS

THERE are a sufficient number of interesting and unusual facts concerning most of the 5 cases of intestinal tumors herewith presented to warrant our discussion. The first 4 cases are carcinoma 3 of the colon 1 of the rectum. The 3 colon cases were under the care of physicians for months before operation. All except Case IV were operated upon fairly promptly when they came under the care of the surgeon.

Metastasis occurs relatively late in cancer of the colon. Butlin states that 55 per cent of the patients die while the cancer is still local death being due to acute obstruction or infection. Cancers of the right half of the colon are comparatively benign and metastasize later than those of the left colon. There are two reasons for this. The tumors generally are soft and less malignant than the usual hard or scirrhus found on the left side. Secondly the lymphatics are less well developed on the right side. Metastasis to the liver is found infrequently in carcinoma of the right colon.

Symptoms—Increasing obstipation associated with colicky pain in the abdomen and alternating attacks of constipation and diarrhea is the history often obtained in these cases. Diarrhea is more apt to be found in distal colon carcinoma. Obstruction becomes evident earlier in left sided lesions because of the formed intestinal contents and the growth itself which is often a hard tumor involving the circumference of the bowel not unlike a cotton spool. When obstruction does exist in right sided

lesions, the symptoms are more severe and there is relatively more toxemia.

Gaseous distention and borborygmus are frequently found in obstructive lesions, malignant or benign, of the colon. Jordan states that the appearance of these symptoms in any patient, except in a young individual with a neurotic tendency, should make one suspicious of malignancy of the colon or stomach. The presence of mucus or blood in the stool is helpful at times in making a diagnosis. Unfortunately, too often patients with mucus or blood, or both, are told that the symptoms are due to colitis and occasionally permit a malignant growth to become inoperable before it is recognized. Sigmoidoscopic examination will reveal mucous membrane changes, inflammation or ulceration, in the upper rectum or lower sigmoid, in cases of colitis. One can detect a palpable tumor in approximately half of the cases of malignant tumor when seen by the surgeon. Colicky pain is experienced most often when the lesion is located at the flexors or the distal colon. Later in the course of the disease, continuous pain may occur due to involvement of other structures. Tenderness as a rule is not a conspicuous symptom so long as the tumor remains free. When there is fixity tenderness may be quite marked.

Anemia, fever, loss of weight, and indigestion appear as secondary symptoms. Of these, anemia is most constant, in fact, it is nearly always present in cancer of the colon, being most marked when the cecum is involved. It has been observed that anemia bears a direct proportion to the size of the growth and bears no relationship to the extent of ulceration. A certain number of cases give no history of abdominal symptoms preceding the advent of sudden or complete obstruction.

An individual who has any variation in bowel habit and who may have unusual abdominal sensations, such as gaseous distention and borborygmus which continue longer than a few weeks, should be thoroughly examined for an intestinal lesion.

Malignant tumors are most frequent during the fourth, fifth,

and sixth decades of life. Several have been found at fifteen years of age and not a few during the third decade.

The roentgenologist has been of great assistance in diagnosing colon lesions. He frequently fails to detect a lesion in the rectum and pelvic colon. Here the growth can be felt or may be seen with the sigmoidoscope. Occasionally a colon growth elsewhere is overlooked. All of us can cite such cases. Three years ago I saw a woman sixty years of age who had paroxysmal attacks of gaseous distention and increased constipation. X Ray with barium enema failed to reveal any evidence of growth. Nothing abnormal was found on sigmoidoscopic examination. The abdomen was rotund and obese. There was no tenderness. There was moderate secondary anemia without a history of external evidence of bleeding. She was instructed to go South for a few months. Two weeks later there was acute intestinal obstruction and a palpable mass. The obstruction relieved itself spontaneously. On her return to the hospital there was another acute obstruction which had to be relieved by a cecostomy. There was carcinoma of the right transverse colon of the stenosing scirrhus type. Later a resection was successfully accomplished. Surgeons who do much colon work realize that a roentgenologist of more than average experience is needed to detect small lesions in the colon. Let it be emphasized that if the clinicians strongly suspect a growth one negative x ray report should not be accepted as final.

Rectal carcinoma is easily diagnosed. The early symptoms are change in bowel habit or sensation and bleeding. There is a strong tendency toward frequent rectal discharge which may consist of feces, mucus or blood. The term diarrhea does not always convey the information we desire when obtaining a history; therefore we must be more explicit regarding the discharges from the anus. Pain and loss of weight are late symptoms. Digital examination with the patient in Sims position will encounter the growth in 75 per cent of the cases of rectal carcinoma. The careful use of the proctoscope certainly will detect a rectal growth. A small section of suspected tissue should be removed for microscopic verification. A positive

Wassermann should not cause us to hesitate in making a positive diagnosis of carcinoma. One so often finds malignant changes in the oral and rectal cavities in syphilitics¹

Operative Technic.—The reduction of immediate postoperative mortality and the permanent cures are due to the concerted efforts of the Mayo Clinic, Miles, Jones, Coffey, and more recently, H. H. Kerr. Many other names should be included in this list. The Kerr basting stitch method of intestinal anastomosis has greatly facilitated colon surgery. Two sections of gut can be expeditiously and aseptically joined. It may be used in all methods of joining the bowel. Those not familiar with the technic will find his splendid article in the Journal of the American Medical Association, vol 81, No 8, August 25, 1923, pages 641-647. The illustrations are beautiful and descriptive. Spinal anesthesia greatly facilitates resections of the colon and excisions of the rectum.

Case I Carcinoma of the Rectum.—Pennsylvania Hospital, service of Dr Gibbon. G. M., female, aged sixty years, widowed, was admitted from our Out-patient Department on March 17, 1930, complaining of (1) frequent and painful discharges from the rectum, (2) a lump protruding from the anus, (3) frequent and painful urination. She had noticed a hard lump at the anus a year ago which grew larger and larger. Five or six months ago there was bleeding at irregular intervals. For two months prior to admission she bled considerably from the anus, constipation became more marked, defecatory pain got worse, and the lump seemed to be larger while she was on her feet.

She never had any serious illnesses, operations or accidents. There had been flatulence and eructations, frequent bilious attacks with nausea and vomiting, frequent urination for past two weeks (nocturia six to eight times), no hematuria. She had lost 10 pounds in three months and complained of weakness. She had two children, both now dead, menopause at forty-three. She worked as a chambermaid, waitress, and dressmaker since her husband's death in 1906.

On admission her temperature was 100, pulse 114, blood pressure 162/94. The skin and mucous membranes were pale. Abdomen round, slightly distended, no tenderness, or palpable masses.

Rectal Examination—There was a large firm fungating mass protruding from and apparently involving the mucous membrane of the anus. Digital examination revealed a cauliflower-like mass surrounding the circumference of the rectum extending upward as far as the finger could reach.

Vaginal Examination—The uterus and adnexa showed the usual postmenopausal changes. Through the posterior vaginal wall was felt a large,

hard fixed mass apparently in the rectum but not involving the vaginal mucosa. The examining fingers seemed to sense the upper border of the growth.

There were several small hard discrete movable glands in the left inguinal region and one in the right. The glands were not tender.

Biopsy of the growth revealed colloid carcinoma.

The blood Wassermann and Kahn were negative.

The urine and blood chemistry were essentially normal.

Blood count hemoglobin 83 red blood cells 3,880,000 white blood cells 6,400.

Impressions—On account of the duration and extent of the growth and the gastro intestinal and bladder symptoms we suspected metastasis therefore inoperable. Although colloid carcinoma is not as malignant as scirrhouous or medullary. The patient was in constant distress hence operation was suggested believing that nothing but a colostomy could be done which probably would have afforded some relief of symptoms.

Operation—March 26 1930 Spinal anesthesia. Through a left para median incision the abdomen was explored. There was no palpable evidence of metastasis to the liver. The lymph nodes and peritoneum also seemed uninvolved. Excision of the rectum was decided upon following the method of Coffey. The growth could not be felt through the abdomen until the pelvic dissection had been begun. As the exploratory and operative incision had been made to the left of the midline the permanent colostomy was established through the upper end of the incision and not through a separate opening. The wound became infected. I had not done this in any cases before and doubt if it is a good plan. The Payr clamp on the sectioned end of the sigmoid used as a colostomy was allowed to remain seventy two hours there having been no abdominal discomfort or distention until twelve hours prior to its removal.

Second Stage of the Operation—April 2 1930 Spinal anesthesia. Excision of the anus surrounding tissue and distal rectum with the growth and inverted bowel. It is amazing how easily this is done if the first stage has been satisfactorily accomplished. The large cavity thus left was packed with vaselinized gauze.

The colostomy functioned satisfactorily. The abdominal wound drained pus for three weeks. Hypodermoclysis of normal saline solution was used for several days following the first stage operation in order to maintain the fluid balance.

Laboratory report by I. J. Wolman. The specimen consists of the terminal 15 cm of rectum which has been opened. The mucosal aspect of the distal 6 cm is red coarsely granular and coated with bloody mucus. The circumference here is 9 cm. Very cystic areas can be seen just below the surface. The lower extremity of this ceases abruptly in a wavy line to be immediately replaced by the normal squamous epithelium of the anus. Just before this line of transition the granular surface shows a line of polypoid overgrowths which on section present gelatinous translucent nodules imbedded in gritty fibrous tissue. The upper margin of this granular surface is jagged and irregular. About it lies pale smooth intestinal mucosa. The

lumen here is dilated, having a circumference of 8 cm. The sigmoid pole of the specimen has been cauterized and is necrotic. The reverse outer aspect of the specimen shows a layer of fat and fascia adherent to the rectal wall. On section this shows no scarring or neoplastic tissue. Several small nodes near the anal margin are soft and pinkish-gray.

Microscopically.—The nodular appearance of the terminal rectum is produced by masses of large vacuolated malignant epithelial cells which lie in the submucosa and muscularis. The mucosa is ulcerated away. These cell masses are often degenerated and form islets of mucoid matter in which the cell margins are faintly visible. They are separated by strands of fibrous tissue containing polymorphonuclears and plasma cells. The individual epithelial cells are very large and have a coarsely vacuolated pale-staining cytoplasm, their nuclei are eccentric oval and hyperchromatic, no "signet-ring" formations.

At the anal border these cell masses underlie the squamous epithelium, which is thickened and acanthotic. At the opposite border the mucosal glands show marked secreting activity, practically every columnar epithelial cell being of the goblet-cell type. The muscularis does not seem invaded to its entire extent, but tumor extensions are found in the lymphatics of the contiguous fat, surrounded by lymphocytes. A contiguous lymph node shows an acute inflammatory reaction, but not metastatic tumor.

Diagnosis.—Colloid carcinoma of rectum.

The patient left the hospital on June 7, 1930, with the perineal wound almost healed and able to care for herself.

Comment.—An assistant in charge of the Out-patient Department had asked permission to refer the patient to a "home for incurables". The duration and size of the growth made one suspect inoperability. At operation, I was agreeably surprised that metastasis was not demonstrable. Spinal anesthesia greatly facilitated the first stage Coffey operation. This type of operation is much more easily carried out in women than in men.

Case II.—Carcinoma of the Sigmoid.—Jefferson Hospital. Referred by Dr. Martin E. Rehfuss.

R. D., Italian, aged forty-four years, restauranteur. Admitted to the hospital February 8, 1930, complaining of pain in the lower abdomen radiating to the rectum, with frequent bloody discharge and constipation.

He had gonorrhea at forty-three, nothing else of note in his personal history.

In June, 1929 he noticed blood in the stools. He soon had six or seven evacuations daily; this continued until the operation and consisted of bloody mucus. The bowels were constipated, requiring the daily use of agarol. Abdominal discomfort increased each month. In January, 1930 voiding of urine would temporarily relieve the abdominal cramp and rectal discomfort.

He had lost 7 pounds which was attributed by his family physician to the low carbohydrate diet that had been ordered.

His mother died of cancer of the stomach at sixty three years of age.

The family physician treated him for hemorrhagic colitis from June 1929 until January 1930 when the patient became discolored whereupon Dr. Rehliss was consulted. On passing the proctoscope 18 cm. a mass was encountered but no growth could be seen involving the mucosa. An x-ray study by Dr. Manges with an opaque enema revealed an irregular narrowing at the upper one third of the sigmoid. The narrowed portion was approximately one half the normal diameter of the sigmoid and showed enough irregularity to warrant the diagnosis of an infiltrating new growth. He was unable to force the enema beyond the hepatic flexure. The procedure caused a good deal of pain indicating an inflammatory process about the growth.

On physical examination there was a palpable firm slightly mobile moderately tender mass in the left lower abdominal quadrant. The cecum was readily palpable and enlarged. The descending colon was easily felt. The liver and spleen were not palpable. The skin was a muddy pale color due more to his race than to anemia. Dark blood was found on the glove at each digital examination of the rectum.

Blood Wassermann negative.

Hemoglobin 78 per cent red blood cells 4,400,000 white blood cells 10,400.

Blood chemistry and urine were essentially normal.

The blood count was far better than one would expect it to be from the appearance of the pale skin and mucous membranes and from the history of prolonged bloody discharge from the rectum.

Operation—February 10, 1930 Spinal anesthesia.

Preoperative Diagnosis—Carcinoma of sigmoid.

A midline incision was made below the umbilicus. The liver revealed no evidence of surface metastasis. The mass in the sigmoid about the size of a hen's egg was adherent to the bladder. The adjacent mesenteric glands were enlarged. A portion of the wall of the bladder was excised. The defect was closed with three rows of catgut sutures. The growth could then be brought into the wound but not outside of the abdominal wall due to a short mesosigmoid. After liberating the lateral peritoneum the growth was

resected.

The abdominal wall was closed.

The patient was discharged from the hospital on April 21, 1930.

abdominal wall through a second incision made along the lateral border of the left rectus. The bowel was sutured to the peritoneum. The midline incision was closed and sealed with flexible colloid over several layers of gauze. This in turn was protected with a liberal piece of rubber dam. One week later the growth was excised with the electric cautery. Three days later a clamp was applied to the spur between the lumens of the afferent and efferent loops of bowel. The clamp produced necrosis in four days and was lifted away without any traction. The final closure of the rectal fistula was made on April 17, 1930. A previous attempt at closure had failed. He was discharged from the hospital on April 21, 1930.

lumen here is dilated, having a circumference of 8 cm. The sigmoid pole of the specimen has been cauterized and is necrotic. The reverse outer aspect of the specimen shows a layer of fat and fascia adherent to the rectal wall. On section this shows no scarring or neoplastic tissue. Several small nodes near the anal margin are soft and pinkish-gray.

Microscopically—The nodular appearance of the terminal rectum is produced by masses of large vacuolated malignant epithelial cells which lie in the submucosa and muscularis. The mucosa is ulcerated away. These cell masses are often degenerated and form islets of mucoid matter in which the cell margins are faintly visible. They are separated by strands of fibrous tissue containing polymorphonuclears and plasma cells. The individual epithelial cells are very large and have a coarsely vacuolated pale-staining cytoplasm, their nuclei are eccentric oval and hyperchromatic, no "signet-ring" formations.

At the anal border these cell masses underlie the squamous epithelium, which is thickened and acanthotic. At the opposite border the mucosal glands show marked secreting activity, practically every columnar epithelial cell being of the goblet-cell type. The muscularis does not seem invaded to its entire extent, but tumor extensions are found in the lymphatics of the contiguous fat, surrounded by lymphocytes. A contiguous lymph node shows an acute inflammatory reaction, but not metastatic tumor.

Diagnosis—Colloid carcinoma of rectum.

The patient left the hospital on June 7, 1930, with the perineal wound almost healed and able to care for herself.

Comment—An assistant in charge of the Out-patient Department had asked permission to refer the patient to a "home for incurables". The duration and size of the growth made one suspect inoperability. At operation, I was agreeably surprised that metastasis was not demonstrable. Spinal anesthesia greatly facilitated the first stage Cofley operation. This type of operation is much more easily carried out in women than in men.

Case II.—Carcinoma of the Sigmoid—Jefferson Hospital Referred by Dr. Martin E. Rehfluss

R. D., Italian, aged forty-four years, restauranteur. Admitted to the hospital February 8, 1930, complaining of pain in the lower abdomen radiating to the rectum, with frequent bloody discharge and constipation.

He had gonorrhea at forty-three nothing else of note in his personal history.

In June, 1929 he noticed blood in the stools. He soon had six or seven evacuations daily, this continued until the operation and consisted of bloody mucus. The bowels were constipated, requiring the daily use of agarol. Abdominal discomfort increased each month. In January, 1930 voiding of urine would temporarily relieve the abdominal cramp and rectal discomfort.

no metastasis. We erred by not doing a preliminary colostomy, followed by resection of the growth.

Case III. Carcinoma of the Cecum with Enlarged and Adherent Lymph Nodes—J. H. L., white male, aged sixty-nine years, was referred by Dr. C. H. Turner.

He was admitted to the Jefferson Hospital April 8, 1930, complaining of soreness in the right lower abdomen, loss of strength and weight, and con-



Fig. 566—Case III. Carcinoma of the cecum showing extensive involvement. There were very large lymphatic glands imbedded adjacent to the growth.

stipation. He had pneumonia at twenty-two and typhoid fever at thirty-five years of age. There had been no injuries or operations, no history of venereal disease, no history of malnutrition in the family. The bowels were habitually constipated, requiring frequent use of laxatives. His best weight was 169 pounds in 1919; weight on admission was 126 pounds.

Histologic diagnosis of the growth by Dr. B. L. Crawford was adenocarcinoma of the sigmoid. No evidence of lymph nodes was observed in the tissue.

Comment—We do not believe that the Mikulicz type of operation is the one of choice in cases of carcinoma of the sigmoid unless the mesosigmoid is long and readily permits of bringing out of the abdomen ample portion of bowel so as to get well beyond the lesion. In this case, the sigmoid was mobilized with some difficulty. There were palpable glands in its mesentery, though none were found in the specimen by the pathologist. I thought at the time of the operation that the mesentery containing the enlarged glands was well outside. Now we are concerned about two things—were the glands malignant and were they left behind? The Mikulicz operation was decided upon for four reasons:

1. The lesion had existed a long time (eight months with marked symptoms) in a young man.

2. The growth was adherent to the bladder, making recurrence likely.

3. The mesenteric glands were enlarged, though perhaps not malignant.

4. Considering the above conditions, it was felt that an operation for removal of the growth attended with the lowest mortality was the one of choice.

An adherent carcinoma of the colon does not necessarily indicate that recurrence is certain and that resection should be abandoned. In August, 1929, I operated upon a man fifty-five years of age with carcinoma of the sigmoid. He had vague abdominal symptoms for four years, and the last year the symptoms were so definite as to make one suspect a growth. At operation the growth was found densely adherent to the iliac fossa. A colostomy was done without disturbing the growth. The mid-line incision became infected. Subsequently an extensive abscess developed in the deep structures of the left thigh. He died in four months from sepsis. Autopsy showed an infection surrounding the growth with an extension into the thigh, but

no metastasis. We erred by not doing a preliminary colostomy, followed by resection of the growth.

Case III. Carcinoma of the Cecum with Enlarged and Adherent Lymph Nodes—J. H. L., white male, aged sixty nine years, was referred by Dr C. H. Turner.

He was admitted to the Jefferson Hospital April 8, 1930, complaining of soreness in the right lower abdomen, loss of strength and weight, and con-



Fig. 566—Case III. Carcinoma of the cecum showing extensive involvement. There were very large lymphatic glands immediately adjacent to the growth.

stipation. He had pneumonia at twenty two and typhoid fever at thirty five years of age. There had been no injuries or operations. No history of bowel trouble. His weight was best weight.

Histologic diagnosis of the growth by Dr. B. L. Crawford was adenocarcinoma of the sigmoid. No evidence of lymph nodes was observed in the tissue.

Comment—We do not believe that the Mikulicz type of operation is the one of choice in cases of carcinoma of the sigmoid unless the mesosigmoid is long and readily permits of bringing out of the abdomen ample portion of bowel so as to get well beyond the lesion. In this case, the sigmoid was mobilized with some difficulty. There were palpable glands in its mesentery, though none were found in the specimen by the pathologist. I thought at the time of the operation that the mesentery containing the enlarged glands was well outside. Now we are concerned about two things—were the glands malignant and were they left behind? The Mikulicz operation was decided upon for four reasons:

1. The lesion had existed a long time (eight months with marked symptoms) in a young man
2. The growth was adherent to the bladder, making recurrence likely
3. The mesenteric glands were enlarged, though perhaps not malignant
4. Considering the above conditions, it was felt that an operation for removal of the growth attended with the lowest mortality was the one of choice

An adherent carcinoma of the colon does not necessarily indicate that recurrence is certain and that resection should be abandoned. In August, 1929, I operated upon a man fifty-five years of age with carcinoma of the sigmoid. He had vague abdominal symptoms for four years, and the last year the symptoms were so definite as to make one suspect a growth. At operation the growth was found densely adherent to the iliac fossa. A colostomy was done without disturbing the growth. The mid-line incision became infected. Subsequently an extensive abscess developed in the deep structures of the left thigh. He died in four months from sepsis. Autopsy showed an infection surrounding the growth with an extension into the thigh, but

The abdomen was opened through a right Battles incision. The liver seemed free from metastasis. There was an excess of clear peritoneal fluid. The cecum was involved by an infiltrating growth approximately 8 cm in its long diameter. Immediately adjacent and densely adherent to deep structures was a large hard mass of lymph nodes. The growth in the cecum

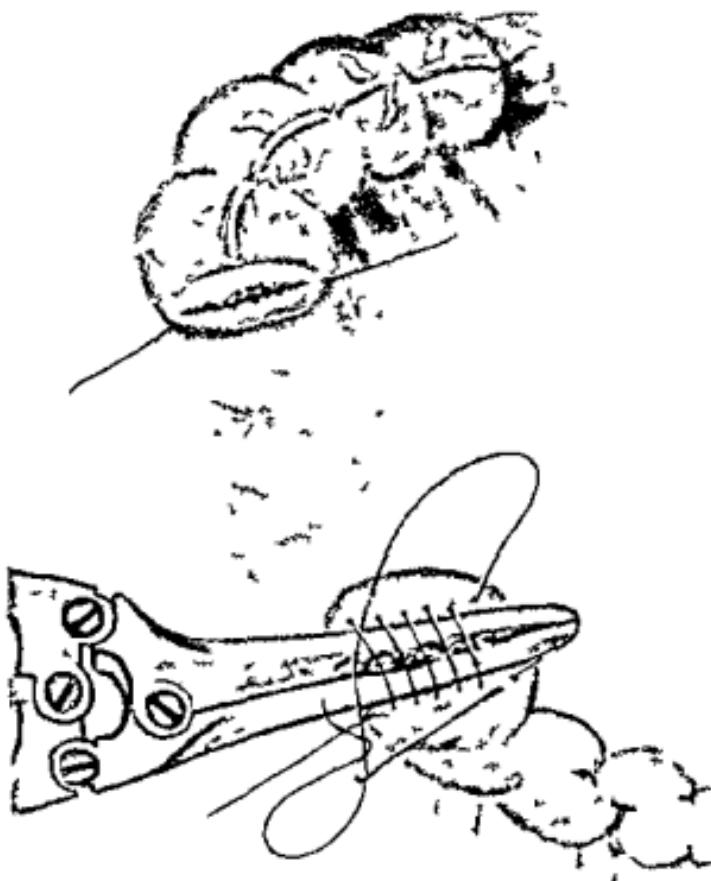

Fig. 568.—The small Payr clamp applied to the ileum with the introduction of the Kerr basting suture. As the clamp is removed the suture is drawn taut closing the end of the bowel without leakage and appearing somewhat as shown in the colon above.

itself did not seem to be very adherent. Resection was decided upon. The cecum, ascending colon and terminal ileum were easily freed by incising the lateral peritoneum. The mass of glands was adherent to the iliac vessels for a distance of 3 cm. Separation was rather tedious. After this was accomplished the resection of the cecum, terminal ileum and ascending colon was accomplished with comparative ease. End to end anastomosis was done

In January, 1930 he noticed a dull pain in the abdomen which was not definitely localized at first, but later shifted to the right lower quadrant. There was intermittent gaseous distention with "rumbling of gas." He believed his constipation became more marked. For a month prior to admission there was frequent nausea, and vomiting which would occur once or two or three days.

The skin and mucous membranes were pale. There was marked emaciation, and he appeared like a man starving. The liver extended 3 cm. below



Fig. 567.—Carcinoma of the cecum with involvement of mesenteric glands

the ribs. In the right lower quadrant was a firm, partly tympanic, apparently fixed mass, the size of a woman's fist. Palpation of the mass was painful. Blood Wassermann was negative. Hemoglobin 65 per cent, red blood cells 3,800,000, white blood cells 10,200.

Colon x-ray with an opaque chysma showed an irregularity of the cecum which was diagnosed by Dr. Leon Solis-Cohen as carcinoma of the cecum (Fig. 566).

Operation—April 11, 1930 Spinal anesthesia

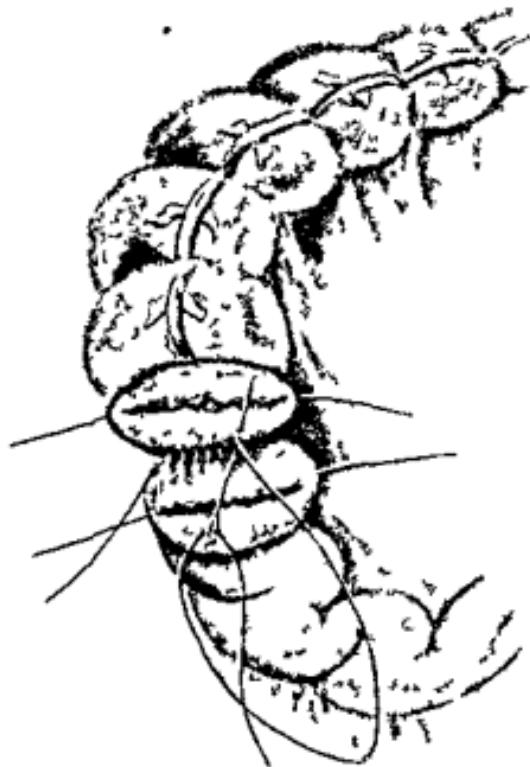

Fig. 570.—The method of end to-end anastomosis without the use of clamps substituting the Kerr basting stitch



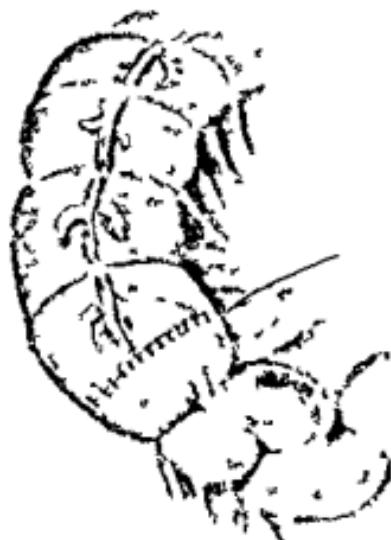

Fig. 571.—The anastomosis completed and withdrawal of the basting suture

according to the basting method of Dr H H Kerr (Figs 567-571) A small rubbered-covered drain was inserted for three days. The patient made a nice recovery and left the hospital May 10, 1930

Histologic diagnosis by Dr B L Crawford Adenocarcinoma of the anaplastic type The enlargement of the lymph nodes was due to metastasis

Comment.—This seemed like an inoperable case The patient was aware of a growth, he had constant discomfort, frequent

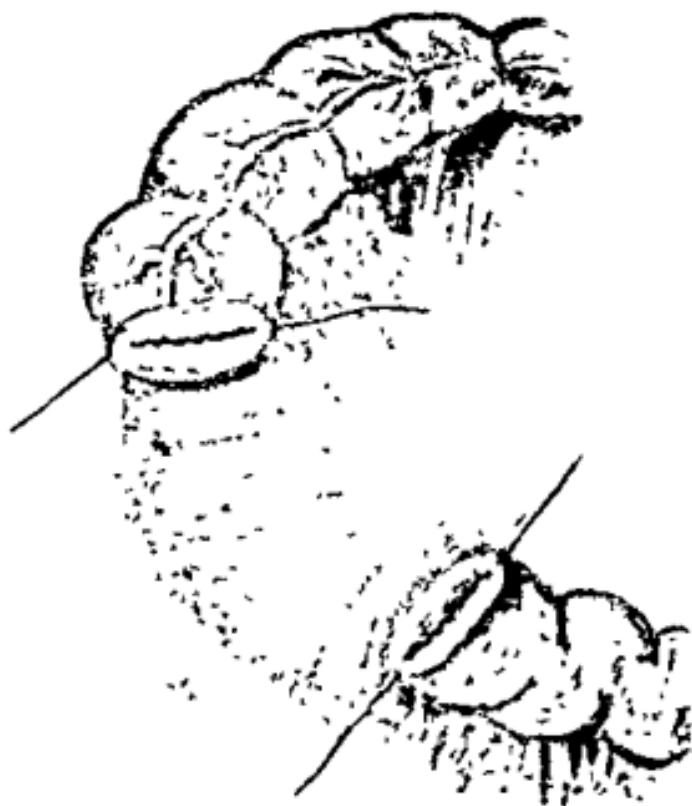

Fig 569.—The basting suture in both ends of the bowel to be joined

nausea, and vomiting He now is fairly comfortable, appetite good, no nausea or vomiting, and has spontaneous bowel movements daily Anyone interested in the Kerr technic of intestinal anastomosis should read his article in the Journal of the American Medical Association, August 25 1923

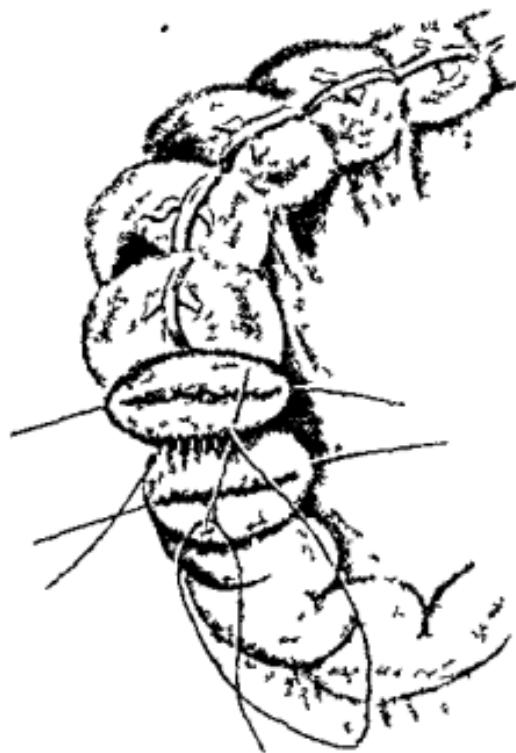

Fig. 570.—The method of end to end anastomosis without the use of clamps substituting the Kerr basting stitch



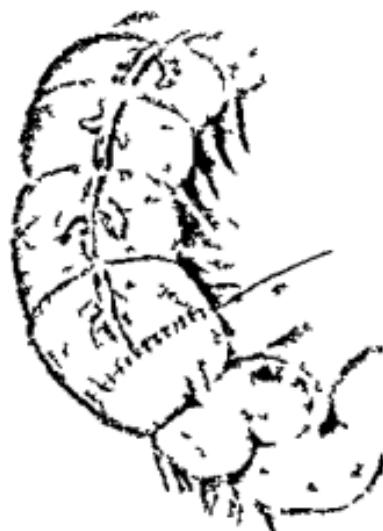

Fig. 571.—The anastomosis completed and withdrawal of the basting suture

Case IV. Carcinoma of the Cecum with Longstanding Intussusception—
Service of Dr. Gibbon, Pennsylvania Hospital. N. C., male, aged thirty-two years, was referred by Dr. B. Segal. Admitted March 15, 1930. Chief complaint, intermittent generalized abdominal pain.

On August 7, 1928 I saw him with Dr. Segal, at which time he complained of severe abdominal pain localized in the right lower quadrant. He had had slight pain in the same location for two weeks, not severe enough to keep him from work as a tailor. The temperature was 99.4 F., pulse, 80, leukocyte count, 9000.

He was admitted to the Jefferson Hospital the same evening.

Blood count, August 8th: hemoglobin, 74 per cent, red blood cells, 3,850,000, white blood cells, 8800.

Wassermann negative, Kahn negative.

Urine essentially negative.

There was slight rigidity and moderate tenderness over the right lower rectus. A diagnosis of appendicitis was made. Operation August 8th. Nitrous oxide-ether anesthesia.

The abdomen was opened through a right Kammerer incision. The appendix was large, much thickened, and moderately inflamed. The cecum was definitely indurated for an area of 5 cm., which seemed more or less continuous with, or an extension from, the appendix. The clinical diagnosis was appendicitis, probably tuberculous, although there was no tubercles demonstrable. The postoperative recovery was satisfactory, he left the hospital on August 20, 1928.

Histologic examination by Dr. B. L. Crawford (this is given in detail on account of the unusual gross appearance and the subsequent course of the case):

Specimen consists of an appendix, measuring 5 by 1 cm. Its surface shows many small, injected capillaries but is smooth and glistening. On section the lumen is patulous and the wall appears thickened.

Formalin fixation.

Histology—Sections consist of tissue from the appendix. The lining epithelium shows a marked increase of goblet cells, the lymphoid tissue is hyperplastic. In the mucosa there are many cells of inflammatory origin; these include eosinophils, plasma cells, polymorphonuclear leukocytes, and round cells. Beyond this area of hemorrhage in the muscle area there is some inflammatory change in the cells. The serosa appears to be thickened, and here and there are small aggregations of cells situated about vessels. These cells are lymphocytes and round cells. The type of inflammatory

Helotherapy and various forms of physiotherapy were employed. Ultimately the pain recurred so often and got so severe that he could work only one or two days a week.

He was admitted to the Pennsylvania Hospital on March 15, 1930. A week before that he began to have diarrhea. The day of admission and the following day he vomited large quantities about a pint of dark green fluid. The abdomen was tender immediately to the right of the umbilicus. There seemed to be slight distention of the cecum but the abdomen as a whole was

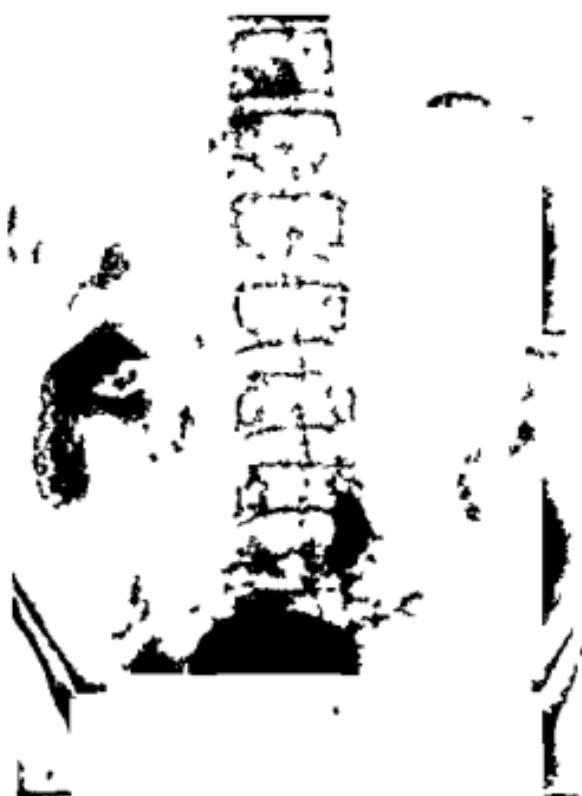

Fig. 572—Case IV (Dr. David R. Bowen). Barium enema before operation. Note the abrupt end of the enema at about juncture of middle and distal third of transverse colon. I believe that the outline of the intus susception is well shown. It was at that time mistaken for gas.

flat. The cecum was distinctly palpable at times and impressed one as being definitely thickened. Again at other examinations one would have great difficulty in finding it. Belladonna was administered. Vomiting ceased for a few days, then a gastro intestinal x ray with an opaque meal was attempted. This failed as he vomited the material so that very little of the barium reached the intestines. Vomiting and intense pain now became almost a daily occurrence. The vomitus contained bile but no intestinal contents. An x ray of

the colon was done with an opaque enema, the first was unsatisfactory because the patient had too much pain and tenesmus at the time. A second effort gave splendid results, showing the intussusception with almost complete obstruction (Figs. 572, 573).

On April 1, 1930 a spherical mass was felt in the umbilical region. It was freely movable, tympanitic, moderately tender, firm, and approximately double the size of the average cecum.

Operation—April 4, 1930. Spinal anesthesia.

The abdomen was opened through a right paramedian incision. There was an increase of clear peritoneal fluid. The cecum, terminal ileum, ascending colon, and portion of the transverse colon had telescoped or intussuscepted so that the mass was to the left of the midline, and most of it under the left



Fig. 573—Case IV (Dr. David R. Bowen). Barium enema, sitting as Fig. 571. Note that the negative shadow has been pressed a little farther upward. In other words, that it is farther from the splenic flexure. I believe that this was due to forcing back of the intussusception.

costal stage. At first it was thought that we had merely encountered a chronic intussusception and that after reduction had been effected everything would be satisfactory. The proximal portion of the intussusceptum was easily withdrawn. The proximal portion of the colon and the cecum could not be withdrawn from the intussuscipiens. The mesentery of the intussusceptum was much thickened, though not acutely inflamed, and contained many

and ascending colon. The mesentery was sectioned close to its base to include all of the enlarged glands. The bowel was crushed with Payr clamps and divided with the electric cautery. The sectioned end of the colon was closed with two purse string sutures using catgut. The end of the ileum was joined to the side of the colon using the Kerr basting suture on the ileum and a clamp on the colon in making the anastomosis. A double row catgut suture was used. Immediately after incising the clamped colon intestinal contents escaped soiling the field of operation. It was wiped with an alcohol sponge. The soiling continued and at least eight or ten alcohol



Fig 574.—Case IV. (Dr David R. Bowen.) Barium enema after the operation. Note that the barium has passed the anastomosis and that a considerable amount of it appears in the ileum.

sponges were used. The abdomen was closed with a small rubber covered gauze drain. There was no infection in fact no drainage at all. Recovery was uneventful (Fig 574).

Histologic report by I. J. Wolman. The specimen consists of a portion of intestinal tract taken from the neighborhood of the ileocecal junction. It consists of that portion of the intussusception which is irreducible. When the lumen is exposed thereby dilating the intussusception, one recognizes that the specimen consists of the terminal 15 cm of ileum cecum and 10 cm

of the ascending colon. The appendix is absent, having been removed at a previous operation. The ileum is somewhat dilated and its wall hypertrophied. The mucosa is pink and coated with bloody mucus. At the junction of the ileum, cecum, and ascending colon, there is an oval nodular swelling on the wall, 8 cm. in length and 5 cm. in diameter. This is located beneath the mucosa of the ascending colon, which, however, has been partly ulcerated on the exposed surface. This ulcerated portion grossly granular mucous covered, somewhat eroded surface, and it is attached to the wall at one pole, the other pole pointing upward along the axis of the ascending colon, where the free end lies in contact with the colon wall a triangular area of erosion of the colon mucosa has occurred so that the submucosa, congested, is exposed. The ascending colon seems somewhat dilated and its wall hypertrophied. The mucosa, however, is very pale. No evidence of infarction or gangrene of the specimen is evident. When the nodule is sectioned it is found to have a firm core which resists the knife. It shows superficial soft circular areas embedded in the firm whiter scar tissue. Lower down one sees only scar tissue and yellow fat lobules, on the external aspect the pole is covered with congested connective tissue. A few glands are found which are very small, soft, homogeneous, and pearly gray.

Microscopically: The superficial part of the large egg-shaped growth shows a zone of narrow branching glandular spaces, which discharge their mucoid secretion on the surface. These glands are irregular in arrangement. They are lined with columnar epithelial cells closely packed but orderly arranged; a basement membrane, however, is lacking. Mitoses among these epithelial cells are occasionally seen. The supporting stroma is smooth muscle, derived apparently from the muscular intestinal coat. Its interstices are much thickened and scarred, they contain plasma cells and lymphocytes in abundance. Eosinophils also lie among the glands. In some areas the masses of glandular spaces are necrotic, in others, some of the spaces are distended and filled with mucous secretion. Nowhere has invasion of the intestinal wall beyond the muscular layer occurred. A retrocecal lymph node shows chronic inflammatory changes in the form of hyperplastic germinal centers, sinus dilatation, and reticulum-cell proliferation. The colon and ileum show hypertrophied muscle walls, lymph follicle hyperplasia, and glandular activity.

Diagnosis: Adenoma malignum of cecum causing intussusception.

Comment—We were slow to recognize the serious lesion. Perhaps the condition in the cecum at the time of the appendectomy was carcinoma instead of chronic inflammatory, as we had diagnosed it. The appendix was definitely inflamed, which was verified by histologic examination. One so often finds cecal inflammation in association with appendicitis. Occasionally, a surgeon will find carcinoma of the cecum associated with appendicitis. The first case of cecal carcinoma I operated upon was

a woman of seventy one who had a perforated appendix with a fecalith in an abscess containing 4 drams of pus. A resection was done in the presence of pus. The family physician thought that she would not submit to a second operation for removal of the growth. Infection occurred, a fecal fistula formed, which closed spontaneously in four weeks. The patient lived comfortably for ten years, then died of cardiorenal disease.

One cannot tell when intussusception occurred. We believe that it became more pronounced when the symptoms got worse, about a week before he came to the hospital. At no time were we able to demonstrate a sausage shaped mass which is characteristic of intussusception. The distended slightly tender, tympanic firm bowel was supposed to be due to chronic inflammation.

The pathologist was unable to find any evidence of malignancy in the mesenteric glands. The patient is perfectly comfortable today, June 27th.

Case V Acute Intussusception of Small Bowel Due to a Polyp (Enteric or Ileal Variety)—L. J. female aged forty four years was referred by Dr Martin E. Rehfuss. She was admitted to the Jefferson Hospital on November 19, 1929 complaining of (1) pain in the upper abdomen (2) hemorrhoids (3) belching (4) pain in the left shoulder and arm (5) constipation (6) slight dyspnea.

Her father died of cancer of the larynx at fifty eight years.

She had five children.

Tonsillectomy in 1897 appendectomy in 1911 following a second acute attack.

History of Present Illness—For the past few years has been subject to indefinite pain in upper abdomen. In October 1928 had an attack of acute pain in upper abdomen which pain required morphine to quiet her. This attack was followed by jaundice and clay colored stools. One month later had another similar attack this attack being accompanied by emesis the pain was severe and across the upper abdomen beneath the costal edge. This attack was also followed by jaundice and clay colored stools. Patient then went to a hospital where she had numerous duodenal drainages and x rays and nothing definite was found. Was put on a diet, to which she adhered for six months. Since last November has had no acute attacks of pain but has had indefinite distress in upper abdomen belching and pain in left shoulder and arm which symptoms have persisted throughout. Her constipation is most obstinate moving only after resorting to cathartics.

Since her last confinement nine years ago has had hemorrhoids from

of the ascending colon. The appendix is absent, having been removed at a previous operation. The ileum is somewhat dilated and its wall hypertrophied. The mucosa is pink and coated with bloody mucus. At the junction of the ileum, cecum, and ascending colon, there is an oval nodular swelling on the wall, 8 cm in length and 5 cm in diameter. This is located beneath the mucosa of the ascending colon, which, however, has been partly ulcerated on the exposed surface. This ulcerated portion grossly granular mucus covered, somewhat eroded surface, and it is attached to the wall at one pole, the other pole pointing upward along the axis of the ascending colon; where the free end lies in contact with the colon wall a triangular area of erosion of the colon mucosa has occurred so that the submucosa, congested, is exposed. The ascending colon seems somewhat dilated and its wall hypertrophied. The mucosa, however, is very pale. No evidence of infarction or gangrene of the specimen is evident. When the nodule is sectioned it is found to have a firm core which resists the knife. It shows superficial soft circular areas embedded in the firm whiter scar tissue. Lower down one sees only scar tissue and yellow fat lobules, on the external aspect the pole is covered with congested connective tissue. A few glands are found which are very small, soft, homogeneous, and pearly gray.

Microscopically. The superficial part of the large egg-shaped growth shows a zone of narrow branching glandular spaces, which discharge their mucoid secretion on the surface. These glands are irregular in arrangement. They are lined with columnar epithelial cells closely packed, but orderly arranged, a basement membrane, however, is lacking. Mitoses among these epithelial cells are occasionally seen. The supporting stroma is smooth muscle, derived apparently from the muscular intestinal coat. Its interstices are much thickened and scarred, they contain plasma cells and lymphocytes in abundance. Eosinophils also lie among the glands. In some areas the masses of glandular spaces are necrotic, in others, some of the spaces are distended and filled with mucous secretion. Nowhere has invasion of the intestinal wall beyond the muscular layer occurred. A retrocecal lymph node shows chronic inflammatory changes in the form of hyperplastic germinal centers, sinus dilatation, and reticulum-cell proliferation. The colon and ileum show hypertrophied muscle walls, lymph follicle hyperplasia, and glandular activity.

Diagnosis. Adenoma malignum of cecum causing intussusception.

Comment.—We were slow to recognize the serious lesion. Perhaps the condition in the cecum at the time of the appendectomy was carcinoma instead of chronic inflammatory, as we had diagnosed it. The appendix was definitely inflamed, which was verified by histologic examination. One so often finds cecal inflammation in association with appendicitis. Occasionally, a surgeon will find carcinoma of the cecum associated with appendicitis. The first case of cecal carcinoma I operated upon was

a woman of seventy one who had a perforated appendix with a fecalith in an abscess containing 4 drams of pus. A resection was done in the presence of pus. The family physician thought that she would not submit to a second operation for removal of the growth. Infection occurred, a fecal fistula formed, which closed spontaneously in four weeks. The patient lived comfortably for ten years then died of cardiorenal disease.

One cannot tell when intussusception occurred. We believe that it became more pronounced when the symptoms got worse, about a week before he came to the hospital. At no time were we able to demonstrate a sausage shaped mass which is characteristic of intussusception. The distended slightly tender tympanic firm bowel was supposed to be due to chronic inflammation.

The pathologist was unable to find any evidence of malignancy in the mesenteric glands. The patient is perfectly comfortable today June 27th.

Case V Acute Intussusception of Small Bowel Due to a Polyp (Enteric or Ileal Variety) — L. J. female aged forty four years was referred by Dr Martin E. Rehfuss. She was admitted to the Jefferson Hospital on November 19, 1929 complaining of (1) pain in the upper abdomen (2) hemorrhoids (3) belching (4) pain in the left shoulder and arm (5) constipation (6) slight dyspnea.

Her father died of cancer of the larynx at fifty-eight years.

She had five children.

Tonsillectomy in 1897 appendectomy in 1911 following a second acute attack.

History of Present Illness — For the past few years has been subject to indefinite pain in upper abdomen. In October 1928 had an attack of acute pain in upper abdomen which pain required morphine to quiet her. This attack was followed by jaundice and clay colored stools. One month later had another similar attack this attack being accompanied by emesis the pain was severe and across the upper abdomen beneath the costal edge. This attack was also followed by jaundice and clay colored stools. Patient then went to a hospital where she had numerous duodenal drainages and x rays and nothing definite was found. Was put on a diet to which she adhered for six months. Since last November has had no acute attacks of pain but has had indefinite distress in upper abdomen belching and pain in left shoulder and arm which symptoms have persisted throughout. Her constipation is most obstinate moving only after resorting to cathartics.

Since her last confinement nine years ago has had hemorrhoids from

which she bleeds quite a bit. For the past three months has noticed that she becomes dyspneic upon going up stairs, or on any exertion.

Blood examination (11/19/29) Hemoglobin, 61 per cent, red blood cells, 3,960,000, white blood cells, 9100, color index, 79.

Polymorphonuclears, 51 per cent; small monoculars, 6 per cent, eosinophils, 5 per cent.

Blood chemistry practically normal.

Urine essentially negative.

Gastrointestinal x-ray by Dr. Farrell revealed no evidence of organic disease of any portion of the gastro-intestinal tract. The gallbladder gave a normal response to the Graham test. The only abnormality was tenderness in the cecal region which was associated with a visibly fixed appendix.

There was copious bleeding with nearly every bowel evacuation. The skin and mucous membranes were pale. Digital examination of the anal region revealed large internal hemorrhoids. Operation December 5, 1929.

Nitrous oxide-oxygen anesthesia.

The hemorrhoids were removed by the clamp and cautery method. She left the hospital on December 15, 1929, with no more bleeding from the bowels.

She gained color, strength, and weight and was quite comfortable until January 23, 1930, when she was suddenly seized with severe generalized abdominal pain. The pain was paroxysmal, cramplike, and radiated to the back and shoulders. She vomited all liquids and food, there were no bowel movements after the onset of pain.

She was readmitted to the hospital on January 26, 1930. The abdominal pain was constant with paroxysmal exacerbations. The abdomen was distended, peristalsis was hyperactive with a high-pitched note. There was a sausage-shaped mass extending from 2 inches to the right of the umbilicus upward toward the left for a distance of 10 cm. The mass was freely movable. The vomitus consisted of intestinal contents.

Pulse 98, temperature 100 F.

Diagnosis Acute intestinal obstruction.

Operation—January 26, 1930 Nitrous oxide-oxygen-ether anesthesia.

The abdomen was opened through a midline incision below the umbilicus. There was an excess of clear peritoneal fluid. An intussusception of the small bowel was found, apparently of the lower jejunum and upper ileum. The invaginated bowel was easily reduced, and in so doing approximately 100 cc of dark, foul-smelling fluid escaped from the encasing sheath. There was an opening in the intussusception 1.5 cm in diameter, with sharply defined punched-out margins, probably due to gangrene. It was through this opening that the fluid had escaped. The defect was closed with two rows of catgut sutures. There were five other gangrenous areas which had not perforated, the serosa had not yet given away. One of these areas was 6 cm long. All of these were infolded with catgut. Within the lumen of the intussusception was found a polyp which had to be removed through an incision as it was too far from the opening or the other gangrenous areas to utilize for its removal. Many of the mesenteric veins were thrombosed. Forty cm of the gut had invaginated.

The gallbladder and appendiceal regions were not explored. The oper-

ative field was carefully wiped with moist sponges and the abdomen closed without drainage

Smears from operative field showed many pus cells many gram positive cocci

Culture *Staphylococcus albus* *Bacillus coli*

The abdominal wound became infected but healed in eighteen days her recovery otherwise was satisfactory

H stolog examination by Dr B L Crawford

Specimen consists of a nodular mass of soft yellowish red tissue measuring 1½ cm in diameter On section the tissue cuts with resistance the cut surface is gray and homogeneous

Formal n fixation

Routine technic

H stology The small mass of tissue is partially covered by a glandular mucosa resting upon a fibrous tissue base There is a rather marked inflammatory reaction on the mucous surface but there does not seem to be any marked overgrowth of the epithelium

Diagnosis Glandular polyp of the ileum

Comment—It is possible that this patient's abdominal symptoms which she had for two years prior to the operation were due to the polyp Our notes above give symptoms which are strongly suggestive of gallstones She has not had any similar attacks since the operation We should have examined the gallbladder before attending to the intussusception After the escape of the foul fluid it seemed unwise to examine parts or structures not involved We should have examined the cecal region for evidence of an appendix The x ray definitely showed a structure which one would recognize as the appendix although this organ was removed in 1911 by a most able surgeon (History given by patient but not verified by surgeon's records)

Perhaps the most common cause of intestinal obstruction is a band of adhesion in a patient who has had an abdominal operation This was our preoperative diagnosis

There are four chief varieties of intussusception

(1) Ileocolic (2) ileocecal (3) colic, (4) ileal The ileal, in which the small intestine alone is involved is comparatively infrequent Polypus and Meckel's diverticulum may be causative factors

If one finds difficulty in effecting complete reduction of the invaginated bowel due to the marked edema of the encasing

sheath and the inner tube, it can be greatly facilitated by the method of H. P. Brown (*Annals of Surgery*, 81, 637, 1925). He incises the intussusciens with blunt-pointed scissors relieving the constriction, which leaves a longitudinal wound to be closed. Occasionally this fails and a resection must be done.

CLINIC OF DRs ROBERT H IVY AND LAWRENCE CURTIS

FROM THE HOSPITAL OF THE GRADUATE SCHOOL OF MEDICINE
UNIVERSITY OF PENNSYLVANIA

COMPLICATED FRACTURES OF THE MANDIBLE

THE means suggested for bringing about reduction and fixation of fractures of the mandible have been many the most satisfactory being those which indirectly act on the bone fragments by appliances attached to the teeth to hold the latter in their normal relationships. We have demonstrated to our own satisfaction the superiority of wire ligatures and arches over the various forms of interdental splints for the great majority of cases. One great advantage of these methods is that they can be employed by the general surgeon in emergencies without recourse to the dental specialist. The general surgeon may feel that the details of treatment of fractures of the jaws do not concern or interest him. But as long as cases are admitted to his service in the hospital it is his responsibility to see that they receive proper treatment either by himself or by someone delegated by him who understands the problem. The haphazard way in which these cases are frequently handled at present is often a cause of permanent crippling of the function of the jaw unless correction is undertaken by measures requiring many additional months of treatment.

The routine methods of fixation have been described in previous publications^{1, 2} and will be briefly summarized here. They are not original but have been adapted from those described by Gilmer³ Sauer⁴ and others.

The necessary instruments are to be found in any hospital and consist of a pair of strong hemostatic forceps a pair of short

nosed scissors, and a tenaculum or Backhaus towel clamp. It is also advisable to have a pair of dental dressing pliers. The wire used should be of such a size that it will pass freely through the spaces at the necks of the teeth, and flexible, yet possessed of considerable tensile strength. Of all the various kinds of wire that we have tried, and there have been many, 24-gauge soft brass wire has been the most satisfactory. This is obtainable at any dental supply house or at a hardware or 5 and 10 cent store. The other necessary material is several 5-inch lengths of half-round German silver arch wire, 2 mm. in width, also ob-

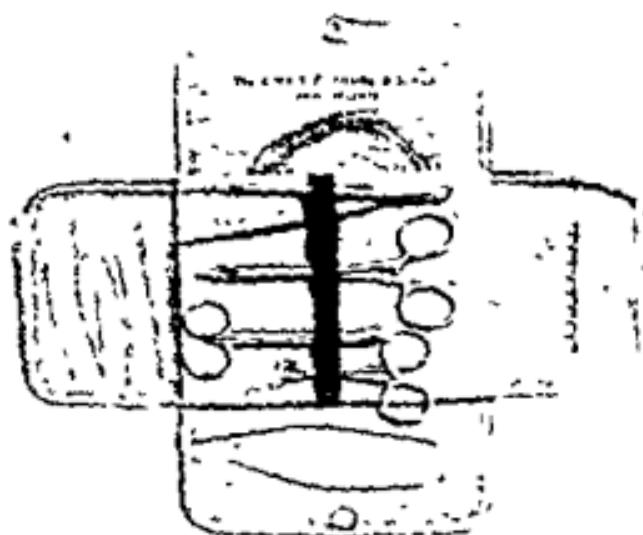

Fig. 575.—Pocket fracture kit containing instruments and materials required for treatment of fractures of mandible

tainable at dental supply houses. Figure 575 shows a convenient pocket case containing the instruments and materials required

Two methods are employed according to conditions encountered in individual cases.

Method 1.—This is applicable in most of the cases, but requires that there be pairs of adjoining teeth available in several parts of the mouth. It consists briefly in fastening 6-inch strands of the brass wire with an eyelet made at the middle of each strand, around the necks of the premolars on both sides of

upper and lower jaws the upper central incisors and the four lower incisors and joining these three pairs of eyelet wires with three single wires passed through the eyelets and the ends twisted



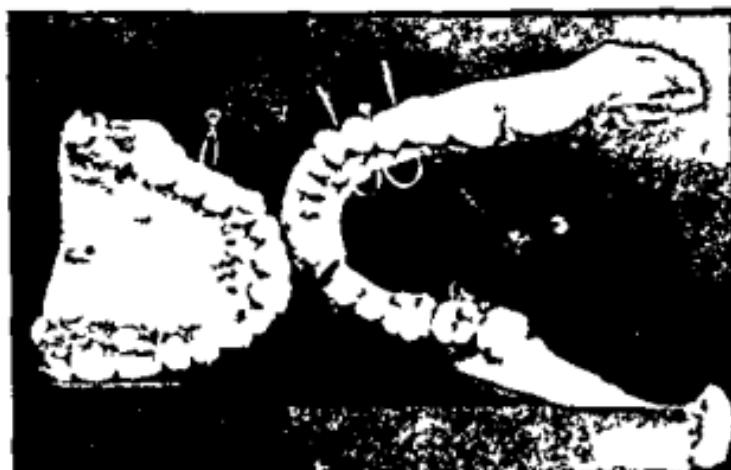

Fig 576—Showing method of passing eyelet wires between and around premolar teeth



Fig 577—Eyelet wires attached to upper and lower premolar teeth. One end of wire is passed through projecting eyelet before twisting ends together to give more secure fixation

together after the teeth have been brought into proper occlusion. Details will be best appreciated by referring to the illustrations (Figs 576-581)

Method 2.—In case the teeth are not sufficient in number and stability for direct application of eyelet wires, we employ the German silver arch wire. This is moulded to conform to the

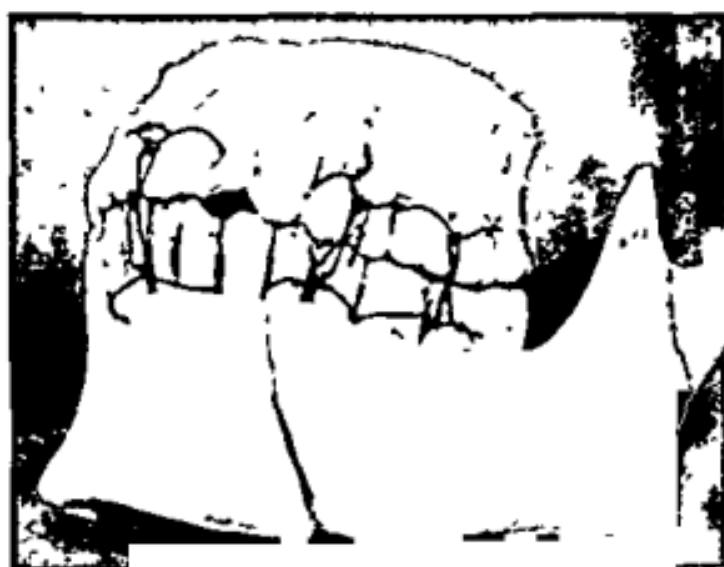

Fig. 578—Upper and lower pairs of eyelets connected by tie wires, which when tightened reduce fracture and fix teeth in occlusion

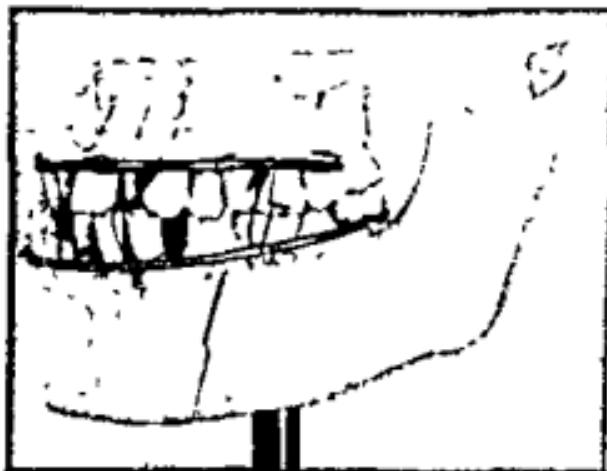

Fig. 579—Half-round German silver arch bars attached to upper and lower teeth, and connected by tie wires

vestibular surfaces of the teeth and attached to the latter with brass wire ligatures. A similar arch is applied to the upper teeth and the upper and lower arches are connected by the finer brass

tie wires (Fig. 579). In cases of fracture with considerable displacement, it is often advisable to place a separate half round arch on the teeth of each mandibular segment, until complete reduction has been obtained. Then, when all of the lower teeth come into occlusion with the upper teeth, the separate arch wires can be replaced by a single arch embracing the teeth of all segments. In cases of marked displacement, gradual reduction can be obtained by elastic traction on individual segments by small rubber bands passed over the ends of the brass wires which fasten the arches to the teeth—these elastics running in the desired



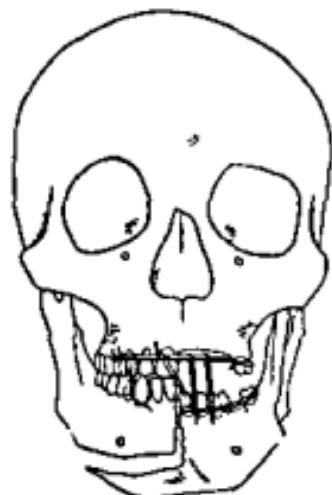

Fig. 580—Gradual reduction of depressed fragment by rubber bands connecting upper and lower arch bars



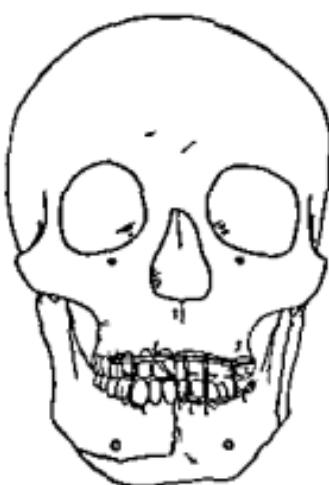

Fig. 581—Replacement of rubber bands by brass tie wires after reduction

direction of pull from the lower to the upper arch. When reduction has been completed after a few days by the rubber bands, they can be discarded and the upper and lower teeth fixed in occlusion with brass tie wires (Figs. 580-581). The arch wire method is more difficult and takes more time to apply than the eyelet method so we employ the former when the latter is not applicable. In some cases a combination of the two methods is used—the eyelets on one jaw and the arch wire on the other.

At least 90 per cent of all fractures of the mandible regardless of their location can be successfully treated by the methods described above. Certain cases occur, however, in which modi-

fications or additions become necessary. Nearly all of these complications are due to absence of teeth from the mandible or from the maxilla. Before taking up these special cases, we wish to consider briefly fractures through the neck of the condyle, which, according to some writers, are to be regarded as complicated cases, but which we do not, as a rule, place in that category. There seems to be a general feeling that when the head of the condyle is displaced at the time of fracture, unless something radical is done to replace the head, dire results such as ankylosis and deformity will follow. Hence, the proposed open operations of Silverman⁵ and Aison⁶. That displacement of the head of the condyle is not rare in these fractures is shown by the fact that in 5 cases recently seen the head was drawn forward and inward by the external pterygoid muscle in 3. None of these cases had an open operation, either intraoral or extraoral, none had any special manipulation to put the condyle back in position, and all recovered with good function, without ankylosis or deformity. For several years we have successfully treated all cases, with or without displacement of the head of the condyle, where it has been possible to restore immediately the normal occlusion of the teeth, by the usual method of fastening the upper and lower teeth in occlusion for three to five weeks, and have never seen a case result in ankylosis. Occasionally, where there is considerable shortening of the affected side, with marked deviation of the teeth to that side, it is of advantage to interpose between the upper and lower molar teeth on that side, a piece of base-plate gutta percha or dental impression compound before fastening the teeth together. This will tend to restore the normal length of the jaw on the fractured side. In cases where the teeth cannot be immediately brought into occlusion, gradual reduction by intermaxillary elastic traction will quickly bring about the desired result. It may be safely stated that ankylosis follows injuries to this region only when the fracture involves the joint surfaces, especially in young children, or in compound fractures with suppuration in or about the joint. In the ordinary cases, we regard operative interference as unwarranted and many times harmful.

Among the commonest cases requiring special consideration where the ordinary methods of fixation must be modified are

1 Fracture in molar or premolar region with long edentulous posterior fragment

2 Fracture in molar or premolar region with teeth in posterior fragment but no opposing teeth in upper jaw

3 Fracture of edentulous or almost edentulous mandible

4 Fracture of mandible with edentulous upper jaw

5 Comminuted fracture at symphysis with loss of incisor teeth and bone

1 Fracture in Molar or Premolar Region with Long Edentulous Posterior Fragment—One of the commonest difficulties met with in the treatment of fracture of the mandible is the control of a long edentulous posterior fragment. In a fracture behind the last existing tooth if this be the second or third molar the posterior fragment requires no fixation as a rule. If the teeth of the lower jaw are brought in proper occlusion with those of the upper and held there the short posterior fragment although it may be slightly out of position can be disregarded so long as union occurs with good occlusion of the teeth. On the other hand if the last existing tooth is a first molar or a premolar and the fracture is just posterior to this making a long edentulous posterior fragment the latter will be pulled upward and sometimes inward by the elevator muscles until the overlying soft tissues meet the occlusal surfaces of the upper molar teeth and there is a concavity in the external contour of the face. If union of the fracture occurs in this position the normal space between the upper and lower jaws in this region will be obliterated with attendant difficulties in bringing about a good occlusion with artificial dentures. We have tried the interposition of metal vulcanite or other material in the mouth to keep down the elevated fragment but this frequently produces marked irritation or even pressure necrosis of the sensitive gum tissue. One of the most satisfactory ways of overcoming this upward and inward displacement is as follows. Through a small skin incision the angle of the mandible on the fractured side is exposed and a hole drilled through it for the passage of a 24 gauge brass wire.

sifications or additions become necessary. Nearly all of these complications are due to absence of teeth from the mandible or from the maxilla. Before taking up these special cases, we wish to consider briefly fractures through the neck of the condyle, which, according to some writers, are to be regarded as complicated cases, but which we do not, as a rule, place in that category. There seems to be a general feeling that when the head of the condyle is displaced at the time of fracture, unless something radical is done to replace the head, dire results such as ankylosis and deformity will follow. Hence, the proposed open operations of Silverman³ and Aison⁴. That displacement of the head of the condyle is not rare in these fractures is shown by the fact that in 5 cases recently seen the head was drawn forward and inward by the external pterygoid muscle in 3. None of these cases had an open operation, either intraoral or extraoral, none had any special manipulation to put the condyle back in position, and all recovered with good function, without ankylosis or deformity. For several years we have successfully treated all cases, with or without displacement of the head of the condyle, where it has been possible to restore immediately the normal occlusion of the teeth, by the usual method of fastening the upper and lower teeth in occlusion for three to five weeks, and have never seen a case result in ankylosis. Occasionally, where there is considerable shortening of the affected side, with marked deviation of the teeth to that side, it is of advantage to interpose between the upper and lower molar teeth on that side, a piece of base plate gutta percha or dental impression compound before fastening the teeth together. This will tend to restore the normal length of the jaw on the fractured side. In cases where the teeth cannot be immediately brought into occlusion, gradual reduction by intermaxillary elastic traction will quickly bring about the desired result. It may be safely stated that ankylosis follows injuries to this region only when the fracture involves the joint surfaces, especially in young children, or in compound fractures with suppuration in or about the joint. In the ordinary cases, we regard operative interference as unwarranted and many times harmful.

Among the commonest cases requiring special consideration where the ordinary methods of fixation must be modified are

1 Fracture in molar or premolar region with long edentulous posterior fragment

2 Fracture in molar or premolar region with teeth in posterior fragment but no opposing teeth in upper jaw

3 Fracture of edentulous or almost edentulous mandible

4 Fracture of mandible with edentulous upper jaw

5 Comminuted fracture at symphysis with loss of incisor teeth and bone

1 Fracture in Molar or Premolar Region with Long Edentulous Posterior Fragment—One of the commonest difficulties met with in the treatment of fracture of the mandible is the control of a long edentulous posterior fragment. In a fracture behind the last existing tooth if this be the second or third molar the posterior fragment requires no fixation as a rule. If the teeth of the lower jaw are brought in proper occlusion with those of the upper and held there the short posterior fragment although it may be slightly out of position can be disregarded so long as union occurs with good occlusion of the teeth. On the other hand if the last existing tooth is a first molar or a premolar and the fracture is just posterior to this making a long edentulous posterior fragment the latter will be pulled upward and sometimes inward by the elevator muscles until the overlying soft tissues meet the occlusal surfaces of the upper molar teeth and there is a concavity in the external contour of the face. If union of the fracture occurs in this position the normal space between the upper and lower jaws in this region will be obliterated with attendant difficulties in bringing about a good occlusion with artificial dentures. We have tried the interposition of metal vulcanite or other material in the mouth to keep down the elevated fragment but this frequently produces marked irritation or even pressure necrosis of the sensitive gum tissue. One of the most satisfactory ways of overcoming this upward and inward displacement is as follows. Through a small skin incision the angle of the mandible on the fractured side is exposed and a hole drilled through it for the passage of a 24 gauge brass wire.

sifications or additions become necessary. Nearly all of these complications are due to absence of teeth from the mandible or from the maxilla. Before taking up these special cases, we wish to consider briefly fractures through the neck of the condyle, which, according to some writers, are to be regarded as complicated cases, but which we do not, as a rule, place in that category. There seems to be a general feeling that when the head of the condyle is displaced at the time of fracture, unless something radical is done to replace the head, dire results such as ankylosis and deformity will follow. Hence, the proposed open operations of Silverman³ and Aison⁴. That displacement of the head of the condyle is not rare in these fractures is shown by the fact that in 5 cases recently seen the head was drawn forward and inward by the external pterygoid muscle in 3. None of these cases had an open operation, either intraoral or extraoral, none had any special manipulation to put the condyle back in position, and all recovered with good function, without ankylosis or deformity. For several years we have successfully treated all cases, with or without displacement of the head of the condyle, where it has been possible to restore immediately the normal occlusion of the teeth, by the usual method of fastening the upper and lower teeth in occlusion for three to five weeks, and have never seen a case result in ankylosis. Occasionally, where there is considerable shortening of the affected side, with marked deviation of the teeth to that side, it is of advantage to interpose between the upper and lower molar teeth on that side, a piece of base-plate gutta percha or dental impression compound before fastening the teeth together. This will tend to restore the normal length of the jaw on the fractured side. In cases where the teeth cannot be immediately brought into occlusion, gradual reduction by intermaxillary elastic traction will quickly bring about the desired result. It may be safely stated that ankylosis follows injuries to this region only when the fracture involves the joint surfaces, especially in young children, or in compound fractures with suppuration in or about the joint. In the ordinary cases, we regard operative interference as unwarranted and many times harmful.

Among the commonest cases requiring special consideration where the ordinary methods of fixation must be modified are

1 Fracture in molar or premolar region with long edentulous posterior fragment

2 Fracture in molar or premolar region with teeth in posterior fragment but no opposing teeth in upper jaw

3 Fracture of edentulous or almost edentulous mandible

4 Fracture of mandible with edentulous upper jaw

5 Comminuted fracture at symphysis with loss of incisor teeth and bone

1 Fracture in Molar or Premolar Region with Long Edentulous Posterior Fragment—One of the commonest difficulties met with in the treatment of fracture of the mandible is the control of a long edentulous posterior fragment. In a fracture behind the last existing tooth, if this be the second or third molar, the posterior fragment requires no fixation as a rule. If the teeth of the lower jaw are brought in proper occlusion with those of the upper and held there the short posterior fragment although it may be slightly out of position can be disregarded so long as union occurs with good occlusion of the teeth. On the other hand, if the last existing tooth is a first molar or a premolar, and the fracture is just posterior to this making a long edentulous posterior fragment the latter will be pulled upward and sometimes inward by the elevator muscles until the overlying soft tissues meet the occlusal surfaces of the upper molar teeth and there is a concavity in the external contour of the face. If union of the fracture occurs in this position, the normal space between the upper and lower jaws in this region will be obliterated with attendant difficulties in bringing about a good occlusion with artificial dentures. We have tried the interposition of metal, vulcanite or other material in the mouth, to keep down the elevated fragment but this frequently produces marked irritation or even pressure necrosis of the sensitive gum tissue. One of the most satisfactory ways of overcoming this upward and inward displacement is as follows. Through a small skin incision, the angle of the mandible on the fractured side is exposed and a hole drilled through it for the passage of a 24 gauge brass wire.

The wire emerges through the skin wound and is connected by means of a heavy elastic band to a hook on a plaster-of-paris head cap, so placed that sufficient downward and backward traction will be made on the edentulous bone fragment to overcome the upward muscular pull and hold it down and out in satisfactory position. The wire produces no untoward irritation in the soft tissues and may be allowed to remain for several weeks. A very satisfactory and comfortable plaster-of-paris head cap has been described by Scogin.¹ The materials necessary for its construction are:

1. Tubular stockinette, 3 inches by 2 feet.
2. Narrow gauze bandage, 1 foot.
3. Adhesive plaster, 1 inch wide.
4. Orthopedic felt, 4 strips, $1\frac{1}{2}$ by 6 inches
5. Plaster-of-paris bandages, $2\frac{1}{2}$ inches wide.
6. Traction appliances. Leather straps and buckles, hooks, loops, etc., as indicated. Hooks can very conveniently be made from an ordinary wire coat hanger.

Construction steps (Figs. 582-585):

1. Seat patient in straight backed chair without head rest, and drape with sheet



Fig. 582.—Construction of plaster-of-paris head cap. Application of first layer of stockinette, and tying with bandage at top of head

2 Clip hair on men if the case is to require lengthy fixation—otherwise not considered necessary. Have women braid hair and arrange in loose coil on top of head



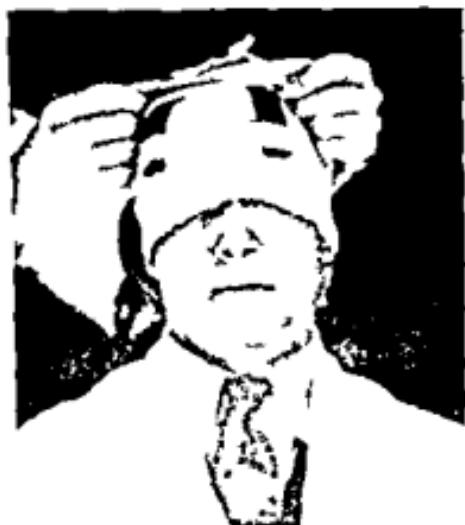

Fig. 583.—Application of strips of orthopedic felt in four quadrants and drawing down of second layer of stockinette leaving felt strips between two layers.



Fig. 584. Incorporation of tract on appliances in plaster of Paris bandage.

3 Apply one end of stockinette over head to a point 2 inches below border outline of finished head cap

4 Tie gauze bandage loosely around stockinette at top of

head, cut slit in stockinette, and push tied ends of bandage through to inside. This is done so that stockinette may be tightened during later treatment if necessary.

5 Cut and adjust felt strips one in each quadrant of head. Fasten in place on stockinette with adhesive plaster.

6 Pull free end of stockinette down over head and trim just short of the first layer. Felt strips are now between layers of stockinette. There is a small opening at top of head in which ends of gauze bandage are found.

7. Apply wet plaster-of-paris bandage over stockinette, smoothing into place.



Fig. 585.—Head cap completed with traction by elastic band and wire through posterior fragment of mandible.

8 Turn up both layers of stockinette to form lower border of cap, plastering smoothly into bandage.

9 Fit traction appliances as indicated for case. These must be so placed as to deliver the correct directional force for the individual case.

10. Apply second plaster bandage, working well around and over traction appliances to hold them firmly in place. The lower $\frac{1}{2}$ inch of stockinette is left exposed to produce a smooth rounded border.

The finished margins of the head cap should extend

1 Occipital region Well over the external occipital protuberance

2 Mastoid region As close as possible to the ears but not encroaching upon them

3 Temporal region To about the zygomatic arch

4 Frontal region Care must be exercised in freeing forehead to about 1 inch above eyebrow line

In utilizing the head cap for control of the long edentulous posterior fragment of the mandible a piece of coat hanger wire is embedded in the plaster so that its projecting end curved backward to form a hook emerges just posterior to and below the ear. After connecting this with the elastic band to the wire passing through the bone the larger mandibular fragment is fixed by connecting the lower to the upper teeth with eyelets or arches in the usual manner

2 Fracture in Molar or Premolar Region with Teeth in Posterior Fragment, but no Opposing Teeth in Upper Jaw — Here the same tendency exists for the posterior teeth to ride up out of position and it can be treated in exactly the same manner as the previous case

3 Fracture of Edentulous or Almost Edentulous Mandible — Many cases of fracture of the mandible where no teeth are present require no special fixation other than a head bandage because exact realignment of fragments is not so important as in cases with teeth present since minor displacements can be compensated for in the artificial dentures. With marked displacement however positive fixation of some kind is desirable. We do not recommend in recent fractures wire sutures through the bone or metallic plates screwed into the bone across the fracture line. Sufficient rigidity is seldom obtained by these methods and infection nearly always occurs. We have found *circumferential wiring* as first advocated by G. V. Black⁴ to be the most satisfactory means of fixation in the edentulous cases and it is often very useful in conjunction with intraoral splints or artificial dentures where the teeth are too few or too insecure to afford attachment for wire ligatures. Where circumferential wiring is

to be used, a vulcanite splint is first made like a saddle, to cover the lower alveolar ridge, extending well on each side of the fracture. Or if the patient, as is frequently the case, has an artificial denture, this may serve the purpose of a splint. An incision $\frac{1}{2}$ inch long is made through the skin to the lower border of one of the fragments, and a small curved antrum trocar and cannula are passed up through the incision close to the inner surface of the bone until the mucous membrane of the mouth is pierced. The trocar is then removed, and one end of a 24 gauge brass wire is



Fig. 586.—Fixation of bilateral fracture of almost edentulous mandible by three circumferential wires tied over artificial denture

threaded through the cannula. The cannula is withdrawn, leaving one end of the wire passing into the mouth on the lingual side of the bone and the other end emerging from the skin incision. The trocar and cannula are then passed downward from the mouth at a corresponding point on the vestibular side of the bone, to emerge at the original skin opening. The other end of the brass wire is then passed up the cannula into the mouth and the cannula withdrawn. The wire now embraces the bone with

its ends projecting into the mouth. The ends of the wire are twisted over the splint or denture so that the bone fragment is drawn up snugly in contact with the splint. Another wire is similarly passed around the other fragment and twisted over the splint (Fig. 586). The circumferential wires are well tolerated and may be maintained for several weeks, the skin incisions frequently closing without suppuration. In a recent case we have combined the circumferential wiring with a plaster-of-paris head cap. The patient completely edentulous in both jaws had a bilateral fracture of the mandible with falling back of the tongue.



Fig. 587.—Holding chin fragment forward in edentulous patient with bilateral fracture by means of circumferential wires attached to head cap.

which interfered with deglutition and respiration. Two circumferential wires were passed around the chin fragment, the ends emerging through the skin incisions and fastened to a heavy wire bar extending downward in front of the face from a plaster head cap (Fig. 587). By this means the chin was held in a forward position relieving the breathing and swallowing and allowed union of the fractures in satisfactory position.

4. Fracture of Mandible with Edentulous Upper Jaw—
If the fracture is in the line of the teeth with little displacement

a single arch bar embracing the lower teeth usually gives sufficient fixation. But if there is great tendency to displacement, or if the fracture is posterior to the teeth, support must be obtained elsewhere. If the patient has an upper artificial denture, this may be made to serve for attachment of wires from the lower teeth by drilling holes through it. Or circumferential wiring of the fragments may here prove useful. In one case of fracture through the neck of the condyle, with lateral deviation of the jaw, correction was brought about by elastic traction from a plaster head cap on an arch wire fastened to the anterior teeth (Fig. 588)



Fig. 588.—Lateral traction from head cap to correct deviation due to fracture through neck of left condyle. Upper jaw edentulous.

5. Comminuted Fracture of Symphysis, with Loss of Incisor Teeth.—These are among the most difficult mandibular fractures to maintain in position. There is a strong pull of the mylohyoid muscles toward the median line, resulting in marked narrowing of the lower jaw so that the gap normally occupied by the incisor teeth is closed and the line of the lower teeth farther back on each side is within that of the upper teeth. If union occurs in this position, the function of mastication by the remaining sound teeth is crippled, and cannot be restored by artificial dentures. This tendency to contracture persists sometimes for several months, and if great vigilance is not observed will resist efforts to overcome it. The ordinary eyelet method of

wiring, even though the remaining upper and lower teeth are good, usually gives insufficient purchase to maintain correct position. If seen early, when the two sides are easily reducible to their full width, fixation by upper and lower arch bars may suffice. But if the tendency to narrowing of the space is noted additional means of maintaining the full width of the lower jaw must be applied. A satisfactory and simple way of attaining this end is a modification of that of Schellhorn.⁹ Separate arch bars are applied to each half of the mandible. The anterior ends of the two bars are left long enough to overlap each other across the gap. Each end is bent to form a hook, and a small rubber

Fig. 589.—Separation of fragments by elastic tract on in comminuted fracture of symphysis of mandible

band around the two hooked ends exerts force on each fragment away from the median line (Figs. 589 and 590). The lower teeth are also connected with the upper by wire ligatures passed around the arches. After full reduction has been obtained the space can be maintained by fitting a small block of wood between the teeth of each fragment. Irritation must be continued in these cases for at least eight weeks and frequently longer until consolidation is complete.

By the application of the principles here described, most of the problems of fixation of fractures of the mandible can be solved. We do not attempt to enlarge upon any other problems arising

in connection with fractures, such as infection, hemorrhage, care of the soft tissues, etc., all of which have to be taken into consideration, but with which the surgeon is more familiar.



Fig. 590.—Appliance in mouth of patient

BIBLIOGRAPHY

† The D. H. S. — C. 1926 and 1927

139

- 5 Silverman, S. L. *Dental Cosmos*, 1925, **lvii**, 876
- 6 Aison, E. L. *Dental Cosmos*, 1926, **lviii**, 93
- 7 Scogin, C. W. *Internat Jour Ortho, Oral Surg and Rad.*, 1928, **xiv**, 526
- 8 Gilmer, T. L. *Lectures on Oral Surgery*, Chicago, 1901
- 9 Schellhorn. See Shröder, *Handbuch der Zahnartzl Chirurg Verbände und Prothesen*, Berlin, 1911

NEUROSURGICAL CLINIC OF DR. TEMPLE FAY

TEMPLE UNIVERSITY HOSPITAL

THE MANAGEMENT OF TUMORS OF THE POSTERIOR FOSSA BY THE TRANSTENTORIAL APPROACH

With the perfection of the neurosurgical technic and the improvement in the methods of removing intracranial tumor masses the greatest problem still entails the adequate control of intracranial pressure

The successful outcome of the case no longer depends upon the fortuitous removal of a tumor but directly upon the post operative treatment and ability to manage disturbances in cerebrospinal fluid pressure. Attention has been directed to ward the control and relief of pressure during the preoperative stage of study as well as its careful regulation throughout the ensuing days following the surgical procedure

Here we are faced with the mechanics of edema and cerebro spinal fluid obstruction and the solution of the problem lies in the control of these factors

The postoperative results are largely dependent upon this fact as well. Only too frequently do we find cases where following the successful removal of a tumor or adequate decom pression intracranial pressure continues. Optic atrophy, with blindness sometimes ensues or herniation of the brain which not only destroys the remaining cortical tissues but produces an unsightly and disfiguring appearance. Neurosurgeons are familiar with the fact that certain types of tumors are not only easily removed but are followed by satisfactory adjustments of intracranial pressure. The situation and the size of the tumor may frequently determine the question of postoperative recovery and the reestablishment of normal intracranial pressure. It is necessary to have in mind the details of the cerebrospinal

fluid circulation and the pathways of this fluid from its origin to its points of elimination, in order to satisfactorily adjust the operative procedure in respect to the final intracranial phenomena.

Cerebrospinal fluid is elaborated for the most part by the choroid plexus of the third and fourth ventricles. A certain amount of the fluid passes in and out of the capillary network throughout the nervous system. The ebb and flow of this fluid has much to do with the actual edema, but is only a part of the volume of fluid produced per day, represented by these highly vascular membranes which dialyze blood plasma into the subarachnoid spaces.

The fluid formed within the ventricles finds an outlet into the cisterna magna and the cisterna pontis in the posterior fossa. The field of absorption is at the present time greatly disputed.

The work of Weed indicates that the major portion of this subarachnoid fluid finds its escape into the large dural sinuses by means of the pacchionian bodies. Winkelman's observations would confirm the close association between the pathology of these structures and definite clinical groups associated with increased collections of fluid due to obstruction of these pacchionian outlets. On the other hand, Dandy holds the view of absorption into the large cortical veins, while Hassin emphasizes the pathways of escape through the perivascular and perineural spaces, especially along the cranial and spinal nerve trunks.

It is probable that all of these mechanisms play a part in the elimination of cerebrospinal fluid, and certain it is that its return into the venous system must be accomplished by a method of filtration whether through the pacchionian bodies and subarachnoid villi, cortical veins, or perivascular and perineural spaces. In all probability Weed's and Hassin's views are complementary mechanisms of this system. A certain proportion of fluid leaves gradually by the physiologic permeability of capillary membranes and venous channels. Compensatory mechanisms exist in which the subarachnoid villi play an important rôle in the case of increases in fluid accumulations and rapid elimination when pressure and volume changes require compensation within the "closed" confines of the skull.

The recent observations by means of encephalography seem to bear out Weed's point of view that the large dural sinuses especially the longitudinal sinus in the region of the vertex is a most important structure from the standpoint of cerebrospinal fluid elimination and therefore the pathways for fluid which permit its progress from the posterior fossa to the vertex over the frontoparietal areas of the brain become of vital interest from the standpoint of the neurosurgical solution of intracranial pressure when tumors or lesions obstruct the progress of the fluid to its important points of elimination.

Tumors of the posterior fossa especially those of the cerebellopontile angle obstruct the pathway for fluid in two ways either directly or indirectly. The aqueduct of Sylvius and the outlets of the fourth ventricle are sometimes obliterated by compression or the lesion situated in the cerebellopontile angle may close the cisterna pontis on one side and displace the pons against the edge of the incisura of the tentorium thus obstructing the opposite pathway.

In order that fluid from the posterior fossa may reach the middle fossa on its way to the vertex it must pass through the narrow cisterna pontis. The tentorium divides the middle from the posterior fossa in such a way that only a small space is present anteriorly and on the lateral aspects of the pons to permit subarachnoid fluid to reach the cisterna chiasmatis above. No fluid passes normally over the posterior surfaces of the cerebellum. Hence comparatively small tumors in the cerebellopontile angle may produce a serious block of the fluid pathways and are associated with rapid rise in intracranial pressure, choked disks and hydrocephalic changes confined to the lateral third and fourth ventricles. The pressure phenomena may not arise until the tumor has reached sufficient size to interrupt physiologic continuity between the posterior fossa and the middle fossa. Clinically we find rapid swelling of the disk and uniform dilatation of the ventricles with such a lesion. A similar picture is presented by cerebellar tumors, abscesses and tumors of the fourth ventricle which obstruct the aqueduct of Sylvius and the foramina of Magendie and Luschka excepting that the block

fluid circulation and the pathways of this fluid from its origin to its points of elimination, in order to satisfactorily adjust the operative procedure in respect to the final intracranial phenomena.

Cerebrospinal fluid is elaborated for the most part by the choroid plexus of the third and fourth ventricles. A certain amount of the fluid passes in and out of the capillary network throughout the nervous system. The ebb and flow of this fluid has much to do with the actual edema, but is only a part of the volume of fluid produced per day, represented by these highly vascular membranes which dialyze blood plasma into the subarachnoid spaces.

The fluid formed within the ventricles finds an outlet into the cisterna magna and the cisterna pontis in the posterior fossa. The field of absorption is at the present time greatly disputed.

The work of Weed indicates that the major portion of this subarachnoid fluid finds its escape into the large dural sinuses by means of the pacchionian bodies. Winkelman's observations would confirm the close association between the pathology of these structures and definite clinical groups associated with increased collections of fluid due to obstruction of these pacchionian outlets. On the other hand, Dandy holds the view of absorption into the large cortical veins, while Hassin emphasizes the pathways of escape through the perivascular and perineural spaces, especially along the cranial and spinal nerve trunks.

It is probable that all of these mechanisms play a part in the elimination of cerebrospinal fluid, and certain it is that its return into the venous system must be accomplished by a method of filtration whether through the pacchionian bodies and subarachnoid villi, cortical veins, or perivascular and perineural spaces. In all probability Weed's and Hassin's views are complementary mechanisms of this system. A certain proportion of fluid leaves gradually by the physiologic permeability of capillary membranes and venous channels. Compensatory mechanisms exist in which the subarachnoid villi play an important rôle in the care of increases in fluid accumulations and rapid elimination when pressure and volume changes require compensation within the "closed" confines of the skull.

The recent observations by means of encephalography seem to bear out Weed's point of view that the large dural sinuses especially the longitudinal sinus in the region of the vertex is a most important structure from the standpoint of cerebrospinal fluid elimination and therefore the pathways for fluid which permit its progress from the posterior fossa to the vertex over the frontoparietal areas of the brain become of vital interest from the standpoint of the neurosurgical solution of intracranial pressure when tumors or lesions obstruct the progress of the fluid to its important points of elimination.

Tumors of the posterior fossa especially those of the cerebellopontile angle obstruct the pathway for fluid in two ways either directly or indirectly. The aqueduct of Sylvius and the outlets of the fourth ventricle are sometimes obliterated by compression or the lesion situated in the cerebellopontile angle may close the cisterna pontis on one side and displace the pons against the edge of the incisura of the tentorium thus obstructing the opposite pathway.

In order that fluid from the posterior fossa may reach the middle fossa on its way to the vertex it must pass through the narrow cisterna pontis. The tentorium divides the middle from the posterior fossa in such a way that only a small space is present anteriorly and on the lateral aspects of the pons to permit subarachnoid fluid to reach the cisterna chiasmatis above. No fluid passes normally over the posterior surfaces of the cerebellum. Hence comparatively small tumors in the cerebellopontile angle may produce a serious block of the fluid pathways and are associated with rapid rise in intracranial pressure, choked disks and hydrocephalic changes confined to the lateral third and fourth ventricles. The pressure phenomena may not arise until the tumor has reached sufficient size to interrupt physiologic continuity between the posterior fossa and the middle fossa. Clinically we find rapid swelling of the disk and uniform dilatation of the ventricles with such a lesion. A similar picture is presented by cerebellar tumors, abscesses and tumors of the fourth ventricle which obstruct the aqueduct of Sylvius and the foramina of Magendie and Luschka excepting that the block

is twofold: direct obstruction of the fourth ventricle and its outlets, as well as the aqueduct itself.

The removal of a tumor of the cerebellopontile angle or even of the cerebellum is not always associated with a relief of pressure because of the failure to reestablish the fluid pathways to the middle fossa and the vertex. This is primarily due to the fact that the incisura produces a strangulation effect in the region of the pons, and the fluid pathways once obliterated may find difficulty in readjustment.

Operative procedures upon the cerebellum and cerebello-pontile angle have been confined for the most part to the mid-line suboccipital approach. Here the occipital bone is removed and approach to the angle made from the midline, passing beside the medulla, the tumor or lesion dealt with as the indications may require. In spite of the removal of the lesion there frequently follows cerebellar herniation through the dural opening left as a decompression. Continuation of the intracranial pressure and a gradual progressive loss of vision, as well as mentality, due to persisting internal hydrocephalus ensue. Frequent tapping of the ventricles or drainage of cystic collections, which cannot escape even though they reach the posterior fossa or spinal canal, clearly indicates that the pathways and areas devoted to fluid absorption over the cerebral hemispheres are required for its elimination.

The fault lies in the constricting and unyielding tentorial membrane which prevents the spinal fluid from reaching the middle fossa in the presence of distortion and tumor masses, and gives rise to herniation of the cerebellum and the over-accumulation of spinal fluid in the posterior fossa due to back pressure within the ventricles. After the progressive appearance of a cerebellar hernia, the continued pressure and oncoming blindness, the neurosurgeon is frequently required to do a sub-temporal decompression, as well, with little benefit. The patient is left with an unsatisfactory solution of the problem of intracranial pressure, disfiguring and fruitless decompression, as well as almost certain blindness.

In order to overcome the constricting influence of the ten-

tonium Dowman several years ago practiced cutting this structure from the incisura to the lateral sinus thereby releasing the cerebellar and posterior fossa and allowing a wide adjustment of brain structure with decompression into the middle fossa where the posterior approach had failed to adequately deal with the lesion.

When this method was followed by a subtemporal decompression cerebellar herniation was checked.

Naffziger devised an approach through the tentorium to reach the cerebellopontile angle lesions. This gave a method of approach from the upper aspect and at the same time decompressed the posterior fossa through the tentorium.

In this clinic we have attempted to combine the two procedures in one namely the former posterior fossa approach for cerebellar and cerebellopontile angle tumors and the tentorial approach of Naffziger in order to freely open the tentorium from the incisura to the lateral sinus and thus relieve the strangulation existing about the pons as well as to permit a decompression of the cerebellum.

At the same time the posterior fossa is exposed by this method and a direct approach to the angle can be made from the most advantageous position. A tumor of the cerebellopontile angle can be dealt with by this method in a most satisfactory manner because of the larger exposure which is permitted from above and below the possibility of elevation and rotation of the cerebellar hemisphere after the tentorium has been incised and the facility with which the lateral sinus may be ligated to permit a complete exposure of the entire cerebellar hemisphere when necessary.

It is possible by this method to advance as far as the posterior clinoid process to explore both the middle and posterior fossae on the side of operation as well as the pineal region and the vermis of the cerebellum. The reactions following this procedure with or without ligation of the lateral sinus have been less in my opinion than those of the midline suboccipital approach and the postoperative results in cases where the suboccipital approach had failed highly satisfactory.

In 2 cases reported in this series another neurosurgeon had attempted to reach the cerebellopontile angle tumors from the suboccipital approach and had found it impossible adequately to deal with the lesions or satisfactorily to relieve the intracranial pressure present, even though a liberal suboccipital decompression was allowed. Cases I and II in this series clearly indicate the advantage of the transtentorial approach in that not only was the tumor satisfactorily removed in each case, but with the division of the incisura and tentorium, a readjustment of the cerebrospinal fluid pathways and pressure promptly resulted. The reaction in both of these cases, even though in a critical state from the former operative procedure, clearly indicates the advantages of the transtentorial approach.

In the 5 cases presented, 2 were cerebellopontile angle tumors, 1, metastatic carcinoma involving the cerebellum and cerebellopontile angle, 1, an hemangioma of the angle, and 1 a case with midline fourth ventricle tumor that died on the eighth day due to a secondary hemorrhage of the pons following a fall from his bed.

One case was operated upon twice, the first stage clearly exposing a tumor that had proved "inoperable" two years previously. The vascularity of the lesion and its deep extension under the pons did not permit its removal on the first attempt. Seven days later the postoperative recovery was so satisfactory that reexploration was undertaken, the tumor removed, and its angiomatic capsule ligated. The tumor involved the vagus roots, pons, trigeminal roots, and the sigmoid sinus. The patient developed hyperthermia and vasomotor failure seven hours after operation, probably due to disturbance of pontile circulation. Respiratory rate and pulse rate remained undisturbed to the last without signs of medullary failure. Temperature rose to 107.5 F and no blood pressure could be obtained for two hours prior to death—transfusion, infusion, pituitrin, adrenalin, glucose, digalen, and strychnin failed to bring forth any detectable blood pressure sounds. In my experience, lesions of the pons and subthalamic region give rise to hyperthermia and vasomotor failure, which fail to respond to any means now at our

disposal. It will be noted that the two deaths in this series suffered pontile injury and both were considered "inoperable."

Of the entire group 3 cases had been operated before coming under my charge, and had been pronounced "inoperable." Of these 2 have survived after removal of the tumor. The method of approach made possible the removal of a closely adherent carcinoma of the angle, the subcortical midline tumor was considered inoperable from any method.

Operative Technic—An incision is made 1 cm. from the midline and parallel to the midline from a distance of approximately 8 cm. above the occipital protuberance carried well down into the neck to the level of the second cervical spinous process (Figs. 591-595).

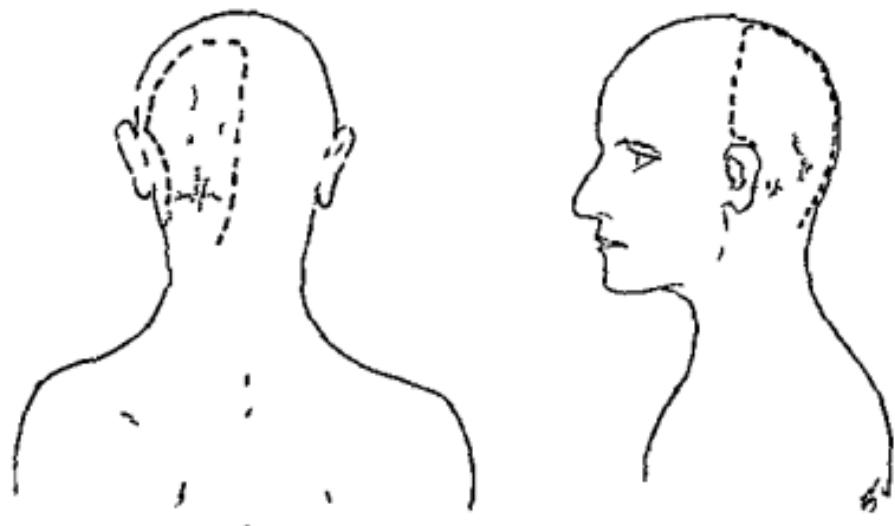

Fig. 591.—Scalp flap designed for transtentorial craniotomy. Note the inclusion of the occipital artery and its branches with extension into the muscles of the neck.

A right angle incision is carried from the upper angle of the wound to the level of the base of the ear anterior to the mastoid thence posteriorly along the mastoid eminence to the tip of the mastoid. Care should be taken to include the occipital artery and posterior auricular artery in this flap. Trehpine openings are made so as to define a bone flap similar in shape to the one outlined for the scalp. Here it is important to make one trephine opening just below the occipital ridge and 2 cm. from the midline

The next opening is made approximately 5 cm. above and over the occipital pole. This opening may be used for tapping the ventricle. The third trephine should be made approximately 3 cm. from the midline at the upper angle of the wound.

A temporoparietal trephine opening is then made on the lateral surface of the skull and another as far down toward the base as can be accomplished, which should place it just above the attachment of the ear. The final trephine opening is made just behind and slightly above the mastoid, care being taken to displace the occipital artery and the muscle attachments

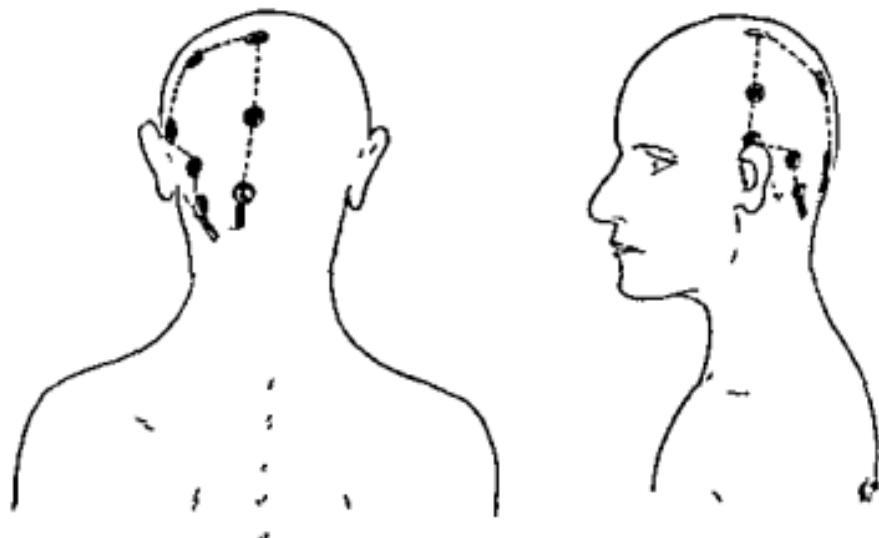

Fig. 592.—Location of trephine openings in the skull required to expose both the temporo-occipital lobe and the cerebellar fossa. Note extension by DeVilbiss at the base of the bone flap, so as to include the posterior fossa.

Care should be taken in making this last trephine opening because frequently the emissary vein of the mastoid is encountered. This is quite often large and associated with free bleeding. It is easily controlled by bone wax or muscle graft and because of this possibility the trephine at this point is left until the last.

The flap is carefully sawed and beveled with a Gigli saw. The only difficulty that is present in this procedure is the division of the bone at the base over the region of the mastoid. This should be carefully accomplished as the lateral sinus lies below

The thin occipital bone is then cut down toward the base by means of the DeVilbiss and the flap broken as close to the foramen magnum as possible. The bone flap and neck muscles are easily retracted so as to give an ample exposure of the occipital pole and cerebellum. The opening may be enlarged by ronguer as needed. The dural flap over the occipital pole is then incised and turned down. Here the temporo occipital lobe will be found at

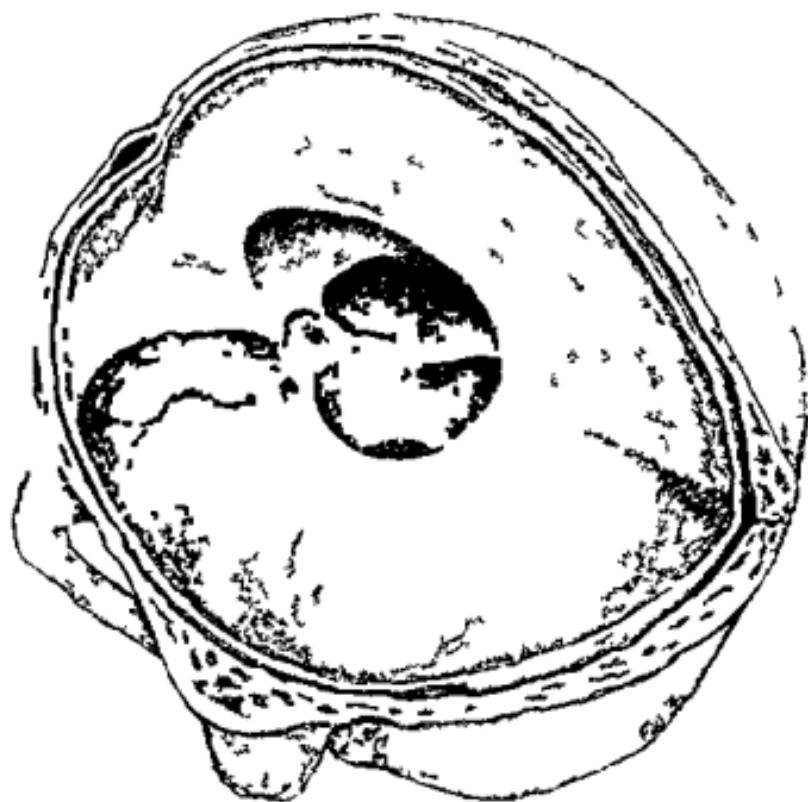

Fig. 593. A view of the left superior surface of the tentorium from above and behind showing the relationship of the falx and the constricting cerebellar ring section of the tentorial surface from the cerebellum to the lateral sinus and thence posterior to the torcular Herophili giving a decompressed tentorial division between the middle and posterior fossa as well as direct exposure of the superior surface of the cerebellum and the cerebellopontine angle.

tached to the lateral sinus by two or three large veins. These must be carefully ligated and divided. Immediate access is possible by elevation of the occipital lobe to the superior surface of the tentorium, the middle fossa, and the upper surfaces of the

The next opening is made approximately 5 cm above and over the occipital pole. This opening may be used for tapping the ventricle. The third trephine should be made approximately 3 cm from the midline at the upper angle of the wound.

A temporoparietal trephine opening is then made on the lateral surface of the skull and another as far down toward the base as can be accomplished, which should place it just above the attachment of the ear. The final trephine opening is made just behind and slightly above the mastoid, care being taken to displace the occipital artery and the muscle attachments.

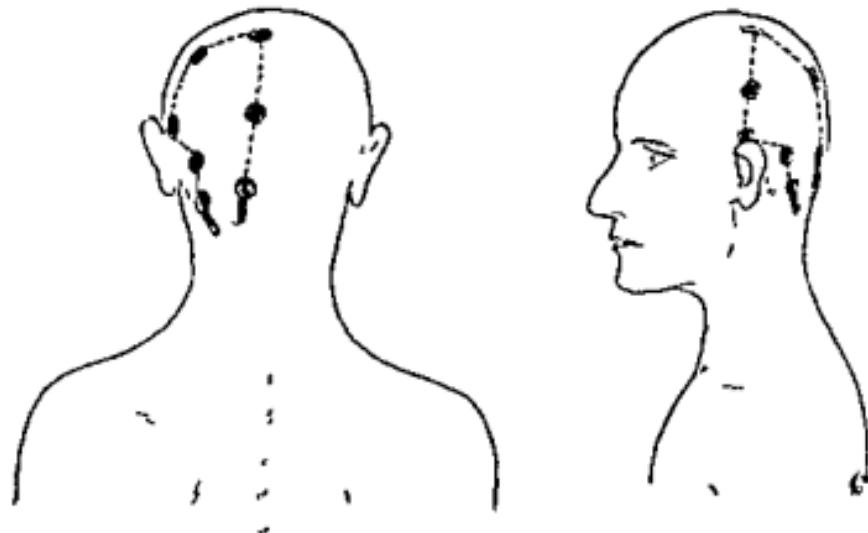

Fig. 592.—Location of trephine openings in the skull required to expose both the temporo-occipital lobe and the cerebellar fossa. Note extension in DeVilbiss at the base of the bone flap, so as to include the posterior fossa.

Care should be taken in making this last trephine opening because frequently the emissary vein of the mastoid is encountered. This is quite often large and associated with free bleeding. It is easily controlled by bone wax or muscle graft and because of this possibility the trephine at this point is left until the last.

The flap is carefully sawed and beveled with a Gigli saw. The only difficulty that is present in this procedure is the division of the bone at the base over the region of the mastoid. This should be carefully accomplished as the lateral sinus lies below

The thin occipital bone is then cut down toward the base by means of the DeVilbiss and the flap broken as close to the foramen magnum as possible. The bone flap and neck muscles are easily retracted so as to give an ample exposure of the occipital pole and cerebellum. The opening may be enlarged by ronguer as needed. The dural flap over the occipital pole is then incised and turned down. Here the temporo occipital lobe will be found at

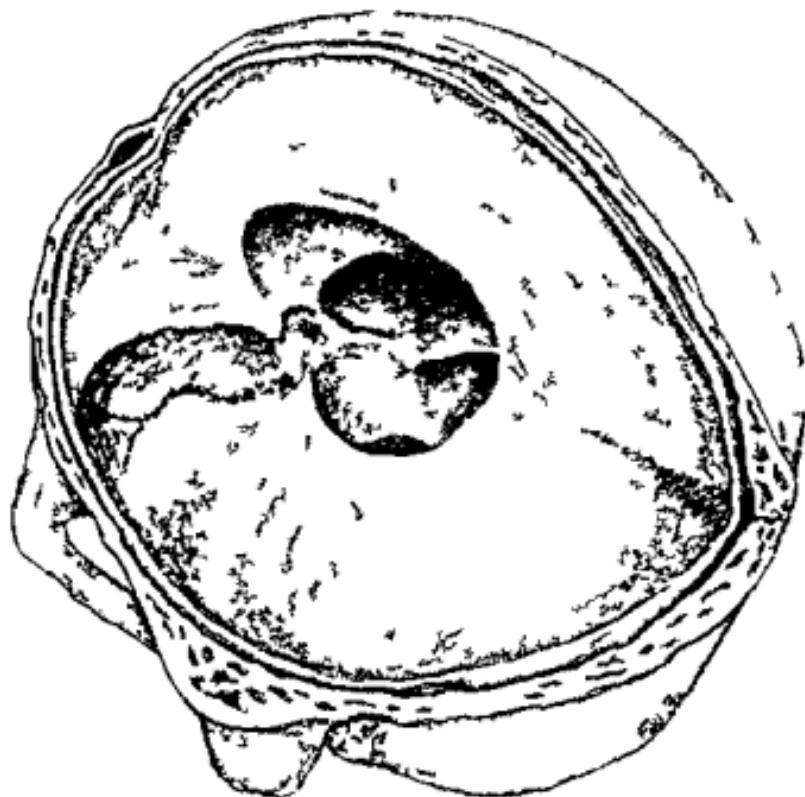

Fig. 593.—View of the left supra- or subfalcine tentorial from above and behind showing the relations of the falx and the crossing of the sural nerve section of the tentorial surface from the cerebrum to the lateral sinuses and thence posterior to the torcular Herophili giving a decompressed tentorial lobe between the middle and posterior fossa as well as direct exposure of the upper surface of the cerebellum and the cerebellopontile angle.

attached to the lateral sinus by two or three large veins. These must be carefully ligated and divided. Immediate access is possible by elevation of the occipital lobe to the superior surface of the tentorium, the middle fossa and the upper surfaces of the

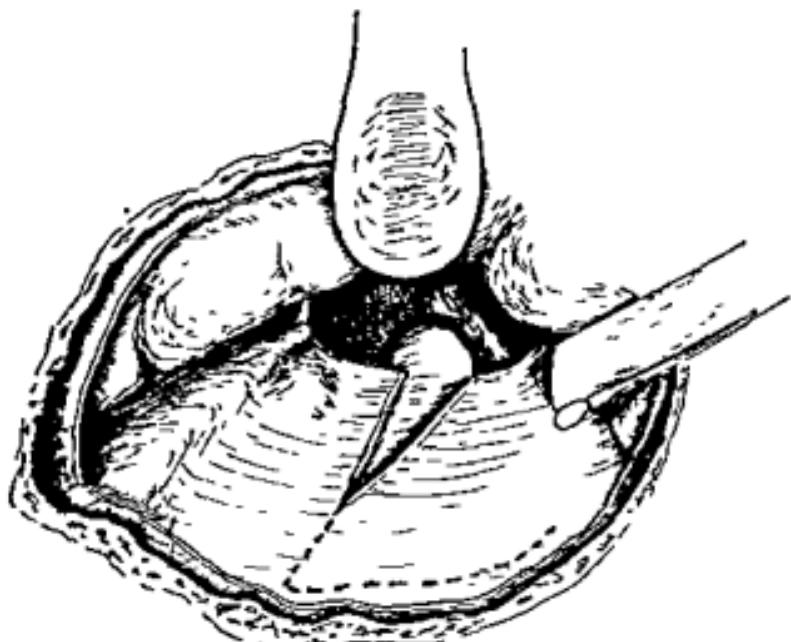

Fig 594—Case 1. Exposure of the dorsal lateral cyst and tumor of the cerebellopontile angle showing section of the incisura and tentorium after elevation of the occipital lobe. The decompression of the crus, as well as the posterior fossa, is an important objective in this operation. Adequate exposure of the cerebellopontile angle is also obtained.

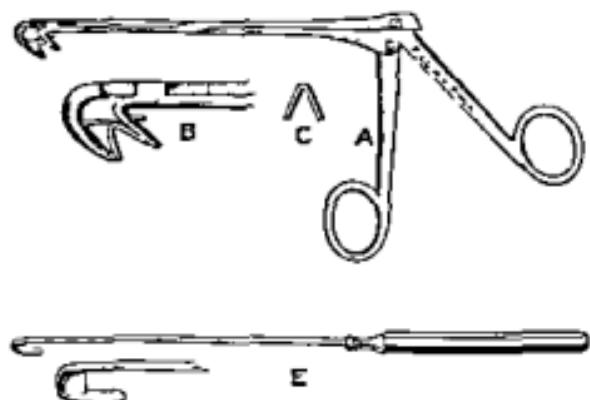

Fig 595—Instruments designed to section the tentorium from without. The silver clip holder (A, B, C) is designed so as to place the clip on each edge of the incisura before inserting the protected knife blade (E) between the clips, permitting section of the tentorium by drawing the knife toward the operator and at the same time protecting the upper surface of the cerebellum. The instruments have been perfected through the assistance of George P. Pilling & Son Company, Philadelphia.

petrosal bone. As the ventricle on the side of the operation has been evacuated the occipital lobe is elevated and by means of retractors a clear view of the upper surface of the tentorium is obtained. By the use of silver clips, the marginal vein of the incisural opening of the tentorium is secured and the lip of the tentorium cut. The tentorium incised outward to the lateral sinus and the margins reflected.

Care must be taken not to dislodge a large cerebellar vein which empties into the petrosal sinus near the attachment to the posterior clinoid process. Sufficient distance from the sigmoid sinus must be maintained so that this sinus is not injured in carrying the opening toward the base. The tentorial surface is then folded over, giving immediate access to the superior surface of the cerebellum and cerebellopontile angle.

The dura covering the inferior surface of the cerebellum is then opened by means of a horseshoe flap under the lateral sinus and the posterior fossa exposed. The lateral sinus separating the two fields of operation. The sinus may be ligated giving free access to the cerebellum or by means of a brain retractor the cerebellum elevated from the posterior fossa through the tentorial opening giving free access to the cerebellopontile angle from either above or below and the immediate disclosure of a lesion in this position.

If a decompression is desired one has by means of this exposure free access between the posterior fossa and the middle fossa (temporo-occipital area). With the tentorium divided and the removal of the bone flap if necessary an extensive and adequate decompression is given thus combining three procedures in one.

The technical difficulties in this operation are undoubtedly greater than either of the former methods but the results obtained justify the time in the ligation of the venous channels encountered and the favorable postoperative reactions make this method superior to the former posterior fossa approach where lesions are deeply placed or extend to the superior lateral surface of the pons.

The objective gained is not only an adequate view of the le-

sion, but a most satisfactory decompression from all aspects, should the lesion prove to be inoperable or of a recurrent type

CASE REPORTS

Case L—J. McC., male, aged twenty-five years, admitted to the Temple University Hospital, September, 1929

Past Medical History—Was admitted to the Temple University Hospital in June, 1929, with a complaint of headache, pain in left eye, swelling of gums on the left side, which has been present for two years, having started then with headache on the left side of the head from midline anterio-r to temporal region on line of external auditory meatus. Pain in eye started about two months before admission. Pain and swelling in the mouth about two weeks before admission. With this came sharp pain in the left ear and the patient began to lose hearing in his left ear. Patient had been vomiting once or twice daily for six weeks before admission in June. After study in Temple University Hospital, it was felt that there was definite evidence of a brain tumor involving the cerebellopontile angle, and the patient was transferred to Dr. Babcock's service.

Operative Notes (7/15/29—Dr. W. W. Babcock)—Cushing's cross-brow incision. Foramen magnum opened. Stellate division of the dura, disclosing a thin-walled cyst lying anteriorly to the nerve trunks which was found in left cerebellopontile angle. The cyst was opened and evacuated. About 15 cc of thin brownish-red fluid was obtained. Cyst walls $\frac{1}{4}$ cm thick. Owing to the nerve connections only a minute portion of the cyst wall was removed, leaving an opening into the cyst of 5 mm in diameter. The dura was not closed. The muscle was partially closed. The bone was not replaced. The patient progressed sufficiently well so that on 8/6/29 (one month before present admission) he was permitted to leave the hospital and was to be kept under observation by the eye clinic.

Present Illness (9/12/29)—The chief complaints are vomiting and weakness. Began three weeks ago or about one week after leaving the hospital. There has been increasing weakness and vomiting of projectile type. Attacks have increased from one every three or four days to several a day. Patient now has dull left-sided temporal headaches and anesthesia of the left half of the tongue and inside of the cheek.

Physical Findings—Head. There is some drooping of the left side of the face and the jaw is somewhat turned to the right. Eyes. There is lateral

anesthesia of negative muscle on

Neurological Examination (9/13/29—Dr. Silverstein)—Patient complains of pain in suboccipital region, left side of the face, below the left eye-brow, including the left side of teeth and left side of tongue and cheeks. Palpebral fissure is narrower and the pupil of left eye is smaller than the right. Recession of left eyeball, compared to that of the right (Horner's syndrome). Both pupils react to light promptly. The left is more contracted.

There is a lateral vertical nystagmus. Ocular movements are well performed. Patient can wrinkle forehead. There is corneal anesthesia of the left side. Some hypesthesia on the left side of the face as compared to the right on course of third division of the fifth nerve. No involvement of masseters. There seems to be involvement of posterior third of the tongue. The tongue shows no atrophy and is not deviated in the floor of the mouth. There is coarse tremor of the tongue present. Eighth nerve involvement present. Olfactory sense was not satisfactorily tested because of rhinitis. There is no apparent paralysis of the soft palate. The finger to nose test is done with a suggestion of tremor, fairly well performed with the left hand. Finger to finger test is done with semi incoordination. There is no adiakokinesis. The reflexes in the upper extremities are very active on both sides. There is no Hoffmann's sign. The abdominal reflexes cannot be obtained. Heel to knee test shows marked asynergia on both sides. Both Achilles reflexes are prompt. There is a positive Babinski on the right side none is obtained on the left. Rebound phenomena cannot be tested due to the condition of the patient. Fifth, sixth, eighth, ninth and tenth nerves involved with marked cerebellar signs and right hemiparesis. Patient's neurological condition at the present time is as marked as prior to his operation.

Eye Report (9/16/29—Dr Gouterman) —Palpebral fissure of right eye is suggestively narrower than that of the left one as a result of a slight paresis of the upper lid. Anterior and external segments, except for corneal anesthesia are negative. Pupils round 4.5 mm, react to light and in accommodation and consensually. Muscle movement limited to the extreme left. Nystagmic movements are present in the extreme fields of rotation. Tension is normal. Fundus Media is clear. Disk details and margins are hazy. Level 2.5 diopter of elevation in right and 3.0 diopter in the left. Veins engorged arteries are smaller than normal. Vessels are tortuous. Macula is negative. Impression. Corneal anesthesia slight ptosis of upper right lid paresis of left external rectus muscle. Early papilledema.

Neurological Examination (9/16/29—Dr Winkelman) —The patient has a fifth, sixth and eighth nerve involvement on the left side. Hypesthesia on the left side of the face. Right labiofacial fold on the right side less marked. Pulls the corner of the right side of the mouth less than the left. Right biceps more active than the left. Right knee jerk is also slightly more active. Positive Babinski sign on the right. Patient complains of pain in the sensory distribution of the fifth nerve on the left side associated with corneal anesthesia. The patient probably has a refilling of the cyst with extension of the lesion forward and anteriorly involving the fifth, and also giving pyramidal tract signs due to pressure.

Operation (9/19/29—Dr Temple Fay) —Parieto-occipital craniectomy—left transtentorial approach for angle tumor. Rectal anesthesia. Because the patient derived no benefit from the suboccipital decompression formerly undertaken, it was felt that the need for a decompression of the middle fossa would be required and an attempt to section the tentorium so as to permit release of pressure from the upper pons. Dr Winkelman located the lesion as being high and probably near the incisura. A subtemporal decompression was made on the left and full exposure obtained at the left temporal lobe.

sion, but a most satisfactory decompression from all aspects, should the lesion prove to be inoperable or of a recurrent type

CASE REPORTS

Case L-J McC, male, aged twenty-five years, admitted to the Temple University Hospital, September, 1929

Past Medical History—Was admitted to the Temple University Hospital in June, 1929, with a complaint of headache, pain in left eye, swelling of gums on the left side, which has been present for two years, having started then with headache on the left side of the head from midline anterior to temporal region on line of external auditory meatus. Pain in eye started about two months before admission. Pain and swelling in the mouth about two weeks before admission. With this came sharp pain in the left ear and the patient began to lose hearing in his left ear. Patient had been vomiting once or twice daily for six weeks before admission in June. After study in Temple University Hospital, it was felt that there was definite evidence of a brain tumor involving the cerebellopontile angle, and the patient was transferred to Dr. Babcock's service.

Operative Notes (7/15/29—Dr. W. W. Babcock)—Cushing's cross-brow incision. Foramen magnum opened. Stellate division of the dura, disclosing a thin-walled cyst lying anteriorly to the nerve trunks which was found in left cerebellopontile angle. The cyst was opened and evacuated. About 15 cc of thin brownish-red fluid was obtained. Cyst walls $\frac{1}{2}$ cm thick. Owing to the nerve connections only a minute portion of the cyst wall was removed, leaving an opening into the cyst of 5 mm in diameter. The dura was not closed. The muscle was partially closed. The bone was not replaced. The patient progressed sufficiently well so that on 8/6/29 (one month before present admission) he was permitted to leave the hospital and was to be kept under observation by the eye clinic.

Present Illness (9/12/29)—The chief complaints are vomiting and weakness. Began three weeks ago or about one week after leaving the hospital. There has been increasing weakness and vomiting of projectile type. Attacks have increased from one every three or four days to several a day. Patient now has dull left-sided temporal headaches and anesthesia of the left half of the tongue and inside of the cheek.

Physical Findings—Head. There is some drooping of the left side of the face and the jaw is somewhat turned to the right. Eyes. There is lateral nystagmus present when the eyes are turned to right or left. Anesthesia of the left side of the tongue. Heart, lungs, and abdomen are grossly negative. Extremities. The Achilles reflexes are exaggerated. There is a Babinski on the right, but none on the left.

Neurological Examination (9/13/29—Dr. Silverstein)—Patient complains of pain in suboccipital region, left side of the face, below the left eyebrow, including the left side of teeth and left side of tongue and cheeks. Palpebral fissure is narrower and the pupil of left eye is smaller than the right. Recession of left eyeball, compared to that of the right (Horner's syndrome). Both pupils react to light promptly. The left is more contracted.

understood. Word blindness is less marked. Patient can distinguish letters, but he has definite disturbance in forming words. Word deafness is only apparent when complicated questions are asked.

Impression In general there is very marked mental and neurological improvement since the first study of the patient's condition.

Eye Examination (10/4/29—Dr Gouterman) —There is slight limitation of muscle movement to extreme left, but no diplopia. Fundus shows a very blurred disk (O.S.). Fine capillaries on disks are visible. Level 1 D of swelling. Vessels 2-3. Veins are tortuous, more so than the arteries. No hemorrhages nor exudates are seen in the periphery or in the macula (O.D.). Fundus—disk is hazy. Upper nasal segment is definitely pale, suggesting early atrophic changes. Otherwise like its fellow.

Neurosurgical Examination (10/10/29—Dr Nicholas Gotten) —The patient is oriented. His aphasia is greatly improved and he can read news papers with only an occasional mistake. He continues to complain of pain in his face which is hypesthetic. He also complains of pain in his tongue. Station and gait are about normal. There is no vomiting. Temperature, pulse, and respiration are normal and have been for the past ten days. He does not complain of headache. Wound is well healed and clean. There is a small pressure sore over the left occipital region. Patient ready for transfer back to neurological service.

Neurological Examination (10/10/29—Dr N. W. Winkelman) —No Horner's syndrome today. Deviation of jaw to left. Still weakness of motor fifth. Lower right face is still weak. Reflexes of the right upper extremities much increased. There is a Hoffmann's sign on the right much less on the left. No Babinski, no Rossolimo, no clonus. The right Achilles are more exaggerated than the left. Left external rectus is still weak. Associative lateral movements normal.

Eye Examination (10/16/29—Dr Gouterman) —Patient complains of occasional diplopia to the extreme left. On examination muscular rotations and convergence are full. Nystagmoid rotary movements present in extreme fields of rotation. Palpebral fissure is still smaller (O.S.) than that of O.D. Eyeball does not appear exophthalmic. Pupil is smaller than that of O.D., about 1 mm less. Fundus is more clear. Disk oval hazy throughout showing 1 to 1.5 D of elevation. Color of a uniform muddy gray. Vessels are still tortuous and overfull. Macula and periphery are negative—O.S. O.D. media clear. Disk oval. Details quite distinct. Hardly any elevation. Otherwise like its fellow. Impression. There is a decided improvement in the patient's eyes. Swelling of the disks is definitely subsiding with improvement in vision.

Case II —Mrs C. MacN. female twenty-five years of age, admitted to the service of Dr N. W. Winkelman, Temple University Hospital, February 23, 1930.

Past Medical History —Was admitted to the service of Dr F. C. Grant, November 1927, Polyclinic Hospital. An abstract of the notes and operation follows.

Chief Complaint —Onset October 9, 1926, more or less sudden. Patient VOL. 10-91

Dura was then opened and the temporal lobe elevated. One of the large venous sinuses emptying into the lateral sinus was ligated. The left ventricle was tapped and fluid obtained under pressure. The hemisphere was then elevated and the tentorial surface was easily seen. At the apex of the tentorial surface a bulging mass was seen, the size of an olive, beneath the tentorium. An incision was made through the tentorium and the tumor thus encountered, which was soft and gelatinous, and some of the mass removed by curet and much of it by suction.

The petrosal sinus was opened and bleeding was quite marked, but easily controlled by muscle graft. After removal of the tumor mass it was noted that there was a large cyst under the tentorium and closely protuberating the crus and upper pons. This cyst was opened and evacuated. The cyst wall was cut away. It was at this point that the incisura was sectioned and terrific bleeding encountered from a large vessel, probably the main petrosal vein. Bleeding was extremely profuse and boiled up in the wound in large quantities. It was immediately controlled by direct pressure from the finger, and a muscle graft, so that bleeding was completely controlled. By means of the electric cautery it was possible to section the tentorium so that the objects of the operation were entirely accomplished and the tumor removed. The cyst was evacuated and also the tentorium sectioned by this approach. It was evident that although the technical difficulties are greater, the value of this approach in certain cases is to be considered superior to the usual posterior fossa approach. Closure of the dura was made leaving a crucial incision for decompression. Closure of skin with silkworm and gut. The time required for operation was six and one half hours. The patient was returned to the ward in good condition.

Neuropathologic Report—Microscopical description. The small pieces of tissue gotten for study show a very loose structure with numerous small spaces and with numerous small nuclei that at first glance resembles glial processes or fibrils. These cells are, therefore, mesodermal. Small and large cysts are to be seen with most of the tissue forming the smooth lining of the wall of a large cyst. No nerve fibrils are to be seen.

Microscopical Diagnosis—Perineurial fibroblastoma (Dr. N. W. Winkelmann).

Neurosurgical Examination (9/30/29—Dr. Temple Fay)—The patient is word deaf, but not word blind. There is weakness of the right side of the face. The disturbance of association of words is distinctly jargon in type. There is no Hoffmann's sign. Reflexes (biceps) are increased slightly on the right. Patellar reflexes are prompt and slightly increased. There is no clonus and no Babinski.

Neurological Examination (10/3/29—Dr. Silverstein)—The patient seems to be markedly improved mentally. Lies in bed apparently reading a paper. Complains of some discomfort in the right face although does not allude to pain in the left side. There is still definite weakness of the lower

understood. Word blindness is less marked. Patient can distinguish letters, but he has definite disturbance in forming words. Word deafness is only apparent when complicated questions are asked.

Impression. In general there is very marked mental and neurological improvement since the first study of the patient's condition.

Eye Examination (10/4/29—Dr Gouterman) —There is slight limitation of muscle movement to extreme left, but no diplopia. Fundus shows a very blurred disk (O.S.). Fine capillaries on disks are visible. Level 1 D of swelling. Vessels 2-3. Veins are tortuous more so than the arteries. No hemorrhages nor exudates are seen in the periphery or in the macula (O.D.). Fundus—disk is hazy. Upper nasal segment is definitely pale suggesting early atrophic changes. Otherwise like its fellow.

Neurosurgical Examination (10/10/29—Dr Nicholas Gotten) —The patient is oriented. His aphasia is greatly improved, and he can read news papers with only an occasional mistake. He continues to complain of pain in his face which is hypesthetic. He also complains of pain in his tongue. Station and gait are about normal. There is no vomiting. Temperature, pulse, and respiration are normal and have been for the past ten days. He does not complain of headache. Wound is well healed and clean. There is a small pressure sore over the left occipital region. Patient ready for transfer back to neurological service.

Neurological Examination (10/10/29—Dr N. W. Winkelmann) —No Horner's syndrome today. Deviation of jaw to left. Still weakness of motor fifth. Lower right face is still weak. Reflexes of the right upper extremities much increased. There is a Hoffmann's sign on the right, much less on the left. No Babinski, no Rossolimo, no clonus. The right Achilles are more exaggerated than the left. Left external rectus is still weak. Associative lateral movements normal.

Eye Examination (10/16/29—Dr Gouterman) —Patient complains of occasional diplopia to the extreme left. On examination muscular rotations and convergence are full. Nystagmoid rotary movements present in extreme fields of rotation. Palpebral fissure is still smaller (O.S.) than that of O.D. Eyeball does not appear exophthalmic. Pupil is smaller than that of O.D., about 1 mm less. Fundus is more clear. Disk oval hazy throughout showing 1 to 1.5 D of elevation. Color of a uniform muddy gray. Vessels are still tortuous and overfull. Macula and periphery are negative—O.S. O.D. media clear. Disk oval. Details quite distinct. Hardly any elevation. Otherwise like its fellow. *Impression.* There is a decided improvement in the patient's eyes. Swelling of the disks is definitely subsiding with improvement in vision.

Case II—Mrs C. MacN. female twenty-five years of age, admitted to the service of Dr N. W. Winkelmann Temple University Hospital, February 23, 1930.

Past Medical History—Was admitted to the service of Dr F. C. Grant, November 1927, Polyclinic Hospital. An abstract of the notes and operation follows.

Chief Complaint—Onset October 9, 1926, more or less sudden. Patient

gave up work and then had abscessed throat. Vomited occasionally, not regularly, especially when nervous or excited. Always high strung. Patient claims that one year (1925) she had a "nervous breakdown". Was not in bed, but was "done out". Sleeps all day long, could not be awakened. Saw double at that time, blurring at first. In April went to bed for one week. Slept all the time. Gets drowsy now.

Physical Examination (11/1/27) — Nystagmus is marked. Weakness is present in the left external rectus. There is left facial palsy (began twelve years ago, improved until one year ago and then left side of the face began to twitch and became worse. Was hardly noticeable up to one year ago). There is a slight defect in hearing of the left ear. There is definite decrease in sensation (pain) of the left face.

Progression Notes (2/22/28) — Practically no change, feels sleepy all the time. Fell twice in the street. Staggers in walking to the right. Hemiparetic on the left side. Has lost 7 pounds in the past five to six months. (Has attempted suicide). There is a lump over the left occipital region. Weakness of the motor fifth involved. There is coarse nystagmus, left peripheral facial palsy. Eighth nerve: cochlear left decreased, fifth nerve less sensitive, corneal hypesthesia. The tongue goes to the right. The uvula is normal. There is a slight speech defect. Adiakokinesis is present on the left. The knee jerks are exaggerated on the right, flabby on the left. Muscle position and vibration are normal. There is no Babinski. The left Achilles is absent, the right is present and normal. There is hyperesthesia on the left side. In the heel-to-knee test the left side is incoordinate. There is mild hypesthesia on the right. Menses regular. Has urgency, cannot hold urine well. 7/30/28 There has been projectile vomiting and afterward headaches. Vomits only with excitement, dizzy on walking. Patient can do things with the right hand and is getting more control of the left. "Wobbles" on walking. Has improved in the last six to eight months. Tends to hold the head toward the right. Pupils are small, equal, regular, and react quickly (on reaction of L. rotary movement). There is bilateral nystagmus combined with a rotary movement of the left eye toward the nose. On looking to the right, quick component to right on looking to the left, quick component to the left. Diplopia is marked to the left, much less so to the right. On looking up, eyes have a rotary nystagmus, on looking down the nystagmus stops. The tongue deviates to the right. There is complete left facial palsy. There is a Holme's rebound phenomena on the left. Adiakokinesis is present on the left. With the arms outstretched on pronation and supination, the left hand goes lower.

Special Reports (10/27/16) — Bárány report (Dr. Myron A. Zacks) Vestibular findings (1) Evidence of a central lesion (2) Evidence of increased intracranial pressure (3) Cochlear portion of both eighth nerves functioning well (4) On turning, the nystagmus, vertigo and past pointing of the horizontal canal on each side are markedly diminished (5) On douching with cold water the right vertical responds well. The right horizontal, however, shows perverted responses. On douching the left ear with cold water, the left verticals do not respond. The left horizontal shows fair, but perverted responses. Conclusion (1) The case acts like a posterior fossa

involvement (2) Both cerebellopontile angles can be definitely excluded (3) The findings favor a lesion either, first cerebellar, left sided high up or second a lesion in the pons left sided

Eye Examination (7/5/28—Dr Louis Lehrfeld)—The left palpebral fissure is widely open as compared to the right, which is normal. On closure of the eyelids the left eye responds only partially, indicating a paralysis of the seventh nerve. On fixation there is noted a rotary nystagmus combined with an horizontal nystagmus, which is exaggerated on upward deviation of the eyes. The pupils are round equal, and react sluggishly to light. There is a partial palsy of the left external rectus causing diplopia in the right field. The right fundus—the edges of the disk are completely obliterated and there are edema and swelling at the superior nasal quadrant. The vessels are somewhat tortuous. At the inferior nasal quadrant just off the disk, is a fine retinal hemorrhage. The left disk is also blurred in its outline and there is a distinct swelling at the superior temporal quadrant and extensive hemorrhage on and adjacent to the temporal and nasal side of the disk. While the disks are not extremely choked I am inclined to regard them in the early stage of choking and more advanced in the left eye. It is impossible to take fields of vision because of the weakness of the patient. My records of November 1, 1927 show the same external findings but there was no evidence of fundus involvement.

Spinal Fluid Examination (8/2/28) Fluid under 12 mm mercury pressure. Clear. Fehling's solution reduced six cells. Wassermann negative.

Operative Notes (8/14/28—Dr Francis C. Grant)—Suboccipital craniectomy. Local anesthesia reinforced by oral ether. No tumor found.

Comment—This patient seemed to give evidence of a left sided cerebellar tumor. I was not sure that it was an angle tumor because no tinnitus was present. However, she did have involvement of her left fifth, sixth, seventh and eighth nerves together with cerebellar symptoms. The only unexpected finding was a low spinal fluid pressure although to counteract this choked disks of 4 diopters had been reported.

Operation—The patient was given her chloralose by rectum and 1 grain of codein in two doses about three quarters of an hour apart before operation. We told her that we would carry through the procedure under local anesthesia and she seemed quite willing. The usual infiltration to tap the ventricles was carried through. The cross bow incision was made. The right ventricle was tapped without difficulty and seemed distended. The cross bow exposure was then carried through with very little bleeding and the bone exposed from one mastoid to the other. An especially large bony opening was made, particularly over the left side where the mastoid cell was opened. Up to this time the patient had been very cooperative. We then nicked the dura, opened it and tied off the occipital sinus. At this point, for some reason or other the patient commenced to strain, she got her chin down against her neck, she became cyanotic, her cerebellum commenced to bulge. We had then the trouble of getting her head back in the proper position. She then stopped breathing and respiration was not renewed until we had hastily removed the atlas and axis, opened the dura down over the upper cervical cord and released the cerebellar tonsils from the foramen. There was little

gave up work and then had abscessed throat. Vomited occasionally, not regularly, especially when nervous or excited. Always high strung. Patient claims that one year (1925) she had a "nervous breakdown." Was not in bed, but was "done out." Sleeps all day long, could not be awakened. Saw double at that time, blurring at first. In April went to bed for one week. Slept all the time. Gets drowsy now.

Physical Examination (11/1/27) — Nystagmus is marked. Weakness is present in the left external rectus. There is left facial palsy (began twelve years ago, improved until one year ago and then left side of the face began to twitch and became worse. Was hardly noticeable up to one year ago). There is a slight defect in hearing of the left ear. There is definite decrease in sensation (pain) of the left face.

Progression Notes (2/22/28) — Practically no change, feels sleepy all the time. Fell twice in the street. Staggers in walking to the right. Hemiparetic on the left side. Has lost 7 pounds in the past five to six months. (Has attempted suicide.) There is a lump over the left occipital region. Weakness of the motor fifth involved. There is coarse nystagmus, left peripheral facial palsy. Eighth nerve cochlear left decreased, fifth nerve less sensitive, corneal hypesthesia. The tongue goes to the right. The uvula is normal. There is a slight speech defect. Adiakokinesis is present on the left. The knee jerks are exaggerated on the right, flabby on the left. Muscle position and vibration are normal. There is no Babinski. The left Achilles is absent, the right is present and normal. There is hyperesthesia on the left side. In the heel-to-knee test the left side is incoordinate. There is mild hypesthesia on the right. Menses regular. Has urgency, cannot hold urine well. 7/30/28 There has been projectile vomiting and afterward headaches. Vomits only with excitement, dizzy on walking. Patient can do things with the right hand and is getting more control of the left. "Wabbles" on walking. Has improved in the last six to eight months. Tends to hold the head toward the right. Pupils are small, equal, regular, and react quickly (on reaction of L. rotary movement). There is bilateral nystagmus combined with a rotary movement of the left eye toward the nose. On looking to the right, quick component to right on looking to the left, quick component to the left. Diplopia is marked to the left, much less so to the right. On looking up, eyes have a rotary nystagmus, on looking down the nystagmus stops. The tongue deviates to the right. There is complete left facial palsy. There is a Holme's rebound phenomena on the left. Adiakokinesis is present on the left. With the arms outstretched on pronation and supination, the left hand goes lower.

Special Reports (10/27/16) — Bárány report (Dr. Myron A. Zacks). Vestibular findings (1) Evidence of a central lesion (2) Evidence of increased intracranial pressure (3) Cochlear portion of both eighth nerves functioning well (4) On turning, the nystagmus, vertigo and past pointing

Med a clear Disk vertically oval Details and margins obscured merging with the surrounding peripapilledema There are a few linear fine hemorrhages O S below the disk in the horizontal plane about one disk diameter below the disk margin Disk is swollen about 3.5 D Vessels ratio 1:2 veins are overfull, while the arteries are smaller than normal There are arteriovenous crossings without compression Light reflexes are slightly increased No hemorrhages are seen in the rest of the retina Unable to get a view of the macula through the undilated pupils because of the coarse nystagmus O D like its fellow except for a disk which shows a low grade papillitis without choking and smaller vessels especially the arteries

Summary and Impression Wider left palpebral fissure as a result of a paralysis of the seventh Slight ectropion of the lower lid Slight convergence insufficiency Choked disk O S Low grade papillitis in O D Angiofibrosis Would recommend temporary suturing of the left lid in order to prevent a keratitis with lagophthalmos

Nose and Throat Examination (2/24/30) — Nose right sided high deviation of septum Apparently no sinus infection Throat negative

Examination of Eyes (3/3/30) — Fail to find limitation of movement of the external rectus nor corneal anesthesia in the left eye There is no paretic strabismus nor secondary deviations suggestive of left external rectus On turning to the right eyeballs show a coarse nystagmus consisting of a rapid and slow component while to the left there is a slow nystagmus Fundus swelling on the left disk is 3 D at this time instead of 3.5 D as originally

Supplementary Report (Dr I C Peter) — The above report of Dr Gouterman confirmed in all respects except in the elevation of the disk which I find a little lower 1.5 to 2 D Both nerve heads are exceedingly pale and undergoing atrophic changes I also find a weakness in external rotation of the left eye There is however no diplopia

Physical Examination (2/26/30—Dr Ohensis) — Chest is long and phthisical Moderate dulness at the right apex No rales otherwise clear Heart area is normal Heart sound good and regular no murmurs Vessels soft and hypotension Blood pressure 110/75 Abdomen relaxed Right kidney palpable, but O h The liver is not enlarged The spleen is not palpable The extremities are negative no edema Impression Medical condition is negative Good surgical risk 3 3 30 Patient's condition remains the same only one additional point Patient wakes up talking and keeps talking insistently all day long No sense to her conversation whatsoever Keeps cracking jokes and asking silly questions 3/8/30 Witnessed a vomiting spell Seems to be projectile in character 3 11 30 Complained of earache on the left side dating back to previous evening 3 12 30 While the picture presented by this patient in some respects resembles a disseminated sclerosis the history of choked disk visual disturbance vomiting and progression of symptoms since first onset with some relief after operation especially as to sight tends to indicate a space taking lesion probably an angle tumor (Dr Clemens)

Special Reports (3/6/30) — Report from the bronchoscopic clinic Mirror examination shows unimpaired motility of the laryngeal musculature The coordination is good on phonation and on cough but there is a slight irregular

or no fluid in the basilar cistern. We then got the patient under ether and her condition was only fairly satisfactory. However, we were able to explore the left cerebellopontile angle and we could find no evidence of tumor. The left cerebellar hemisphere was needledd, but no tumor was found. It should be said, however, the left cerebellar hemisphere looked definitely larger than the right. Inasmuch as we had had this respiratory difficulty, and inasmuch as there was no gross evidence of tumor, it seemed wise to desist from further exploration and close the wound. Unfortunately, our hemostasis was not satisfactory. There seemed to be some bleeding down in the depths of the left cerebellar recess which we could not control because of the bulging of the cerebellum. I hesitated to retract it with much force fearing lest we should rupture its surface and make the bleeding worse. However, the field was fairly dry when we stopped. The muscles were closed as usual in layers with a fascial layer over them, then the galea and the skin. The patient's condition on leaving the table was satisfactory. No transfusion seemed indicated.

"It is a pity that we should have had this respiratory collapse because up to that time our operative procedure had been carried through in a very satisfactory fashion. I am sure that the patient does not have an angle tumor. It seemed to me possible, in view of her respiratory collapse, that she may have an infiltrating pontine growth involving her brain stem and the nerves on its left side. If this be the case, of course, the prognosis is very bad."

Chief Complaint—On admission to Temple University Hospital, 2/23/30 the only complaint is inability to walk alone or with the aid of a cane for the past three weeks.

Family History (2/24/30)—Father died aged thirty years, typhoid fever; mother aged fifty-nine years, living and well, two brothers and one sister living and well.

Past Medical History—As far as is known patient was a normal child. Walked and talked at eleven months of age. Breast fed baby. Had "measles" several times when a child. Had pneumonia twice, but does not remember how long ago. Typhoid fever when two years of age. Claims she was very good in her studies. Finished junior year in high school and then went to business school and finished there.

Menstrual History—Started when patient was thirteen. Regular every twenty-five days, lasts five days. Pain occasionally on first day. Married. No children, miscarriages or abortions. Slightly injured in May, 1929 in automobile accident. Left hip and right knee bruised and also right thigh and knee. Shock of accident made her nervous although she did not lose consciousness.

Eye Examination (2/24/30)—O D 20/30 without glasses, O S, 20/50. O D, 20/30 with glasses. O S, 20/40. Palpebral fissure of O S wider than that of the O D. Patient is unable to close lids. Eyeball prominent. Lids. Lower lid shows a slight degree of ectropion. Conjunctiva faintly injected. Sclera, blue. Cornea clear. No anesthesia. Anterior chamber normal. Pupils are round, 4 mm. React to light, accommodation, and consensually. Muscle movements full. Convergence slightly limited. Nystagmus horizontal present in all the fields of rotation. Rapid to the right and slow to the left. O D like its fellow except for no paralysis of lids.

Media clear Disk vertically oval Details and margins obscured, merging with the surrounding peripapilledema There are a few linear fine hemorrhages O S below the disk, in the horizontal plane about one disk diameter below the disk margin Disk is swollen about 3.5 D Vessels ratio, 1.2, veins are overfull while the arteries are smaller than normal There are arteriovenous crossings without compression Light reflexes are slightly increased No hemorrhages are seen in the rest of the retina Unable to get a view of the macula through the undilated pupils because of the coarse nystagmus O D like its fellow except for a disk which shows a low grade papillitis without choking and smaller vessels, especially the arteries

Summary and Impression Wider left palpebral fissure as a result of a paralysis of the seventh Slight ectropion of the lower lid Slight convergence insufficiency Choked disk O S Low grade papillitis in O D Angiofibrosis Would recommend temporary suturing of the left lid in order to prevent a keratitis with lagophthalmos

Nose and Throat Examination (2/24/30) — Nose right sided high deviation of septum Apparently no sinus infection Throat negative

Examination of Eyes (3/3/30) — Fail to find limitation of movement of

aretic

On

rapid

and slow component, while to the left there is a slow nystagmus Fundus swelling on the left disk is 3 D at this time instead of 3.5 D as originally

Supplementary Report (Dr L C Peter) — The above report of Dr Gouterman confirmed in all respects except in the elevation of the disk which I find a little lower 1.5 to 2 D Both nerve heads are exceedingly pale and undergoing atrophic changes I also find a weakness in external rotation of the left eye There is however no diplopia

Physical Examination (2/26/30—Dr Obensis) — Chest is long and phthysical Moderate dulness at the right apex No rales otherwise clear Heart area is normal Heart sound good and regular no murmurs Vessels soft and hypotension Blood pressure 110/75 Abdomen relaxed Right kidney palpable but O K The liver is not enlarged The spleen is not palpable The extremities are negative no edema Impression Medical condition is negative Good surgical risk 3/3/30 Patient's condition remains the same only one additional point Patient wakes up talking and keeps talking insistently all day long No sense to her conversation what soever Keeps cracking jokes and asking silly questions 3/8/30 Witnessed a vomiting spell Seems to be projectile in character 3/11/30 Complained of earache on the left side dating back to previous evening 3/12/30 While the picture presented by this patient in some respects resembles a disseminated sclerosis the history of choked disk visual disturbance vomiting and progression of symptoms since first onset with some relief after operation, especially as to sight tends to indicate a space taking lesion probably an angle tumor (Dr Clemens)

Special Reports (3/6/30) — Report from the bronchoscopic clinic Mirror examination shows unimpaired motility of the laryngeal musculature The coordination is good on phonation and on cough but there is a slight irregular

or no fluid in the basilar cistern. We then got the patient under ether and her condition was only fairly satisfactory. However, we were able to explore the left cerebellopontile angle and we could find no evidence of tumor. The left cerebellar hemisphere was needled, but no tumor was found. It should be said, however, the left cerebellar hemisphere looked definitely larger than the right. Inasmuch as we had had this respiratory difficulty, and inasmuch as there was no gross evidence of tumor, it seemed wise to desist from further exploration and close the wound. Unfortunately, our hemostasis was not satisfactory. There seemed to be some bleeding down in the depths of the left cerebellar recess which we could not control because of the bulging of the cerebellum. I hesitated to retract it with much force fearing lest we should rupture its surface and make the bleeding worse. However, the field was fairly dry when we stopped. The muscles were closed as usual in layers with a fascia layer over them, then the galea and the skin. The patient's condition on leaving the table was satisfactory. No transfusion seemed indicated.

"It is a pity that we should have had this respiratory collapse because up to that time our operative procedure had been carried through in a very satisfactory fashion. I am sure that the patient does not have an angle tumor. It seemed to me possible, in view of her respiratory collapse, that she may have an infiltrating pontine growth involving her brain stem and the nerves on its left side. If this be the case, of course, the prognosis is very bad."

Chief Complaint—On admission to Temple University Hospital, 2/23/30, the only complaint is inability to walk alone or with the aid of a cane for the past three weeks.

Family History (2/24/30)—Father died aged thirty years, typhoid fever, mother aged fifty-nine years, living and well, two brothers and one sister living and well.

Past Medical History—As far as is known patient was a normal child. Walked and talked at eleven months of age. Breast-fed baby. Had "measles" several times when a child. Had pneumonia twice, but does not remember how long ago. Typhoid fever when two years of age. Claims she was very good in her studies. Finished junior year in high school and then went to business school and finished there.

Menstrual History—Started when patient was thirteen. Regular every twenty-five days, lasts five days. Pain occasionally on first day. Married. No children, miscarriages or abortions. Slightly injured in May, 1929 in automobile accident. Left hip and right knee bruised and also right thigh and knee. Shock of accident made her nervous, although she did not lose consciousness.

Eye Examination (2/24/30)—O D, 20/30 without glasses, O S, 20/50. O D, 20/30 with glasses. O S, 20/40. Palpebral fissure of O S wider than that of the O D. Patient is unable to close lids. Eyeball prominent. Lids lower lid shows a slight degree of ectropion. Conjunctiva faintly injected. Sclera, blue. Cornea clear. No anesthesia. Anterior chamber normal. Pupils are round, 4 mm. React to light accommodation, and consensually. Muscle movements full. Convergence slightly limited. Nystagmus horizontal present in all the fields of rotation. Rapid to the right and slow to the left. O D like its fellow except for no paralysis of lids.

Media clear Disk vertically oval Details and margins obscured merging with the surrounding peripapilledema There are a few linear fine hemorrhages O S below the disk in the horizontal plane about one disk diameter below the disk margin Disk is swollen about 3.5 D Vessels ratio 1:2 veins are overfull while the arteries are smaller than normal There are arteriovenous crossings without compression Light reflexes are slightly increased No hemorrhages are seen in the rest of the retina Unable to get a view of the macula through the undilated pupils because of the coarse nystagmus O D like its fellow except for a disk which shows a low grade papillitis without choking and smaller vessels especially the arteries

Summary and Impression Wider left palpebral fissure as a result of a paralysis of the seventh Slight ectropion of the lower lid Slight convergence insufficiency Choked disk O S Low grade papillitis in O D Ang ofibrosis Would recommend temporary suturing of the left lid in order to prevent a keratitis with lagophthalmos

Nose and Throat Examination (2/24/30) — Nose right sided high deviation of septum Apparently no sinus infection Throat negative

Examination of Eyes (3/3/30) — Fail to find limitation of movement of the external rectus nor corneal anesthesia in the left eye There is no paretic strabismus nor secondary deviations suggestive of left external rectus On turning to the right eyeballs show a coarse nystagmus consisting of a rapid and slow component while to the left there is a slow nystagmus Fundus swelling on the left disk is 3 D at this time instead of 3.5 D as originally

Supplementary Report (Dr L C Peter) — The above report of Dr Gouterman confirmed in all respects except in the elevation of the disk which I find a little lower 1.5 to 2 D Both nerve heads are exceedingly pale and undergoing atrophic changes I also find a weakness in external rotation of the left eye There is however no doppelgänger

Physical Examination (2/26/30—Dr Oliensis) — Chest is long and phthisical Moderate dulness at the right apex No rales otherwise clear Heart area is normal Heart sound good and regular no murmurs Vessels soft and hypotension Blood pressure 110/75 Abdomen relaxed Right kidney palpable but O K The liver is not enlarged The spleen is not palpable The extremities are negative no edema Impression Medical condition is negative Good surgical risk 3/3/30 Patient's condition remains the same only one additional point Patient wakes up talking and keeps talking insistently all day long No sense to her conversation what soever Keeps cracking jokes and asking silly questions 3/8/30 Witnessed a vomiting spell Seems to be projectile in character 3/11/30 Complained of earache on the left side dating back to previous evening 3/12/30 While the picture presented by this patient in some respects resembles disseminated sclerosis the history of choked disk visual disturbance vomiting and progression of symptoms since first onset with some relief after operation especially as to sight tends to indicate a space taking lesion probably an angle tumor (Dr Clemens)

Special Reports (3/6/30) — Report from the bronchoscopic clinic Mirror examination shows unimpaired motility of the laryngeal musculature The coordination is good on phonation and on cough but there is a slight irregular

mality, inasmuch as it is often noticeable in normal individuals.

Bárány Examination (2/25/30—Dr. Winston)—(1) Spontaneous nystagmus when looking up, down, right, and left. (2) Both ears are nonresponsive in their vestibular portions. There is slight impairment in hearing at the left ear. These findings indicate definitely the presence of a brain lesion. Both cerebellopontile angles can be definitely excluded. The cerebellum appears to be uninvolved. I believe we are dealing with a brain stem lesion.

x-Ray Examination (3/4/30)—No evidence of a tumor, but the occipital region shows evidence of a previous operation.

Operation (3/13/30—Dr. Temple Fay)—Transtentorial exploratory craniectomy. Left cerebellopontile tumor removed. An occipital flap was devised so as to approach the temporo-occipital lobe. The patient's condition and her frail, emaciated state did not warrant the time needed for a cosmetic effect. A rapid decompressive craniectomy was therefore done. The bone was removed down to the level of the lateral sinus. The dura was then opened and a flap turned back on the sinus. There was a large vein entering the lateral sinus from the temporo-sphenoidal lobe. This was ligated with difficulty, but without hemorrhage, and sectioned. The pacchionian body was then encountered over the occipital lobe with a plexus of veins from the cortex, entering the tentorial dura. With three silk ligatures, these vessels and the pacchionian bodies were ligated on each side and division made between the ligatures. This immediately released the occipital pole which was then elevated and the tentorium was noted to be bulging upward the right ventricle having been tapped, allowed displacement of the cerebrum as the fluid drained away.

The incisura was encountered and found to be adherent to the upper surface of the cerebellum and the crus. These structures were firmly crowded against its edge so that it had cut into the boggy peduncle. By use of a special reversed silver clamp, the tentorium was sectioned from the incisura to the lateral sinus and backward toward the torcula. This permitted easy access into the angle and over the superior surface of the cerebellum. A boggy mass presented, with the appearance of a subcortical cyst in the region of the anterior portion of the cerebellum directly in the cerebellopontile angle above and lateral to the pons. An instrument was introduced into the boggy area and an ounce of fluid escaped, apparently a cyst or a dilated fourth ventricle. The collapse of this cyst gave ample room for further

..... A true cystic tumor was dislodged in the angle and resected.

A cystic tumor, through which the seventh and eighth nerves apparently passed, was dislodged from the upper angle and freely opened. In attempting to remove the tumor from its fixed base a small artery was ruptured. This was clearly seen, but offered great difficulty because of its depth, and it was

impossible to apply a silver clip. Muscle graft was placed over the artery and hemorrhage controlled. Further disturbance of the tumor attachment seemed unwise as the patient's blood pressure and pulse were unobtainable. Transfusion of 300 cc whole blood and intravenous of 250 cc saline and 50 cc of 50 per cent glucose reestablished satisfactory circulation and blood pressure. The cyst was removed at its base. The field was carefully inspected for bleeding and complete hemostasis obtained. The dura was closed with interrupted silk and skin flap in the usual manner with silk, subcutaneous and cutaneous. The patient's condition on leaving the operating room was satisfactory talking and apparently none the worse for the procedure. It was remarkable to note within six hours movement and twitching in the left angle of the mouth occurred, and apparently some function in the seventh nerve still remained although prior to operation none could be demonstrated.

Neuropathologic Report—Microscopical description. The structure of this tumor is made up of a fine fibrillar network in the meshes of which are large globular cells with eccentric nuclei whose cytoplasm shows a definite granularity. These cells resemble to a marked degree the nerve cells of the various ganglia of the body, but the external cellular ring is absent. There are no Nissl bodies visible. Nerve fibers cannot be made out with the ordinary staining methods.

Microscopical diagnosis. Ganglion neuroma (Dr N. W. Winkelman).

Postoperative Progress Notes (3/13/30)—At 5 P.M. patient fairly well. Holding up fairly well. Bandages becoming slightly saturated 3/14/30. At 8 A.M. condition excellent but since operation patient cannot read. Can see to count and recognize people but cannot read letters. 3/15/30. Good condition. Has some difficulty in saying what she means. Understands perfectly, but uses wrong words in speech jargon aphasia. 3/16/30. General condition excellent. Marked pulsation in neck and on close inspection marked rhythmical throbbing of head. Has tired feeling. Complains of pain in left eye. Examination reveals a conjunctival infection associated with a circumcorneal infection. Cornea shows a flat ulcer extending from the limbus as about eight o'clock toward the periphery area. Pupils contracted and react sluggishly to light and in accommodation. Treatment outlined. 3/17/30. Eye feels better. Conjunctiva still injected. Ulcer stained with mercuriochrome. Pupil dilated and immobile. Thirty cc of 50 per cent glucose given intravenously. Feels good generally but still is unable to read. 3/18/30. Incisions of transfusion wounds and infusions redressed. Stitches removed. Perfectly clean. Eye feels better. Corneal ulcer is not spreading and is partly filled in. 3/20/30. Left ear examination (Dr Winston). There is considerable blood clot in the external auditory canal which when removed left a red ulcerative area in the external auditory canal. The ear drum is normal in appearance. The right ear is normal in appearance. 3/22/30. Patient complains of shooting pains behind left ear up over left parietal region and down into lower left face (returning function in fifth nerve). There is slight function of seventh left corner of mouth can be drawn to left a little. Generally seems to be doing well. Urotropin and sod um discontinued because of nausea. 3/26/30. Cornea shows infiltrated area at seven o'clock. There is decided improvement in the corneal ulcera-

ity and hesitation in the approximation of the cords. When they do reach the midline, however, the approximation and tension are good. The hesitation, when it is apparent, is symmetrical. This cannot be called an abnormality, inasmuch as it is often noticeable in normal individuals.

Bárány Examination (2/25/30—Dr Winston)—(1) Spontaneous nystagmus when looking up, down, right, and left. (2) Both ears are nonresponsive in their vestibular portions. There is slight impairment in hearing in the left ear. These findings indicate definitely the presence of a brain lesion. Both cerebellopontile angles can be definitely excluded. The cerebellum appears to be uninvolved. I believe we are dealing with a brain stem lesion.

x-Ray Examination (3/4/30)—No evidence of a tumor, but the occipital region shows evidence of a previous operation.

Operation (3/13/30—Dr Temple Fay)—Transtentorial exploratory craniectomy. Left cerebellopontile tumor removed. An occipital flap was devised so as to approach the temporo-occipital lobe. The patient's condition and her frail, emaciated state did not warrant the time needed for a cosmetic effect. A rapid decompressive craniectomy was therefore done. The bone was removed down to the level of the lateral sinus. The dura was then opened and a flap turned back on the sinus. There was a large vein entering the lateral sinus from the temporosphenoidal lobe. This was ligated with difficulty, but without hemorrhage, and sectioned. The pachianian body was then encountered over the occipital lobe with a plexus of veins from the cortex, entering the tentorial dura. With three silk ligatures, these vessels and the pachianian bodies were ligated on each side and division made between the ligatures. This immediately released the occipital pole which was then elevated and the tentorium was noted to be bulging upward the right ventricle having been tapped, allowed displacement of the cerebrum as the fluid drained away.

The incisura was encountered and found to be adherent to the upper surface of the cerebellum and the crus. These structures were firmly crowded against its edge so that it had cut into the boggy peduncle. By use of a special reversed silver clamp, the tentorium was sectioned from the incisura to the lateral sinus and backward toward the torcula. This permitted easy access into the angle and over the superior surface of the cerebellum. A boggy mass presented, with the appearance of a subcortical cyst in the region of the anterior portion of the cerebellum directly in the cerebellopontile angle above and lateral to the pons. An instrument was introduced into the boggy area and an ounce of fluid escaped, apparently a cyst or a dilated fourth ventricle. The collapse of this cyst gave ample room for further exploration. A true cystic tumor was disclosed in the upper lateral aspect of the angle. This was opened and yellowish fluid appeared. At the same time a frank hemorrhage was encountered from the petrosal vein. This was controlled after some difficulty with packing and muscle graft. When the hemorrhage was controlled, the packing was removed and the field reexplored. A cystic tumor, through which the seventh and eighth nerves apparently passed, was dislodged from the upper angle and freely opened. In attempting to remove the tumor from its fixed base a small artery was ruptured. This was clearly seen, but offered great difficulty because of its depth, and it was

Special Reports—Bárány test (Dr Lewis Fisher) Suspicious of a cerebellar lesion (left) Cystoscopic shows small firm clean prostate

\times Ray findings Increased density in the left antrum due to pathologic involvement Skull shows normal sella There is a calcified pineal body present Convolutional and suture markings normal There is increased intracranial pressure or evidence of a brain tumor shown

Operation (2/29/30—Dr Temple Fay)—Left transtentorial craniotomy A horseshoe incision was made at the base of the neck The galea and scalp rapidly reflected with general oozing due to intracranial pressure The left ventricle was tapped and clear colorless fluid under great pressure encountered Bleeding was controlled and a bone 5 by 5 cm removed down to the lateral sinus The dural flap was opened with grayish exudate in the sulci A pachyionian body was encountered and ligated entering the lateral sinus The left occipital lobe was then elevated exploration made to the crus including the pineal cisterna venae magnae cerebri The left cerebellar hemisphere was bulging soft and swollen The cerebellopontile angle was negative Cerebrospinal fluid was encountered The cisterna pontis tentorium split from the incisura to the lateral sinus and then back to the torcular Hæde decompression of the tentorium made A cannula was then introduced into the boggy cerebellum but no fluid was encountered The vermis was explored and found to be negative The anterior surface of the cerebellum was explored and also found to be negative The patient's condition was good throughout the operation The blood pressure never fell below 98 and was mostly above 114 Exploration was uneventful except for one cortical vein hemorrhage which was controlled by muscle graft Before operation 50 cc of glucose was given then 50 cc of glucose and 250 cc of saline given after the operation

Progression Notes—2/8/30 Pupils unequally dilated right 7 mm left 3 mm 2/12/30 Spinal puncture pressure remained at 40 mm No ill effects 2/14/30 Vomiting 2/15/30 Suffering with intense headache localized in occipital region vomited 2/16/30 Condition the same Had tests for sense of smell 2/19/30 Swelling of disks bilaterally to 3 diopters 2/20/30 Severe headache for past thirty six hours Had lumbar puncture 2/22/30 Has bad ache at neck and headache Has distinct lateral nystagmus Is disoriented for time 2/23/30 Condition unchanged 2/25/30 Headache less and clearer mentally 2/26/30 Choking of disks 4 diopters bilaterally 2/27/30 Rapidly worse terrific pain in left occipital temporal region 2/29/30 Left transtentorial craniotomy Patient stood operation well 3/1/30 Postoperative condition excellent 3/2/30 Satisfactory condition Complains of pains in head is restless Talks rationally 3/3/30 Improving Temperature 101 \pm respirations 28 pulse 120 blood pressure 102/52 3/4/30 Improved but restless Moved from bed and put in crib Incontinent since operation Right pupil dilated twice the normal size 3/5/30 Drowsy condition alarming Blood pressure 90/40 Symptoms of bronchial pneumonia present Stuporous but can be aroused Pulse 140 rate 40 temperature 106.2 Sudden rise in temperature and pulse with myosis and paralysis of right hand suggest hemorrhage in peduncle or pons 3/6/30 Patient died at 8:32 A.M.

tion 3/30/30 There is now, instead of hyperesthesia of face, an anesthesia with complete absence of fifth motor function. Histology of lesion of ganglioneuroma would fit in with after picture with this patient. There has been considerable improvement in all other functions. 4/2/30 Patient seems to have a slight nasal congestion for past two days. Incision does not seem as good in places. General condition good. Sleeps well and eats likewise. Patient easily excited and when this condition exists, she has a vomiting spell. 4/7/30 Patient feels fine. Incision crusted on top and complains of pain in left eye, which is dilated. Evidence of a beginning opacity and corneal injection. Incision line cleansed with ether and touched with iodine. Healing slowly. Infection is superficial only. 4/18/30. Patient discharged in good condition.

Case III.—P. B., male, aged thirty years, admitted to Episcopal Hospital, January 30, 1930.

Chief Complaint—On admission the patient complained of severe headache and vertigo.

Present Illness—Was in good health until 12/18/29, when he had an attack of vertigo prior to retiring. He slept well that night, but awakened the next morning with vertigo and a throbbing headache, as well as nausea and vomiting. He was in bed several days and the physician diagnosed his case as nephritis. Since then he has been out of bed, but is not able to work. Still complains of vertigo, a throbbing headache, nausea, and vomiting, with increasing weakness. He urinates dark urine during the day. Has no pain or difficulty in starting the stream. He also complains of numbness of the left thigh, anteriorly.

Past History—Patient had chickenpox and measles. Chorea in 1911. General health has always been good. Never had operation or any injury.

Family History—Father died of pneumonia. Mother, three brothers, and three sisters living and well. One brother died in infancy. Wife living and well. No children.

Physical Examination—Well developed male, aged thirty years. Ears, nose, and neck negative. Eyes show a slight external rotation of the right eye. Left pupil, 2 mm. responds to light and in accommodation and convergence. Right pupil, 4 mm. responds to light and in accommodation and convergence. The left however, shows a small white spicule attached to the upper margin of the iris. Mouth mucous membrane normal. Tonsils show the pillars torn loose and dependent at their lower part. Chest rales at the right base anteriorly. Chest otherwise physiologic. Heart is normal no murmurs. Extremities are negative.

Neurological Examination—Patient shows definite signs of asynergia when placed upon the floor and in attempting to rise he cannot do so without assistance. Finger to-nose test on each side is slightly ataxic. In walking he tends to stagger to the right. Nystagmus is not present. He is dull mentally and responds slowly. No intrinsic paralysis of the upper or lower extremities. The reflexes in the lower extremities are diminished, but not absent. Cranial nerves are normal. No corneal anesthesia. Sensory examination for pain, touch position and vibration is normal.

Special Reports—Bárány test (Dr Lewis Fisher) Suspicious of a cerebellar lesion (left) Cystoscopy shows small firm clean prostate

x Ray findings Increased density in the left antrum due to pathologic involvement. Skull shows normal sella. There is a calcified pineal body present. Convolutional and suture markings normal. There is increased intracranial pressure or evidence of a brain tumor shown.

Operation (2/29/30—Dr Temple Fay)—Left transtentorial craniotomy. A horseshoe incision was made at the base of the neck. The galea and scalp rapidly reflected with general oozing due to intracranial pressure. The left ventricle was tapped and clear colorless fluid under great pressure encountered. Bleeding was controlled and a bone 5 by 5 cm removed down to the lateral sinus. The dural flap was opened with grayish exudate in the sulci. A pacchionian body was encountered and ligated entering the lateral sinus. The left occipital lobe was then elevated. Exploration made to the crus including the pineal cisterna venae magnae cerebri. The left cerebellar hemisphere was bulging soft and swollen. The cerebellopontile angle was negative. Cerebrospinal fluid was encountered. The cisterna pontis tentorium split from the incisura to the lateral sinus and then back to the torcular. Wide decompression of the tentorium made. A cannula was then introduced into the boggy cerebellum but no fluid was encountered. The vermis was explored and found to be negative. The anterior surface of the cerebellum was explored and also found to be negative. The patient's condition was good throughout the operation. The blood pressure never fell below 98 and was mostly above 114. Exploration was uneventful except for one cortical vein hemorrhage which was controlled by muscle graft. Before operation 50 cc of glucose was given, then 50 cc of glucose and 250 cc of saline given after the operation.

Progression Notes—2/8/30 Pupils unequally dilated right 7 mm left 3 mm 2/12/30 Spinal puncture pressure remained at 40 mm. No ill effects 2/14/30 Vomiting 2/15/30 Suffering with intense headache localized in occipital region vomited 2/16/30 Condition the same. Had tests for sense of smell 2/19/30 Swelling of disks bilaterally to 3 diopters 2/20/30 Severe headache for past thirty six hours. Had lumbar puncture 2/22/30 Has bad ache at neck and headache. Has distinct lateral nystagmus. Is disoriented for time 2/23/30 Condition unchanged 2/25/30 Headache less and clearer mentally 2/26/30 Choking of disks 4 diopters bilaterally 2/27/30 Rapidly worse terrific pain in left occipital temporal region 2/29/30 Left transtentorial craniotomy. Patient stood operation well 3/1/30 Postoperative condition excellent 3/2/30 Satisfactory condition. Complains of pains in head is restless. Talks rationally 3/3/30 Improving. Temperature 101 F respirations 28 pulse 120 blood pressure 102/52 3/4/30 Improved but restless. Moved from bed and put in crib. Incontinent since operation. Right pupil dilated twice the normal size 3/5/30 Drowsy condition alarming. Blood pressure 90/40. Symptoms of bronchial pneumonia present. Stuporous but can be aroused. Pulse 140 rate 40 temperature 106.2 Sudden rise in temperature and pulse with myosis and paralysis of right hand suggest hemorrhage in peduncle or pons 3/6/30 Patient died at 8:32 A.M.

tion 3/30/30. There is now, instead of hyperesthesia of face, an anesthesia with complete absence of fifth motor function. Histology of lesion of ganglion neuroma would fit in with after-picture with this patient. There has been considerable improvement in all other functions. 4/2/30 Patient seems to have a slight nasal congestion for past two days. Incision does not seem as good in places. General condition good. Sleeps well and eats likewise. Patient easily excited and when this condition exists, she has a vomiting spell. 4/7/30 Patient feels fine. Incision crusted on top and complains of pain in left eye, which is dilated. Evidence of a beginning opacity and corneal infection. Incision line cleansed with ether and touched with iodine. Healing slowly. Infection is superficial only. 4/18/30 Patient discharged in good condition.

Case III.—P. B., male, aged thirty years, admitted to Episcopal Hospital, January 30, 1930.

Chief Complaint—On admission the patient complained of severe headache and vertigo.

Present Illness—Was in good health until 12/18/29, when he had an attack of vertigo prior to retiring. He slept well that night, but awoke the next morning with vertigo and a throbbing headache, as well as nausea and vomiting. He was in bed several days and the physician diagnosed his case as nephritis. Since then he has been out of bed, but is not able to work. Still complains of vertigo, a throbbing headache, nausea, and vomiting, with increasing weakness. He urinates dark urine during the day. Has no pain or difficulty in starting the stream. He also complains of numbness of the left thigh, anteriorly.

Past History—Patient had chickenpox and measles. Chorea in 1911. General health has always been good. Never had operation or any injury.

Family History—Father died of pneumonia. Mother, three brothers and three sisters living and well. One brother died in infancy. Wife living and well. No children.

Physical Examination—Well-developed male, aged thirty years. Ear, nose and neck negative. Eyes show a slight external rotation of the right eye. Left pupil, 2 mm. responds to light and in accommodation and convergence. Right pupil 4 mm. responds to light and in accommodation and convergence. The left however shows a small white specule attached to the upper margin of the iris. Mouth mucous membrane normal. Tonsils show the pillars torn loose and dependent at their lower part. Chest rales at the right base anteriorly. Chest otherwise physiologic. Heart is normal, no murmurs. Extremities are negative.

Neurological Examination—Patient shows definite signs of ataxia when placed upon the floor and in attempting to rise he cannot do so without assistance. Finger to nose test on each side is slightly ataxic. In walking he tends to stagger to the right. Nystagmus is not present. He is dull mentally and responds slowly. No intrinsic paralysis of the upper or lower extremities. The reflexes in the lower extremities are diminished but not absent. Cranial nerves are normal. No corneal anesthesia. Sensory examination for pain, touch, position and vibration is normal.

Special Reports—Bárány test (Dr Lewis Fisher) Suspicious of a cerebellar lesion (left) Cystoscopic shows small firm clean prostate

\times Ray findings Increased density in the left antrum due to pathologic involvement Skull shows normal sella There is a calcified pineal body present Convolutional and suture markings normal There is increased intracranial pressure or evidence of a brain tumor shown

Operation (2/29/30—Dr Temple Fay)—Left transtentorial craniotomy A horseshoe incision was made at the base of the neck The galea and scalp rapidly reflected with general oozing due to intracranial pressure The left ventricle was tapped and clear colorless fluid under great pressure encountered Bleeding was controlled and a bone 5 by 5 cm removed down to the lateral sinus The dural flap was opened with grayish exudate in the sulci A pachyionian body was encountered and ligated entering the lateral sinus The left occipital lobe was then elevated exploration made to the crus, including the pineal cisterna venae magnae cerebri The left cerebellar hemisphere was bulging soft, and swollen The cerebellopontile angle was negative Cerebrospinal fluid was encountered The cisterna pontis tentorium split from the incisura to the lateral sinus and then back to the torcular Wide decompression of the tentorium made A cannula was then introduced into the boggy cerebellum but no fluid was encountered The vermis was explored and found to be negative The anterior surface of the cerebellum was explored and also found to be negative The patient's condition was good throughout the operation The blood pressure never fell below 98 and was mostly above 114 Exploration was uneventful except for one cortical vein hemorrhage, which was controlled by muscle graft Before operation 50 cc of glucose was given then 50 cc of glucose and 250 cc of saline given after the operation

Progression Notes—2/8/30 Pupils unequally dilated right 7 mm left 3 mm 2/12/30 Spinal puncture pressure remained at 40 mm No ill effects 2/14/30 Vomiting 2/15/30 Suffering with intense headache localized in occipital region vomited 2/16/30 Condition the same Had tests for sense of smell 2/19/30 Swelling of disks bilaterally to 3 diopters 2/20/30 Severe headache for past thirty six hours Had lumbar puncture 2/22/30 Has bad ache at neck and headache Has distinct lateral nystagmus Is disoriented for time 2/23/30 Condition unchanged 2/25/30 Headache less and clearer mentally 2/26/30 Choking of disks 4 diopters bilaterally 2/27/30 Rapidly worse terrific pain in left occipital temporal region 2/29/30 Left transtentorial craniotomy Patient stood operation well 3/1/30 Postoperative condition excellent 3/2/30 Satisfactory condition Complains of pains in head is restless Talks rationally 3/3/30 Improving Temperature 101 F respirations 28 pulse 120 blood pressure 102/52 3/4/30 Improved but restless Moved from bed and put in crib Incontinent since operation Right pupil dilated twice the normal size 3/5/30 Drowsy condition alarming Blood pressure 90/40 Symptoms of bronchial pneumonia present Stuporous but can be aroused Pulse 140 rate 40 temperature 106.2 Sudden rise in temperature and pulse with myosis and paralysis of right hand suggest hemorrhage in peduncle or pons 3/6/30 Patient died at 8:32 A.M.

Diagnosis.—Subcortical glioma, left cerebellar hemisphere involving peduncle.

Discussion.—The diagnosis was difficult to make in this case because of the few local symptoms, the headache, vomiting, and periodic attacks probably being due to intermittent obstruction of the aqueduct by the tumor which proved to be the size of a walnut, completely filling the fourth ventricle. The intense intracranial pressure and choking of the disk indicated the probability of a posterior fossa lesion, although difficulty in differentiating the few cerebellar signs from those of the opposite frontal lobe was confusing. The Bárány gave the only clue as to the laterality of the lesion and as the autopsy disclosed the tumor as being in the midline, this would have made exploration from either side possible, its subdural situation made it impossible to remove. The case is of distinct interest in that the transtentorial approach was used and gave an adequate decompression to the cerebellum, as well as an immediate postoperative recovery which was satisfactory. The sudden death occurred after transferring the patient from one bed to another in which it was reported that he fell and struck his head. The orderly on duty could not give a clear account of what had happened. Immediate signs of a pontile hemorrhage ensued as evidenced by the rapid rise in temperature, a paralysis of the left side of the face, of cortical type, and paralysis of the right arm and leg. All efforts to control the rising temperature and falling blood pressure were unavailing, and the patient finally developed pulmonary edema and died on the eighth day following operation.

Autopsy revealed the central location of the tumor, as well as a laceration of the parieto-occipital portion of the brain which had herniated against the former decompression. From the necropsy report, a small purulent collection was found. It will be noted in the operative report that a green exudate was present at the time the dura was opened. This may or may not have been an error in technic. It was not, however, a determining factor in the outcome of the case.

Case IV—E. P. female aged forty one years admitted to Temple University Hospital May 20, 1930

Chief Complaint—Paralysis of entire left side of the face Occipital headache and staggering gait

Present Illness—Headaches began in October 1929 only on stooping No headache if head was held still, motion of head in any direction produced this headache sharp and vibratory in nature lasting only several seconds Had many infected teeth extracted in March 1930 Headaches at times spread to vertex on stooping over Has been more severe recently Has lost power of left eyelid eye is constantly open and has caused considerable irritation Has noticed a tendency to walk to left No vomiting

Past History—Measles chickenpox, mumps and diphtheria as a child Typhoid fever at thirty five years Breast amputation (left) for tumor April 1930 No previous mental condition

Family History—Father, mother, and two brothers living and well

Physical Examination—Fairly well nourished female Head grossly negative Eyes pupils are dilated regular equal react to light and accommodation left more sluggishly ocular movement full lateral nystagmus Lagophthalmos of left eye inability to fully close eye Conjunctivitis and epiphora of the left eye Ears and nose are grossly negative Mouth considerable artificial denture Gums show some pyorrhea Tongue is clean protrudes in midline no tremor Tonsils small but infected Neck is negative Chest there is a scar on the left side from recent left breast amputation Lungs there is some dulness at the left apex Breath sounds normal Heart borders in normal limits sounds fair and regular Suggestion of soft systolic murmur at apex Abdomen is grossly negative There is no gross pathology of the extremities

Neuromuscular There is marked paralysis of the left face peripheral type including articularis oculi No sensory disturbance Upper extremities the reflexes are equal and normally active The finger to nose test is negative Lower extremities the reflexes are equal and normally active There is no Babinski or ankle clonus

Eye Examination—5/20/30 O. D. palpebral fissure wider than that of left one O. S. lagophthalmos Slight ectropion of lower left lid with reddening of margin of same lid Conjunctiva of left eye slightly injected Cornea a bit hazy O. S. anterior chamber is normal Pupils are round 5 mm react to light accommodation and consensually Muscle movements and convergence full Slight nystagmus present in extreme lateral fields of rotation Tension is normal

Fundus O. S. media not clear due to irregularity of the anterior surface of the lens and the presence of an air vacule of the same lens Disk oval hyperemic with hazy poles and a hazy temporal margin Slight circum papillary haze Disk details are not discernible No swelling of the disk Connective tissue tags are present on the disk which do not obliterate disk details The vessels are 2-3 (artery vein ratio) Veins are overfull slightly tortuous Arteriovenous crossings present without compression no variation in vessel caliber No hemorrhages no exudates seen in the periphery Macula fine granular O. D. media clear Disk is oval slightly hyperemic

Diagnosis.—Subcortical glioma, left cerebellar hemisphere involving peduncle.

Discussion.—The diagnosis was difficult to make in this case because of the few local symptoms, the headache, vomiting, and periodic attacks probably being due to intermittent obstruction of the aqueduct by the tumor which proved to be the size of a walnut, completely filling the fourth ventricle. The intense intracranial pressure and choking of the disk indicated the probability of a posterior fossa lesion, although difficulty in differentiating the few cerebellar signs from those of the opposite frontal lobe was confusing. The Bárány gave the only clue as to the laterality of the lesion and as the autopsy disclosed the tumor as being in the midline, this would have made exploration from either side possible, its subdural situation made it impossible to remove. The case is of distinct interest in that the transtentorial approach was used and gave an adequate decompression to the cerebellum, as well as an immediate postoperative recovery which was satisfactory. The sudden death occurred after transferring the patient from one bed to another in which it was reported that he fell and struck his head. The orderly on duty could not give a clear account of what had happened. Immediate signs of a pontile hemorrhage ensued as evidenced by the rapid rise in temperature, a paralysis of the left side of the face, of cortical type, and paralysis of the right arm and leg. All efforts to control the rising temperature and falling blood pressure were unavailing, and the patient finally developed pulmonary edema and died on the eighth day following operation.

Autopsy revealed the central location of the tumor, as well as a laceration of the parieto-occipital portion of the brain which had herniated against the former decompression. From the necropsy report, a small purulent collection was found. It will be noted in the operative report that a green exudate was present at the time the dura was opened. This may or may not have been an error in technic. It was not, however, a determining factor in the outcome of the case.

Case IV --E. P., female, aged forty one years admitted to Temple University Hospital May 20, 1930

Chief Complaint —Paralysis of entire left side of the face Occipital headache and staggering gait

Present Illness —Headaches began in October, 1929 only on stooping No headache if head was held still, motion of head in any direction produced this headache sharp and vibratory in nature, lasting only several seconds Had many infected teeth extracted in March 1930 Headaches at times spread to vertex on stooping over Has been more severe recently Has lost power of left eyelid eye is constantly open and has caused considerable irritation Has noticed a tendency to walk to left No vomiting

Past History —Measles, chickenpox, mumps and diphtheria as a child Typhoid fever at thirty five years Breast amputation (left) for tumor April, 1930 No previous mental condition

Family History —Father, mother, and two brothers living and well

Physical Examination —Fairly well nourished female Head grossly negative Eyes pupils are dilated regular equal react to light and accommodation left more sluggishly ocular movement full lateral nystagmus Lagophthalmos of left eye inability to fully close eye Conjunctivitis and epiphora of the left eye Ears and nose are grossly negative Mouth considerable artificial denture Gums show some pyorrhea Tongue is clean protrudes in midline no tremor Tonsils small but infected Neck is negative Chest, there is a scar on the left side from recent left breast amputation Lungs, there is some dulness at the left apex Breath sounds normal Heart borders in normal limits, sounds fair and regular Suggestion of soft systolic murmur at apex Abdomen is grossly negative There is no gross pathology of the extremities

Neuromuscular There is marked paralysis of the left face peripheral type including articularis oculi No sensory disturbance Upper extremities the reflexes are equal, and normally active The finger to nose test is negative Lower extremities the reflexes are equal and normally active There is no Babinski or ankle clonus

Eye Examination —5/20/30 O D, palpebral fissure wider than that of left one O S, lagophthalmos Slight ectropion of lower left lid with reddening of margin of same lid Conjunctiva of left eye slightly injected Cornea a bit hazy O S, anterior chamber is normal Pupils are round 5 mm react to light accommodation and consensually Muscle movements and convergence full Slight nystagmus present in extreme lateral fields of rotation Tension is normal

Fundus O S media not clear due to irregularity of the anterior surface of the lens and the presence of an air vacule of the same lens Disk oval hyperemic with hazy poles and a hazy temporal margin Slight circum papillary haze Disk details are not discernible No swelling of the disk Connective tissue tags are present on the disk which do not obliterate disk details The vessels are 2 3 (artery vein ratio) Veins are overfull, slightly tortuous Arteriovenous crossings present without compression no variation in vessel caliber No hemorrhages no exudates seen in the periphery Macula fine granular O D media clear Disk is oval slightly hyperemic

Diagnosis.—Subcortical glioma, left cerebellar hemisphere involving peduncle.

Discussion.—The diagnosis was difficult to make in this case because of the few local symptoms, the headache, vomiting, and periodic attacks probably being due to intermittent obstruction of the aqueduct by the tumor which proved to be the size of a walnut, completely filling the fourth ventricle. The intense intracranial pressure and choking of the disk indicated the probability of a posterior fossa lesion, although difficulty in differentiating the few cerebellar signs from those of the opposite frontal lobe was confusing. The Bárány gave the only clue as to the laterality of the lesion and as the autopsy disclosed the tumor as being in the midline, this would have made exploration from either side possible, its subdural situation made it impossible to remove. The case is of distinct interest in that the transtentorial approach was used and gave an adequate decompression to the cerebellum, as well as an immediate postoperative recovery which was satisfactory. The sudden death occurred after transferring the patient from one bed to another in which it was reported that he fell and struck his head. The orderly on duty could not give a clear account of what had happened. Immediate signs of a pontile hemorrhage ensued as evidenced by the rapid rise in temperature, a paralysis of the left side of the face, of cortical type, and paralysis of the right arm and leg. All efforts to control the rising temperature and falling blood pressure were unavailing, and the patient finally developed pulmonary edema and died on the eighth day following operation.

Autopsy revealed the central location of the tumor, as well as a laceration of the parieto occipital portion of the brain which had herniated against the former decompression. From the necropsy report a small purulent collection was found. It will be noted in the operative report that a green exudate was present at the time the dura was opened. This may or may not have been an error in technic. It was not, however, a determining factor in the outcome of the case.

Case IV—E. P., female, aged forty one years admitted to Temple University Hospital May 20 1930

Chief Complaint—Paralysis of entire left side of the face Occipital headache and staggering gait

Present Illness—Headaches began in October 1929 only on stooping No headache if head was held still motion of head in any direction produced this headache sharp and vibratory in nature lasting only several seconds Had many infected teeth extracted in March 1930 Headaches at times spread to vertex on stooping over Has been more severe recently Has lost power of left eyelid eye is constantly open and has caused considerable irritation Has noticed a tendency to walk to left No vomiting

Past History—Measles, chickenpox, mumps, and diphtheria as a child Typhoid fever at thirty five years Breast amputation (left) for tumor April 1930 No previous mental condition

Family History—Father, mother, and two brothers living and well

Physical Examination—Fairly well nourished female Head grossly negative Eyes pupils are dilated, regular equal react to light and accommodation left more sluggishly ocular movement full lateral nystagmus Lagophthalmos of left eye, inability to fully close eye Conjunctivitis and epiphora of the left eye Ears and nose are grossly negative Mouth considerable artificial denture Gums show some pyorrhea Tongue is clean protrudes in midline no tremor Tonsils small but infected Neck is negative Chest there is a scar on the left side from recent left breast amputation Lungs there is some dulness at the left apex Breath sounds normal Heart, borders in normal limits sounds fair and regular Suggestion of soft systolic murmur at apex Abdomen is grossly negative There is no gross pathology of the extremities

Neuromuscular There is marked paralysis of the left face peripheral type including articularis oculi No sensory disturbance Upper extremities the reflexes are equal and normally active The finger to nose test is negative Lower extremities the reflexes are equal and normally active There is no Babinski or ankle clonus

Eye Examination—5/20/30 O. D. palpebral fissure wider than that of left one O. S. lagophthalmos Slight ectropion of lower left lid with reddening of margin of same lid Conjunctiva of left eye slightly injected Cornea a bit hazy O. S. anterior chamber is normal Pupils are round 5 mm react to light accommodation and consensually Muscle movements and convergence full Slight nystagmus present in extreme lateral fields of rotation Tension is normal

Fundus O. S. media not clear due to irregularity of the anterior surface of the lens and the presence of an air vacule of the same lens Disk oval hyperemic with hazy poles and a hazy temporal margin Slight circum papillary haze Disk details are not discernible No swelling of the disk Connective tissue tags are present on the disk which do not obliterate disk details The vessels are 2/3 (artery vein ratio) Veins are overfull, slightly tortuous Arteriovenous crossings present without compression no variation in vessel caliber No hemorrhages no exudates seen in the periphery Macula fine granular O. D. media clear Disk is oval slightly hyperemic

with hazy details of the disk, with blurred poles, as well as of the upper part of temporal margin. Narrow circum papillary haze. Few connective tissue tags seen on disk. Vessels are less overfull, especially veins. Periphery is like its fellow. Macula, very finely granular. Summary and impression: Seventh nerve paresis (peripheral), ectropion (slight). Nystagmus, neuroretinitis, more marked in O.S. Myopic astigmatism. Recommendations: Field studies. Slit lamp study. Local treatment to the eye will be outlined.

Reexamination of fundus. Does not reveal swelling of the disks although the left disk is 1 D higher than the right.

Slit lamp study, 5/21/30 O.S., cornea shows areas of superficial denudation of the epithelial surface. No signs of infiltration. Aqueous normal. Iris, normal pattern seen. Lens shows very superficial irregularity in the subcapsular layer, and a few isolated white brilliant spots in the adult nucleus. O.D., no abnormalities seen.

Special Reports—5/20/30 Bárány test. Spontaneous nystagmus on looking in all directions. There is a marked diminution in the duration of nystagmus and vertigo after turning with a disproportion between the two. The right ear responds fairly well to caloric stimulation in all of its portions. Hearing is good in this ear. There is a total loss of vestibular function from the left ear. Hearing is markedly impaired in this ear. The findings strongly indicate the presence of a brain mass lesion. The findings are not typical of those observed in an angle lesion, but rather suggest a lesion involving the left cerebellopontile angle secondarily. Conclusions: I believe we are dealing with a lesion high up in the brain stem involving the left cerebellopontile angle secondarily.

x-Ray findings, 5/20/30 Part of the frontal area, with extension upward along the frontoparietal suture on the right side, shows evidence of rarefaction. There are numerous calcifications in the pachionian area. The sella turcica is shallow, appears mottled, with an area suggesting calcification. The frontal sinuses are very large and prominent.

Lumbar puncture, 5/22/30 Initial pressure 14 mm mercury. Coughing made pressure rise to 16 mm mercury. Jugular pressure, right, with no rise. Jugular pressure, left, with no rise. Bilateral pressure rose to 18 mm. mercury, and remained at 18 mm mercury. Coughing and straining caused slight millimeter rise. Fluid clear and colorless.

Diagnosis: Increased intracranial pressure.

Gruskin test: Hemolyzed so that test is unsatisfactory. Hollinsworth 2 plus positive.

Operation (6/4/30—Dr Temple Fay)—Exploratory transtentorial craniotomy. After the usual scalp preparation an occipital flap was so designed to expose the temporal and occipital lobes at the left of the lateral sinus, carrying the bone opening close to the mastoid. The incision was extended parallel to the midline to the nape of the neck and as high as the parietal area, thence laterally to just above the ear and posteriorly over the tip of the mastoid. The oblong bone flap thus described was broken back without difficulty. The posterior fossa was exposed after freeing the muscles by removal of the bone over the cerebellum on the left. The dura was then opened and the large venous channels connecting the occipital lobe with the

lateral sinus. Three large collections of veins were ligated after careful exposure and the occipital pole freed and elevated. The tentorium at once appeared and seemed extremely firm and hard in the region of the lower part of the petrous extending toward the posterior clinoid process at the angle. The involvement lay below the tentorium. The occipital lobe was entered by a brain cannula, and clear, colorless fluid escaped from the posterior horn of the ventricles. The lobe was then elevated and the incisura of the tentorium disclosed. Silver clips were placed on each side and a section of the tentorium revealed the upper surface of the cerebellum and the cerebello-pontile angle. A gristle like tumor, flat, and firmly attached to the dura, was exposed in the outer portion of the cerebellum. The tumor invaded the cerebellar hemisphere, and was about the size of a walnut. The infiltrated part of the tumor involved the eighth nerve and the dura along the sigmoid sinus. It was evident that an infiltrating lesion probably metastatic in origin was present and because of its firm attachment to the lateral sinus this structure was ligated and sectioned and the cerebellum was thus freed from its tentorial roof above and its lateral confines of the sinus. The tumor was then removed by partial finger dissection and electric cautery. The eighth nerve sectioned and a bulbous tumor of this structure removed by electric cautery. A dissection of the invading thickened plaque from the lateral sinus and sigmoid was made by the electric cautery and removed completely. The attachments and base of the tumor were fulgurated. Hemostasis was controlled. The tumor bed was inspected, stumps of the lateral sinus doubly ligated and the bone flap replaced with a silver wire fixation. Under skin and subcutaneous closure with silk. Decompression of the angle and posterior fossa permitted. The dura was sewed intact along the parieto-temporal margin. Drainage introduced in the upper portion of the wound. During the procedure the patient received 60 cc glucose and 200 cc saline. Later 300 cc citrated blood were given. The time of the operation was four and one half hours.

Neuropathologic Findings—Microscopical description. A frozen section shows in the soft portion of the tumor collections of epithelial cells grouped in large islands with a tendency to group around a small open space forming pseudoacini. The morphology of the individual cells fits in with the epithelial tissue with small amounts of chromatin and numerous mitotic figures. In one hard nodule within the dura are small nests of cells that have become modified in their appearance as a result of being wedged in connective tissue though it does have the appearance of a sclerosing cancer.

Microscopical Diagnosis Metastatic carcinoma of the brain (Dr. N. W. Winkelmann)

Progression Notes—5/20/30 Patient comfortable in bed. Reexamination of fundus. 5/21/30 Slit lamp study of eyes. Blood count 5/22/30. Lumbar puncture 5/23/30. Condition good. No effects from lumbar puncture. 5/24/30. Condition unchanged. 5/25/30 Discharged. Condition unimproved. 6/1/30 Patient readmitted for operation. 6/2/30 Blood taken for complete count. 6/4/30 Exploratory craniotomy. 6/6/30 Patient responded fairly well from operation. Temperature, pulse and respiration have gradually returned to normal. His difficulty at times in obtaining

the right word. Nausea especially on moving from side to side. The left facial weakness is improved, and the patient can close the eye, and draw up the corners of the mouth. Drain is removed and the patient refuses food and is given fluid by enemas. 6/7/30. Patient complains of pain over bladder region. There is no marked distention. Catheterized. Condition good. 6/9/30. General condition good. Temperature, pulse, and respiration, and blood pressure normal. Complains of weakness of left arm. Recovering most of the facial weakness of the left side. 6/13/30. Condition unchanged. Left arm stronger. Shows an alexia, being unable to recall letters of the alphabet. 6/15/30. Feels stronger, out of bed. Very little residual paralysis of the left face and eyelid. Alexia persists. General condition good. Discharged.

Case V.—Mrs A. F. D., female, age twenty-five years, admitted to Temple University Hospital, June 6, 1930, referred by Dr Weston D Bayley.

Chief Complaint (6/2/30—notes by Dr Weston D Bayley)—Has had hay fever and rose cold. Dr Mackenzie operated on nose for that. Was brought to Dr Mackenzie in March, 1923 for distress in the right ear and impaired hearing. This proved to be tumor in the tympanum. Radical mastoid operation, tumor removed, severe hemorrhage (jugular bulb). Dr Sappington, 6/5/27, diagnosed "cellular fibroma of the polyp type, or possible sarcoma." Puberty at twelve years. Mentally depressed and nervous. Was out of school for a year. Father says she would never go away from home, and did not do so until she married and went south. No pregnancies. Dr Mackenzie examined her eyes in July, 1925. Fundus normal then. Again in 1927, similar observations. Findings today (6/2/30). Pupils react, left a shade larger than the right. Direct examination O.D., disk swollen, several small hemorrhages at edge or disk margin. Swelling of disk is about 3 diopters. O.S. same general appearance as O.D. Disk swollen, with blurred outlines. Engorgement of veins.

Present Illness (6/2/30—Dr Weston D Bayley)—Patient free from headache until four months ago. Then then developed severe, throbbing, with maximum intensity centrally in occipital region, extending from thence sometimes on one side, sometimes on the other side, sometimes bilaterally over the vertex to the orbits. These are worse in the morning, and may awaken her from sleep. There has been much nausea, and some vomiting most early in the morning. She has thus vomited daily for a period of weeks often without nausea. The vomiting, as described, is not projectile, but the impulse of vomiting may start a headache, as above described. There has been no diplopia, tinnitus, nor vertigo. She describes that after a long train trip last July, for three weeks, objects viewed appeared to be rapidly moving up and down vertically. This same experience was noted last January, continuing for five weeks, but it has not recurred since. She has not noticed any local twitchings nor weakness. Is right-handed, although she

and the tooth is not devitalized. Patient is nervous and apprehensive because of our present detailed studies of her.

Physical Examination (6/2/30—Dr Weston D. Bixley)—Slight build looks to be in fair health. Pupils appear equal and react normally. No nystagmus. Muscular system poorly developed. Dynamometer grasps 40 in both hands. Muscle groups of all limbs studied by resistance show no localized weakness. Slight static ataxia in Romberg position. Deep reflexes are very free especially the right arm and leg. No ankle clonus. No sensory phenomena. Bilateral choked disks. No involvement of those of seventh nerve on operated side. 6/4/30 The tricep and forearm reflexes which two days ago appeared much more active on the right side are reexamined today and not verified. Conference today with Drs Mackenzie and Post who bring roentgenograms of head one showing apparent pathology on upper margin of petrous outward from the internal auditory meatus. The margin appears ragged as compared with opposite side and there is a small shadow adjacent to this. It is decided to have a conference with Dr Temple Fay. 6/6/30 (Notes by Dr Temple Fay) There is no evidence of ocular weakness on either side. No sustained nystagmus. Slight deviation of both sides in the lower movements. Fundi show elevation of the disks with exudates and hemorrhages. Pupils are equal, respond promptly to light and accommodation. There is no facial weakness or relaxation. The eyes close firmly both voluntary and emotional. No sensory involvement of the trigeminus. No disturbance in the movements of the tongue. Voice light (test vagus). Right hyper reflexia of tendons with slight dysmetria on the right. Opinion: The patient appears to have signs of increased pressure, history of tumor removed on the right, deafness and x-ray changes probably acoustic neuroma. Advise exploration.

Progression and Consultation Notes (6/7/30—Dr Temple Fay)—Spinal puncture pressure in prone position 20 mm mercury. Pressure rose to 22 mm. by pressure on the right jugular, to 24 by pressure on the left jugular. One cc removed for cell count.

Eye examination (6/7/30) O U 20/20-1 with glasses. O D 20-40 plus 3. O S, 20/40, plus 2. No ptosis no paralysis. Conjunctivae slightly injected shows negative through a pale bluish sclera. Cornea is clear. Anterior chamber is normal. Pupils are unequal 4.5 mm (O D) 4.75 mm (O S). React to light and in accommodation and consensually. Muscle movement and convergence full. Tension is normal. Fundus media is clear. Disk is swollen to the extent of 5 D and 6 D (O D and O S) with numerous flame-like and deep hemorrhages with exudate around the disk and in the vicinity of the left macula. Swelling of the disk in obscure part of the vessels. The latter are congested and tortuous. Impression: We are dealing with a case of choked disk as a result of increased intracranial pressure. Reexamination of eyes 6/11/30. No change in the amount of choking namely 5 and 6 D (O D and O S). 6/12/30. Cranial exploration. Vascular tumor found supratentorially not removed because of patient's condition. Condition following operation very grave but reacted well.

Operation (6/12/30—Dr Temple Fay)—Exploratory transtentorial craniotomy. Exploration with attempt to remove tumor. A combined oc-

the right word. Nausea especially on moving from side to side. The left facial weakness is improved, and the patient can close the eye, and draw up the corners of the mouth. Drain is removed and the patient refuses food and is given fluid by enemas. 6/7/30 Patient complains of pain over bladder region. There is no marked distention. Catheterized. Condition good. 6/9/30 General condition good. Temperature, pulse, and respiration, and blood pressure normal. Complains of weakness of left arm. Recovering most of the facial weakness of the left side. 6/13/30. Condition unchanged. Left arm stronger. Shows an alexia, being unable to recall letters of the alphabet. 6/15/30 Feels stronger, out of bed. Very little residual paralysis of the left face and eyelid. Alexia persists. General condition good. Discharged.

Case V.—Mrs. A. F. D., female, age twenty-five years, admitted to Temple University Hospital, June 6, 1930, referred by Dr. Weston D. Bayley.

Chief Complaint (6/2/30—notes by Dr. Weston D. Bayley)—Has had hay fever and rose cold. Dr. Mackenzie operated on nose for that. Was brought to Dr. Mackenzie in March, 1923 for distress in the right ear and impaired hearing. This proved to be tumor in the tympanum. Radical mastoid operation, tumor removed, severe hemorrhage (jugular bulb). Dr. Sappington, 6/5/27, diagnosed "cellular fibroma of the polyp type, or possible sarcoma." Puberty at twelve years. Mentally depressed and nervous. Was out of school for a year. Father says she would never go away from home, and did not do so until she married and went south. No pregnancies. Dr. Mackenzie examined her eyes in July, 1925. Fundus normal then. Again in 1927, similar observations. Findings today (6/2/30). Pupils react, left a shade larger than the right. Direct examination O. D., disk swollen, several small hemorrhages at edge or disk margin. Swelling of disk is about 3 diopters. O. S., same general appearance as O. D. Disk swollen, with blurred outlines. Engorgement of veins.

Present Illness (6/2/30—Dr. Weston D. Bayley)—Patient free from headache until four months ago. Then then developed severe, throbbing, with maximum intensity, centrally in occipital region, extending from thence sometimes on one side, sometimes on the other side, sometimes bilaterally over the vertex to the orbits. These are worse in the morning, and may awaken her from sleep. There has been much nausea, and some vomiting mostly early in the morning. She has thus vomited daily for a period of weeks often without nausea. The vomiting, as described, is not projectile, but the impulse of vomiting may start a headache, as above described. There has been no diplopia, tinnitus, nor vertigo. She describes that after a long train trip last July, for three weeks, objects viewed appeared to be rapidly moving up and down vertically. This same experience was noted last January, continuing for five weeks, but it has not recurred since. She has not noticed any local twitchings nor weakness. Is right-handed, although she remarks that in some respects she was earlier ambidextrous. Has had no attacks of disturbed consciousness, nor speech difficulties. She remarks that there has been some pain in the left molar region, which she attributes to an upper tooth, but that all x-ray studies of her mouth have been negative.

and the tooth is not devitalized. Patient is nervous and apprehensive because of our present detailed studies of her.

Physical Examination (6/2/30—Dr Weston D Bayley)—Slight build looks to be in fair health. Pupils appear equal and react normally. No nystagmus. Muscular system poorly developed. Dynamometer grasps 40 in both hands. Muscle groups of all limbs studied by resistance show no localized weakness. Slight static ataxia in Romberg position. Deep reflexes are very free, especially the right arm and leg. No ankle clonus. No sensory phenomena. Bilateral choked disks. No involvement of those of seventh nerve on operated side. 6/4/30 The tricep and forearm reflexes which two days ago appeared much more active on the right side are reexamined today and not verified. Conference today with Drs Mackenzie and Post, who bring roentgenograms of head, one showing apparent pathology on upper margin of petrous outward from the internal auditory meatus. The margin appears ragged as compared with opposite side and there is a small shadow adjacent to this. It is decided to have a conference with Dr Temple Fay 6/6/30 (notes by Dr Temple Fay). There is no evidence of ocular weakness on either side. No sustained nystagmus. Slight deviation of both sides in the lower movements. Fundi show elevation of the disks with exudates and hemorrhages. Pupils are equal, respond promptly to light and accommodation. There is no facial weakness or relaxation. The eyes close firmly both voluntary and emotional. No sensory involvement of the trigemini. No disturbance in the movements of the tongue. Voice light (test vagus). Right hyper reflexia of tendons, with slight dysmetria on the right. Opinion: The patient appears to have signs of increased pressure history of tumor removed on the right. deafness and x-ray changes probably acoustic neuroma. Advise exploration.

Progression and Consultation Notes (6/7/30—Dr Temple Fay)—Spinal puncture pressure in prone position 20 mm mercury. Pressure rose to 22 mm by pressure on the right jugular, to 24 by pressure on the left jugular. One cc removed for cell count.

Eye examination (6/7/30) O U 20/20-1 with glasses O D 20/40 plus 3 O S, 20/40 plus 2. No ptosis no paralysis. Conjunctivae slightly injected shows negative through a pale bluish sclera. Cornea is clear. Anterior chamber is normal. Pupils are unequal 4.5 mm (O D) 4.75 mm (O S). React to light and in accommodation and consensually. Muscle movement and convergence full. Tension is normal. Fundus media is clear. Disk is swollen to the extent of 5 D and 6 D (1 D and O S) with numerous flame-like and deep hemorrhages with exudate around the disk and in the vicinity of the left macula. Swelling of the disk in obscure part of the vessels. The latter are congested and tortuous. Impression: We are dealing with a case of choked disk as a result of increased intracranial pressure. Reexamination of eyes, 6/11/30. No change in the amount of choking namely, 5 and 6 D (O D and O S). 6/12/30 Cranial exploration. Vascular tumor found supratentorially not removed because of patient's condition. Condition following operation very grave but reacted well.

Operation (6/12/30—Dr Temple Fay)—Exploratory transtentorial craniotomy. Exploration with attempt to remove tumor. A combined oc-

capital and posterior fossa flap was designed so as to expose the temporo-occipital surface and the right cerebellar hemisphere. After great difficulty because of sclerosed bone at the base, a satisfactory exposure was obtained. The flap broke high, and required a second breaking. This exposed the cerebellar fossa, as well as the occipital lobe. The dura was then turned to the lateral sinus. Many large vessels were present between the occipital lobe and the tentorium. These required careful section. The tentorium was then inspected and found to be split. It was full and bulgy. The incisura was opened. Bleeding from several large vessels complicated the field. The tumor mass was disclosed in the angle and because of the hemorrhage encountered, the posterior fossa was opened, the lateral sinus ligated, and a large colloid and angiomatic tumor revealed. The vessels were extremely thick and numerous. A large arterial plexus was present on the lateral surface of the tumor, and many venous channels were woven into the mass. Attempt to displace the tumor was followed by hemorrhage. After several unsuccessful attempts to define this tumor mass, the operation was concluded because of the patient's general condition. Hemostasis was controlled. The bone flap was replaced. Closure of the muscle and subcutaneous layers with silk as usual. A small rubber drain was introduced in the posterior aspect of the wound. The operation was completed in five hours. Transfusion of 350 cc citrated blood plus glucose. Infusion of glucose given during the operation. The patient's condition upon return to the room was poor, although blood pressure 80/70 could be obtained.

Diagnosis Hemangioma of the right cerebellopontile angle. Mucoid degeneration, cystic in character.

6/13/30 Condition fair. Pulse better volume. Talks rationally. 6/14/30 Condition about the same. Redressed, tube removed. 6/15/30 General condition good. Temperature, pulse, and respiration remain near normal level. Seems drowsy most of the time. 6/16/30 Patient has been somewhat drowsy since operation. She is, however, clear and oriented. The wound is healing nicely. Pulse and blood pressure within normal limits. Patient is somewhat nauseated at times. There is possibly a left homonymous hemianopsia to gross tests. Patient to have second stage operation in morning if her condition permits. 6/17/30 Complaint of diplopia today. Nystagmus marked. Left sixth nerve weakness (Dr. N. W. Winkelmann).

Eye Examination (6.17.30—Dr. Gouterman). Definite nystagmus in the extreme lateral fields. A rough test of the diplopia field failed to reveal any definite muscle involvement although the left sixth appears paretic. Disk are 5 D and 4 D, swollen. A narrow temporal sector of the left disk is distinct enough to expose its details. There is a decided improvement in the choking of the disk.

Patient still complains of diplopia. Condition about the same as yesterday. Patient drowsy most of the day. 6.18/30 Cornea denuded to a variable depth. Fundus shows contracted vessels, especially of the arteries, but none is empty (Dr. Temple Fay).

Operation (6/18/30—Dr. Temple Fay)—Transtentorial craniotomy (re-exploration). The former incision was opened rapidly and the bone flap reflected. The occipital lobe was found to be herniated and contused through

the decompression opening. The cerebellar hemisphere was also herniated. It was difficult to open the dura because of its tension. A hemorrhage was found in the occipital pole, which was evacuated. The contused cerebral cortex was carefully removed and an exposure made of the cerebellopontile angle. The tumor was disclosed with many vascular attachments. It was hard in the center and extended deeply into the posterior fossa. One of the branches of the tumor apparently grew into the jugular foramen and vagus branches and a nodule passed anteriorly around the posterior clinoid. With difficulty the roots of the tumor were sectioned by the aid of the cautery and the

trolled
le was
evered

The

patient's condition improved and the wound was closed with the bone flap removed and with ample room in the posterior fossa for any increase in pressure. It was found that the deep vascular supply around the pons and especially as the tumor passed anteriorly under the pons might involve branches of the basilar artery. The wound was rapidly closed with interrupted silk sutures and a drain was left in the lower segment. The operation was completed in three hours. The patient's condition upon leaving the table was poor. The patient died at 2:25 P.M. Cause of death: Cardiorespiratory failure following removal of tumor tissue.

Discussion—The first 2 cases undertaken seemed hopeless from the standpoint of the patient's desperate condition and the former operative failure by the suboccipital route. In each case it was felt that the objective should be a decompression by section of the tentorium. Little hope was held for the possibility of dealing with the tumor as the patient's condition did not seem to warrant such a formidable procedure. With the section of the incisura and the tentorium, the exposure of the tumor was adequate, and its removal required only a short time following which the patients made a rapid and uneventful recovery. The slight reaction to this procedure was one of the astonishing features, and although a bone flap was not devised in either case as there was a feeling that the decompression was all that could be hoped for, the resultant cranial defect became the only regret in these cases as there followed no herniation or subsequent intracranial pressure, but on the contrary, a noticeable depression.

The subsequent 3 cases represented the devising of a bone flap. In the third case I encountered a large bulging cerebellum after the tentorium had been sectioned. A cannula introduced

capital and posterior fossa flap was designed so as to expose the temporo-occipital surface and the right cerebellar hemisphere. After great difficulty because of sclerosed bone at the base, a satisfactory exposure was obtained. The flap broke high, and required a second breaking. This exposed the cerebellar fossa, as well as the occipital lobe. The dura was then turned to the lateral sinus. Many large vessels were present between the occipital lobe and the tentorium. These required careful section. The tentorium was then inspected and found to be split. It was full and bulgy. The incisura was opened. Bleeding from several large vessels complicated the field. The tumor mass was disclosed in the angle and because of the hemorrhage encountered, the posterior fossa was opened, the lateral sinus ligated, and a large colloid and angiomatic tumor revealed. The vessels were extremely thick and numerous. A large arterial plexus was present on the lateral surface of the tumor, and many venous channels were woven into the mass. Attempt to displace the tumor was followed by hemorrhage. After several unsuccessful attempts to define this tumor mass, the operation was concluded because of the patient's general condition. Hemostasis was controlled. The bone flap was replaced. Closure of the muscle and subcutaneous layers with silk as usual. A small rubber drain was introduced in the posterior aspect of the wound. The operation was completed in five hours. Transfusion of 350 cc citrated blood plus glucose. Infusion of glucose given during the operation. The patient's condition upon return to the room was poor, although blood pressure 80/70 could be obtained.

Diagnosis Hemangioma of the right cerebellopontile angle. Mucoid degeneration, cystic in character.

6/13/30 Condition fair. Pulse better volume. Talks rationally. 6/14/30 Condition about the same. Redressed, tube removed. 6/15/30 General condition good. Temperature, pulse, and respiration remain near normal level. Seems drowsy most of the time. 6/16/30 Patient has been somewhat drowsy since operation. She is, however, clear and oriented. The wound is healing nicely. Pulse and blood pressure within normal limits. Patient is somewhat nauseated at times. There is possibly a left homonymous hemianopsia to gross tests. Patient to have second stage operation in morning if her condition permits. 6/17/30 Complaint of diplopia today. Nystagmus marked. Left sixth nerve weakness (Dr. N. W. Winkelman).

Eye Examination (6/17/30—Dr. Gouterman) Definite nystagmus in the extreme lateral fields. A rough test of the diplopia field failed to reveal any definite muscle involvement, although the left sixth appears paretic. Disk are 5 D and 4 D swollen. A narrow temporal sector of the left disk is distinct enough to expose its details. There is a decided improvement in the choking of the disks.

Patient still complains of diplopia. Condition about the same as yesterday. Patient drowsy most of the day. 6/18/30 Cornea denuded to a variable depth. Fundus shows contracted vessels, especially of the arteries, but none is empty (Dr. Temple Fay).

Operation (6/18/30—Dr. Temple Fay) — Transtentorial craniotomy (re-exploration). The former incision was opened rapidly and the bone flap reflected. The occipital lobe was found to be herniated and contused through

the decompression opening. The cerebellar hemisphere was also herniated. It was difficult to open the dura because of its tension. A hemorrhage was found in the occipital pole which was evacuated. The contused cerebral cortex was carefully removed and an exposure made of the cerebellopontile angle. The tumor was disclosed with many vascular attachments. It was hard in the center and extended deeply into the posterior fossa. One of the branches of the tumor apparently grew into the jugular foramen and vagus branches and a nodule passed anteriorly around the posterior clinoid. With difficulty the roots of the tumor were sectioned by the aid of the cautery and the mass was enucleated. Bleeding occurred at several stages and was controlled with warm saline solution and muscle graft. An angiomatic capsule was then traced back deep into the angle to its origin in the pons. It was severed at this point. Shock was sufficient to require transfusion and glucose. The patient's condition improved and the wound was closed with the bone flap removed and with ample room in the posterior fossa for any increase in pressure. It was found that the deep vascular supply around the pons and especially as the tumor passed anteriorly under the pons might involve branches of the basilar artery. The wound was rapidly closed with interrupted silk sutures and a drain was left in the lower segment. The operation was completed in three hours. The patient's condition upon leaving the table was poor. The patient died at 2:25 P.M. Cause of death: Cardiorespiratory failure following removal of tumor tissue.

Discussion—The first 2 cases undertaken seemed hopeless from the standpoint of the patient's desperate condition and the former operative failure by the suboccipital route. In each case it was felt that the objective should be a decompression by section of the tentorium. Little hope was held for the possibility of dealing with the tumor as the patient's condition did not seem to warrant such a formidable procedure. With the section of the incisura and the tentorium the exposure of the tumor was adequate, and its removal required only a short time following which the patients made a rapid and uneventful recovery. The slight reaction to this procedure was one of the astonishing features, and although a bone flap was not devised in either case as there was a feeling that the decompression was all that could be hoped for, the resultant cranial defect became the only regret in these cases as there followed no herniation or subsequent intracranial pressure, but, on the contrary, a noticeable depression.

The subsequent 3 cases represented the devising of a bone flap. In the third case I encountered a large bulging cerebellum after the tentorium had been sectioned. A cannula introduced

into the hemisphere indicated the tumor to be subcortical. On the night of the seventh day the patient was transferred to another bed and allowed to fall striking his head, following which paralysis of the right arm and leg appeared promptly with a rapid rise of temperature and vasomotor failure. Hemorrhage of the pons was suspected and the patient died four hours later. Necropsy revealed a tumor about the size of a walnut situated in the midline invading both cerebellar hemispheres.

The fourth case was one of metastatic carcinoma of the cerebellopontile angle and posterior fossa. The removal of the mass of the lesion by the electrocautery and the prompt and rapid postoperative recovery were in striking contrast to the usual reactions in such an extensive exploration. The removal of the lesion as far as possible was also in marked contrast to the usual attempted removal of such gross invasive tumors, and fully demonstrated the value of the transtentorial approach.

The fifth case represented a most difficult hemangioma which required a two-stage operation after its adequate exposure by the transtentorial route. In this case it was interesting to note that the tentorium had already given way and had split, due to the pressure of the tumor, so that it was necessary only to divide the incisural ring and to enlarge the rent already present. The lateral sinus was ligated because of its vascular connections with the tumor. This is the first case that has come to my knowledge in which the tentorium had spontaneously decompressed the posterior fossa by rending the dural membrane, and may account for the few symptoms disclosed by the patient in the presence of a large tumor aside from those due to general intracranial pressure.

The method offers a solution of the intracranial pressure problem met with in cerebellar and cerebellopontile angle lesions from three angles, (a) suboccipital decompression, (b) supratentorial decompressions, and (c) removal of the constricting and strangulating point in the cerebrospinal fluid pathways to the vertex.

Although the technical difficulties encountered are greater and more time consuming than the suboccipital approach, still in

my opinion the procedure is associated with less postoperative reactions than the midline suboccipital approach and cases which present 'inoperable' tumors or extensive lesions of the posterior fossa can be more adequately dealt with by this method.

CLINIC OF DR. EUGENE P. PENDERGRASS

FROM THE DEPARTMENT OF ROENTGENOLOGY, HOSPITAL OF THE
UNIVERSITY OF PENNSYLVANIA

THE VALUE OF AND INDICATIONS FOR ENCEPHALOGRAPHY AND VENTRICULOGRAPHY, WITH DISCUSSION OF THE TECHNIC

MANY brain lesions give a few or no localizing signs even though they have been subjected to repeated thorough neurological examinations. Dandy states that approximately 40 per cent of brain tumors can be localized by neurological methods and that assistance from routine roentgen examinations of the head may be expected in only 10 to 15 per cent of the cases. Frazier feels that Dandy's percentage of localization of brain tumors by neurological methods is too low. He states that his percentage of localization is from 60 to 70 per cent by neurological examinations without the aid of the roentgen examination. Cohen working in our laboratory, analyzed 221 cases of patients suffering from brain tumors who had been referred to us by the Neurological and Neurosurgical Divisions of the University Hospital for roentgen examinations of the head. The tumors of these patients were distributed as follows: 97 in cerebrum, 65 in and around the pituitary fossa and 59 in the cerebellum. All of these cases had the usual neurological and roentgen examinations. In addition, all were operated upon and a microscopic verification of the tumor was substantiated.

In the 65 pituitary lesions it was possible to make a correct clinical diagnosis in 55 cases or 84.6 per cent. The roentgen diagnosis was accurate in 58 cases or 90 per cent. Correlation of the clinical and roentgenographic findings raised the percentage of accurate diagnosis and localization to 64 cases or 98.5 per cent.

entered at a depth of from 4 to 5 cm from the surface. The posterior approach has three advantages. The cannula passes through a relatively silent cortical area above the visual tract and behind the sensorimotor centers. The vestibule of the lateral ventricle is entered where the anterior, posterior and inferior horns unite which is its widest point and consequently least likely to be collapsed by pressure. Most important of all through this approach nearly all the fluid in the ventricle can be drained by tilting the head backward. It is essential to remove all the fluid possible for unless this is done one cannot be sure that a defect in the ventricular outline is due to an actual lesion and not to fluid trapped in one or another horn. Rotation of the head from side to side will in part prevent this and insure more complete drainage. But by far the larger number of our mistakes and failures accurately to localize the lesion have been due to incomplete filling of the ventricular system with air. At the time of the drainage the fluid is measured and by this method presumptive evidence as to the size of the ventricles is obtained. The normal ventricles usually contain approximately 60 cc of fluid. After the ventricles are drained and the head is tilted backward and rotated, mild pressure is made over the jugular veins thereby increasing intracranial pressure and therefore aiding in more complete drainage. After the fluid is withdrawn air is sucked in because of the subatmospheric pressure in the ventricles. It may be unnecessary to inject any air. In any event it is essential not to introduce air in a larger amount than that of the fluid removed. All manipulations must be accurately controlled by manometric pressure readings and great care taken that the intracranial tension be not raised above the level found when the cannula was inserted.

Gardner and Frazier recommended the following technic. The patient is placed on the table in the supine position. The shoulders are elevated on a pillow and the head is cocked forward by means of one to two small sand pillows under the occiput. The head of the table is tilted upward about 12 inches. A small perforation is made in the skull 6 cm above the occipital protuberance and 3 cm to either side of the midline. Cannulas are

In the group of 97 cases of cerebral tumors, 46 cases or 47.4 per cent were diagnosed clinically, and of this number, 32 cases or 33 per cent were accurately localized. There was roentgen evidence of increased intracranial pressure in 55 cases or 56.7 per cent, and in 26 cases, or 26.8 per cent, the tumor was localized.

In the group of 59 cerebellar tumors, 48 cases or 81.4 per cent were correctly localized by clinical examinations. The roentgen diagnosis was of localizing value in 30 cases or 50.8 per cent.

It is appreciated, therefore, that even in brain tumors there is an urgent need for more accurate methods of localizing the lesion as the mortality from unlocalized brain tumors is 100 per cent. There are a number of other brain lesions that give no localizing signs and if they do, sometimes simulate brain tumors, and still others that do not give any positive neurological findings. In an effort to diagnose and localize the various brain lesions more accurately, Dandy in 1918-1919 was the first to describe and popularize two procedures—*ventriculography* and *encephalography*.

VENTRICULOGRAPHY

Ventriculography is a procedure in which a series of properly exposed roentgenograms are made of the head in several positions in the horizontal posture within one hour following the removal of all of the available cerebrospinal fluid from the ventricles of the brain and its replacement by air.

Technic—The success of the procedure depends upon the neurosurgeon and the roentgenologist. The neurosurgeon must drain off all of the available cerebrospinal fluid from the ventricles and the roentgenologist must make technically perfect roentgenograms.

The operative technic varies with different surgeons. Grant prefers the following technic:

"Under local anesthesia, two small trephine openings are made in the skull 7 cm above the occipital protuberance, and 2 cm lateral to the midline. From this point the needle is introduced horizontally in the plane of the tip of the ipsilateral ear and slightly laterally. Normally the ventricles should be

entered at a depth of from 4 to 5 cm from the surface. The posterior approach has three advantages. The cannula passes through a relatively silent cortical area above the visual tract and behind the sensorimotor centers. The vestibule of the lateral ventricle is entered where the anterior, posterior and inferior horns unite which is its widest point and consequently least likely to be collapsed by pressure. Most important of all through this approach nearly all the fluid in the ventricle can be drained by tilting the head backward. It is essential to remove all the fluid possible for unless this is done one cannot be sure that a defect in the ventricular outline is due to an actual lesion and not to fluid trapped in one or another horn. Rotation of the head from side to side will in part prevent this and insure more complete drainage. But by far the larger number of our mistakes and failures accurately to localize the lesion have been due to incomplete filling of the ventricular system with air. At the time of the drainage the fluid is measured and by this method presumptive evidence as to the size of the ventricles is obtained. The normal ventricles usually contain approximately 60 cc of fluid. After the ventricles are drained and the head is tilted backward and rotated mild pressure is made over the jugular veins thereby increasing intracranial pressure and therefore aiding in more complete drainage. After the fluid is withdrawn air is sucked in because of the subatmospheric pressure in the ventricles. It may be unnecessary to inject any air. In any event it is essential not to introduce air in a larger amount than that of the fluid removed. All manipulations must be accurately controlled by manometric pressure readings and great care taken that the intracranial tension be not raised above the level found when the cannula was inserted.

Gardner and Frazier recommended the following technic. The patient is placed on the table in the supine position. The shoulders are elevated on a pillow and the head is cocked forward by means of one to two small sand pillows under the occiput. The head of the table is tilted upward about 12 inches. A small perforation is made in the skull 6 cm above the occipital protuberance and 3 cm to either side of the midline. Cannulas are

In the group of 97 cases of cerebral tumors, 46 cases or 47.4 per cent were diagnosed clinically, and of this number, 32 cases or 33 per cent were accurately localized. There was roentgen evidence of increased intracranial pressure in 55 cases or 56.7 per cent, and in 26 cases, or 26.8 per cent, the tumor was localized.

In the group of 59 cerebellar tumors, 48 cases or 81.4 per cent were correctly localized by clinical examinations. The roentgen diagnosis was of localizing value in 30 cases or 50.8 per cent.

It is appreciated, therefore, that even in brain tumors there is an urgent need for more accurate methods of localizing the lesion as the mortality from unlocalized brain tumors is 100 per cent. There are a number of other brain lesions that give no localizing signs and if they do, sometimes simulate brain tumors, and still others that do not give any positive neurological findings. In an effort to diagnose and localize the various brain lesions more accurately, Dandy in 1918-1919 was the first to describe and popularize two procedures—*ventriculography* and *encephalography*.

VENTRICULOGRAPHY

Ventriculography is a procedure in which a series of properly exposed roentgenograms are made of the head in several positions in the horizontal posture within one hour following the removal of all of the available cerebrospinal fluid from the ventricles of the brain and its replacement by air.

Technic.—The success of the procedure depends upon the neurosurgeon and the roentgenologist. The neurosurgeon must drain off all of the available cerebrospinal fluid from the ventricles and the roentgenologist must make technically perfect roentgenograms.

The operative technic varies with different surgeons. Grant prefers the following technic:

"Under local anesthesia, two small trephine openings are made in the skull 7 cm above the occipital protuberance, and 2 cm lateral to the midline. From this point the needle is introduced horizontally in the plane of the tip of the ipsilateral ear and slightly laterally. Normally the ventricles should be

Roentgenographic Technic—The patient is examined in the horizontal position. A designed Potter Buckey diaphragm is placed above the patient's head and the x ray tube is located beneath the table. This position affords the opportunity for the air to rise into the upper ventricle which is next to the film and any residual fluid to drain into the lower ventricle. By having the ventricle to be examined next to the film the distortion is reduced to a minimum and the roentgenograms are interpreted with greater ease. Stereoscopic roentgenograms are made of each side and one in the anteroposterior plane and one in the postero anterior direction. In both of the sagittal views it is essential to flex the chin on the chest so as to prevent the frontal sinuses from being superimposed upon the air containing ventricles.

The patient lies on the side for the stereoscopic views on the back for the postero anterior view and on the abdomen for the anteroposterior view. The head is held slightly in position by a restraining band. It is necessary to prevent rotation of the head otherwise confusing distortions will occur. The films are developed immediately after they are taken and a wet plate reading is made as soon as possible so as to allow the neurosurgeons to proceed with the operation if one is indicated. The procedure is thought by some to be of distinct value in relieving posttraumatic headache. This has been explained as due to stretching of the subarachnoid membrane. Others feel that it is due to the removal of the cerebrospinal fluid.

Indications—In the presence of increased intracranial pressure ventriculography is the procedure of choice in cases where the most careful neurological, roentgenological, ophthalmological and neuro-otological methods fail to give satisfactory localizing signs of the lesion. This would include unlocalized brain tumors, brain abscess, basal arachnoiditis or any condition causing a block of the ventricular system. The unlocalized brain tumors are usually located in the frontal lobes or the midline; some are located in the occipital lobes and the posterior fossa. It is important for the surgeon to know whether he is dealing with a supratentorial or infratentorial lesion because his approach is

introduced into each posterior horn and the pressure is estimated with a mercury manometer. This is followed by the injection of 1 cc. of indigo carmine into one ventricle. After a few minutes have been allowed to elapse for one diffusion of the dye, the fluid is allowed to escape slowly from the two ventricles simultaneously. If dye appears in the fluid from the opposite ventricle, it is assumed that there is communication between the two. The fluid is carefully collected from each ventricle and measured. When the fluid ceases to flow, the head of the table is lowered to the horizontal position and the head rotated to one side, so that one cannula is more dependent than the other. The lower cannula then acts as a siphon and as fluid flows from it, air is aspirated into the uppermost cannula. When the fluid again ceases to flow, the assistant is instructed to make intermittent jugular compression. With each compression of the jugulars, more fluid flows from the cannulas and as the pressure is released, air is aspirated into the ventricles.

"By this means it is possible to withdraw practically all of the fluid from the ventricular system. The withdrawal is accomplished slowly and at the conclusion of the operation the ventricular pressure is that of atmospheric air. The patient's condition usually remains satisfactory and postoperative headache is reduced to a minimum.

"If the patient's condition permits, it is easier to perform the procedure in the sitting posture. In this instance, the evacuation may be accomplished by merely tilting the head backward and slightly to one side. A greater siphon effect may be obtained if a section of water manometer tubing is connected to the lowermost cannula and allowed to hang downward."

Following the drainage of the ventricles and replacement of the fluid with air the cannulas are withdrawn and the patient is brought to the roentgen department on the operating table or chair. The patient is examined immediately, these patients being regarded as emergencies and the routine of the laboratory is stopped in the room in which the patient is to be examined. Appointments are made in advance and everything is ready for the examination.

tions in the erect posture within one hour following the removal of all the available cerebrospinal fluid and its replacement with air by the cisternal or lumbar route

Technic.—The success or failure of this procedure depends upon the neurologist neurosurgeon and roentgenologist. The neurologist or neurosurgeon must drain off all available spinal fluid and the roentgenologist must make technically perfect roentgenograms. Pancoast and Iay have outlined the following procedures with regard to the surgical preparation of the patient.

(a) The patient is placed upon a litter in a lateral horizontal position. A gold needle is inserted into the space between the fourth and fifth lumbar vertebrae. When clear colorless spinal fluid is encountered a pressure reading is made at the beginning of the procedure. A second needle is then introduced into the space between the third and fourth lumbar vertebrae. After obtaining clear spinal fluid from this puncture the manometer is disconnected and the stylets of the needles are replaced. The patient is then placed in the erect posture great care being observed in maintaining the same relative curvature of the spine in order that the needles may not be disturbed. The normal pressure of the spinal fluid in the horizontal position is approximately 8 mm mercury and in the adult the normal pressure in the sitting position is 20 mm of mercury.

(b) A manometer is connected to the upper needle to allow one to have a constant reading throughout the entire procedure of drainage and replacement. The canal is drained through the lower needle. If when the procedure begins the pressure is 20 mm of mercury spinal fluid is allowed to drain into a graduate from the lower needle until the pressure becomes 10 mm of mercury. Then a syringe of air is connected to the lower needle and the air is slowly introduced until the pressure rises to 20 mm of mercury. This procedure is repeated until all of the fluid has been removed. It should be noted that the removal of fluid and the replacement with air is a pressure per pressure mechanism rather than a volume per volume. Air expands at body temperature and every effort is made to maintain the pressure which was

entirely different. The size of the lesion should be of importance to the surgeon as it would help him to plan the surgical approach. Ventriculography originally was used by Dandy to demonstrate the size of ventricles in hydrocephalus and indicate the point of obstruction.

In order to make a diagnosis of the lesion after ventriculography, the lesion must be located so as to deform or block the ventricular system. It is essential, therefore, that one should be familiar with the roentgenological anatomy of the brain and be able to use the stereoscope.

Contra-indications.—Patients who have unlocalized brain tumors or other lesions without increased intracranial pressure should not be subjected to ventriculography because of the high mortality associated with the procedure. According to Grant, it is at least 8 per cent, although in a recent paper, he states that in experienced hands, ventriculography is not a hazardous procedure.

Errors in Technic.—Failure to get satisfactory roentgenograms is scarcely excusable. Rotation of the head of an uncooperative patient should be guarded against, otherwise it is very difficult to interpret the roentgenograms. Failure to drain the ventricles is also regarded as an error in technic and we do not attempt to interpret such roentgenograms, as one is more likely to err rather than make a correct interpretation. It is difficult to interpret the roentgenograms even when the technic has been satisfactory, and the roentgenologist who makes a wrong interpretation on the roentgenograms after faulty surgical technic does harm not only to the patient, but in his attempt to do the impossible gives a false impression of the procedure and his ability to make a correct diagnosis.

Sometimes it is impossible to find the ventricles for surgical drainage due to some abnormality or displacement of the posterior horns. Obviously in these cases roentgenograms are of no value.

ENCEPHALOGRAPHY

Encephalography is a procedure in which a series of properly exposed roentgenograms are made of the head in several posi-

tions in the erect posture within one hour following the removal of all the available cerebrospinal fluid and its replacement with air by the cisternal or lumbar route.

Technic—The success or failure of this procedure depends upon the neurologist, neurosurgeon and roentgenologist. The neurologist or neurosurgeon must drain off all available spinal fluid and the roentgenologist must make technically perfect roentgenograms. Pancoast and Fay have outlined the following procedures with regard to the surgical preparation of the patient:

(a) The patient is placed upon a litter in a lateral horizontal position. A gold needle is inserted into the space between the fourth and fifth lumbar vertebrae. When clear colorless spinal fluid is encountered a pressure reading is made at the beginning of the procedure. A second needle is then introduced into the space between the third and fourth lumbar vertebrae. After obtaining clear spinal fluid from this puncture the manometer is disconnected and the stylets of the needles are replaced. The patient is then placed in the erect posture great care being observed in maintaining the same relative curvature of the spine in order that the needles may not be disturbed. The normal pressure of the spinal fluid in the horizontal position is approximately 8 mm mercury and in the adult the normal pressure in the sitting position is 20 mm of mercury.

(b) A manometer is connected to the upper needle to allow one to have a constant reading throughout the entire procedure of drainage and replacement. The canal is drained through the lower needle. If when the procedure begins the pressure is 20 mm of mercury spinal fluid is allowed to drain into a graduate from the lower needle until the pressure becomes 10 mm of mercury. Then a syringe of air is connected to the lower needle and the air is slowly introduced until the pressure rises to 20 mm of mercury. This procedure is repeated until all of the fluid has been removed. It should be noted that the removal of fluid and the replacement with air is a pressure per pressure mechanism rather than a volume per volume. Air expands at body temperature and every effort is made to maintain the pressure which was

entirely different. The size of the lesion should be of importance to the surgeon as it would help him to plan the surgical approach. Ventriculography originally was used by Dandy to demonstrate the size of ventricles in hydrocephalus and indicate the point of obstruction.

In order to make a diagnosis of the lesion after ventriculography, the lesion must be located so as to deform or block the ventricular system. It is essential, therefore, that one should be familiar with the roentgenological anatomy of the brain and be able to use the stereoscope.

Contra-indications—Patients who have unlocalized brain tumors or other lesions without increased intracranial pressure should not be subjected to ventriculography because of the high mortality associated with the procedure. According to Grant, it is at least 8 per cent, although in a recent paper, he states that in experienced hands, ventriculography is not a hazardous procedure.

Errors in Technic.—Failure to get satisfactory roentgenograms is scarcely excusable. Rotation of the head of an uncooperative patient should be guarded against, otherwise it is very difficult to interpret the roentgenograms. Failure to drain the ventricles is also regarded as an error in technic and we do not attempt to interpret such roentgenograms, as one is more likely to err rather than make a correct interpretation. It is difficult to interpret the roentgenograms even when the technic has been satisfactory, and the roentgenologist who makes a wrong interpretation on the roentgenograms after faulty surgical technic does harm not only to the patient, but in his attempt to do the impossible gives a false impression of the procedure and his ability to make a correct diagnosis.

Sometimes it is impossible to find the ventricles for surgical drainage due to some abnormality or displacement of the posterior horns. Obviously in these cases roentgenograms are of no value.

ENCEPHALOGRAPHY

Encephalography is a procedure in which a series of properly exposed roentgenograms are made of the head in several posi-

tions in the erect posture within one hour following the removal of all the available cerebrospinal fluid and its replacement with air by the cisternal or lumbar route.

Technic.—The success or failure of this procedure depends upon the neurologist, neurosurgeon and roentgenologist. The neurologist or neurosurgeon must drain off all available spinal fluid and the roentgenologist must make technically perfect roentgenograms. Pancoast and Fay have outlined the following procedures with regard to the surgical preparation of the patient.

(a) The patient is placed upon a litter in a lateral horizontal position. A gold needle is inserted into the space between the fourth and fifth lumbar vertebrae. When clear colorless spinal fluid is encountered a pressure reading is made at the beginning of the procedure. A second needle is then introduced into the space between the third and fourth lumbar vertebrae. After obtaining clear spinal fluid from this puncture the manometer is disconnected and the stylets of the needles are replaced. The patient is then placed in the erect posture great care being observed in maintaining the same relative curvature of the spine in order that the needles may not be disturbed. The normal pressure of the spinal fluid in the horizontal position is approximately 8 mm. mercury and in the adult the normal pressure in the sitting position is 20 mm. of mercury.

(b) A manometer is connected to the upper needle to allow one to have a constant reading throughout the entire procedure of drainage and replacement. The canal is drained through the lower needle. If when the procedure begins the pressure is 20 mm. of mercury spinal fluid is allowed to drain into a graduate from the lower needle until the pressure becomes 10 mm. of mercury. Then a syringe of air is connected to the lower needle and the air is slowly introduced until the pressure rises to 20 mm. of mercury. This procedure is repeated until all of the fluid has been removed. It should be noted that the removal of fluid and the replacement with air is a pressure per pressure mechanism rather than a volume per volume. Air expands at body temperature and every effort is made to maintain the pressure which was

entirely different. The size of the lesion should be of importance to the surgeon as it would help him to plan the surgical approach. Ventriculography originally was used by Dandy to demonstrate the size of ventricles in hydrocephalus and indicate the point of obstruction.

In order to make a diagnosis of the lesion after ventriculography, the lesion must be located so as to deform or block the ventricular system. It is essential, therefore, that one should be familiar with the roentgenological anatomy of the brain and be able to use the stereoscope.

Contra-indications.—Patients who have unlocalized brain tumors or other lesions without increased intracranial pressure should not be subjected to ventriculography because of the high mortality associated with the procedure. According to Grant, it is at least 8 per cent, although in a recent paper, he states that in experienced hands, ventriculography is not a hazardous procedure.

Errors in Technic.—Failure to get satisfactory roentgenograms is scarcely excusable. Rotation of the head of an uncooperative patient should be guarded against, otherwise it is very difficult to interpret the roentgenograms. Failure to drain the ventricles is also regarded as an error in technic and we do not attempt to interpret such roentgenograms, as one is more likely to err rather than make a correct interpretation. It is difficult to interpret the roentgenograms even when the technic has been satisfactory, and the roentgenologist who makes a wrong interpretation on the roentgenograms after faulty surgical technic does harm not only to the patient, but in his attempt to do the impossible gives a false impression of the procedure and his ability to make a correct diagnosis.

Sometimes it is impossible to find the ventricles for surgical drainage due to some abnormality or displacement of the posterior horns. Obviously in these cases roentgenograms are of no value.

ENCEPHALOGRAPHY

Encephalography is a procedure in which a series of properly exposed roentgenograms are made of the head in several posi-

genograms should be technically perfect with the maximum amount of contrast. Roentgenograms made without the aid of the Bucky diaphragm are useless in this procedure except in showing the ventricles. Finer details of the subarachnoid markings are lost or are so indefinite as to make interpretation difficult. Technically perfect roentgenograms imply the proper technic on the part of both the neurologist or neurosurgeon and the roentgenologist. Sufficient air must be introduced into the spinal canal and it must be properly distributed by proper manipulation of the head or incorrect conclusions may be drawn.

After the fluid has been withdrawn and the air introduced the patient is brought to the roentgen department and placed in a chair which has large casters on it so as to facilitate movement of the patient. Seven roentgenograms are made lateral stereoscopic views of each side stereoscopic views in the antero posterior direction and one postero anterior view. The stereoscopic shift for the lateral views are in a horizontal direction in order to prevent a distortion of the basal cisternae by superimposing the base of the skull. The anteroposterior roentgenograms are made by a vertical shift in order that there will be no shift of the midline structures. When making the lateral views the head is held tightly by a restraining band. In making the anteroposterior view the chin is flexed on the chest in order that the frontal sinuses are not projected over the air containing third and fourth ventricles otherwise they will be difficult to interpret. It is absolutely essential that the head be properly placed in both the lateral and anteroposterior directions otherwise confusing distortions of the ventricles will be found on the roentgenograms.

The factors used in making the roentgenograms are as follows:

Fixed target-film distance of 44 inches (111.7 cm). This will allow plenty of room to manipulate the patient. The roentgen rays are approximately parallel thereby causing a minimum of distortion.

The stereoscopic shift is 5 inches (12.7 cm).

Kilovoltage 100

present at the beginning of the procedure. It has not been found necessary to take any precaution in the selection of the air to be used, ordinary air in the room being introduced into the spinal canal.

(c) Fluid should never be sucked out of the canal, but should be allowed to drain. During the above drainage an assistant is rotating the head from side to side and from back to front as far as possible, taking care not to change the axis of the spinal canal. This rotation is most important, as upon this procedure depends the success or failure of one being able to drain the lateral ventricles. A satisfactory injection of air should require the withdrawal of at least 100 to 125 cc of fluid in a normal adult. In our hands, adequate drainage of the cerebrospinal fluid by the cisternal route has not been possible, probably due to the danger of manipulation of the head with the needle *in situ*.

(d) After the canal has been drained the patient is placed in a wheel chair and taken to the roentgen department for examination. The head is maintained in the erect posture in a midline position so as not to allow any distortion from air seeking the highest point and possible residual fluid in the ventricle seeking the lowest point.

The following symptoms are usually noted in patients. After the introduction of about 40 cc of air the patients develop severe frontal headache, this being an indication that air has reached the subarachnoid spaces over the frontal lobe. Following this, profuse sweating usually occurs. During the rotation of the head and emptying of the ventricles, vomiting may ensue. Slowing of the pulse may be encountered, and a pulse of 60 beats per minute is not uncommon. The headache is the disturbing factor to the patient, and chloral hydrate, 15 grains, is usually given to the patient one hour before the procedure to reduce the intensity of the pain. The headache is intense for six to eight hours, and present in a slight degree for twenty-four to thirty-six hours.

Roentgen Technic.—The essential feature of the roentgen technic is the use of a vertically placed flat Bucky diaphragm, as all films must be made in the erect posture and the roent-

genograms should be technically perfect with the maximum amount of contrast. Roentgenograms made without the aid of the Bucky diaphragm are useless in this procedure except in showing the ventricles. Finer details of the subarachnoid markings are lost or are so indefinite as to make interpretation difficult. Technically perfect roentgenograms imply the proper technic on the part of both the neurologist or neurosurgeon and the roentgenologist. Sufficient air must be introduced into the spinal canal and it must be properly distributed by proper manipulation of the head or incorrect conclusions may be drawn.

After the fluid has been withdrawn and the air introduced the patient is brought to the roentgen department and placed in a chair which has large casters on it so as to facilitate movement of the patient. Seven roentgenograms are made lateral stereoscopic views of each side stereoscopic views in the antero posterior direction and one postero anterior view. The stereoscopic shift for the lateral views are in a horizontal direction in order to prevent a distortion of the basal cisternae by superimposing the base of the skull. The anteroposterior roentgenograms are made by a vertical shift in order that there will be no shift of the midline structures. When making the lateral views the head is held tightly by a restraining band. In making the anteroposterior view the chin is flexed on the chest in order that the frontal sinuses are not projected over the air containing third and fourth ventricles otherwise they will be difficult to interpret. It is absolutely essential that the head be properly placed in both the lateral and anteroposterior directions otherwise confusing distortions of the ventricles will be found on the roentgenograms.

The factors used in making the roentgenograms are as follows:

Fixed target film distance of 44 inches (111.7 cm). This will allow plenty of room to manipulate the patient. The roentgen rays are approximately parallel thereby causing a minimum of distortion.

The stereoscopic shift is 5 inches (12.7 cm).

Kilovoltage 100.

Milliamperage 20

Time for lateral views—six to eight seconds.

Time for anteroposterior views—eight to ten seconds

In children and infants when they are under an anesthetic and it is imperative to obtain quick exposures, the factors are Kilovoltage 88

Milliamperage 100

Time two to three seconds for each view

The Bucky diaphragm is placed in a vertical position on a special stand which allows it to be lowered or raised for various heights, and it can be angled in any position.

Indications.—The indications for encephalography include those cases in which symptoms are obscure, such as those following trauma, inflammation, and senility, epilepsy, hemorrhage, brain tumors, hemiplegia, and birth injuries. As encephalography is the replacement of spinal fluid by air introduced into the subarachnoid spaces surrounding the brain and within its ventricles, it is evident that encephalography is indicated in any condition of the brain or its surrounding structures which would distort or obliterate the subarachnoid fluid pathways. Many of these conditions cause very few or obscure symptoms and much information of importance has been obtained from employing this method.

Contra-indications.—The procedure is contra-indicated in all patients having a pressure of 20 mm mercury or over, in the horizontal lateral position. Lumbar puncture in such individuals may cause a foraminal hernia of the posterior cerebellar hemispheres. Any obstruction of the ventricular system in the region of the third ventricle aqueduct of Sylvius, and the fourth ventricle, such as found in tumors in any of these regions or from outside pressure, will cause a considerable increase in the intracranial pressure. It is therefore essential that careful neurological studies to exclude any of the above possibilities be made before one is justified in suggesting encephalography as a diagnostic measure.

Errors in Technic.—Occasionally one will find a complete absence of air in the ventricles with air in the encephalogram.

This usually means that the surgical technic or drainage of the cerebrospinal fluid and replacement with air was not adequate and therefore should be regarded as an error in technic unless one has strong clinical evidence to the contrary. We have noticed that the absence of filling of the ventricles is almost proportional to the experience of the operator. The inexperienced operator is satisfied with much less manipulation of the head than the experienced. If a roentgenogram is made twenty four hours later the ventricles may contain air which would exclude a pathologic lesion occluding the foramina of Luschka and Magendie. Some of our conferees have stated that they believed the absence of filling in such cases was due to a collapse of the cortex into the ventricles preventing their filling. We feel that we have proved that this is not the case because of the fact that in advanced cortical atrophy of external hydrocephalus there is no deformation of the ventricles. Another explanation may be that suggested by Bateman who says that he has demonstrated a membrane that is not permeable. If this type of membrane covered the foramina of Luschka or Magendie the absence of the filling of the ventricles could be explained. There are still other physiologists that do not believe there is a normal opening or foramina such as described by Luschka and Magendie, and when it is found it is produced by trauma. The explanation of filling of the ventricles is possibly explained by the fact that the withdrawal of fluid by the lumbar route causes a rupture of the thin membrane which in turn allows the air to enter the ventricles.

There is still another encephalographic finding which has been attributed to an error in technic and that is the filling of only one lateral ventricle. Except in the presence of strong clinical data and a displacement of the midline structures this is always regarded as error in technic due to insufficient manipulation. A roentgenogram made the next day usually shows a filling of the other ventricle.

Encephalograms should be made in the erect posture within an hour after the introduction of the air the patient having been kept in the erect posture with the head in the midline

Otherwise, most peculiar findings will be obtained and errors in diagnosis will be made. The air which is subarachnoid at the time of the introduction is believed by us to go into the subdural space whereupon the convolution markings are lost, therefore we feel that the sooner the roentgenograms are made, the better the result will be.

COMMENTS

Dandy deserves a great deal of credit for the work that he did in introducing the diagnostic methods of ventriculography and encephalography. Ever since they were first described the author of these procedures has been criticized by some and praised by others. The procedures are becoming more popular and even those who criticized Dandy utilize these methods as an aid in diagnosis.

There are others who decry encephalography believing that ventriculography is the procedure of choice and vice versa. It seems to me that the indications and contra-indications for the two procedures are precise and both are essential if we are to obtain the maximum informations for diagnosis. I cannot agree with those who feel that encephalography is a more shocking and distressing procedure for the patient than ventriculography. It has been stated that "any neurologist who can perform a lumbar puncture and who owns a syringe can carry it out." This is true provided the technic described above is adhered to. There is very little mortality associated with encephalography. In an analysis of 1529 cases, Pancoast and Fay report 20 deaths or a mortality of 1.2 per cent, whereas Grant found a mortality of 32 cases or 8.1 per cent in an analysis of 392 cases following ventriculography. In a recent communication Grant states that if the patient was operated within twelve hours after ventriculography, the mortality was as low as in cases in which no ventriculogram was done. Another objection that has been offered against encephalography was that nothing can be done after a diagnosis has been made in the large majority of instances. It seems to me that a large group of patients are continually receiving benefit from the diagnoses made following encephalography. For years insurance companies have been

troubled with a large group of cases termed *posttraumatic injuries*. Fay in an extensive study of these patients has found sufficient pathology to account for their symptoms and it is to be hoped that ample provision will be made for their compensation in the future. At least it is now definitely known that these patients are not malingerers. In a number of other cases studied by us and others tumors, arachnoiditis, porencephaly, brain abscess, brain atrophy and thrombosis have been diagnosed. Some of these have been operated and permanently benefited.

The roentgenographic technic of encephalography is much more simple than ventriculography as the patient is more cooperative. Furthermore we examine more patients for encephalography than for ventriculography and some of these patients have increased intracranial pressure. We have assumed therefore that the depressing headache is not a real contra indication and encephalography is gaining popularity and usefulness.

Considerable disagreement seems to exist among various authors as to the safe limits of intracranial pressure of patients on whom encephalography is planned. Pancoast and Fay state that 20 mm. mercury in the horizontal posture is a safe limit. Grant states 8 to 10 mm. mercury or 150 to 200 mm. H_2O in the horizontal posture is the maximum. Gardner states that he has performed the procedure with safety in the horizontal posture with a pressure of 62 mm. mercury or 815 mm. H_2O . He is doing the procedure routinely in all cases except those that have a posterior fossa lesion.

In cases with increased pressure Fay dehydrates the patient for a few days before the operation until their intracranial pressure is approximately normal, then performs the encephalography. Gardner slowly withdraws enough fluid in the horizontal posture to allow the pressure to drop to within normal limits, then the patient is placed in the erect posture and the procedure is completed.

Another objection that has been offered against encephalography is that the shadows of the air in the subarachnoid spaces are at best indistinct and capable of any interpretation to suit

the needs of the situation. In this connection it is believed that close cooperation of the neurosurgeon and the roentgenologist will obviate this difficulty.

The roentgenologist must become familiar with brain anatomy and be able to discuss intelligently roentgenological findings with the neurologist and neurosurgeon. Neurosurgeons should not attempt to make their own roentgenological diagnosis, for herein lies the danger of interpreting clinical findings into the roentgenograms. If the neurosurgeon could recognize that the best diagnosis can be made only after a careful correlation of the clinical and roentgenological data after consultation, then both the neurosurgeon and the roentgenologist would profit by whatever conclusions are reached.

The advantages of ventriculography are:

1. Completely outlining the ventricular system.
2. Localizing brain lesions such as tumors, brain abscesses, and ventricular blocks from any causes.

The disadvantages of ventriculography are:

1. Two incisions and two trephine openings are required and the brain is punctured twice.

2. Hemorrhage may occur following the piercing of an unsuspected occipital lobe tumor. Experienced neurosurgeons, however, can detect the difference between normal brain and tumor tissue, and should a tumor or hemorrhage be encountered, one could proceed with the operation.

3. The reactions following the introduction of the air. Grant states that this can be obviated by proceeding with the operation if the tumor is localized by the ventriculogram. If the tumor is not localized, repeated ventricular tapping with removal of the air will relieve any increase in the intracranial pressure.

4. The mortality associated with the procedure.

5. Failure to find and drain both ventricles.

6. Failure to give any delineation of the subarachnoid spaces.

The advantages of encephalography are:

1. Procedure is simple and can be used in adults, children, and infants.
2. There is very little mortality.

3 Subarachnoid pathways and ventricular system are visible
One can visualize the brain as a whole

4 Can demonstrate lesions on the surface such as arachnoid
itis and brain atrophy which cannot be demonstrated by ven-
triculography

5 Brain tumors, brain abscess, and degenerative lesions
without or with slight increased intracranial pressure can be
diagnosed and localized

6 The lesions in cases of epilepsy receiving treatment can
be followed

The disadvantages of encephalography are

1 It causes severe headache some nausea and possibly
vomiting

2 It cannot be used in posterior fossa tumors because of the
danger of causing a foraminal hernia

3 The posterior and inferior horns of the ventricles are not
easily drained If it is desirable to outline these portions of the
ventricle it will be necessary to examine the patient in the pos-
tures utilized in making ventriculograms

4 The occasional failure to fill the ventricular system Both
procedures are sometimes necessary on the same patient es-
pecially in differentiating between an infra and supra tentorial
lesion The neurosurgeon makes a totally different approach on
these lesions and an exact diagnosis is essential

CLINIC OF DR EDWARD T CROSSAN

SERVICE DR A P C ASHURST

EPISCOPAL HOSPITAL

FRACTURES OF THE TARSAL SCAPHOID AND OF THE
OS CALCIS

FRACTURES of the tarsal scaphoid and of the os calcis have been grouped together for presentation in this clinic because (1) there is a similar method of production in both varieties, a fall or jump from a height landing on the feet, (2) the disturbance to the subastragalar joint from either fracture is a potential source of severe pain and prolonged disability, and (3) the common method of treating these fractures by plaster casts alone insures the appearance of the disagreeable symptoms.

In the literature of the past few years there are numerous reports pointing to the need for radical treatment of fractures of the os calcis. In reviewing the os calcis fracture records of this hospital for the decade 1917 to 1927 I found the following facts about the passive method of treatment: (a) All bilateral fractures, and the unilateral fractures occurring in patients over sixty years, were permanently disabled. (b) the average disability in the other patients was eight months; in one case it was eighteen months, and in another it was two years. (c) 80 per cent of the patients were never free of pain after the accident. In spite of the broadcasting of results similar to these many surgeons still follow a policy of noninterference. That which has been said about os calcis fractures is equally true of scaphoid fractures.

Pain is the theme of the history in all of these untreated cases, it is severe pain, constant pain, and pain aggravated by walking on rough surfaces. Interpretation of the symptoms is easy when you recall the function of the subastragalar joint.

In walking there is a constant need for inversion and eversion of the foot in order to accommodate the foot to uneven surfaces, otherwise there would be frequent strains on the lateral ligaments and perhaps fractures of the malleoli, these motions occur at the subastragalar joint. If the joint lines are distorted by fractures, or if the motion of the joint be limited by periarticular or intra-articular adhesions, any irregularity of the ground, even as slight as a matchstick or a pebble will cause severe pains from the pressure or the stretching and, moreover, walking for more than a few squares cannot be endured. Parenthetically, let it be noted that we follow the teaching of G G Davis in considering that the astragaloscapoid joint is a part of the subastragalar joint.

FRACTURES OF THE OS CALCIS

Case I.—R D, age twenty-five years, carpenter by occupation. Previous medical history and personal history are not noteworthy.

History of Present Illness—On October 29, 1929, the elevator in which the patient was riding fell 65 feet, causing the patient to sustain injuries of both feet. He was taken to a hospital in the town where the accident occurred, and an x-ray examination showed a fracture of the inferior surface of the left os calcis and a fracture of the body of the right os calcis. He was detained in the hospital several weeks, the feet were at first elevated and then plaster casts were applied. There was no history of attempted reduction. The patient was admitted to this service on May 1, 1930. Up until a few weeks before admission he had been walking with crutches. At the time of admission he still was unable to walk more than a few squares and had severe pains on walking on rough surfaces.

Examination—Was essentially negative except for the feet. Feet. Beneath each malleolus there was a definite bony mass, worse on the left side. There were practically no active or passive motions at either subastragalar joint. Gait was of the pedestal type.

Treatment—Reduction of the deformity in this case was out of the question because of the age of the fracture. It is true that I might have removed the piled up bone beneath and behind the malleolus as has been advocated by Magnuson, but there was no line of contact between the bony projections, therefore, it was not probable that this was the cause of the symptoms. Subastragalar arthrodesis, the method popularized by Wilson, seemed to offer the means of preventing the traction on the adhesions. Accordingly I ankylosed the right joint on May 9th, and ten days later I did a similar operation on the left side. Though this patient is symptom-free now, it is too early to say that he is permanently free of symptoms. It is my hope that the result will be as good as that obtained in the next case to be shown.

Case II.—G. S., aged sixty two years, laborer by occupation.

History of Present Illness.—On November 23, 1919, the patient fell 6 feet landing on both heels with most of the weight on the right side. Soon after the accident the foot became swollen and within a few days the foot and leg became discolored. He was seen by his family physician who diagnosed the condition as a sprain.

I first saw the patient on December 4th. On account of the history of the trauma and because of a fulness beneath the malleolus I felt sure that the patient had a fracture of the os calcis. An x-ray examination (Fig. 596)



Fig. 596.—Case II. G. S. Showing fracture of os calcis.

showed a comminuted fracture of the os calcis and reduction was advised but the patient refused to permit even a plaster cast. On December 15th he returned to the hospital and consented to an application of a cast. The cast was removed in six weeks.

On February 27th he was admitted into the hospital. Up until this time he had been unable to walk without crutches, had constant pain in the foot and the foot was always swollen.

Examination.—Very obese male with a barrel shaped chest and emphysematous lungs. The heart sounds were weak but regular. The condition of the foot has already been noted.

Treatment.—On February 28th and under spinal anesthesia I did a subtalar arthrodesis. In this case as in the first one I did not remove the callus nor divide the tendo achillis.

Result.—The convalescence was uneventful except for two fainting attacks, probably cardiac in origin. At the time of this presentation, and for the past four months, the patient has had no swelling, no pain on walking, does not need support, and the arthrodesis is solid.

The Operation of Subastragalar Arthrodesis.—This is an old, or a comparatively old, operation in orthopedics, and has been used for many years as a stabilizing operation for paralytic valgus and varus deformities. The procedure is also comparatively simple. Through a slightly curved incision (Fig. 597) placed between the peroneal tubercle and the tip of the malleolus, the joint is opened and the cartilage from the apposing surfaces of the astragalus and os calcis (Fig. 598) is removed by a gouge



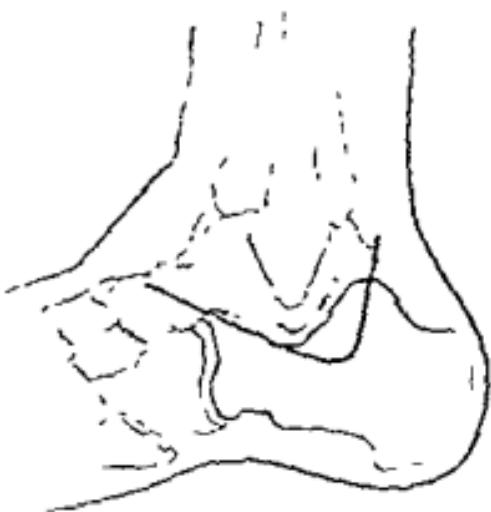

Fig. 597.—Incision used for subastragalar arthrodesis (Wilson)

In all the subastragalar arthrodeses done on this service, the cartilage of the astragaloscapoid joint is also removed. This latter procedure in children frequently can be done through the original incision but in adults it is usually necessary to make a second incision on the dorsum of the foot at the joint level which is located by identifying the scaphoid tubercle on plantar aspect. After the wound is closed a plaster cast is applied for six weeks.

It is the exceptional case that requires only a subastragalar

arthrodesis. In most instances an additional division of the tendo achillis is required because of the usual contracture of the tendon after these fractures. Even in Cases I and II, where the dorsiflexion of the foot was nearly normal, a tenotomy would probably have hastened a restoration to the normal gait, and perhaps would have eliminated the pain on the anterior surface of the ankle about which both of these patients complained for some weeks after they resumed walking. In addition to the



Fig. 598.—Normal foot showing relations of subastragalar joint

tenotomy, some of these patients need a removal of the piled up bone (Magnuson's operation) or an osteotomy of the os calcis. The next case is an example where both of the latter procedures should have been combined with the arthrodesis.

Case III—R. I., aged twenty-seven years. Previous medical and personal histories as obtained at the time of his first admission were unimportant.

History of Present Illness—On August 9, 1929, the patient stated that he had fallen three and one-half stories sustaining injuries of his back, of his left wrist and of both feet. He was taken to a near by hospital where an x-ray examination showed no bony injury of the back but did show a fracture of the lower end of the radius not displaced and a bilateral fracture of the os calcis. He was detained in the hospital two and one-half months; no operations were done.

He was admitted to this hospital on November 13, 1929, and up until the time of admission he had only walked a few steps with the aid of crutches.

Result.—The convalescence was uneventful except for two fainting attacks, probably cardiac in origin. At the time of this presentation, and for the past four months, the patient has had no swelling, no pain on walking, does not need support, and the arthrodesis is solid.

The Operation of Subastragalar Arthrodesis.—This is an old, or a comparatively old, operation in orthopedics, and has been used for many years as a stabilizing operation for paralytic valgus and varus deformities. The procedure is also comparatively simple. Through a slightly curved incision (Fig. 597) placed between the peroneal tubercle and the tip of the malleolus, the joint is opened and the cartilage from the apposing surfaces of the astragalus and os calcis (Fig. 598) is removed by a gouge



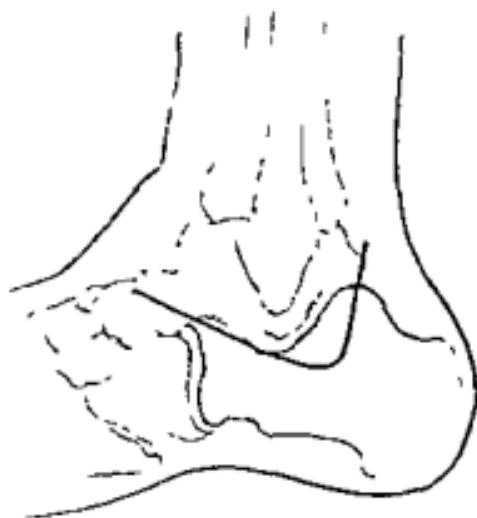

Fig. 597.—Incision used for subastragalar arthrodesis (Wilson)

In all the subastragalar arthrodeses done on this service, the cartilage of the astragaloscapoid joint is also removed. This latter procedure in children frequently can be done through the original incision, but in adults it is usually necessary to make a second incision on the dorsum of the foot at the joint level which is located by identifying the scaphoid tubercle on plantar aspect. After the wound is closed a plaster cast is applied for six weeks. It is the exceptional case that requires only a subastragalar

I removed the excess bone around the malleoli at the first operation, I believe that dislocation of the peroneal tendons would have been avoided. Furthermore, I am not sure that this patient is as well as he would have been if a wedge shaped osteotomy had been done on the medial aspect of the os calcis to correct the eversion of the heel.

Treatment of Recent Cases—Subastragalar arthrodesis is valuable in the recent as well as the old fractures of the os calcis. In the recent cases too, the operation should be combined with other procedures that will correct the deformity or minimize its effects.

There are opponents to this form of treatment, and some surgeons report excellent results by reduction alone. Harding reports an average disability of five months for 15 cases treated by his method of closed reduction. Harding's method (Fig. 600)

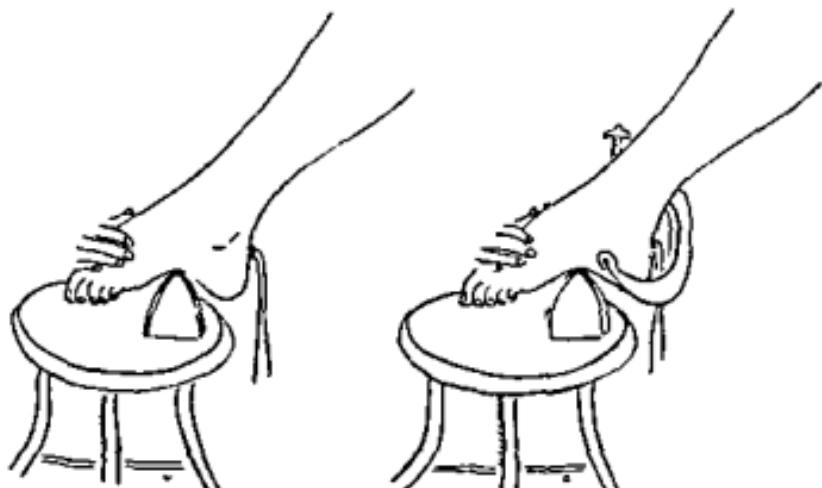

Fig. 600.—Harding's method of closed reduction of fracture of os calcis (Harding Jour of Bone and Joint Surg p 721 1926)

consists in (a) claw hook retraction of the heel without tenotomy of tendo achillis (b) downward traction of the forepart of the foot at the same time and over a wedge, (c) pressure by a D clamp over the heel to reduce the broadening of the os calcis (d) cast from toes to midthigh with the foot in plantar flexion.

Quite recently I came across a paper by Berard reporting a case of open reduction with maintenance of the fragments in

Examination—There was a very marked fulness beneath each external malleolus, a pronounced eversion of both heels, and limitation of dorsiflexion at the ankle to about 100 degrees. The patient stood up with great difficulty, and could not take a step without support. The remainder of the physical examination was essentially negative.

Treatment—Within three weeks after his admission I had done the arthrodesing operations and tenotomies of the Achilles tendons. I did one side at a time with an interval of ten days between operations.

Progress—He was discharged from the hospital in the latter part of February, walking without support, but with some pain and with a marked shuffling gait. He returned to me in the early part of March complaining that there was something that slipped on the outer side of each ankle when he walked, he said that for several years previous to the accident this "slipping" had been a common occurrence on the right side. Examination at this

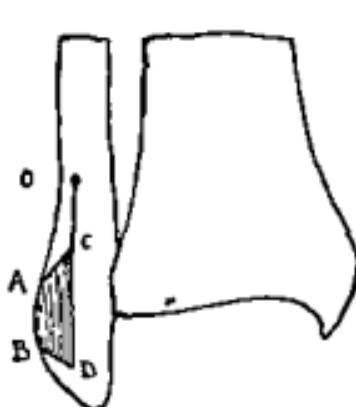

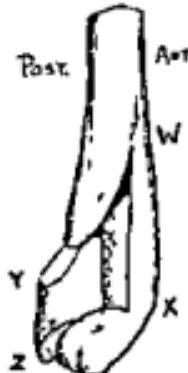

Fig. 599.—Kelly's operation for dislocated peroneal tendons. (R. E. Kelly, Brit. Jour. of Surg., Published by John Wright and Sons, Ltd.)

time showed a dislocation of both peroneal tendons on each side, the tendons being visible over the posterior part of the malleolus and the lower fourth of the fibula.

I had planned to do Kelly's operation (Fig. 599), but I soon found out that the mass of bone behind and below the malleolus had so obliterated the peroneal sulcus that this procedure would be of no avail. Accordingly on March 26, 1930, I made a groove on the posterior aspect of the lower fifth of the fibula and behind the malleolus and fixed the tendons in their new bed.

He was discharged from the hospital in the latter part of May. He had been walking about the hospital for two weeks before discharge, and up until that time there had not been any recurrence of the dislocation of the tendons. At the time of his discharge the gait was markedly shuffling and there was a decided eversion in both heels.

Comment—The patient was undoubtedly improved by the operations. However, and in spite of the patient's history, had

position with a bone graft and apparently without any tenotomy for this case Berard reported a disability of three months I believe that open reduction without the bone graft, but with a tenotomy, is a logical procedure, and if the fracture lines run into the neighboring joint, a subastragalar arthrodesis can be done at the same time

FRACTURES OF THE TARSAL SCAPHOID

These fractures are uncommon, and usually result from forced plantar flexion of the foot over some object in landing from a fall or a jump. There are two theories of the mechanism (1) Pressure of the astragalus against the scaphoid, (2) pressure of the middle cuneiform on the inferior aspect of the scaphoid. X Rays usually show a wedge shaped bone with the bone pushed up above the line of the astragalus (Compare Fig 598 with Fig 601)

Case IV —W. E. age thirty eight years. The previous medical history and personal history are not pertinent to the discussion

History of the Present Illness —On July 24 1929 the patient fell 40 feet landing on his feet. He was taken to a hospital in the town where the fracture occurred detained there forty eight days and plaster casts applied no history of any operations or attempted reduction

He was admitted to this hospital on March 3 1930 complaining of pains in the right foot marked swelling and inability to use left foot. He had been using crutches or a cane ever since he had been discharged from the hospital

Examination —General physical examination negative

Lower extremities Left Extreme valgus deformity of left foot. Marked thickening at lower end of tibia. No motion at ankle or subastragalar joints. Foot and leg markedly swollen

Right Except for painful inversion of the foot the examination was negative

X Ray Examination —Malunion fracture of lower end of tibia and fibula left (Fig 601) fracture of scaphoid right (Fig 602)

Case V —Wm. K. age thirty years. Lumber yard foreman

History of Accident —On November 28 1928 he jumped from a box car landing on the rails. He was treated in a hospital near here for multiple fracture of both feet an anesthetic was given for reduction and plaster casts applied

He was admitted to this hospital on February 28 1929 complaining of severe pains in the left foot and inability to walk more than a square or so. There were no symptoms referable to the right foot

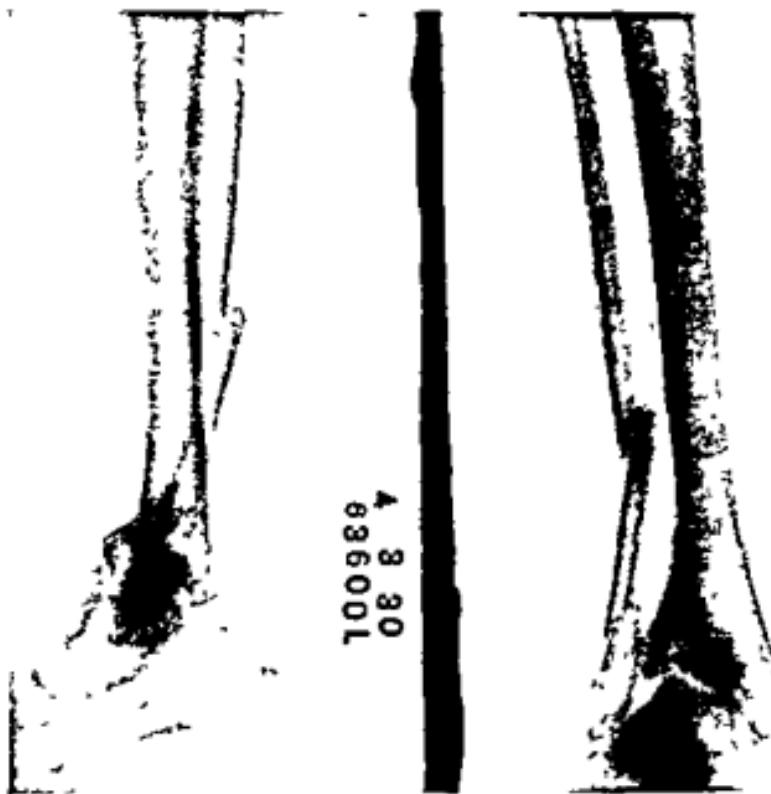

Fig. 601.—Case IV. Malunion of fracture of left ankle.



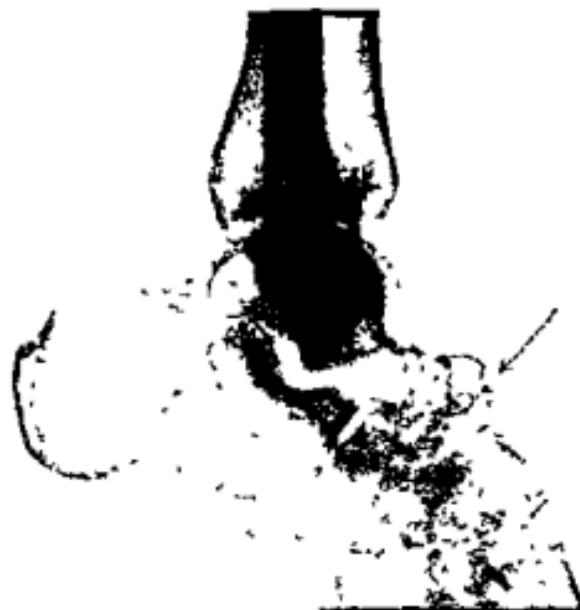

Fig. 602.—Case IV. Fracture of scaphoid.

of the ankle, on which reconstruction procedures have been inaugurated

The removal of the bone seems to be sufficient in these cases. On W K, Case V, I filled in the gap with a small bone graft. On W E, Case IV, I did not use any graft, the result in Case V was no better than that of Case IV, and no deformity resulted in Case IV.

CONCLUSIONS

Nearly all cases of fractured os calcis require some form of radical treatment. All cases of compression fracture of the scaphoid demand open reduction.

Examination Lower Extremities—Right. There was a marked prominence on the dorsum of the foot at the level of Lisfranc's joint, the projection gave to the foot the appearance of a cavus deformity. All motions were normal.

Left. Just distal to the ankle joint on the inner side of the dorsum of the foot there was a small bony projection. No motion at the subastragalar joint. The gait was of the pedestal type.

x-Ray Examination—(1) Old fracture of all three cuneiforms, left, and (2) old fracture scaphoid, right (Fig. 603).



Fig. 603—Case V. Fracture of scaphoid.

Comment—It is improbable that any form of closed reduction would be successful in these fractures of the scaphoid. Lenche has reported a successful result by open reduction, and this procedure would seem to be the correct method of treatment. In the cases where open reduction is impossible and in the old cases, removal of the fractured bone is the only means of relieving the symptoms. Functionally at least, the astragaloscaphoid joint is a portion of the subastragalar, as is shown by the histories of Cases IV and V. After removal of the scaphoid bone, which I did on both patients shortly after their admission to the hospital, the symptoms disappeared. In Case V, the patient returned to light work in June, four months after the operation and seven months after the injury. W. E., Case IV, has not yet returned to work on account of the malunion of the fracture.

CLINIC OF DR ASTLEY P C ASHHURST¹

DR JOHN W KLOPP CLINICAL ASSISTANT

EPISCOPAL HOSPITAL

THREE COMMON SURGICAL DISEASES OF THE RECTUM HEMORRHOIDS PROLAPSE OF THE RECTUM IN CHILDREN, AND FISTULA IN ANO

THIS clinic is devoted to a consideration of three of the commonest diseases of the anorectal region namely hemorrhoids fistula in ano and prolapse of the rectum in children. Many of the following facts though scarcely original but rather illustrative of what has been known and taught for years have been secured from the records of this² and a neighboring³ hospital and the patients are from the surgical service of Prof Astley P C Ashhurst except the child with prolapse who is in charge of Dr E G Alexander. Since the greater proportion of these three common anorectal diseases will fall under the care of practitioners of general medicine at least during the first and what is often forgotten by the operator the last part of their courses and not as might be supposed to proctologists and surgeons it is with the family doctor in mind that this study is undertaken.

HEMORRHOIDS

Hemorrhoids or piles have been defined as varicose veins of the rectum and anal region and by varicose is meant unnatural permanently dilated tortuous and elongated veins⁴. Just what

¹ Clinic before a section of the Fourth Year Class in Surgery School of Medicine University of Pennsylvania held in the operating room of the Episcopal Hospital

² Hospital of the Protestant Episcopal Church

³ St Christopher's Hospital for Children

⁴ Da Costa John Chalmers Modern Surgery W B Saunders Co Philadelphia 1900 p 305

posture. Likewise, the sedentary habits of civilized races make them more liable than primitive ones. According to the statistics of this general surgical clinic, it is more frequent in men than in women (Table 1), but it is probable that experience in a gynecological clinic might lead one to the opposite conclusion. It occurs for the most part in adult life being rare in children. The carelessly made diagnosis, 'hemorrhoids' in children under three years of age is usually prolapse or polyp.

TABLE 1

958 cases of hemorrhoids treated by operation at the Episcopal Hospital 1903-1928 inclusive tabulated according to diagnosis and sex

Diagnosis	Number of females	Number of males	Total males and females
Internal hemorrhoids	150	522	672
External hemorrhoids	33	157	190
Intero external hemorrhoids	13	83	96
Total all kinds of hemorrhoids	196	762	958

For purposes of study hemorrhoids are classified as internal, external, or intero external according to their relation to the external sphincter. The internal variety is most common as shown in Table 1. They may also be designated as inflamed, thrombosed, ulcerated, and gangrenous, terms which are self explanatory.

The most characteristic symptom of hemorrhoids is bleeding although this is confined to the internal variety. It occurs during or after defecation. Its bright red color and distribution only on the surface of the stool serve to distinguish such blood from that escaping higher in the intestinal canal in which case it is more likely to be dark brown and more intimately mixed with the feces. Cases of hemorrhoidal bleeding as vicarious menstruation have been recorded as curiosities.¹ Internal hemorrhoids may cause no discomfort unless during attacks of constipation or diarrhea they may become swollen causing a constant sense of fulness and varying degrees of pain, itching, paresthesia, and throbbing of the perineum and may even prolapse. When inflammation sets in the pain may become most

¹ Auerbach I. Arch f Verfassungskr. 1926 xxviii 15

veins become dilated, tortuous, and elongated used to be in dispute, but in recent years it is well established that not all hemorrhoids come from one venous system, those on the inside (*i. e.*, inside the external sphincter, and hence covered with mucous membrane) are related to the inferior (external) hemorrhoidal vein, while those on the outside surrounding the anal orifice *may* contain dilated, elongated, tortuous branches of the skin veins. These points are of little more than academic interest, however, for all three hemorrhoidals have a free anastomosis. Not only is the general circulation represented through the inferior (external) hemorrhoidal via the internal pudic, into which it drains, and through the middle hemorrhoidal via the internal iliac or a branch, but also the portal system through the superior (internal) hemorrhoidals via the inferior mesenterics, into which they empty.¹

Some authorities believe that occasionally hemorrhoids are encountered which fail to fit the above definition, these being neoplasms, hemangioma, and not mere varicose dilatations of preformed veins, and point out the curious fact that hemorrhoids in children are apt to belong to this class.² Montague,^{3,4} however, vigorously disputes this view, even going so far as to place this in his long list of the popular fallacies concerning hemorrhoids.

These and other considerations are important from the standpoint of etiology, for embedded in loose areolar tissue, these poorly supported, valveless veins are subject to the bottom-most hydrostatic pressure of a tall column of blood above, peculiarly liable to stasis and increased pressure from causes both physiologic and pathologic, not only in the general, but in the portal system as well. The fact that the incidence of this disease is very much smaller in the lower animals suggests that it is part of the exacting debt man has had to pay for the upright

¹ Ashurst, Astley P. C. *Surgery, Principles and Practice*, Lea & Febiger, Philadelphia, 1920, p. 961.

² Johnson, A. B. *Surgical Diagnosis*, D. Appleton & Co., New York and London, 1909, vol. II, p. 244.

³ Montague, J. F. *Med. Jour. and Rec.*, 1920, xxviii, 445.

⁴ *Ibid.* p. 487.

patients after the surgeons have finished with them. Accordingly, this patient will be operated upon by that method.

Case I—E. K. a white schoolboy ten years of age gives a history of chronic constipation with moderate straining at stool. For the past four months he has been suffering attacks of pain on defecation lasting for a day or two but causing relatively little trouble. Four days ago the present attack commenced but it differed from previous ones in that it was accompanied by slight bleeding at the end of defecation. Two days ago he passed an amount of blood which frightened his parents and they brought him here on the advice of their physician.

You will notice that I employ the lithotomy position and that the patient is anesthetized with nitrous oxide-oxygen. In adults I much prefer to use spinal anesthesia although some operators employ local or sacral¹ almost routinely. After having cleansed the field with soap water and alcohol and draped the patient I will dilate the sphincter carefully inserting one well lubricated index finger at first and then both later as the first makes more room finally separating the two gently in various diameters of the anus. If my wrists are crossed this stretching process is facilitated and is under better control. Now as my hands are held back to back with the index fingers in the rectum parallel to each other and separated about 1 cm. they serve as a proctoscope and a view of the anal canal and lower rectum is obtained comparable to that given by more or less elaborate instruments.² Some surgeons stretch the sphincter till their fingers bump the rami with the object of paralyzing the muscle to prevent postoperative spasm and pain but I believe this is poor practice as it is unnecessary as far as relieving pain is concerned and may do permanent damage to the sphincter. Other authorities do not dilate at all except of course in order to get the internal piles down. But the average operator will do better if he dilates the sphincter at least moderately. You will note now that this boy's rectum and anus are empty and clean both normal findings. No feces come down from above because the patient has been prepared by emptying his colon with mild laxatives yesterday and an enema or two this morning. Drastic measures in this respect are not to be recommended. This dark red lump at five o'clock on the anal circumference lies just on the edge of the mucocutaneous junction so that it is partly inside the sphincter and partly outside. Notice that it bleeds at the slightest touch. It is covered by red mucous membrane on its internal bleeding portion and by skin out here beyond the anal margin an intero-external hemorrhoid. Two smaller ones wholly internal which are not so prone to bleed lie on the right here at about seven and ten o'clock. These three sites are constant for primary piles. Secondary piles not present in this boy are never more than four in number.³ When they

¹ Syms P. Surg Gynec and Obstet 1924 xxiv 349.

² Di Costa J. C. Modern Surgery W. B. Saunders Co. Philadelphia 1900 p. 878.

³ Miles quoted by Ashurst Astley P. C. Surgery Principles and Practice Lea & Febiger Philadelphia 1920 p. 961.

intense and the patient quite disabled as a consequence of this or something more serious. For some curious reason, the suffering thus entailed is usually classed, like seasickness, as something quite humorous, but indeed very serious consequences have been noted.¹ For example, sudden large profuse hemorrhage might exsanguinate the patient, or, what is often just as bad, though less spectacular, insidious, repeated small hemorrhages may give rise to a profound grade of secondary anemia.² Gangrene of the rectum following long-standing prolapsing hemorrhoids is sometimes seen,³ and intestinal obstruction has been noted.

The treatment, of course, varies with the pathologic condition found. Mild cases demand little more than regulation of the diet, and of the bowels through gently acting laxatives if necessary. Removable causes should be sought, bearing in mind the discussion about etiology. Prolapsed piles, if they fail to slip back themselves, must be replaced, and such cases demand scrupulous attention to cleanliness, irrigations being of value here. Astringent ointments or suppositories are useful as local applications, but inflamed hemorrhoids usually require more careful attention. In case of inflammation, the patient should rest in bed with the hips elevated, and apply ice-bags, or dry heat to the perineum. If this fails to relieve after a reasonable trial, the doctor can easily do so by incising the thrombosed piles and turning out the clots. Anything more radical demands hospital care according to modern standards.

The operations usually employed for hemorrhoids are ligation and excision, clamp and cautery injection, and excision of the pile-bearing area of the rectal mucosa (Whitehead's operation). For the average operator, the ligation method is the easiest and gives the best results according to the experience of Dr. E. T. Crossan,⁴ who, as director of our end-result clinic, is in the same favorable position as the family doctor to observe

¹ Montague, J. F.: Amer. Jour. Surg., 1925, xxix, 67.

² Saphir, J. F.: Med. Jour. and Rec., 1928, cxlviii, 503.

³ Milligan, E. T. C.: Proc. Roy. Soc. Med., London, 1928, xvi, 1443.

⁴ Crossan, Edward T.: Personal communication.

patients after the surgeons have finished with them. Accordingly, this patient will be operated upon by that method.

Case L—E. K., a white schoolboy, ten years of age, gives a history of chronic constipation with moderate straining at stool. For the past four months he has been suffering attacks of pain on defecation, lasting for a day or two but causing relatively little trouble. Four days ago the present attack commenced but it differed from previous ones in that it was accompanied by slight bleeding at the end of defecation. Two days ago he passed an amount of blood which frightened his parents and they brought him here on the advice of their physician.

You will notice that I employ the lithotomy position and that the patient is anesthetized with nitrous oxide-oxygen. In adults I much prefer to use spinal anesthesia although some operators employ local or sacral¹ almost routinely. After having cleansed the field with soap water, and alcohol and draped the patient I will dilate the sphincter carefully inserting one well lubricated index finger at first and then both later as the first makes more room finally separating the two gently in various diameters of the anus. If my wrists are crossed this stretching process is facilitated and is under better control. Now as my hands are held back to back with the index fingers in the rectum parallel to each other, and separated about 1 cm., they serve as a proctoscope and a view of the anal canal and lower rectum is obtained comparable to that given by more or less elaborate instruments.² Some surgeons stretch the sphincter till their fingers bump the rami with the object of paralyzing the muscle to prevent postoperative spasm and pain but I believe this is poor practice as it is unnecessary, as far as relieving pain is concerned and may do permanent damage to the sphincter. Other authorities do not dilate at all except of course in order to get the internal piles down. But the average operator will do better if he dilates the sphincter at least moderately. You will note now that this boy's rectum and anus are empty and clean both normal findings. No feces come down from above because the patient has been prepared by emptying his colon with mild laxatives yesterday and in enema or two this morning. Drastic measures in this respect are not to be recommended. This dark red lump, at five o'clock on the anal circumference lies just on the edge of the mucocutaneous junction so that it is partly inside the sphincter and partly outside. Notice that it bleeds at the slightest touch. It is covered by red mucous membrane on its internal bleeding portion and by skin out here beyond the anal margin an intero-external hemorrhoid. Two smaller ones wholly internal which are not so prone to bleed lie on the right here at about seven and ten o'clock. These three sites are constant for primary piles. Secondary piles, not present in this boy are never more than four in number.³ When they

¹ Syme P. *Surg. Gynec. and Obstet.*, 1924, xxix, 349.

² Dr. Costa J. C. *Modern Surgery*, W. B. Saunders Co., Philadelphia, 1900, p. 878.

³ Miles quoted by Ashurst Astley P. C. *Surgery, Principles and Practice*, Lea & Febiger, Philadelphia, 1920, p. 961.

are present, the operator will do well to leave a small island of mucous membrane between each to prevent cicatrical stenosis. I now grasp each of the three separately with Allis forceps (an ordinary hemostat would tear or slip off), before proceeding further, for if I should grasp only one at a time, completing the operation on that before going to the second, then I might dislodge ligatures as I searched for the next. Selecting the lowermost, i.e., nearest the floor, first, in order to keep blood out of the field of the other two higher up, I will first cut a groove with curved scissors through the skin covering the margin of the pile, taking care not to make this groove too far centrifugal to the mucocutaneous junction, lest a contracture result. As cutting the groove severs cutaneous nerves, it alleviates much of the post-operative pain, and, furthermore, it serves to anchor the transfixing ligature I am about to apply. I now transfix the center of the base of the pile with a large curved (either round, or skin-cutting) needle, carrying a very heavy double-silk ligature, with both ends of equal length. I carry the needle from above (cephalad) downward, in order to estimate more accurately just how much needs to be tied off, bringing it out exactly in the groove just made. Now, as the needle is cut away, leaving four loose ends of ligature, I strangulate the pile by tying the appropriate two very firmly below the hemorrhoid in this groove, and the opposite pair above it, using the Allis forceps as a tractor on the pile. It is well to relax this traction just as the ligature is pulled tight, otherwise it might slip later. The part distal to the ligature seems to be of sufficient bulk to excise, but note as I do so, that I preserve enough stump to hold the ligatures, and that I do not cut these short till I am sure the field is dry. Some operators tie the two upper strings to the two lower ones at this stage, hoping thereby to squeeze a crescentic scar into a linear one of smaller size. The remaining two hemorrhoids give me less concern as they are wholly internal, and, therefore, do not require my grooving their margins before ligating and excising. Iodoform powder dusted on the wound is somewhat analgesic and anti-septic. I will use it before applying this sterile gauze pad to the perineum. I might have inserted a small soft-rubber catheter to allow gas to escape, but larger tubes or rectal plugs are to be condemned. I fail to see how morphine suppositories can be employed rationally, although occasionally I insert one at this stage.

The boy will be placed on his back in bed in the "hips high" position, maintained by placing pillows under his thighs, and, if he needs it for pain, morphine will be given.¹ It is not wise to use the patient's ability to stand pain as a guide in giving morphine but to use it freely for a day or two on the slightest provocation. A physician friend once advised me that this would be his policy in all minor surgical cases after he recovered from the experience of a tonsillectomy on himself. The administration of opium or other constipating drugs to 'tie up the bowels' is utterly useless, except in young children, for a simple explanation to the patient that it would be

restricted up till then liberalized. Enemas should be avoided. The dressing is changed daily the parts being kept dry and for the succeeding two weeks the patient must pay close attention to local cleanliness. He may be allowed to get on the tenth to twelfth day and as his family physician takes charge of him later he should be apprised of the history of chronic constipation.

The remaining types of operations for hemorrhoids can be dispensed with briefly. The clamp and cautery method requires preliminary grooving of the skin and other technic similar to the ligation method up to the point of transfixing the strangulating ligature. Instead, the hemorrhoid is crushed at its base with a flat pile clamp applied radially to each in succession and the projecting portion of hemorrhoid burned off not too closely with the actual cautery at a cherry red (not white) heat. Although the skin surface of such clamps is covered by a substance having poor heat conductivity such as a lead or ivory face it is safest to insert wet gauze between it and the skin before using the cautery to prevent blistering. Care must be exercised in opening the jaws of this clamp to avoid tearing the eschar apart.

The injection of hemorrhoids is surrounded in popular professional circles by an unsavory atmosphere of charlatanism but is beginning lately to occupy its rightful dignified and ethical position as a method of scientific value although it is not applicable to all kinds of hemorrhoids. Experience with it in this clinic is so limited as to make any further observations presumptuous.

The Whitehead excision of a cylinder of anal and rectal mucosa in the pile bearing area with suture of the upper cuff to the mucocutaneous circumference of the anus is becoming less and less popular as surgeons continue to encounter the characteristic sequela a deformity of the rectum with cicatricial stenosis. Case II illustrates this.

Case II—Mrs. K., white age sixty years, was operated upon in June 1921 by a very competent surgeon. The operation consisted in a cervical and perineal repair with the Whitehead operation for extensive prolapsing hemorrhoids. Her convalescence was uneventful but by the time a year had elapsed the patient began to find herself constipated more and more. In another year or two she noted the typical lead pencil stool of rectal

stenosis, and her constipation by that time had become almost absolute. In May, 1928 it was necessary for her to return to her surgeon, who found at the site of his operation seven years previously, a scar so firm and contracted as to make the subsequent dilatation under gas a formidable procedure. Since then the patient has been passing rectal dilators herself at home, keeping herself fairly comfortable. Smith¹ reports good results in these scarred cases by using a cautery.

PROLAPSE OF THE RECTUM IN CHILDREN

Before operating upon Case III, a child with prolapse of the rectum, I shall consider a few points about this disease in children. When only the mucous membrane of the anus protrudes, this is called "anal prolapse," and all stages between this and prolapse of the entire colon to the ileocecal valve are possible. If the prolapse cannot be pushed back, the probability is that the muscular coats as well are protruding, and the term "procidentia" applies.

Anatomical peculiarities of childhood have been used to account for the greater incidence of this disease among young children. Thus, the sacrum and coccyx are nearly vertical, and so is the rectum on account of the small amount of tilting of the pelvis at this age, and the mesosigmoid is longer in children. It is significant also that most cases occur just at the time when the child is making a transition to the upright posture, between the first and third years (Table 2). Furthermore, weak pelvic support is prone to occur in the wasting diseases of infancy, and intestinal disturbances are rampant in this same age group—so that we have a combination of factors to account for its age incidence.

Operations for rectal prolapse are legion. They may be classified according to the following outline²:

- 1 Excision of the pathologic part
 - (a) In whole
 - (b) In part
- 2 Suspension of bowel within the abdomen.
 - (a) Without obliteration of the culdesac
 - (b) With obliteration of the culdesac.

¹ Smith, D. *Jour Amer. Med. Assn.*, 1928, xci, 879.

² Maes, U., and Rives, J. D. *Surg., Gynec., and Obst.*, 1926, xli, 594.

- 3 Fixation of the rectum to sacrum and coccyx
 - (a) Usually with shortening of the external sphincter
 - *(b) Without shortening of the external sphincter
- 4 Shortening or narrowing the gut by
 - (a) Plication
 - (b) Wedge shaped excision
 - (c) Excision of mucous membrane
 - *(d) Cautery
- 5 Plastic operation on pelvic supports

- *6 Perianal and perirectal injection of irritant chemicals
Only those marked '*' are applicable to the treatment of small children since the introduction of D Espine's simple alcohol injection has rendered the other operations obsolete¹ Case III will illustrate this operation

Case III — M. B., age three years, is a white male whose mother brought him to the dispensary last winter complaining of a lump in his left scrotum. The examining surgeon diagnosed this hydrocele left and noted that the child had a small (0.5 cm. diameter) umbilical hernia and a redundant prepuce. Operation for all three conditions was advised but as the child had a chronic cough it was deemed wiser to wait till warm weather. Two days ago his mother who had been on the verge of bringing him back for operation in accordance with this advice noticed that his rectum came down and this event terminated her procrastination. Examination at that time revealed a prolapse consisting of mucous membrane of the anus and lower rectum which protruded 2 or 3 cm. This bled easily but was readily reduced in the usual manner by first lubricating with sterile olive oil and then pressing steadily on the apex with one hand while using the bunched fingertips of the other around its circumference as a guide. It has been held in place since by keeping the child's buttocks strapped tightly together with a broad strip of adhesive plaster. He has had the usual preoperative preparation of a mild laxative (not a purge) and a gentle cleansing enema. Ether anesthesia is best for so small a child.

He is held in the lithotomy position while I cleanse the field with soap water and alcohol and drape him. Now using my left index finger in his rectum as a guide I take this syringe containing 2 cc. of absolute alcohol in the other hand and using a long needle of about 23 gauge inject it perirectally. Notice that I insert the needle at right angles to the skin about 0.5 cm. to the left of the anal margin at a point just posterior to its horizontal diameter. In a child of this size the alcohol is injected at a depth of about 4 cm. Care must be exercised not to get too close to the rectal wall with the point of the needle for infection might result as indeed was the case in one of the series I will discuss later (Table 2 Case No. 25545).

¹ Alexander L. G., Ann. of Surg. 1922, lxxvi, 496.

stenosis, and her constipation by that time had become almost absolute. In May, 1928 it was necessary for her to return to her surgeon, who found at the site of his operation seven years previously, a scar so firm and contracted as to make the subsequent dilatation under gas a formidable procedure. Since then the patient has been passing rectal dilators herself at home, keeping herself fairly comfortable. Smith¹ reports good results in these scarred cases by using a cautery.

PROLAPSE OF THE RECTUM IN CHILDREN

Before operating upon Case III, a child with prolapse of the rectum, I shall consider a few points about this disease in children. When only the mucous membrane of the anus protrudes, this is called "anal prolapse," and all stages between this and prolapse of the entire colon to the ileocecal valve are possible. If the prolapse cannot be pushed back, the probability is that the muscular coats as well are protruding, and the term "procidentia" applies.

Anatomical peculiarities of childhood have been used to account for the greater incidence of this disease among young children. Thus, the sacrum and coccyx are nearly vertical, and so is the rectum on account of the small amount of tilting of the pelvis at this age, and the mesosigmoid is longer in children. It is significant also that most cases occur just at the time when the child is making a transition to the upright posture, between the first and third years (Table 2). Furthermore, weak pelvic support is prone to occur in the wasting diseases of infancy, and intestinal disturbances are rampant in this same age group—so that we have a combination of factors to account for its age incidence.

Operations for rectal prolapse are legion. They may be classified according to the following outline².

1 Excision of the pathologic part

- (a) In whole
- (b) In part

2 Suspension of bowel within the abdomen.

- (a) Without obliteration of the culdesac
- (b) With obliteration of the culdesac.

¹ Smith, D. Jour Amer Med Assn, 1928, xci, 879

² Maes, U., and Rives, J. D. Surg, Gynec, and Obst., 1926, xlii, 594

Case No.	Sex	Age	Treatment	Duration		Cure
				3 days	4 days	
21217	M	4 years	D.E.p ne s alcohol injection	1 week	1 week	Cured
24293	W	4 years	D.E.p ne s leuk 1 n ec ioc	Unknown	2 weeks	Cured
24125	F	2 years	D.E.p ne s alcohol injection	Unknown	1½ months	Cured
25413	M	2 years	D.E.I ne s alcohol injection	1½ years	1 month	Per anal abscess & 1 yrs lat r
25545	M	19 months	D.E.p ne s alcohol injection	Unknown	1 year	Cured
25795	F	2 years	D.E.p ne s alcohol injection	Unknown	1 week	Cured
26273	F	3 years	D.E.p ne s alcohol injection	D'rrhea	6 days	Cured
26730	F	3 years	Strapped	D'rrhea	3 weeks	Cured
28205	M	23 months	D.E.p ne s alcohol injection	Unknown	1 month	?
28940	F	4 years	D.E.p ne s alcohol injection	Cough Constipation	2 days	Cured
30059	M	2 years	D.E.p ne s alcohol injection	Occurred in hospital following sigmoid	4 days	Cured
30256	F	23 months	D.E.p ne s alcohol injection	Unknown	6 days	Cured
31435	U	2 years	D.E.p ne s alcohol injection	Breathlessness 1 year ago		

TABLE 2
SUMMARY OF CASES OF PROLAPSED RECTUM, ST. CHRISTOPHER'S HOSPITAL FOR CHILDREN, 1921 TO 1929, INCLUSIVE

Case Num- ber	Age	Treatment	Pathology	Duration	Result
19672	1 13 months	D. Espine's alcohol injection	U. Unknown	2 to 3 months	Recurrence at first bowel movement, gone since
19661	1 1 years	D. Espine's alcohol injection.	Polyp	4 month by	Recurrence during bowel movement on fifth day. Stripped. None since
19679	11 2 years	D. Espine's alcohol injection	Diarrhea	3 weeks	Recurrence on first bowel movement, fourth day. Stripped. None since
19745	11 3 years	Treated wasting disease strained testes	Wasting illness	4 months	Cured
19792	11 4 years	D. Espine's alcohol injection	Bronchopneumonia with bad cough, 1 year age?	Few days	Cured
19767	11 22 months	D. Espine's alcohol injection	Pharynx, severe	1 week	Cured
19761	11 5 years	D. Espine's alcohol injection	Uterus phimosis, phimosis & trach	?	Cured
19770	11 2 1/2 years	D. Espine's alcohol injection	Unknown	1 week	Cured
19814	1 6 years	D. Espine's alcohol injection	Unknown	1 year	Recurred in 1 month. Repeated. Cured
19886	P 1 1/2 years	D. Espine's alcohol injection	Constipation	10 days	Cured
20073	11 3 years	D. Espine's alcohol injection	Unknown	1 week	Cured
20876	11 5 years	D. Espine's alcohol injection	Culter and brother had polypoid disease childhood	2 years	Recurred 9 days later. Polyp removed
21052	11 4 years	D. Espine's alcohol injection	Severe diarrhea. Bloody stools	1 week	Recurred ten 16 days later. Stripped cured
21603	11 3 years	D. Espine's alcohol injection	Hematocele. Poor nutrition	1 month	Cured
21616	P 1 years	W. Spine's alcohol injection	Bronchitis	6 weeks	Cured

			3 times	Cure 1
23217	M	4 years		Cured
24793	M	4 yrs &		Cure 1
24415	F	2 years		Cured
25613	M	2 years		P. anal abscess 9 1/2 lat r. Cured
25545	M	19 mon hs		Cured
25795	F	2 years		Cured
26223	F	3 years		Cured
26330	F	3 years		Cured
253705	M	13 mon hs		?
28940	F	4 years		Cure 1
30059	M	2 years		Cured
30136	F	23 months		4 d 38
310435	M	2 years	12 h p	6 d 38
			epartumon a 1362 a o	

Two cc are injected in a similar manner on the left side, but before doing this, I shall first change my gloves, and use the right index finger as a guide in the rectum instead of the left. Collodion seals are scarcely necessary, but the buttocks must be strapped together. This child will now have his hydrocele and hernia repaired, and will be circumcised. It is good practice to circumcise all boys routinely following rectal prolapse operations, just as it is in herniorrhaphies in children.

This child will be kept in bed for about ten days, with his buttocks strapped together. For a few days he will be given a constipating diet, and appropriate doses of paregoric, and on the fourth day a dose of castor oil, and a more liberal diet. For two or three weeks this strapping must be renewed after each defecation, which had better be allowed only while the child lies on his side.

If the prolapse recurs at the time of the first few bowel movements following the injection, there need be no cause for alarm, as simple replacement and strapping usually suffices to cure, but once in a while a second injection must be given, this rarely fails.

Table 2 is a summary of 26 rectal prolapse cases treated by the D'Espine method, and two by strapping, on the service of Dr. E. G. Alexander, who reported some of them in 1922.

Of the 28 cases, 17 were males and 11 females. The approximate average age was a little over three years. All were cured except possibly one, whose parents removed him against our advice, when the prolapse recurred on the ninth day (Case No 20876). Four others recurred shortly after operation, but were cured by simple strapping. One recurred in a month, but was cured by repeating the injection. Only one complication occurred, that being a perianal abscess probably from faulty technic, but this child was cured also. This operation has extreme simplicity, almost 100 per cent success even in bad cases, and freedom from complications to recommend it as the operation of choice in prolapse of the rectum in children, although there are other simple, "bloodless" operations of some merit,¹ and some operators use chemical irritants other than alcohol.^{2,3} Rainey⁴ advises conservative treatment by strapping, rest in bed, and hygienic care, resorting to operative measures only

¹ Heald, C. L. *Surg., Gynec., and Obst.*, 1926, xlii, 840.

² MacEwen, J. A. C. *Brit Med Jour.*, 1928, I, 633.

³ Fansler, W. A. *Jour Lancet*, 1926, xlii, 374.

⁴ Rainey, W. R. *Illinois Med Jour.*, 1926, I, 345.

when these fail. Since the alcohol injection is so simple it would seem to supplant even such methods which have their time consuming fault as powerful argument against them in these days of the excess cost of medical care.

The explanation for the mechanism of cure in alcohol injection has been checked by autopsy findings¹. Postmortem dissection reveals a productive inflammation followed by proliferation of connective tissue in the space between rectum and lower pelvic floor.

FISTULA IN ANO

Fistula in ano is usually secondary to an ischiorectal abscess or one of the other kinds of abscesses occurring around the rectum and anus but may be primary. All fistulas about the anus are not *fistulae in ano* for a few may come from various parts of the neighboring skeleton a peri urethral abscess or a phondal sinus. Treatment directed against a fistula fails to cure such cases. Some are undoubtedly tuberculous² though just what proportion is doubtful judging by publication of widely variable results in the literature³ and a few are syphilitic. Of the 443 fistulas operated upon in the Episcopal Hospital from 1905 to 1928 inclusive 369 were in males and only 74 in females. Ten of the men were suffering from proved pulmonary tuberculosis as were 3 of the women. One each of syphilis, diabetes mellitus, psoriasis and tuberculosis of the rectum occurred in this same series. Of 297 males and 71 females operated upon for ischiorectal abscess during the same span of years 16 males and 2 females later developed fistula. Four males and 2 females with ischiorectal abscess also had proved pulmonary tuberculosis and another man had a tuberculous hip. But of 947 cases of proved pulmonary tuberculosis only 3 males and 1 female came to operation for fistula in ano.

If the fistula is open at both ends one within the bowel and the other outside on the skin it is called complete. If

Brown H and Drake T G H Arch Pediatr 1924 xl 716

¹Cogan R C Inter Clin J B Lippincott Phila 1930 vol 1
Se 40 p 43

²Fansler W A Jour Amer Med Assn 1925 lxxxv 671

open at one end only, it is called blind—either blind *internal* or blind *external*, according to the location of the orifice inside or outside. Sometimes there are multiple openings from various ramifications of a complicated fistula, which may partly encircle the circumference of the anus in horseshoe form; or several independent fistula may be present.

Fistulas are likewise classified according to their course with reference to anatomical structures, corresponding to the types of abscesses from which they are derived, as: (1) Perianal (between skin or mucous membrane and external sphincter), (2) ischio-rectal (between skin and levator ani), often blind external, but often opening between the sphincters or rarely above the internal, and, (3) fistulas arising above the levator.

Incomplete fistulas may cause very trivial symptoms as long as their mouths remain open, but are annoying from the continual irritating discharge. When they fail to drain, however, they are apt to cause pain, tenderness, and throbbing. Blind internal fistula patients suffer from intermittent attacks of pain, with subsequent passage of pus and blood as the dammed-up pus is discharged into the bowel. Complete fistulas cause more trouble as they permit leakage of feces and gas.

The opening is often difficult to demonstrate, a careful search among the anal creases and behind tabs of skin often being necessary in external cases. If this fails, sometimes the finger in the rectum can squeeze out some telltale mucus, from within, or can feel the direction which the fibrous tract takes. Often the tract opens through a papilla, which, in tuberculous cases, is apt to be surrounded by typical "apple jelly nodules."

Treatment consists in laying bare the fistulous tract, and excising or destroying the pyogenic membrane which may or may not be lined with epithelium. Prompt incision of an abscess of this region in a radial direction close to the anus will sometimes prevent the formation of a fistula.

Case IV—A white male, age thirty-four years, had a "sore near his

The patient is under a spinal anesthetic in the lithotomy position and has been cleaned and draped, and his sphincter dilated. His preparation was similar to that for the preceding cases. A tiny pink spot like a small pimple is seen here just outside the anus at about four o'clock. With my left index finger within the rectum as a guide I can pass a fine probe through a hole in the summit of that 'pimple' and along a tract which passes radially toward the anal wall terminating blindly at a point just beneath the mucous membrane between the two sphincters. This then is a blind external fistula of common type. Substituting a grooved director for the probe I can now puncture through the blind end where it is nearest the mucous membrane converting this blind external fistula into a complete one of rectorectal type. All tissues between the director and the skin I now sever with a scalpel thereby dividing the external sphincter at right angles to the direction of its fibers (an important detail) and exposing a tough trough of fibrous tissue. I excise this with scissors and close the resulting wound with about four interrupted sutures of silkworm gut passed to its depths to insure obliteration of dead spaces and finally dress the wound with sterile gauze.

I might have scraped the tract away with a curet but this one is so tough that the scissors were more satisfactory. Some operators would criticize my attempting to use primary suture in such a case they prefer to allow the wound to heal slowly from the bottom by granulation. Not all attempts at primary closure succeed but most do. The advantages of this are obvious as there is a better cosmetic result shorter convalescence less skilled convalescent care necessary and less theoretical danger of malignancy developing in a chronically irritated scar.¹ Fortunately this case presented but one tract. If I failed to excise all branches of a ramifying fistula there would be recurrence. Another common cause of failure is neglect in excising overhanging skin edges. Horseshoe fistulas should be cut in two stages in order to avoid dividing the sphincter at more than one place.

This man's wound will be dressed daily and his sutures removed in about ten days after which he may go home. The after care is similar to that given hemorrhoid cases. It demands regulation of the bowels by means of diet and other measures administered under the supervision of the family doctor.

SUMMARY

A case of hemorrhoids is used to illustrate the operative technic of a simple method of hemorrhoidectomy commonly employed by average surgeons. This is discussed from the standpoint of anatomy, etiology, and treatment before and after operation. The Whitehead operation is qualifiedly condemned because of the high incidence of postoperative cicatricial stenosis, an example of which is presented.

¹ Fitchet S M New England Jour Med 1928 cxix 766

² Pennington J R Surg Clin N Amer 1925 x 923

The experience of a small children's hospital with respect to the alcohol injection treatment of prolapse of the rectum is then summarized, and a child operated upon to demonstrate the method.

Finally a patient with fistula in ano is operated upon by a simple method, with primary closure of the wound. In the discussion of etiology, statistics are invoked to show the undoubted relation between tuberculosis and fistula.

CLINIC OF DR THOMAS J RYAN

MISERICORDIA HOSPITAL

ACUTE SUPPURATIVE OSTEOMYELITIS

THE case which I wish to present to you this morning is a young girl twelve years of age complaining of pain redness and swelling in the left leg extending from the knee to the ankle with maximum tenderness over the lower portion of the tibia. Her temperature as you will see is 103 degrees her pulse 140 and her respirations 26. Her white blood count is 21 000 hemoglobin 80 per cent and red blood count 3 900 000. This pain began one week ago in the lower portion of the leg and has gradually increased with the swelling and redness until it has attained the size which it is today.

Her past medical history does not elicit any trauma to explain its occurrence and her health has always been good. She has not suffered from any acute infectious disease within the past year and does not give any history which might suggest the causative factor for the production of this condition.

Her family history is negative.

From the clinical findings we feel justified in making the diagnosis of an acute suppurative osteomyelitis and the treatment will be thorough incision and drainage of this infection. As I make my incision over the anterior surface of the tibia you will note that a large quantity of pus escapes and the periosteum is stripped from the bone throughout its whole extent. The pus is thick creamy and contains a few small blood clots. I will take a culture from the pus and feel that the laboratory will report *Staphylococcus pyogenes aureus*. Why do I suspect this organism? First because it is so frequently found in foci of infection throughout the body the tonsils teeth in

fected superficial wounds, furunculosis, acne, pharyngitis, sinusitis, bronchitis, pyelitis, etc; secondly, it has a tendency to clump while circulating in the blood stream and become lodged in terminal vessels, and, finally, it uses the blood stream as a medium for circulation rather than growth, as does the streptococcus. General blood infection is, therefore, more frequent when streptococcus is the causative agent in the production of the osteomyelitis.

What is the significance of the elevated and ruptured periosteum? This means that the infection has made its way from the medullary cavity through the cortical canals and spread along the outer surface of the cortex under the periosteum. The periosteum was originally elevated, but with the rapid increase in tension from the spreading infection, it ruptured and the inflammatory process has spread to the surrounding tissues. This is nature's manner of relieving the medullary canal and suggests to us our plan of treatment. This elevation and rupture of the periosteum also interferes with the blood supply to the cortex and will be an important factor in the formation of the sequestrum and the production of new bone. The x-ray plate which I am showing you does not show any disease within the bone and does not even show any elevation of the periosteum so that this laboratory aid does not assist us in making our diagnosis. It is too early for rarefaction to be shown in the bone and the rupture of the periosteum explains the absence of this shadow.

A blood culture has been taken but it is too early to give you a report upon this. I will have repeated blood examinations made during the convalescent period because I appreciate that these organisms enter the blood stream in an intermittent manner.

As I examine the bone throughout its whole extent I cannot find any evidence of necrosis except a small area of softening near the lower metaphysis. I will, therefore, remove this bone and you note that upon opening the medullary canal there is a small amount of pus escaping. I will not continue any further with this operative procedure except to hold the wound open with iodoform gauze and observe the progress of this patient.

from day to day. If I noticed that her temperature continues to approach normal and her pulse decreases along with a drop in her leukocyte count, I will continue to follow a conservative plan by daily dressing of the wound and supportive treatment in the form of high carbohydrate diet, fresh air, sunlight and a

Fig. 604

tonic. I will have further x-ray studies made watching the progress of the disease in the bone and be guided by her temperature, pulse, and white blood cells as to any further operative procedure. This osteomyelitic process will gradually localize itself and produce a sequestrum which can be removed without too much destruction to healthy bone.

It requires eight to ten weeks for nature to produce a sequestrum. Shall I then remove the sequestrum? I will be guided by the extent of new bone formation and wait until the x-ray shows a good supportive structure of new bone. This period of time may be four months or it may be six or eight months. Always remember that it is as important to retain the configuration and growth of the leg as it is to remove the diseased process. What will I do if the sequestrum forms, but the involucrum is not produced? I will transplant the fibula with its upper epiphyseal line to the tibia and it will hypertrophy sufficiently to bear the weight required of it.

Some time ago it was the custom to open the entire length of the medullary canal, curet the cavity, and drain. However, it has been found that these patients continue with persisting sinuses for a long period of time and require secondary operations. The period of disability and discharging sinuses can be reduced by allowing nature to produce its own sequestrum which can easily be removed. The treatment therefore will be directed to accomplish good drainage and to institute that drainage in such a manner that the best end-result will be obtained in the shortest space of time.

The tibia develops from an upper and lower epiphyseal line, the lower one being the more active. That portion of the diaphysis which is associated with the epiphyseal line is known as the metaphysis. Between the metaphysis and the epiphysis is a cartilaginous plate in which there are numerous rapidly dividing cells which are productive of new bone formation. This cartilage should be protected in this operation in order to prevent any hindrance with the growth of bone and the incision should be directed with the utmost care to prevent any involvement of the ankle joint. The blood supply of the tibia enters the bone at an angle about its center through the nutrient artery which divides into a superior and inferior branch supplying all of the medullary canal. Numerous small subdivisions of these main branches perforate the cortex and traverse the bone through the haversian canals. The bone also receives a blood supply from perforating branches of the periosteum. This blood supply

finally terminates at the metaphysis in wide capillary loops. These wide capillary loops produce a decrease in the blood current and a generous blood supply is furnished to this portion of the bone. Due to the clumping of the staphylococcus and its intermittent invasion of the blood stream this portion of bone offers a very good medium for the development of the infection.



Fig. 60a

so that most of these fulminating cases of suppurative osteomyelitis will be found in young growing patients. In conclusion, with regard to this case I want to emphasize the importance of carefully studying the case for *foci of infection* which will account for the production of the disease. Careful blood studies should be made during the period of convalescence to determine

if any intermittent invasions of the blood stream are taking place from the tibia in conjunction with the original focus. All foci of infection should be removed, the general physical condition of the patient should be kept as high as possible, and when a sequestrum has formed with good evidence of new bone formation appearing, the sequestrum should be removed.

The care of this case will continue over a long period of time and will be watched for any further development of osteomyelitis in other portions of the body.

Progress Notes.—The temperature returned to normal in eight days and white blood count was 10,000. Repeated blood cultures were negative. The Wassermann reaction was negative. The tonsils were diseased and were removed. x-Ray examination of the teeth revealed an abscessed root which was extracted. Bacteriological examination of the pus revealed staphylococcus. Three weeks after operation a piece of necrotic bone was removed. A plaster cast was applied to the leg and an x-ray picture taken through this cast which you will note in Fig 605, shows the diseased process localizing to the lower half of the tibia. One month after admission the patient was discharged from the hospital and advised to return in three or four weeks for further x-ray studies and the application of a new cast.

CLINIC OF DRS L KRAEER FERGUSON AND JOHN PAUL NORTH

FROM THE SURGICAL SERVICES OF DR F L ELIASON
HOSPITAL OF THE UNIVERSITY OF PENNSYLVANIA
AND PHILADELPHIA GENERAL HOSPITAL

EXPERIENCES WITH THE USE OF SPLANCHNIC AND SPINAL ANESTHESIA FOR UPPER ABDOMINAL OPERATIONS A STUDY OF 150 CASES

THIS review represents our experience in an effort to avoid the use of general anesthesia in the surgery of the upper abdominal diseases. In this group fall some of the most difficult cases met by the abdominal surgeon. The patients are often poor operative risks due to long standing biliary disease often with jaundice or obesity or to emaciation and anemia caused by gastric cancer or complicated peptic ulcers. The operations to be performed may require the utmost in technical skill and are often of long duration.

A consideration of these facts makes the selection of an anesthesia of considerable importance. It should be one which gives sufficient relaxation to allow adequate exposure and at the same time it should reduce to a minimum postoperative shock and other anesthetic complications. As a rule gas (nitrous oxide and oxygen) anesthetic is adequate only for the simpler upper abdominal operations. It has proved especially unsatisfactory in the short fat thick necked type of patient in which group falls a majority of the cases of gallbladder disease. Ether or gas and ether gives sufficient relaxation but its use for the duration of a long operation predisposes to the development of postoperative shock, nausea, vomiting, abdominal discomfort and respiratory complications. In a control series of 75 upper abdominal op-

erations in which a majority of the patients were relatively good operative risks, there were 10 postoperative deaths. Six patients, 8 per cent, developed pulmonary complications, of whom 2 died of pneumonia. Convalescence was often marred by distention, vomiting, and "gas pains."

Ethylene of all the inhalation anesthetics seems to give fair relaxation with a minimum of shock, but its explosive dangers have prompted many surgeons to discontinue its use.

Attention in recent years has been directed to the use of injection anesthesia, either nerve and field block, or spinal block in poor risk patients. By these methods upper abdominal anesthesia may be produced and at the same time a minimum burden is placed upon the vital functions of the body. There is a marked absence of postoperative shock. The present study is one in which two kinds of injection anesthesia were employed, posterior splanchnic combined with local field block and subarachnoid block. We wish to describe our experience with them as found in 75 cases of each type, pointing out their advantages and disadvantages.

SPLANCHNIC ANESTHESIA

Anatomical Considerations.—Kappis and Neumann demonstrated that the sensory nerve supply of the abdominal organs was via the splanchnic nerves. The greater splanchnic arises from the sixth, seventh, eighth, and ninth and sometimes the fifth and tenth dorsal roots. The lesser arises from the lower three thoracic roots. They lie close together on the lateral surface of the thoracic vertebrae and reach the abdomen, the former by passing between the diaphragmatic crura, the latter by piercing the diaphragm. In the abdomen they are found lying on the psoas muscle just lateral to the midline behind the peritoneum. The fibers from each side join to form the semi-lunar ganglion, the large sympathetic plexus surrounding the aorta at the region of the celiac axis. From this ganglion fibers pass to form minor ganglia which supply the mesentery, the greater and lesser omentum, the hilus of the kidney, the liver, and biliary system, and the great vessels. The organs of the

lower abdomen and pelvis receive a separate sensory nerve supply from the lumbar cord

Technic of Splanchnic Block—The method by which anesthesia of the upper abdomen may be induced by splanchnic block has been discussed by Fischer¹ Labat² Ehason and Ferguson³ and many others and will therefore be only briefly described. The posterior injection suggested by Kappis was used in all cases. With the patient lying on the side a needle about 10 cm long is introduced through a hypodermic wheal 7 cm

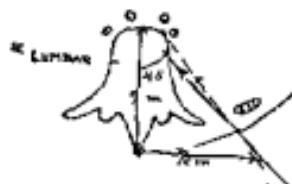

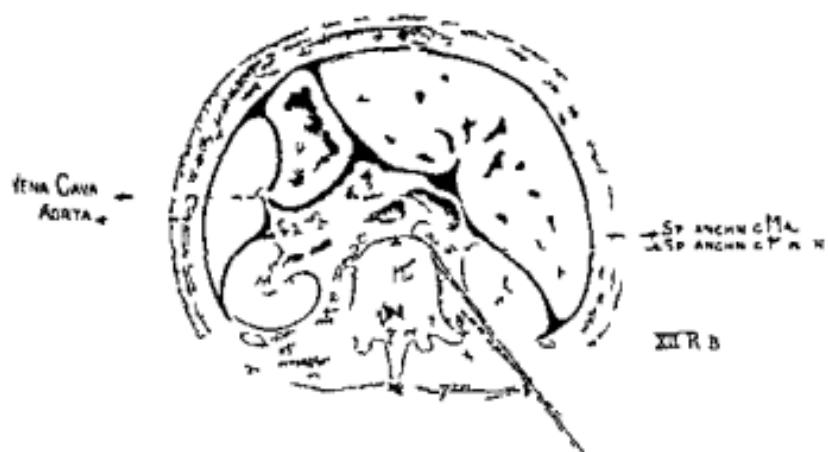

Fig. 606.—Posterior splanchnic anesthesia. Method of insertion of needle at first toward the body of the vertebra and then tangent to it into the retroperitoneal space

from the spinous processes and opposite the upper portion of the spine of the first lumbar vertebra. Anesthetizing with $\frac{1}{2}$ per cent novocaine solution the needle is advanced at an angle of 30 to 40 degrees with the sagittal plane for 6 to 8 cm until the lateral wall of the body of the first lumbar vertebra is reached. By withdrawing and changing the direction slightly forward the needle can be made to pass tangent to the vertebral body. It is then inserted 1 to 2 cm forward through the psoas muscle

until its tip lies in the retroperitoneal space. Novocaine solution must be injected as the needle is advanced because by this means movable tissues such as blood vessels are pushed out of the way and the peritoneum is pushed forward in front of the needle (Fig. 606). Fifty to 60 cc. of $\frac{1}{2}$ per cent novocaine containing adrenalin 10 minims to the ounce, are injected into the retroperitoneal area and the procedure is repeated on the other side. The patient is then draped and a block anesthesia of the upper abdominal wall is given, using $\frac{1}{2}$ per cent novocaine. The operation may be started as soon as the injection is completed and the anesthesia lasts from one to two hours.

TABLE 1

ANESTHESIA RESULTS IN 75 CASES OF SPLENCHNIC BLOCK

Types of operation	Total operations	Success- ful	Incom- plete	Incom- patible	Failure.
Gastric operations	22	10	10	2	0
Gastric operation and appendectomy	4	1	3	0	0
Exploratory laparotomy	10	8	1	0	1
Operations on gallbladder	22	17	1	1	3
Operation on gallbladder and appendectomy	6	2	1	1	2
Operation on bile ducts	11	6	0	1	4
	75	44	16	5	10

Technical Difficulties—As the needle is passed toward the retroperitoneal area, blood vessels are sometimes entered. It is important, therefore, that no novocaine be injected without withdrawing the plunger of the syringe. If blood appears in the syringe, the direction of the needle is altered slightly. As experience is gained in the method, a certain elastic resistance is noted when the needle meets a vessel and if this warning is heeded, the larger vessels can easily be avoided. We have never noted any untoward results from puncture of a blood vessel. During long operations the anesthesia of the abdominal wall may wear off, necessitating its renewal before closure of the abdomen. This is usually easily accomplished by the use of a small amount of novocaine solution. At times the anesthesia of intra-abdominal structures is incomplete, so that pain or

retching may occur when pulling downward on the stomach or in manipulations in the region of the common duct. These two areas involve the gastrohepatic omentum anesthesia of which may be completed by the injection of 10 to 15 cc of novocaine solution between its peritoneal layers. Occasionally the appendix may be removed without additional anesthesia but usually an injection is made into the meso appendix before appendectomy is performed.

TABLE 2
OPERATIONS PERFORMED UNDER SPLANCHNIC ANESTHESIA

	Number of operations	Deaths
Poster or gastrojejunostomy	10	
Poster or gastrojejunostomy and oversewing of ulcer	6	1
Excision of ulcer pyloroplasty	2	
Gastric resection poly a anastomosis	3	1
Wedge resection gastric ulcer	3	
Anterior gastrojejunostomy jejunojejunostomy	2	1
Gastrotomy	1	
Exploratory laparotomy	13	2
Cholecystectomy	11	
Cholecystostomy	10	1
Cholecystostomy + choledochostomy	3	1
Cholecystectomy choledochostomy	6	1
Choledochostomy	2	1
Choledochoduodenostomy	3	

In 60 cases 80 per cent of the series the operation was performed without the use of inhalation anesthesia although the anesthesia was completed by intra abdominal injection in about one fourth of these cases. In 15 20 per cent of the series the operation could not be finished without gas or gas ether anesthesia. The failure in 5 cases should have been avoided by a better selection of patients. Highly nervous individuals who are apprehensive about their operations generally do poorly with splanchnic anesthesia even though they experience no pain. In 3 patients general anesthesia was administered before the operation was begun. The failures in this group we have classed as incompatible. In 10 cases 13.3 per cent of this series the splanchnic injection failed to give anesthesia. In 6 of these cases there were technical errors which were known to be the

cause of the failure. Four cases were unsuccessful due to widespread peritoneal adhesions. All of these patients had been operated upon previously and a general anesthetic was given because complete anesthesia is difficult to obtain in these cases by splanchnic block.

The group of operations listed in Table 2 gives some idea as to the type of work which can be performed under splanchnic block. Thirty-seven of these patients were extremely poor operative risks, due to gastric malignancy, biliary tract disease, or ulcer complicated by pyloric obstruction. In the group, there were 9 postoperative deaths.

Case I.—Male, age seventy-seven years, with marked dehydration, loss of weight, and a large epigastric mass. Exploratory laparotomy and biopsy. Death on the seventh postoperative day of bronchopneumonia. Necropsy showed large hypernephroma of right adrenal, with extensive involvement of the liver.

Case II.—Male, age seventy-three years, with complete pyloric obstruction due to longstanding ulcer. Death (from pulmonary embolism) four days after posterior gastrojejunostomy.

Case III.—Male, age sixty-five years, emaciated, pyloric obstruction due to gastric carcinoma. Died twelve days after anterior gastrojejunostomy and jejunoojejunostomy following rupture of his wound.

Case IV.—Female, age seventy-four years, with pyloric obstruction due to gastric carcinoma. Died twenty-four days after resection of growth and Polva operation. Necropsy showed no intra-abdominal cause for death. Lungs were clear. Death probably due to cardiac degeneration.

Case V.—Female, age fifty-five years, with jaundice of one week's duration. Exploratory laparotomy showed carcinoma of the pancreas and extensive hepatic metastasis. Death on the fifth day after operation of cardiac failure.

Case VI.—Female, age forty years, with jaundice of five weeks' duration, temperature of 102 F., diagnosed acute biliary obstruction. Operation showed no cholelithiasis. Cholecystostomy. Bile removed at operation showed pure culture of hemolytic streptococcus. Death three days after operation. Necropsy diagnosis acute hepatitis.

Case VII.—Male, age sixty-five years, with jaundice of four weeks' duration, and chronic alcoholism. Cholecystostomy and choledochostomy.

with removal of gallstones Death on seventh postoperative day of hepatic insufficiency

Case VIII—Female age sixty-four years with jaundice of four weeks duration Choledochostomy performed with removal of common duct stone White bile in common duct Died on nineteenth day after operation of delayed liver shock

Case IX—Female age thirty-nine with jaundice of four weeks duration Cholecystectomy and choledochostomy white bile found Died on sixth postoperative day of secondary hemorrhage This patient is the only one of those which died where the anesthesia failed and ether was given

Complications—*Table Complications*—In about 73 per cent of the cases a fall in blood pressure occurs within ten to thirty minutes after splanchnic injection. The fall varies from 20 to 90 mm of Hg averaging between 40 and 60 mm. Because of this phenomenon sphygmomanometer readings are made at five-minute intervals by the anesthetist before and during the operation. The depression of blood pressure at first caused considerable anxiety but further experience showed that there need be no cause for worry. The patients were treated by lowering the head of the table and the hypodermic administration of caffeine sodiumbenzoate 3 grains adrenalin 5 minims or ephedrine sulphate 50 to 100 mg. In no case was it necessary to give an intravenous infusion while the patient was on the operating table. In nearly all cases the blood pressure had returned to the normal level by the time the operation was completed.

In comparing the blood pressure and pulse charts of these patients it was noted that even with the fall in blood pressure commonly found the pulse showed no increase in rate in at least 70 per cent of the cases and in about one half of these there was an actual fall in pulse rate (Fig. 607).

Postoperative Complications—There were 3 patients in the 10 who developed pulmonary complications 1 died of bronchopneumonia and another of pulmonary embolism (vide supra) and a third developed a mild bronchitis an incidence of 4 per cent.

ANESTHESIA AND BLOOD PRESSURE RECORD

Name Mr. Walter E.
Age 61 yrs.

Hospital University.

Dinner File No. 10431 Vol.

ANESTHESIA CHART



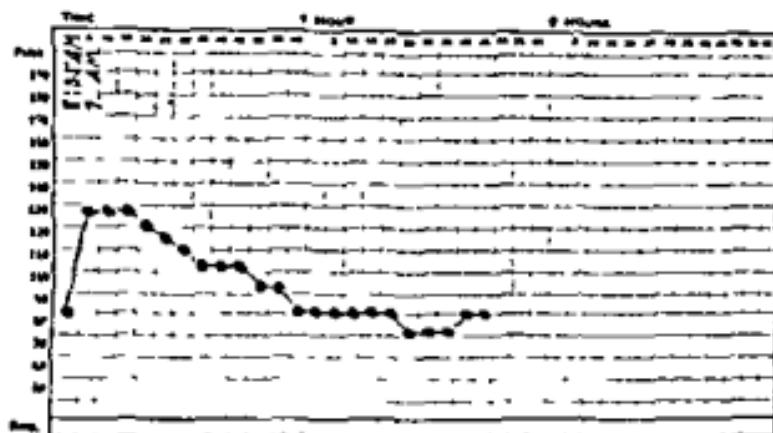

Posterior Cho-ro-enterostomy

Operation Onsetting of ulcer
Appendectomy, Date 2-4-27.
Operation Started 9 A.M. Operator Dr. Elliott
Operation Ended 10:40 A.M.

Anesthesia Posterior Splanchnic

Anesthetic Novocain gr. Method Anesthetic Dr. Ferguson
Time to Anesthesia 150 cc. Total Anest. and
Examination of chest (before) 0.2.

BLOOD PRESSURE CHART

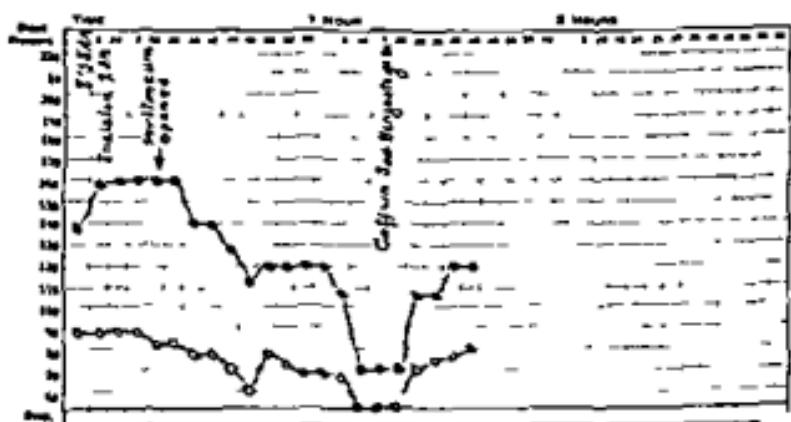

Fig. 607.—Pulse and blood pressure chart of case operated on under splanchnic block. Note fall of pulse, even with fall of blood pressure, and rise of blood pressure after caffein sodibenzoate injection.

Two jaundiced patients developed delayed hepatic insufficiency of which one died. Secondary hemorrhage was the cause of a fatality in another patient with biliary obstruction. Two

patients had a rupture of their wounds closed under local and splanchnic block.

Abdominal complications vomiting, distention, abdominal cramps, etc. occurred very infrequently and the convalescence was strikingly uneventful in most cases.

Advantages—Splanchnic block offers a method of anesthesia for use in upper abdominal surgery which produces a minimum of shock and a convalescence which is relatively free from complications. It is of especial value for operation upon patients who are regarded as poor surgical risks.

Disadvantages—Two posterior injections and an anterior abdominal block must be given a time consuming procedure for the surgeon and somewhat of a nervous strain for the patient. The anesthesia is not always complete and in 20 per cent of our cases inhalation anesthesia had to be given. It cannot be easily used in the highly nervous patient nor in the patient on whom a previous operation has been performed. Postoperative adhesions are not well anesthetized by splanchnic block. Associated with splanchnic injection there is a fall of blood pressure in about three fourths of the cases.

SPINAL ANESTHESIA

Introductory Comments—The commonly accepted field of usefulness for subarachnoid block or so called "spinal anesthesia" has been in operations on the lower abdomen or extremities. It may well be extended however, to the upper abdomen. Here it provides an incomparable relaxation of the abdominal wall providing an ease of exposure unobtainable with any other form of anesthesia. Added to this are the advantages of minimized shock in seriously ill patients and an immediate postoperative convalescence free from the nausea, retching and distention attendant upon an inhalation anesthesia. Such are the attractions spinal anesthesia offers to the surgeon for his difficult upper abdominal work. On the other hand its inherent shortcomings appear at first glance to restrict its usage in this field. There is a popular mistrust of high levels of anesthesia and the well recognized time limitation. Both of these may

ANESTHESIA AND BLOOD PRESSURE RECORD

Name Mr. Walter E.
Age 41 yrs.

Hospital University.

Index No. 10451 Vol.

ANESTHESIA CHART



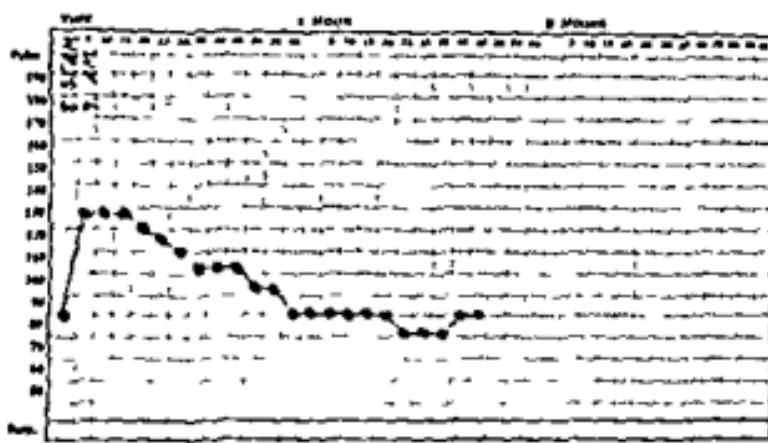

Posterior Gastrectomy

Operation: Decompression of Abdomen
Appendectomy.

Date 2-4-27.

Operator Dr. Elliston

Operation Started 9 A.M.

Operation Ended 10:40 A.M.

Aspirin posterior Splanchnic

Vandy. Reservoir 25.

Method

Anesthetist Dr. Ferguson

Time in Anesthesia

Apt. of Anesthetic 120 cc.

Final Apt. and

Examination of chest (before) O.K.

BLOOD PRESSURE CHART

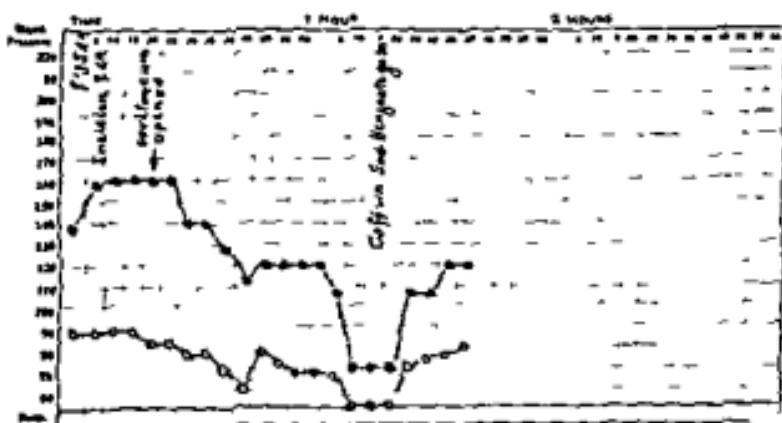

Fig. 607.—Pulse and blood pressure chart of case operated on under splanchnic block. Note fall of pulse, even with fall of blood pressure, and rise of blood pressure after caffein sodiobenzoate injection.

Two jaundiced patients developed delayed hepatic insufficiency of which one died. Secondary hemorrhage was the cause of a fatality in another patient with biliary obstruction. Two

tion of the dosage of anesthetic agent. For upper abdominal work 3 to 4 cc. of spinocaine (representing 300 to 400 mg of novocaine) or 200 mg of neocaine are required. There has been no noticeable difference in the results obtained with the two preparations and their choice has been one of individual preference.

Punctures are preferably made in the second or third lumbar interspace with the patient in the lateral decubitus position. Introduction of a needle above this level is fraught with danger of injury to the spinal cord. Occasionally in patients with hypertrophic spondylitis or spinal curvatures it may be impossible to perform lumbar puncture with the patient lying down. In such instances the use of a sitting posture makes the procedure easier but at the same time undoubtedly increases the risk of a respiratory catastrophe. Ephedrine (50 mg) is routinely given with the novocaine used to anesthetize the skin for lumbar puncture. For the puncture a needle of small gauge (No. 21) with a short bevel is best as it leaves the smallest opening in the membranes. It is of the utmost importance that the entire aperture at the end of the needle lies within the subarachnoid space as the injection is made. Otherwise part of the solution may be injected between or outside the membranes and poor results are inevitable. This point cannot be too strongly emphasized in connection with the induction of a satisfactory anesthesia of the upper abdomen. For pelvic work a careless injection may prove successful but the utmost pains must be taken to secure a perfect injection for the type of cases under consideration. The position of the needle is correct if the pressure of the cerebrospinal fluid itself or very slight suction upon the piston will permit aspiration of fluid into the syringe. At times only a slight advance or withdrawal of the needle or even its rotation *in situ* may serve to provide the desired flow. In cases of doubt as to the position of the needle a puncture at another level may be done. Immediately after injection the head of the table is tilted downward at an angle of about 20 degrees with the horizontal.

Anesthesia Results. Major upper abdominal surgery requires the maintenance of anesthesia to the sixth dorsal segment for from

largely be overcome by experience in the use of the method. A study of our cases shows that most of the failures were ours and not those of the method itself. We feel that the advantages far outweigh the disadvantages.

Our material for review consists of seventy-five consecutive operations through a supra-umbilical incision in which anesthesia of the entire peritoneal cavity was required. Explorations or other operations done through an incision in the abdominal wall below the umbilicus have been excluded. Although in many of these latter cases, anesthesia may have been sufficient for gastric or gallbladder work, we have not definite proof of it. The various types of procedures performed are classified in the table.

TABLE 3

Types of procedure

Operations on the stomach and duodenum	36
Operations on the gallbladder and ducts	23
Exploratory laparotomies, including lysis of adhesions	12
Splenectomy	1
Resection of transverse colon	1
Drainage of subhepatic abscess	1
Relief of huge strangulated incisional hernia	1
	75

Technic.—Five different surgeons have made the injections. There has been therefore a relatively large factor of inexperience and minor variations in technic. Two drug preparations have been used. Neocaine (Anglo-French Drug Company) and spinocaine (Pitkin-Metz). Neocaine is novocaine in crystalline form. The crystals are dissolved directly in spinal fluid which is then reinjected. The level of anesthesia is gauged by the amount of fluid used to dilute the dissolved drug and by the force used in the injection. Spinocaine is 10 per cent novocaine in an alcoholic aqueous solution together with minute amounts of ghadin and strychnia. It is of lower specific gravity than spinal fluid. Accordingly its level may theoretically at least be influenced by alterations in axis of the patient's body in addition to the control of the factors noted for neocaine. The duration of the anesthesia period in any case is largely a func-

full time required. In 9 of these 13 cases there was satisfactory anesthesia for an hour or more and augmentation was required only for closure. In most instances of this sort relaxation can not be secured by nitrous oxide. The diminished vital capacity incident to restricted thoracic expansion under spinal anesthesia prevents a proper saturation of alveolar air for full anesthesia. Ether must be resorted to.

In another group of partial successes we feel that the anesthesia itself fulfilled all reasonable expectations. The operation was unduly prolonged past an hour and a quarter by the deliberations of a slow or inexperienced operator. The responsibility for failure rests therefore on him rather than upon the method.

There is a final group of cases in which the result was marred by the patient's incompatibility. Pain impulses were satisfactorily blocked but other impulses were interpreted as painful. These patients complained of a sense of suffocation of oppression of impending death or became restless under the imposed restraint of their position. Gas analgesia was accordingly required to complete the operation. In an effort to eliminate this group of patients who are temperamentally unsuited to any type of conduction block anesthesia we now make it a rule to discuss the anesthesia problem with each patient prior to operation. In any case where there is an expressed preference for being put to sleep or any unusual apprehensions about the projected operation general anesthesia is promptly advised.

Mortality—There were five postoperative deaths in this group which included many extremely poor operative risks. None of the deaths could be attributed to the anesthetic either entirely or in part.

Case I—Cachectic debilitated woman of sixty years with carcinoma of gall bladder. Exploratory laparotomy. Death on tenth day from a pyloric obstruction inevitable from metastases.

Case II—Apparently robust male of fifty two years. Extensive non malignant gastric ulcer and chronic calculous cholecystitis. Wedge resection of stomach and cholecystectomy. Died on third day. Autopsy showed no cause of death which was apparently due to operative shock.

an hour to an hour and a half. The requirement of extent can be easily met by proper dilution and diffusion of even a small amount of drug. The time duration of anesthesia is then increased at will by augmenting the dosage. In so doing, however, we approach the danger zone. Only by experience does one gain the ability to gauge in a given case the degree of dilution and dosage of drug adequate for the operation under consideration and at the same time compatible with safety. Our inclination throughout this series of cases has been to be over-cautious. Often we have been forced on this account to resort to inhalation anesthesia to complete the closure. These cases should not be regarded as failures of the anesthesia. Furthermore, as experience increases they shall become more infrequent. Moreover, the toxic effect of the small amount of ether necessary for closure of the abdomen is not comparable to that in which ether is used throughout

An analysis of results shows that in 46 cases, or 64 per cent, spinal anesthesia was entirely satisfactory and no augmentation was required. The average time consumed for these operations was sixty-seven minutes. The actual duration of anesthesia was of course longer in every case. The longest operative procedure carried on under spinal alone was one hour and forty-five minutes.

The results are shown in Table 3

TABLE 4

Anesthesia results	
Entirely successful	46 (64 per cent)
Partially successful	22 (29 ")
Fault of anesthetic	13
Fault of operator	4
Fault of patient	5
Failure	<u>7 (9 per cent)</u>
	75

This tabulation requires further explanation. Partial successes are those cases in which anesthesia was high enough to permit of performance of a portion of the operation, but not prolonged enough to allow of its completion. The explanation was found in most instances in technical errors. Either too small a dosage was chosen or an adequate dosage was not injected in such a manner as to give the proper level of anesthesia for the

lieve these sensations so distressing to the patient and sometimes annoying to the operator

In 2 cases we have encountered severe respiratory difficulties. In the first case a cholecystectomy was done on a young apparently robust man. The blood pressure fell steadily throughout the operation although there was no hemorrhage. The operation was concluded in an hour at which time the blood pressure was 70/48 and the pulse was 90. Ten minutes later the patient having been left on the operating table there was a sudden collapse with cyanosis and cessation of respiration. The pulse was 60 and of fair quality although the blood pressure could not be obtained. Adrenalin was administered. Artificial respiration and intravenous saline were started. After ten minutes periodic breathing began later becoming normal in type. This type of collapse although obviously primarily respiratory in nature is extraordinary in that it occurred so long after the induction of the anesthesia. The second instance is more typical of the usual respiratory embarrassments reported. Anesthesia was induced with the patient in a sitting posture owing to difficulties with the lumbar puncture. There was instantaneous suspension of respiration. Artificial respiration and inhalations of carbon dioxide were given. After four minutes normal respirations returned and there was no further trouble. This appears as a clear cut case of permeation of the anesthetic drug into a high level of the spinal canal with resultant respiratory paralysis. It also illustrates the dangers of the sitting posture for injection.

(b) *Postoperative*—Headache is the only postoperative complication with which we have had experience. It occurred once in this group. Beginning on the day after operation it appeared whenever the head was elevated and was absent while the patient was flat. Medication had slight influence upon it but it disappeared spontaneously after four days. Urinary retention gauged by the need for catheterization has had about the same incidence as with a similar group of cases operated upon under general anesthesia. Our records do not give any accurate index of the exact amount of postoperative nausea, vomiting and distension experienced. We have a firm conviction however that

Case III.—Splenomegalic, age fifty years, probable Banti's disease, with associated hepatic cirrhosis. Splenectomy. Death followed massive hemorrhage into bowel on eighth day.

Case IV.—Feeble female of seventy years. Duodenal ulcer. Gastrojejunostomy. Death on fifth day from probable pulmonary embolism. (Clinical diagnosis.)

Case V.—Inoperable carcinoma of stomach in man of sixty-six years. Pyloric obstruction. Posterior gastrojejunostomy. Developed bilateral parotitis and suppuration in wound. Became suddenly hemiplegic and died on fifteenth day. Autopsy showed extensive metastases.

Complications.—(a) *Table*—There are two common occurrences during the course of the anesthesia. The operator may be alarmed by a fall in blood pressure of from 10 to 100 mm. The patient on his side may be annoyed by a sense of suffocation and nausea. These two phenomena may not occur coincidentally. The underlying physiologic mechanism of the fall in blood pressure is not understood. We are at present engaged in experimental studies which indicate that the usual explanation of a vasodilator effect from splanchnic nerve paralysis is inadequate. Contrary to the logical expectation there is no compensatory acceleration of the pulse rate coincident with the fall in blood pressure in 40 per cent of the cases. In our experience stimulants such as adrenalin, ephedrine, pitressin and vasopressin have slight influence on this blood pressure level once the fall has occurred. Intravenous infusion of saline or glucose can be depended upon to elevate the pressure, however, and we have felt called upon to use it on three occasions. At the present time we are not concerned about the level of the blood pressure provided the patient's condition remains otherwise satisfactory. There is always a return to a normal level as the anesthesia wears off.

The nausea and suffocation are doubtless due to the marked restriction in thoracic respiratory movements. Intercostal innervation being blocked, respiration is carried on largely by the diaphragm through the phrenic nerve which arises from the third to the fifth cervical segments. Inhalations of carbon dioxide, by increasing the amplitude of respiration, serve to re-

these patients pass through a far less uncomfortable immediate postoperative period than do those who have had inhalation anesthesia. Fluids may be given by mouth earlier because of the absence of postanesthesia nausea. There is less trauma to the viscera during operation because relaxation is so complete. Accordingly the postoperative gas pains and distention are greatly diminished. In our series there were only two instances of postoperative pulmonary complication—an acute bronchitis and a lobar atelectasis. Both recovered. This is an incidence of 2.7 per cent in a selected group of cases in which the ordinary incidence of pulmonary complication is known to be very high.

Advantages and Disadvantages—The incomparable relaxation of the abdominal wall provided by spinal makes it preeminent for operations upon perforated ulcers and for thorough explorations of the abdomen. There is no toxic effect on the organisms as a whole. There is a blocking of pain impulses during the operation fulfilling the requirements of Crile for the avoidance of shock. The calm of the postoperative period has been commented upon. These are considerable advantages over the old type of deep prolonged ether narcosis.

On the other hand there is the element of unreliability. This will become minimal as the experience of the anesthetizer increases. The brief duration of the anesthesia must also be considered as a disadvantage particularly since the failure of anesthesia generally calls for ether to permit of closure of the abdomen. Nevertheless the toxic effect of the small amount given for this purpose is only a fraction of that occurring when gas and ether are given from the outset. The traditional dread of a respiratory catastrophe still persists. We believe however that with the passage of time and the accumulation of more and more reports of safe spinal anesthesias this bugaboo will recede into the background. We do not employ spinal in the group of incompatible patients described above or in those who are orthopneic or whose systolic blood pressure is below 100. However we are firmly convinced that there is a great field for this type of anesthesia in upper abdominal surgery.

ANESTHESIA AND BLOOD PRESSURE RECORD

NAME: Mrs. D. L.
AGE: 33 yrs.

HOSPITAL: University of
Pennsylvania

INDEX FILE NO. 15263 Vol.

ANESTHESIA CHART



Operation Cholecystectomy and
Cholangiolithotomy

Date June 3 1929

Operator Dr. Elliston

Operation Started 10:20 A.M.

Operation Ended 11:30 A.M.

Anesthetic Spinalcain

Venosity

Method

Anesthetist

Time in Anesthesia

Ans. to Anesthesia 3 sec.

Total Ans. sec.

Examination of chart (before)
negative

BLOOD PRESSURE CHART

Fig 608.—Pulse and blood pressure curve from case operated under spinal anesthesia. Note fall in blood pressure accompanied by slowing of pulse. Also note the failure of stimulants to raise pressure and immediate response to intravenous infusion.

INDEX TO VOLUME 10

ABDOMEN acute surgical condition of coronary thrombosis simulating April 355
injury to with explosion of viscus April 265

Abdominal actinomycosis postoperative treatment Feb 17
aorta ruptured aneurysm left retrorenal hematoc 1231
hernia following pelvic Aug 874
intercostal neuralgia simulating intra abdominal catastroph 1329

operations upper portion rectal and spinal anesthesia Dec 1511
pregnancy after cesarean section for eclampsia Aug 733
wall anterior, congenital defects of Aug 805
fibrosarcoma of Aug 769

ABERRANT pancreas June 483
renal vessels as cause of kidney disease, Oct 983
early and advanced hydronephrosis due to April 383
summary of question April 383

ABSCESSES cortical, multiple of kidney associated with chronic glomerulonephritis and renal tuberculosis Feb 20
formation after appendectomy due to fecal stone, April 191
ischiorectal metastatic subhepatic abscess following Oct 1069
of brain right frontal lobe from osteomyelitis of frontal bone originating in left frontal sinus Aug 880
of liver subphrenic abscess and contrasting clinical features Oct 1049
of lung, Oct 1135
and empyema in child six weeks old June 451

ABSCESSES of lung left upper lobe tho racotomy and drainage in June 400
subhepatic metastatic subsequent to ischiorectal abscess Oct 1069
subphrenic Oct 967
+ contrasted with contrastive

ACALICHEMIA hepatitis Dec 1273

ADENOMATOUS goiter June 639
complicated by malignancy June 648
polyps of stomach Feb 23

AGANULOCYTOSIS April 404

ALEUKIA and differentiation April 421

BLOOD transfusions in April 423
differential diagnosis April 418
diphtheria and differentiation April 422
drainage of gallbladder in April 424
etiology April 418
experimental investigations April 419
general aspects April 418
history April 407
influenza and differentiation April 421
leukemias and, differentiation, April 421
pathology, April 407
prognosis April 418
proteolytic test of bone marrow in April 414
report of cases April 414
septicemias and differentiation April 421

SUMMARY AND CONCLUSIONS

We have reviewed a group of operations upon the upper abdomen, performed with the aid of splanchnic and spinal anesthesia, 75 cases of each. The advantages and disadvantages of the two methods have been discussed. They possess in common certain advantages over the inhalation group, chief among which are minimizing of the toxic effects and operative shock, together with a diminution in postoperative discomforts and complications. On the other hand, they involve a certain element of risk inherent to all anesthetic agents. There will always be a certain small proportion of cases in which anesthesia is not obtained. The period of anesthesia is strictly limited and there is an accompanying sharp fall in blood pressure which must be taken into consideration. Finally, these forms of anesthesia are not suitable for use in a considerable group of highly nervous apprehensive patients.

Spinal anesthesia presents a few distinct advantages over splanchnic. The latter requires a complicated, somewhat delicate technic of induction, involving three needle punctures which may be annoying to nervous patients. Spinal anesthesia is simple and almost painless. Splanchnic is unsuitable in cases with intraperitoneal adhesions. Spinal provides a degree of relaxation and faculty of exposure which is not paralleled by any other anesthesia.

This study has been presented with the hope that the experience we have gained therefrom may be of some benefit to others as it has to us in making easier and safer that difficult field of surgery, the upper abdomen.

BIBLIOGRAPHY

- 1 *Ann of Surg.*, 79, 444-453
- 2 *Ibid.*, 80, 161-186
- 3 *Surg. Clin. of N Amer.*, August, 1928, p. 856

ulcerous April 200	Dissimil operation modified for inguinal hernia June 511
subacute and hyperthyroidism Feb 149	Beevor's sign in circumscribed arachnoiditis 71
Arterial aneurysm multiple spontaneous Feb 77	three stage operation Feb 3
Arter osclerosis mercury injections in extremities in Feb 159	hernia Aug 869 879
Arter venous aneurysm of brain epilepsy due to Oct 1141	neck obstruction June 523
report of Cushing and Buley Oct 1148	Collings operation June 528
of Dandy Oct 1147	etiology June 524
fistula Aug 811	gonorrhea as cause June 524
between femoral artery and vein from gunshot wound Dec 1279	traumatic rupture of with complicating fractures Oct 995
Arteritis ulcerative complicating ulcerative colitis Aug 775	Block See Anesthesia
of joints Aug 823	Blood pressure effect of stimulation of cardiac depressor nerve on Feb 122
of knee Aug 831	of cervical sympathetic nerve on Feb 120
intra articular Aug 826	e.g. 19
subastragalar in fractures of os calcis Dec 1480	
Asciites mucous Feb 61	
Astragalus neck fracture of June 533	
Atelectasis obstructive June 628	
Auriculotemporal nerve avulsion of for persistent parotid fistulae Oct 1055	
Avitathinosis as cause of chronic sinusitis June 663	
Avulsion of auriculotemporal nerve for persistent parotid fistulae Oct 1055	
of alp complete skin grafting for Aug 719	
Wiliary artery aneurysm of with clutting of fingers and Dupuytren's contracture Aug 733	
	Bone carcinoma of metastatic pathologic fractures in Dec 1343
	chondroma of pathologic fractures due to Dec 1340
	cysts pathologic fractures due to Dec 1339
	endothelioma of pathologic fracture due to Dec 1348
	fragility due to chemical irritation in industry Dec 1374
	to general disease Dec 1361
	to hereditary disease Dec 1370
	to infections Dec 1351
	to local lesions Dec 1339
	giant cell sarcoma of pathologic fracture in June 510
	grafting for delayed union following osteotomy and use of Lane plate Feb 56
	key in open treatment of fractures Aug 946

of joints Aug 823
 of knee Aug 831
 intra articular Aug 826
 subastragalar in fractures of os calcis Dec 1480
 Asciites mucous Feb 61
 Astragalus neck fracture of June 533
 Atelectasis obstructive June 628
 Auriculotemporal nerve avulsion of for persistent parotid fistulae Oct 1055
 Avitathinosis as cause of chronic sinusitis June 663
 Avulsion of auriculotemporal nerve for persistent parotid fistulae Oct 1055
 of alp complete skin grafting for Aug 719
 Wiliary artery aneurysm of with clutting of fingers and Dupuytren's contracture Aug 733

Bone carcinoma of metastatic pathologic fractures in Dec 1343
 chondroma of pathologic fractures due to Dec 1340
 cysts pathologic fractures due to Dec 1339
 endothelioma of pathologic fracture due to Dec 1348
 fragility due to chemical irritation in industry Dec 1374
 to general disease Dec 1361
 to hereditary disease Dec 1370
 to infections Dec 1351
 to local lesions Dec 1339
 giant cell sarcoma of pathologic fracture in June 510
 grafting for delayed union following osteotomy and use of Lane plate Feb 56
 key in open treatment of fractures Aug 946

Agranulocytosis, symptomatology, *April*, 407
 treatment, medical and surgical, *April*, 422
 typhoid fever and, differentiation, *April*, 421
 Vincent's angina and, differentiation, *April*, 422
 Air embolism, cerebral, during intrapleural operations, *Dec*, 1266
 coronary, during intrapleural operation, *Dec*, 1265
 Alharran's glands, *June*, 524
 Alcohol injections in prolapse of rectum, *Dec*, 1497
 Aleukia, agranulocytosis and, differentiation, *April*, 421
 Alexander's operation in pulmonary tuberculosis, *June*, 500
 Alkaline treatment of duodenal fistula, *April*, 261
 Allergy as cause of chronic sinusitis, *June*, 663
 Alveolar carcinoma of kidney, *Oct*, 1151
 Amniotic hernia, *Aug*, 805
 Amputation of breast, radical, in carcinoma, *April*, 204
 Anal fistula, *Dec*, 1501
 prolapse, *Dec*, 1496
 sphincterismus chronic, as cause of constipation, *Dec*, 1319
 Anastomosis, intestinal, Kerr's, *Dec*, 1399-1401
 Anchored tube method of repairing hepatic duct, *April*, 337
 Anemia, pepticus, primary, splenectomy in, *Dec*, 1377
 secondary, associated with carcinoma of small intestine, *Feb*, 26
 splenic, splenectomy in, effects and results, *June*, 435
 with yellowish-brown nodules in spleen, splenectomy in *June*, 437
 von Jaksch's splenectomy in, effects and results, *June*, 436
 Anesthesia, *Aug*, 943
 ethylene and oxygen *Oct*, 2032
 induction, sodium amytal as *Oct*, 971
 spinal, *Aug*, 943, *Dec*, 1511, 1519
 ephedrine contra indicated in, *June*, 674
 for upper abdominal operations, *Dec*, 1511, 1519
 for vaginal hysterectomy, *June*, 585
 in pulmonary surgery, *June*, 496
 Anesthesia spinal, Labat technic, essential elements of, *June*, 680
 methods of inducing, *June*, 678
 trend of, *June*, 671
 Trendelenburg position for, *June*, 673
 splanchnic, for upper abdominal operations, *Dec*, 1511, 1512
 subarachnoid, *June*, 671, *Dec*, 1519
 Anesthetic for thyroidectomy, *Oct*, 1081
 Aneurysm, arterial, multiple spontaneous, *Feb*, 77
 arteriovenous, of brain, epilepsy due to, *Oct*, 1141
 report of Cushing and Bailey, *Oct*, 1148
 of Dandy, *Oct*, 1147
 of abdominal aorta, ruptured, with left retrorenal hematoma, *Oct*, 1231
 of axillary artery with clubbing of fingers and Dupuytren's contracture, *Aug*, 733
 of brachial artery, reconstructive endo-aneurysmorrhaphy for, *Aug*, 757
 of buttock, *Aug*, 763
 of sciatic artery simulating sarcoma of buttock, *Aug*, 765
 subclavian, *Oct*, 973
 Angina agranulocytotica, *April*, 407
 monocytic, agranulocytosis and, differentiation, *April*, 422
 Vincent's, agranulocytosis and, differentiation, *April*, 422
 Ankle, malleoli of, irreducible fracture, treated by open reduction and beef-bone screws, *Feb*, 54
 tuberculosis of, arthrodesis in, *Aug*, 827
 Annular pancreas, *June*, 484
 Anterior crucial ligament of knee joint, Hey Groves' reconstruction, *June*, 577
 Aorta abdominal, ruptured aneurysm of, with left retrorenal hematoma, *Oct*, 1231
 Appendectomy, abscess formation after due to fecal stone, *April*, 191
 hernia following, *Aug*, 872
 Appendicitis, *April*, 191
 chronic, and salpingitis with necrosis of ileum, *April*, 333
 as probable cause of gastrointestinal hemorrhage *Feb*, 10
 diagnosis of, *June*, 467
 fulminating, in children, symptoms, *April*, 359

Carcinoma of rectum Lockhart Mummery operation Dec, 1247
 lymphatics of rectum and Dec 1240
 Mayo's operation Dec 1247
 Miles operation Dec, 1245
 radium treatment Dec 1247
 + a tumor in Dec 1240

Cervical spine fractures of method of application of plaster cast in April 329
 treatment June 594
 sympathetic nerve function of in circulation Feb 121
 Cervix double with septate vagina

C

Edgette's disease and differentiation April 399
 pathologic fractures in 569 Dec 1243
 Cardiac dilatation of in false l of diaphragm Aug, 909
 Cardiac depressor nerve function of in circulation, Feb 122
 resuscitation Feb 115
 Cardiospasm Aug 897
 with esophageal sacculation and diverticulum Aug, 901
 Cardiovascular reflexes Feb 115
 Carpal scaphoid Kienboch's disease of pathologic fracture in Dec 1359
 Cast plaster method of application in fracture of cervical vertebra April 329
 Cauda equina bullet wounds of Aug 939
 tumors of April 251
 Cecostomy for recurring carcinoma of descending colon followed by Miles operation and enterostomy Aug, 709
 Cecum carcinoma of with enlarged and adherent lymph nodes Dec 1397
 with longstanding intussusception Dec 1402
 Cerebellopontile angle tumors of

cholecystectomy cessation of biliary function of liver from chronic obstructive jaundice following Dec 1273
 closure of wound with button sutures April 178 179
 in gallstone disease April 175
 removal of gauze drain after shock following Aug 933
 S shaped incision in April 176
 versus cholecystostomy Aug 885
 Cholecystitis acute nonhemorrhagic pancreatitis complicating Oct 1038
 chronic with cholelithiasis as probable cause of gastro intestinal hemorrhage Feb 10
 with unusual gallbladder Oct 1003
 Cholecystostomy for gallstones associated with jaundice Aug 886
 versus cholecystectomy Aug 885
 Cholelithiasis acute nonhemorrhagic pancreatitis complicating Oct 1033
 with unusual gallbladder Oct 1005
 Chondroma of bone pathologic fractures due to Dec 1340

Cervical cord meningioma of April 229
 neurofibroma of, April 233
 fistula lateral paraffin injection as aid to excision April 351

hemorrhoids Dec 1495
 Clostridium fallax causing gangrene after fracture Oct 979
 Closure Pouchet of colostomy April 259

Bone tumor syndrome in mastectomy, 1232

m.

get's disease and, different
April, 399, 404

Paget's disease of, April, 399

pathologic fracture due
Dec, 1356

osteogenic sarcoma in,
831

sarcoma of, pathologic fractures in, | April, 410, 122

Dec, 1344

arteriovenous aneurysm of, epilepsy
due to, Oct, 1141

report of Cushing and Basley,
Oct, 1148

of Dandy, Oct, 1147

dermoid cyst of, Oct, 1180

endothelioma of, Oct, 1171

gumma of, with Jacksonian con-
vulsions of right arm, June, 621

tumors of, Oct, 1171

encephalography in, Dec., 1461

in posterior fossa, transtentorial
approach, Dec, 1427

ventriculography in, Dec., 1461

Breast, carcinoma of, April, 203

radical amputation in, April,
204

massive hyperplasia of, with Kruk-
enberg tumor, Dec, 1271

radical amputation of, in carcinoma
April, 203

Breathing paradoxical in intrapleural
operations, Dec, 1268

Bronchial fistula closure of, Oct 1011

Lebsche's method Oct 1024

Bronchiectasis, iodized oil in treat-
ment Aug, 843

Bronchobiliary fistula from trauma
Oct, 1109

Bronchus, nonopaque foreign bodies
in, June 625

peanut in, June 626

Brown Sequard syndrome April 251

carcinosarcoma, 1222

endotherapy for, Aug, 928

results from x-rays, radium, and
endotherapy compared, Aug,
925

of bone, metastatic, pathologic
fractures in, June, 569 Dec, 1443

of breast, April, 203

post-operative x-ray treatment,
April 191

radical amputation in April, 204

of cecum with enlarged and ad-
herent lymph nodes, Dec., 1397

with longstanding intussuscep-
tion, Dec, 1402

of cervix uteri radium in, immedi-
ate response, Feb, 131

of colon Dec, 1389 1394

Mikulicz operation for, Dec, 1301

of descending colon recurring ce-
costomy, Mikulicz operation and
enterotomy for, Aug 709

of kidney, alveolar, atypical, Oct,
1151

fever as symptom Oct, 1155

following nephrectomy, Oct, 1156

large with few symptoms, Oct,
1160

of rectum Dec, 1235 1391 1392

colostomy in, Dec, 1239

constipation and diarrhea in,
Dec, 1236

Jones operation, Dec, 1246

Kraatz's operation, Dec, 1242

Diarrhea in carcinoma of rectum
Dec 1236

Dathermy surgical for keloid of
neck Feb 95

Digestive tract in agranulocytosis
April 407

Duodenal ulcer treatment of where
medical treatment has failed Aug
799

Duodenum fourth portion open
safety pin in Dec 1289

... perforation of Feb 147
... " " aneurysm

1101
ab
33

art

ra

old traumatic Feb 44
of peroneal tendons Kelly's opera-
tion for Dec 1482

Diverticulosis of esophagus Dec 1249
etiology Dec 1258

pleural operations Dec 1266
coronary during intrapleural op-
eration Dec 1265

Emphysema obstructive June 628
traumatic Oct 965

... ad 1 mo abscess in child
451

ple stage op
13

> indications
1461 1462

> pathology
1463

fractures due to Dec 1340
... articular
13

of

gic

gic

ag

5

ar

ing

for

na

inc

pe

po

py

treatment of medical vs surgical Aug 797

... indicated in spinal

Epigastric hernia Aug 869 880

Clubbing of fingers in aneurysm of axillary artery, Aug., 741
 Colitis, ulcerative, ulcerative arteritis complicating, April, 325
 Collings' electrotome, June, 527

Cortical tumor-gumma with Jacksonian convulsions in right arm, June, 621
 Courvoisier's law, Oct., 1003
 Crucial ligament, anterior, of knee

Colostomy in carcinoma of rectum, Dec., 1239
 Fauchet closure, April, 259
 Common duct, reconstruction of, Aug., 929
 Compression fractures of spinal cord, Aug., 781
 of spine, June, 595
 treatment, June, 600
 Congenital defects of anterior abdominal wall, Aug., 805
 dislocation of hip, bilateral, Feb., 52
 reconstruction shelf operation for, Feb., 40
 Pyloric stenosis, April, 183

Oct., 1183
 of brain, Oct., 1180
 of ovary, complications of, Feb., 151
 with twisted pedicle, Feb., 152
 with vaginal fistula, Feb., 151
 enterogenous, of ileum causing obstruction in infant, Aug., 513
 of urachus, infected, April, 309
 recurring, of mouth floor, Feb., 94
 sebaceous, hematoma mistaken for, Feb., 127

DICROSTISITIS, argyrol instillation for, pigmentation of skin after, Feb., 118-

nous aneurysm of
 graphy and ven-

eurysm of axillary artery, Aug., 741
 Volkmann's ischemia, Feb., 49
 Conus medullaris, tumors of, April, 251
 Convulsions, Jacksonian of right arm caused by cortical tumor gumma, June, 621
 Cord, spinal See *Spinal cord*

conium, extradural, of left parietal region, Oct., 1183
 of brain, Oct., 1180
 of ovary, bilateral pregnancy following enucleation of, June, 471
 complications, Feb., 151
 with twisted pedicle, Feb., 152
 with vaginal fistula, Feb., 151

Fistula rectovaginal and vesico vaginal operation for on same patient June 689
 suprapubic suprapubic transvesical operation for, June, 683
 vaginal in dermoid cysts of ovary Feb 151
 rectosigmoidal Feb, 7
 vaginal and rectovaginal operation for on same patient June 689
 Foot trench gas bacillus infection following Aug 793
 Forceps splice June 626
 Forearm periosteal sarcoma of compared with lymphangioma of fore arm Aug 771
 Foreign bodies nonopaque in bronchus June 625
 Fossa posterior tumors of trans tentorial approach in Dec 1427 1433 1438
 Fractures compression of spinal cord Aug 781
 followed by gangrene caused by Clostridium fallax Oct 979
 of femur compound with fracture of patella and skull June 555
 of greater tuberosity of humerus with anterior subglenoid dislocation on June 549
 of hip intracapsular Feb 33
 of humerus supracondylar operative repair April 378
 of malleoli of ankle irreducible treated by open reduction and beef bone screws Feb 54
 of mandible Dec 1411
 arch wire fixation in Dec 1414
 circumferential wiring in Dec 1421
 edentulous or almost edentulous Dec 1421
 eyelet wire fixation in Dec 1412
 III molar or premolar region with long edentulous posterior fragment Dec 1417 with teeth in posterior fragment but no opposing teeth in upper jaw Dec 1421
 symphysis with loss of incisor teeth Dec 1424 through neck of condyle Dec 1416 with edentulous upper jaw Dec 1423
 of neck of astragalus June 553
 of os calcis Dec 1477 1478

Fractures of os calcis Harding's closed reduction Dec 1483
 recent cases treatment Dec 1483
 subastragaloïd arthrodesis in Dec 1480
 of second cervical vertebra method of application of plaster cast in April 329
 of spine June 595 Oct 1187
 case reports June 604
 diagnosis June 595
 disability factor in June 604
 gait in June 596
 mechanical support in June 602
 mechanism of June 595
 operative treatment June 603
 physiotherapy in June 607
 treatment June 598
 of tarsal scaphoid Dec 1477 1485
 open treatment Aug 945
 use of bone key in Aug 945
 pathologic June 565 Dec 1335
 conditions predisposing to June 565
 due to bone cysts Dec 1339
 to bone tumor June 570
 to chemical irritation in industry Dec 1374
 to chondroma or enchondroma Dec 1340
 to chronic osteomyelitis of tibia June 559
 to diabetes Dec 1360
 to endothelioma Dec 1348
 to fragilitas ossium June 565
 to Gaucher's splenomegaly Dec 1373
 to general disease Dec 1361
 to hem plegia Dec 1364
 to hyperparathyroidism Dec 1369
 to infantile paralysis Dec 1365
 to infection Dec 1351
 of epiphyseal areas Dec 1359
 to local lesions Dec 1333
 pressure on bone Dec 1360
 to Malta fever June 569
 to metastatic carcinoma Dec 1343
 hypernephroma Dec 1347
 thyroid tumor Dec 1348
 to multiple myeloma Dec 1349
 to nervous diseases June 568
 Dec 1361
 to osteitis fibrosa cystica Dec 1341

Epiglottic reflex, disturbance of, by thyroidectomy, Oct., 1034
 Epilepsy as symptom of intracranial lesion, Oct., 1149
 due to arteriovenous aneurysm of brain, Oct., 1141
 Epiphyseal infection, bone fragility due to, Dec., 1359
 Epiphysis, slipping, of head of left femur, Feb., 38
 Epiphysitis of tarsal scaphoid, pathologic fracture in, Dec., 1359
 of tibial tubercle, pathologic fracture in, Dec., 1359
 Epithelioma, Aug., 913
 of face, recurring, Feb., 105
 Epulis, inflammatory, Feb., 107
 Esophageal sacculation, cardiospasm with, Aug., 901
 Esophagoscopic assistance in one-stage operation for diverticulosis of esophagus, Dec., 1249, 1261
 Esophagus, dilatation of, in false hernia of diaphragm, Aug., 909
 ... etc., 1239
 diverticulum of, Aug., 905
 Ether anesthesia, Aug., 943
 Ethmoiditis in chronic sinusitis, June, 665
 Ethylene and oxygen anesthesia, Oct., 1032
 Excision, postoperative, June, 543
 Exophthalmic goiter, June, 645
 Extrophy of bladder, ureteral transplantation for, Feb., 1
 three-stage operation Feb., 3
 Extradural dermoid cyst of left parietal region, 1219
 sarcoma of spine, 1219
 Extremities, stud mercury, Feb., 1219
 Eyelet wire ligat mandible, Dec., 1412
 FACT, pigmentation of from instillation of argyrol in conjunctival sac, Dec., 1287
 pigmented mole of, Feb., 103
 multiple, papillary Feb., 101
 recurring epithelioma of, Feb., 105
 False diaphragmatic hernia with dilation of cardia and esophagus Aug., 909
 ... etc., 1239
 Fibroids of uterus, radium for temporary hemostasis in, Aug., 725
 Fibro-osteochondroma of mandible, Feb., 109
 Fibrosarcoma of abdominal wall, Aug., 769
 of chest wall, April., 213
 of hypopharynx, Feb., 98
 Fibrous bolus causing acute obstruction of jejunum, Oct., 1099
 Fingers, clubbing of, in aneurysm of axillary artery, Aug., 741
 ... etc., 1219
 bronchial closure of, Oct., 1011
 Lehsche's method, Oct., 1024
 bronchobiliary, from trauma, Oct., 1109
 duodenal, alkaline treatment, April., 261
 in ano, Dec., 1501
 lateral cervical, paraffin injection as aid to excision, April., 351
 parotid, persistent, treatment by avulsion of anterolateral temporal nerve, Oct., 1055

Fistula rectovaginal and vesico vaginal operation for on same patient June 689
 suprapubic suprapubic transvesical operation for June 683
 vaginal in dermoid cysts of ovary Feb 151
 vesicosigmoidal Feb 7
 vaginal and rectovaginal operation for on same patient June 689
 Foot trench gas bacillus infection following Aug 793
 Forceps space June 626
 Forearm periosteal sarcoma of compared with lymphangioma of fore arm Aug 771
 Foreign bodies nonopaque in bron chus June 625
 Fossa posterior tumors of trans tentorial approach in Dec 1427 1433 1438
 Fractures compression of spinal cord Aug 781
 followed by gangrene caused by Clostridium fallax Oct 979
 of femur compound with fracture of patella and skull June 555
 of greater tuberosity of humerus with anterior subglenoid dislocation June 549
 of hip intracapsular Feb 33
 of humerus supracondylar, operative repair April 378
 of malleoli of ankle irreducible treated by open reduction and beef bone screws Feb 54
 of mandible Dec 1411
 arch wire fixation in Dec 1414
 circumferential wiring in Dec 1421
 edentulous or almost edentulous Dec 1421
 cyclet wire fixation in Dec 1412
 in molar or premolar region with long edentulous posterior fragment Dec 1417
 with teeth in posterior fragment but no opposing teeth in upper jaw Dec 1421
 synostosis with loss of incisor teeth Dec 1424
 through neck of condyle Dec 1416
 with edentulous upper jaw Dec 1423
 of neck of astragalus June 553
 of os calcis Dec 1477 1478

Fractures of os calcis Harding's closed reduction Dec 1483
 recent cases treatment Dec 1483
 subastragaloïd arthrodesis in Dec 1480
 of second cervical vertebra method of application of plaster cast in April 329
 of spine June 595 Oct 1187
 case reports June 604
 diagnosis June 595
 disability factor in June 604
 gait in June 596
 mechanical support in June 607
 mechanism of June 595
 operative treatment June 603
 physiotherapy in June 602
 treatment June 598
 of tarsal scaphoid Dec 1477 1483
 open treatment Aug 945
 use of bone key in Aug 945
 pathologic June 565 Dec 1335
 conditions predisposing to June 565
 due to bone cysts Dec 1339
 to bone tumor June 570
 to chemical irritation in industry Dec 1374
 to chondroma or enchondroma Dec 1340
 to chronic osteomyelitis of tibia June 559
 to diabetes Dec 1360
 to endothelioma Dec 1348
 to fragilitas ossium June 565
 to Gaucher's splenomegaly Dec 1373
 to general disease Dec 1361
 to hemiplegia Dec 1364
 to hyperparathyroidism Dec 1369
 to infantile paralysis Dec 1365
 to infection Dec 1351
 of epiphyseal areas Dec 1359
 to local lesions Dec 1339
 pressure on bone Dec 1360
 to Malta fever June 569
 to metastatic carcinoma Dec 1343
 hypernephroma Dec 1347
 thyroid tumor Dec 1348
 to multiple myeloma Dec 1349
 to nervous diseases June 568 Dec 1361
 to osteitis fibrosa cystica Dec 1341

Fracture

to osteoporosis of disuse, *Dec.*, 1365
 to osteosclerosis generalisata, *Dec.*, 1373
 to Paget's disease, *June*, 567, *Dec.*, 1356
 to rickets, *Dec.*, 1368
 to sarcoma of bone, *Dec.*, 1344
 to scorbutus, *Dec.*, 1369
 to secondary skeletal carcinomatosis, *June*, 569
 to spina bifida, *Dec.*, 1364
 to syphilis, *June*, 568, *Dec.*, 1352
 to syringomyelia, *June*, 565, *Dec.*, 1363
 to tabes dorsalis and paresis, *June*, 568, *Dec.*, 1362
 to tuberculous osteomyelitis, *Dec.*, 1353
 etiology, *Dec.*, 1336
 incidence of bone involvement, *Dec.*, 1336
 union in, analysis, *Dec.*, 1374
 Pott's, fractures of both malleoli distinguished from *Feb.*, 56
 traumatic rupture of urinary bladder with, *Oct.*, 995
 Fragilitas ossium, pathologic fractures in, *June*, 565 *Dec.*, 1335
 to infections, *Dec.*, 1351
 to local lesions, *Dec.*, 1339
 Frazier and Gardner technic of ventriculography, *Dec.*, 1463
 Friedmann's theory of etiology of agranulocytosis, *April*, 419
 Front syndrome, *April*, 251
 Frontal bone, osteomyelitis of brain abscess from, *Aug.*, 889
 lobe abscess of brain, *Aug.*, 889
 sinusitis, hyperplastic, complication in, effects, *Feb.*, 524
 Frostbite, gas bacillus infection following, *Aug.*, 789
 Fusion of tuberculous joints, *Aug.*, 823
 surgery, S-shaped incision in, *April*, 176
 unusual, *Oct.*, 1003
 Gallstone disease, *April*, 175
 Gallstones associated with jaundice, cholecystostomy for, *Aug.*, 886
 Gangrene, gas, *Aug.*, 789
 following fracture, Clostridium fallax as cause, *Oct.*, 979
 Gardner and Frazier technic of ventriculography, *Dec.*, 1463
 Gas bacillus infection, *Aug.*, 789
 organisms causing, *Aug.*, 792
 rôle of woolens in, *Aug.*, 793
 treatment, *Aug.*, 795
 gangrene, Clostridium fallax as cause, following fracture, *Oct.*, 979
 Gastric ulcer, excision of, combined with posterior gastro-enterostomy, *Feb.*, 14
 hour-glass stomach in, *Oct.*, 1165
 Gastro-enterostomy, posterior, combined with excision of gastric ulcer, *Feb.*, 14
 for duodenal ulcer, *Aug.*, 802
 Gastro-intestinal hemorrhage, chronic appendicitis as probable cause, *Feb.*, 10
 chronic cholecystitis with cholelithiasis as probable cause, *Feb.*, 10
 tumors of, unusual, *Feb.*, 23
 splenomegaly, pathologic picture in, *Dec.*, 1373
 ectomy in, effects and results, *June*, 435
 Gauze drain, removal after cholecystectomy, shock following, *Aug.*, 933
 Genital organs in agranulocytosis, *April*, 413
 Giant-cell sarcoma of bone, pathologic fractures in, *June*, 570
 Glands, Albaran's, *June*, 524
 Homes', *June*, 524
 subcervical, *June*, 524
 suprarenal, *June*, 524
 Gluteal region left, osteochondroma of, *Oct.*, 1223
 Goiter adenomatous, *June*, 639

Goiter adenomatous complicated by malignancy, June 618
 exophthalmic June 645
 ingrowing April 314
 intrathoracic April 313 June 643 Aug 635
 classification April 313
 masked total April 314
 partial April 313
 malignant Oct 1201
 operation for technic Oct, 1081
 substernal Aug 700
 toxic with mental symptoms June 644
 with hyperthyroidism preoperative study and preparation April 267
 thyroidectomy for analysis of 100 consecutive cases April 314

Hemorrhage gastro intestinal chronic cholecystitis with cholelithiasis as probable cause Feb 10
 in duodenal ulcer management, Aug, 799
 in thyroidectomy Oct 1082
 spontaneous from nonmalignant faucial tonsil Feb 85

Hemorrhoids Dec 1489
 clamp and cautery method for, Dec 1495
 ligation and excision method for Dec 1492
 Whittlehead's operation for Dec 1495

Hemostasis by radium in large uterine fibroid Aug 125

Hendon's open treatment of fractures Aug 945

Dec 1462
 Graves disease June 645
 Gravitz tumor metastatic pathologic fractures due to Dec 1347
 Gridiron lung Oct 1024
 Gunna of brain with Jacksonian convulsions of right arm June 621
 of liver June 541
 disclosed by laparotomy June 620
 Transgender pseudohermaphroditism Dec 1325

Hand hyperextension of from burn plastics in Dec 1285
 Harrington's closed reduction in fractures of os calcis Dec 1483
 Heart in agranulocytosis April 412
 resuscitation of Feb 115
 Hematoma retrorenal ruptured aneurysm of abdominal aorta with Oct 1231
 Femur legia pathologic fracture in Dec 1364
 Hemorrhage cerebral in intracranial arteriovenous aneurysm Oct 1148
 gastro-intestinal chronic appendicitis as probable cause Feb 10

diaphragmatic false with dilatation of cardia and esophagus Aug 905
 epigastric Aug 869 880
 femoral Aug 869 879
 of bladder Aug 877
 following appendectomy Aug, 872
 inguinal June 509
 direct June 519
 in infant Aug 869 870
 indirect June 511
 modified Bassini operation June 511
 into umbilical cord Aug 808
 postoperative Aug 870 872 874
 strangulated due to ruptured appendix April 375
 Hes Groves reconstruction of anterior cruciate ligament June 577
 Hip dislocation of congenital bilateral Feb 52
 reconstruction shelf operation for Feb 40
 old traumatic Feb 44
 fracture of intracapsular Feb 33
 tuberculosis of arthrodesis in Aug 834
 complicated by pulmonary tuberculosis treated by osteotomy and arthrodesis, Feb 58
 Homans glands June 524

Fractures, pathologic, due to osteogenesis imperfecta, *June*, 565, *Dec.*, 1370
 to osteomalacia, *Dec.*, 1366
 to osteomyelitis, *June*, 569, *Dec.*, 1351
 to osteoporosis of disease, *Dec.*, 1365
 to osteosclerosis generalisata, *Dec.*, 1366
 to spina bifida, *Dec.*, 1364
 to syphilis, *June*, 568, *Dec.*, 1352
 to syringomyelia, *June*, 565, *Dec.*, 1363
 to tabes dorsalis and paresis, *June*, 568, *Dec.*, 1362
 to tuberculous osteomyelitis, *Dec.*, 1353
 etiology, *Dec.*, 1336
 incidence of bone involvement, *Dec.*, 1336
 union in, analysis, *Dec.*, 1374
 Pott's fractures of both malleoli distinguished from, *Feb.*, 56
 traumatic rupture of urinary bladder with, *Oct.*, 995

Fragilitas ossium, pathologic fractures in, *June*, 565, *Dec.* 1335

Fragility of bone due to chemical irritation in industry, *Dec.*, 1374
 to general disease, *Dec.*, 1361
 to hereditary disease, *Dec.*, 1370
 to infections, *Dec.*, 1351

gastroenterostomy, posterior, combined with excision of gastric ulcer, *Feb.*, 14
 hour-glass stomach in, *Oct.*, 1165

Gastric ulcer, excision of, combined with posterior gastro-enterostomy, *Feb.*, 14
 for duodenal ulcer, *Aug.*, 802

Gastro-intestinal hemorrhage, chronic appendicitis as probable cause, *Feb.*, 10
 chronic cholecystitis with cholelithiasis as probable cause, *Feb.*, 10
 tract, tumors of, unusual, *Feb.*, 23

Gaucher's splenomegaly, pathologic fracture in, *Dec.*, 1373
 splenectomy in, effects and results, *June*, 435

traeze drain, removal after cholecystectomy, *Aug.*, 933

patho-

820
 sinusitis, hyperplastic
 phication in, effects
 Frostbite, gas bacillus
 lowing, *Aug.*, 789
 Fusion of tuberculous joints, *Aug.*, 823

fibrosarcoma, *Aug.*, 110

gas bacillus, *Aug.*, 789

Gaster, adenomatous, *June*, 639

Goiter adenomatous complicated by
malignancy June 648
exophthalmic June 645
ingrowing April 314
intrathoracic April 313 June
643 Aug 695
classification April 313
masked total April 314
partial April 313
malgnant Oct 1201
operation for technic Oct 1081
substernal Aug 700
toxic with mental symptoms June
644
with hyperthyroidism preopera-
tive study and preparation
April 267
thyroidectomy for analysis of
100 consecutive cases April
267

Gonorrhea bladder neck obstruction

Hemorrhage gastro intestinal chronic
cholecystitis with cholelithiasis as
probable cause Feb 10
in duodenal ulcer management
Aug 799
in thyroidectomy Oct 1082
spontaneous from normal gnant
faucial tonsil Feb 85

Hemorrhoids Dec 1489
clamp and cautery method for
Dec 1495
ligation and excision method for
Dec 1492
Wh tehead's operation for Dec
1495

Hemostasis by radium in large uter-
ine fibroid Aug 725

Hendon's open treatment of fractures
Aug 945
venoclysis apparatus Aug 958

Hepatic duct McArthur's anchored

Dec 1462

Cravat disease June 645

Crawitz tumor metastatic pathologic
fractures due to Dec 1347

Grid iron lung Oct 1024

Cumma of brain with Jacksonian
convulsions of right arm June
621
of liver June 541
disclosed by laparotomy June
620

Cynandrous pseudolohermaphrodism
Dec 1325

Hand hypertension of from burn
plastics in Dec 1285

Harding's closed reduction in frac-
tures of os calcis Dec 1483

Heart in agranulocytosis April 412
resuscitation of Feb 115

Hematoma retrorenal ruptured an-
eurism of abdominal aorta with
Oct 1231

Hemiplegia pathologic fracture in
Dec 1364

Hemorrhage cerebral in intracranial
arteriovenous aneurysm Oct
1148

gastro-intestinal chronic appendi-
citis as probable cause Feb
10

diaphragmatic false with dilatation
of cardia and esophagus
Aug 900

epigastric Aug 869 880

femoral Aug 869 879
of bladder Aug 877

following appendectomy Aug
872

inguinal June 509

direct June 519

in infant Aug 860 870

indirect June 511

modified Bassini operation June
511

into umbilical cord Aug 808

postoperative Aug 80 872 874

strangulated due to ruptured ap-
pendix April 315

Hely Groves reconstruction of an-
terior crucial ligament June 577

Hip dislocation of congenital in-
lateral Feb 52

reconstruction shelf operation
for Feb 40

old traumatic Feb 44

fracture of intracapsular Feb 33

tuberculosis of arthrodesis in
Aug 834

complicated by pulmonary tu-
berculosis treated by osteoto-
my and arthrodesis Feb 58

Homes glands June 524

Hormone, vagus, acetylcholine as, Feb., 119
 Horner's syndrome in diverticulosis of esophagus, Dec., 1259
 Hour-glass stomach due to ulcer of lesser curvature, Oct., 1165
 Hunt

Impaction, fecal, due to Meckel's diverticulum, April, 368
 Incision, S-shaped, in surgery of gall-bladder, April, 176
 Induction anesthesia, sodium amytal as, 971

su

large infected kidney, Jan., 40
 symptomatology, April, 383

Hyperextension of hand and from burn, plastics in, Dec.,

Hypernephroma, metastatic, logic fractures due to, Dec., 1

Hyperparathyroidism, pathology in, Dec., 1369

Hyperplasia of breast, massive, Kruekenberg tumor, Dec., 1271

Hyperthyroidism, goiter with, analysis of 100 consecutive thyroidectomies for, April, 265
 preoperative study and preparation, April, 267
 with mental symptoms, June, 644

Hypopharynx, fibrosarcoma of, Feb., 98

Hypospadias, balanic type, April 280
 extensive, operative treatment, April, 265

Mayo's operation, April, 282
 penile type, April, 280
 perineal type, April, 280
 Thompson's operation, April, 281

Hysterectomy, chemical, Feb., 155
 Mayo's vaginal, for complete prolapse of uterus, Oct., 1216
 Ward's modification, Oct., 1217
 under spinal anesthesia, June, 585

Intercostal, degeneration of, differentiation, April, 421

strangulated, due to ruptured appendix, April, 375

Injections of mercury for study of extremities, Feb., 159
 of paraffin in lateral cervical fistula, April, 351

Intercostal neuralgia simulating acute intra-abdominal catastrophe, Dec., 1329

Intervertebral disk, chondroma of, April, 254

Intestinal anastomoses, Kerr's, Dec., 1399-1401
 obstruction from carcinoma, cecostomy, Mikulicz operation, and enterostomy in, Aug., 709
 from enterogenous cyst of ileum in infant, Aug., 713
 high, Oct., 1001
 Meckel's diverticulum causing, April, 369
 tumors, Dec., 1389

Intestine, pseudocancer of, Oct., 1065
 small, acute intussusception of, due to polyp, Dec., 1407
 carcinoma of secondary anemia associated with, Feb., 26
 - ar fracture of hip, Feb., 33
 pressure, control of, in spinal surgery, Dec., 1427
 transtentorial approach, 127

Intramedullary tumor of spinal cord April 248

Intrapleural operations cerebral air embolism during Dec 1266 coronary air embolism in Dec 1265 paradoxical breathing in Dec 1268

Intrathoracic goiter April 313 June 643 Aug, 695 classification April 313 masked total April 314 partial April 313

Jones method of stretching in Volkmann's ischemic contracture Feb 52 operation for carcinoma of rectum Dec, 1246

KELLER multiple stage operation in chronic empyema Dec 1293 Kelly's operation for dislocated peroneal tendons Dec 1482 keloid of neck surgical diathermy for Feb, 95

¹⁴⁰
Jones method of stretching in
Feb 52

Ischorectal abscess metastatic subhepatic abscess following Oct 1069

Jacksonian convulsions of right arm caused by cortical tumor gumma June 621

Jackson's esophagoscopy in one stage operation for diverticulosis of esophagus Dec 1249 1261

Jaundice acholic Dec 1273 cholecystostomy for gallstones associated with Aug 886

obstructive chronic cessation of biliary function of liver from following cholecystectomy Dec 1273

preparation of patient with for operation on biliary tract Aug 885

Jaw fibro-osteochondroma of Feb 109

lower complicated fractures of Dec 1411

¹⁴⁰
summary of question April 383

adenoma of malignant Feb 16

carcinoma of atypical Oct 1151

fever as symptom Oct 1155

following nephropexy Oct 1156

large with few symptoms Oct 1160

cortical abscesses of multiple associated with chronic glomerulonephritis and renal tuberculosis Feb 20

disseminate aberrant renal vessels causing Oct 983

in agranulocytosis April 413

large infected with hydronephrosis probably congenital Feb 18

left carbuncle of resection of upper third in June 457

lesions of Feb 16

pelvis spontaneous rupture of Oct 969

Kienboeck's disease of carpal scaphoid pathologic fracture in Dec 1359

knee joint anterior crucial ligament reconstruction of June 577

tuberculosis of arthrosis in Aug 823

reconstruction of anterior crucial ligament June 579

Krukenberg tumor with massive hyperplasia of breast, *Dec.*, 1271
 Küttmell's disease, pathologic fracture in, *Dec.*, 1359

LABAT technic for spinal anesthesia, essential elements of, *June*, 680
 Lane plate, use of, bone grafting for delayed union following, *Feb.*, 56
 Laryngeal nerve, superior, external branch, *June*, 506
 injury in thyroidectomy, *Oct.*, 1084
 internal laryngeal branch, *June*, 503
 resection of, for advanced tuberculosis of larynx, *June*, 503
 Larynx, tuberculosis of, advanced, resection of superior laryngeal nerve *Dec.*, 1359

Lerche's operation in persistent parotid fistulae, *Oct.*, 1055
 Leukemia, agranulocytosis and, differentiation, *April*, 421
 Ligament, crucial, of knee joint, reconstruction of, *June*, 577
 Ligation of both femoral artery and vein in thrombo-angiitis obliterans, *April*, 11
 Lip,
 sit
 Lipc
 Lith
 Live

ce,
 from chronic obstructive jaundice following cholecystectomy, *Dec.*, 1273
 gumma of, *June*, 541
 disclosed by laparotomy, *June*, 620
 in agranulocytosis, *April*, 412
 Lockhart-Mummery operation for carcinoma of rectum, *Dec.*, 1247
 Lumbar spine, fractures of, treatment *June*, 602
 Lung, abscess of, *Oct.*, 1135
 Lung, abscess of, and empyema in child six weeks old, *June*, 451
 left upper lobe, thoracotomy and drainage in, *June*, 460
 gridiron, *Oct.*, 1024
 in agranulocytosis *April*, 407
 tuberculosis of See *Tuberculosis, pulmonary*
 Lymph nodes in agranulocytosis, *April*, 413
 Lymphangioma of forearm compared with periosteal sarcoma of forearm, *Aug.*, 731
 Lymphatic system of rectum in relation to surgery for cancer, *Dec.*, 1240
 Lymphatics, infection of, unusual manifestations, *Oct.*, 1059

MALARIA, splenomegaly, splenectomy, *Dec.*, 1359

Malunion following osteotomy and use of Lane plate, bone grafting for, *Feb.*, 56
 Mandible, fibro-osteochondroma of, *Feb.*, 109
 fractures of, *Dec.*, 1411 See also *Fractures of mandible*
 Mastoid operation, radical sigmoid

Malunion following osteotomy and use of Lane plate, bone grafting for, *Feb.*, 56
 Mandible, fibro-osteochondroma of, *Feb.*, 109
 fractures of, *Dec.*, 1411 See also *Fractures of mandible*
 Mastoid operation, radical sigmoid

for hypospadias *April*, 10-
 vaginal by stereotaxy for complete prolapse of uterus, *Oct.*, 1216
 Ward's modification, *Oct.*, 1217
 under spinal anesthesia, *June*, 585
 McArthur's anchored tube method of repairing hepatic duct, *April*, 337
 paraffin injection in lateral cervical fistula, *April*, 351

Osteochondritis deformans juvenilis
coxæ, pathologic fracture in,
Dec, 1359
syphilitic, *June*, 568

Osteochondroma of left gluteal region,
Oct, 1223

Osteogenesis imperfecta, pathologic fractures in, *June*, 565; *Dec*, 1370

Osteogenic sarcoma in osteitis deformans, *Aug*, 851
pathologic fractures in, *June*, 571, *Dec*, 1344

Osteomalacia, Paget's disease and, differentiation, *April*, 404
pathologic fracture in, *Dec*, 1366

Osteomyelitis acute suppurative, *Dec*, 1505
of frontal bone, brain abscess from, *Aug*, 889
of jaw, *Feb*, 96
of tibia, chronic, with pathologic fracture, *June*, 559
pathologic fractures in, *June*, 569, *Dec*, 1351
subacute, and endothelioma of

Paget's disease of bone, osteogenic sarcoma in, *Aug*, 851
osteomalacia and, differentiation, *April*, 404
pathologic fractures in, *June*, 567, 568, *Dec*, 1356
syphilis of bone and, differentiation, *April*, 404
von Recklinghausen's disease and, differentiation, *April*, 404

Pancreas, aberrant, *June*, 483
accessorium, *June*, 484
annular, *June*, 484
anomalies of, types, *June*, 484
divisum, *June*, 484
embryology, *June*, 483
minus, *June*, 484

Pancreatitis, acute nonhemorrhagic, *Oct*, 1031
complicating gallbladder disease, *Oct*, 1033

Pankow's operation for retrodisplacement of uterus, *June*, 471

Papillary nevi of face, multiple pig-

tumors of, pseudomyxoma peritonei secondary to, *Feb*, 61

Oxygen and ethylene anesthesia, *Oct*, 1032

PAGET's disease of bone, *A*
acromegaly and, *April*, 404

Parot's disease, *June*, 568
Pathologic fractures, *June*, 565, *Dec*, 1335 See also *Fractures, pathologic*
Pauchet closure of colostomy, *April*, 259

P

necrosis
333
1 follow-

The following list of topics is

Lemniscus altitudo *plasty* 101
tomy in Dec 1377

Peroneal tendons dislocated Kelly's
operation for Dec 1482

Persimmon jejunal obstruction caused
by Oct 1079

Phlebitis bilateral sigmoid sinus
cause of general sepsis Feb 77

Phrenico-exarctesis in pulmonary
tuberculosis June 490

Physiotherapy in fractures of spine

Pi

Pigmented mole of face Feb 101 103

Piles Dec 1489

Placenta manual removal thrombo
phlebitis of both legs following
Aug 729

Plaster cast method of application in
fracture of cervical vertebra April
329

Plastic reconstruction of upper lip and
cheek Feb 92

surgery in hyperextension of hand
and fingers from burn Dec
1285

Position Trendelenburg for spinal
anesthesia June 673

Posterior fossa tumors of transtentorial
approach in Dec 1427 1433
1139

Postoperative excision June 543
hernia Aug 870 872 874
treatment of abdominal actinomycosis
Feb 171

Potts fracture fractures of both
malleoli distinguished from Feb
56

Pregnancy abdominal after cesarean
section for eclampsia Aug 733

Ward's modification
Oct 1217

in elderly women Oct 1207

Prostatic bar June 524

Proteolytic test of bone marrow in

Pseudomyxoma peritonei of ovarian
cysts Feb 61

radical mastoid operation Feb
86

surgery spinal anesthesia in June
496

tuberculosis multiple intercostal
neurectomy for June 500

phrenico-exarctesis in June 490

surgery in selected types June
489

Purpura thrombocytopenic splen
ectomy in effects and results June
429

Pyelography uroselectan in June
411

RACHITIS pathologic fractures in Dec
1368

Radio ulnar joint infection of April
229

Radium application in hyperplastic
frontal sinusitis effects Feb 87

for temporary hemostasis in large
uterine fibroid Aug 725

in carcinoma of cervix uterus in
mediate response Feb 131

of rectum Dec 1247

Rammstedt operation in congenital
pelvic stenosis April 186

Osteochondritis deformans juvenilis
coxæ, pathologic fracture in,
Dec, 1359
syphilitic, *June*, 568
Osteochondroma of left gluteal region,
Oct, 1223
Osteogenesis imperfecta, pathologic
fractures in, *June*, 565; *Dec*, 1370
Osteogenic sarcoma in osteitis de-
formans, *Aug*, 851
pathologic fractures in, *June*,
571, *Dec*, 1344
Osteomalacia, Paget's disease and,
differentiation, *April*, 404
pathologic fracture in, *Dec*, 1366
Osteomyelitis, acute suppurative,
Dec, 1505

Dec, 1351
subacute, and endothelioma of
lower end of femur, *Feb*, 35
syphilitic, of ulna, *June*, 617
tuberculous, pathologic fracture in,
Dec, 1353
Osteoporosis of disuse, pathologic
fracture in, *Dec*, 1365
Osteosclerosis generalisata, pathologic
fracture in, *Dec*, 1373
Osteotomy and arthrodesis in tuber-

Paget's disease of bone, osteogenic sar-
coma in, *Aug*, 851
osteomalacia and, differentia-
tion, *April*, 404
pathologic fractures in, *June*,
567, 568; *Dec*, 1356
syphilis of bone and, differen-
tiation, *April*, 404
von Recklinghausen's disease
and, differentiation, *April*,
404
Pancreas, aberrant, *June*, 483
accessorium, *June*, 484
annular, *June*, 484
anomalies of, types, *June*, 484
divisum, *June*, 484
embryology, *June*, 483

hemorrhagic,
" bladder dis-
" for retrodis-
placement of uterus, *June*, 471
Papillary nevi of face, multiple pig-
mented, *Feb*, 101
Paradoxical breathing in intrapleural
operations, *Dec*, 1268
Paraffin injection in lateral cervical
fistula, *April*, 351
Paralysis, infantile, pathologic frac-
ture in, *Dec*, 1365
Paraplegia, spastic, in circumscribed
arachnoiditis, *April*, 242
" cerebral, *April*,

PAGET'S disease of bone, *April*, 390
acromegaly and, differentiation
April, 404

Peanut in bronchus, *June*, 626
Pearl-workers' disease, *Dec*, 1374
Pellagra after jejunoostomy for irre-
movable lesion of fundus of stom-
ach, *Feb*, 29
" necrosis,
" 333
" follow-

Septicemia acute fulminating associated with otitis media Feb 77
agranulocytosis and differentiation April 421
Shell operation for congenital dislocation of left hip Feb 40
Shock following removal of gauze drain after cholecystectomy, Aug 933
pleural Dec 1266
Sigmoid colon benign obstruction of April 343
carcinoma of Dec 1389 1394
Pauchet closure after colostomy April 259
pseudocancer of Oct 1065
sinus injury to during radical mastoid operation delayed pulmonary infarct following Feb 86
Phlebitis bilateral as cause of general sepsis Feb 77
Sinus phlebitis sigmoid bilateral as cause of general sepsis Feb 77
sigmoid injury to during radical mastoid operation delayed pulmonary infarct following Feb 86
Sinusitis nasal accessory chronic in sections of June 663
Sinusitis chronic June 663
allergy as cause June 663
avitaminosis as cause June 663
endocrine imbalance as cause June 663
ethmoiditis in June 663
etiology June 663
prognosis June 668
results of operation June 670
sequences and complications June 663
symptoms June 664
treatment June 668
frontal hyperplastic radium application in effect Feb 87
Skeletal carcinomatous secondary pathologic fractures in June 569
Dec 1243
Skin grafting for complete avulsion of scalp Aug 119
in hyperextensio of hand and fingers from burn Dec 1285
Skull extradural dermoid cyst in parietal region Oct 1181
Slipping epiphysis of head of femur Feb 38
Small joint infections in adults Apr 225
Smith's modification of Ille Croves reconstruction of anterior crucial ligament June 57

Sodium amytal as induction anesthesia Oct 971
Spastic paraplegia in circumscribed arachnoiditis April 242
in extradural sarcoma April 245
Sphincterismus anal chronic as cause of constipation Dec 1319
Spina bifida pathologic fracture in Dec 1364
Spinal anesthesia Aug 943 Dec 1511 1519
ephedrine contraindicated in June 674
for upper abdominal operations Dec 1511 1519
for vaginal hysterectomy June 585
in pulmonary surgery June 496
Latat technic essential elements of June 680
methods of inducing June 678
trend of June 671
Frendelenburg position for June 673
cord cervical meningioma of April 239
neurofibroma of April 233
circumscribed trachomatitis of April 242
compression fractures Aug 775
extradural sarcoma of April 245
intramedullary tumor of April 248
tumors of April 234
unusual Feb 131
Spine cervical fracture of method of applying plaster cast in April 32
fractures of June 593 Oct 1181
case reports June 604
diagnosis June 591
disability factor in June 604
gait in June 596
mechanical support in June 607
mechanism of June 595
operative treatment June 603
physiotherapy in June 602
treatment June 598
Spinocaine for spinal anesthesia Dec 1520
Splanchnic anesthesia for upper ab

in Cushing's disease effects and results June 435
in miliary splenomegaly effects and results June 432

Raynaud's disease, thrombo-angiitis
first diagnosed as, Oct., 1119
Reconstruction of anterior crucial
ligament of knee joint, June, 577
of bile passages, Aug., 929
shelf operation for congenital dis-
location of left hip, Feb., 40
Rectovaginal fistula and vesicovaginal
fistula, operation for, on same pa-
tient, June, 689
Rectum, carcinoma of, Dec., 1235,
1391, 1392
colostomy in, Dec., 1239
constipation and diarrhea in,
Dec., 1236
Jones' operation, Dec., 1246
Kraske's operation, Dec., 1242
Lockhart-Mummery operation,
Dec., 1247
lymphatics of rectum and, Dec.,
1240
Mao's operation, Dec., 1247
Miles' operation, Dec., 1245
radium treatment, Dec., 1247
treatment, Dec., 1239
types, Dec., 1237
common surgical diseases of, Dec.,
1489
lymphatics of, in relation to surgery
for cancer, Dec., 1240
prolapse of, D'Espine's alcohol in-
jections in, Dec., 1497
in children, Dec., 1496
Recurrent nerve injury in thyroidec-
tomy, Oct., 1083
Reflex, epiglottic, disturbance of, by
thyroidectomy, Oct., 1084
Re
Re

Rupture of viscus in abdominal in-
jury, April, 265
spontaneous, of renal pelvis, Oct.,
969
traumatic, of urinary bladder with
complicating fractures, Oct., 995
Ruptured aneurysm of abdominal
aorta with left retrorenal hemato-
ma, Oct., 1231

SICKLETON, esophageal, in cardio-
spasm, Aug., 901
Sacro-iliac joint, tuberculosis of, ar-
throdesis in, Aug., 834
Safety pin in duodenum, Dec., 1239
Salpingitis and necrosis of ileum with
pelvic inflammatory disease, April,
333
Sarcoma, extradural, of spinal cord,
April, 245
graft-cell, of bone, pathologic frac-
tures in, June, 570
of bone, pathologic fractures in,
Dec., 1344
of buttock, aneurysm of sciatic
artery simulating, Aug., 763
of rib, April, 210
osteogenic, in osteitis deformans,
Aug., 851
pathologic fracture in, June, 571
Dec., 1344
periosteal, of forearm compared
with lymphangioma of forearm,
Aug., 763
scalp avulsion of, complete, skin
grafting for, Aug., 719

Resuscitation, cardiac, Dec., 1110
Retrobulbar gliosarcoma, Aug., 772
Retrodisplacement of uterus, Pan-
kow's operation June, 471
Retrorenal hematoma, ruptured an-
eurysm of abdominal aorta with,
Oct., 1231

214
Schultz's theory of etiology of agranu-
locytosis, April, 418
Sciatic artery, aneurysm of, simulating
sarcoma of buttocks, Aug., 763
Scorbutus, pathologic fracture in,
Dec., 1369

Roentgenographic technic for en-
cephalography, Dec., 1466
for ventriculography, Dec., 1465

endothelial sinus phlebitis, Feb., 81
septate vagina with double cervix
and double uterus, Oct., 1041

Thoracic operations coronary air embolism in Dec 1265 paradoxical breathing in Dec 1268 wall tumor of April, 213 Thoracotomy and drainage in abscess of left upper pulmonary lobe, June 460 Thromboangiitis obliterans April 281 Oct 1119 case first diagnosed as Raynaud's disease Oct 1119 ligation of both femoral arteries and vein in April 282 mercury injections in extremities in Feb 159 Thrombocytopenic purpura splenectomy in effects and results June 429 Thrombophlebitis of both legs following manual removal of placenta Aug 729 Thrombosis coronary simulating acute surgical condition of abdomen April 351 Thyroid cases June 630 gland carcinoma of Oct 1201 malignant disease of June 649 tumor metastatic pathologic fractures due to Dec 1348 Thyroidectomy Oct 1081 amount of tissue to be left Oct 1096 anesthetic for Oct 1081 disturbance of epiglottic reflex by Oct 1084 for goiter with hyperthyroidism analysis of 100 consecutive cases April 267 hemorrhage in Oct 1082 injuries to trachea in Oct 1084 mortality in Oct 1097 nerve injuries in Oct 1093 parathyroids in Oct 1086 technique of Oct 1081 1087 tetany from Oct 1086 Thyrotoxicosis of Kocher April 313 Tibia osteomyelitis of chronic with pathologic fracture June 559 Tibial tubercle epiphysitis of pathologic fracture in Dec 1351 Tonsil faecal normal giant spontaneous bleeding from Feb 85 Toxic goiter with mental symptoms June 644 Trachea injuries to in thyroidectomy Oct 1084 Transfusions blood in agranulocytosis April 422 Transplantation ureteral for exstrophy of bladder Feb 1 three stage operation Feb 3 Transtentorial approach in tumors of posterior fossa Dec 1427 1433 1438 Transvesical operation suprapubic for vesicovaginal fistula June 683 Traumatic bronchobiliary fistula Oct 1109 emphysema Oct 965 myositis abdominalis Oct 967 rupture of urinary bladder with complicating fractures Oct 993 Trench foot gas bacillus infection following Aug 794 Trendelenburg position for spinal anesthesia June 673 Tule flap for repair of scarred and ulcerated neck after irradiation Feb 89 Tuberculosis of ankle arthrodesis in Aug 823 of hip arthrodesis in Aug 834 complicated by pulmonary tuberculosis treated by osteotomy and arthrodesis Feb 58 of joints arthrodesis in Aug 823 of knee arthrodesis in Aug 831 of larynx advanced resection of superior laryngeal nerve for June 503 of sacroiliac joint arthrodesis in Aug 838 pulmonary multiple intercostal neurectomy for June 500 phrenico-exaeresis in June 490 surgery in selected types June 489 Tuberculous osteomyelitis pathologic fracture in Dec 1353 Tumors (rawitz metastatic pathologic fractures due to Dec 1347 intestinal Dec 1389 intracranial transtentorial approach in Dec 1427 Krukenberg with massive hyperplasia of breast Dec 1271 of bone pathologic fractures in June 570 of brain Oct 1171 encephalography in Dec 1461 in posterior fossa transtentorial approach Dec 1427 ventriculography in Dec 1461 of cerebellopontile angle transtentorial approach Dec 1429 1433 1438 of chest wall April 213

Splenectomy in primary pernicious anemia, *Dec.*, 1377
 in splenic anemia, effects and results, *June*, 433
 with yellowish-brown nodules in spleen, *June*, 437
 in thrombocytopenic purpura, effects and results, *June*, 429
 in von Jaksch's anemia, effects and results, *June*, 436
 Splenic anemia, splenectomy in, effects and results, *June*, 433
 with - - - - -

Subastragalar arthrodesis in fractures of os calcis, *Dec.*, 1480
 Subcervical glands, *June*, 524
 Subclavian aneurysm, *Oct.*, 973
 Subcortical mastectomy, estimation of, *June*, 653
 Subglenoid dislocation, anterior, with fracture of greater tuberosity of humerus, *June*, 549
 Subhepatic abscess, metastatic, subsequent to ischiorectal abscess, *Oct.*, 1069
 - - - - -

Splenomegaly
 - - - - -

Spondylitis, traumatic, fracture in, *Dec.*, 1359
 Spongioblastoma, *April*, 235
 Spontaneous fractures

Tumors, pathologic

rupture of renal pelvis, *Oct.* 969
 S-shaped incision in surgery of gall-bladder, *April*, 175
 Stenosis, pyloric, congenital, *April*, 183
 Rammstedt operation in, *April*, 186

Sternum, rhythmic compression of, for resuscitation of heart, *Feb.*, 116

Stomach, adenomatous polyps of, *Feb.*, 23
 benign tumors of, *Feb.*, 23

fundus, irremovable lesion of, pelagra after jejunostomy for, *Feb.*, 28

hour-glass, due to ulcer of lesser curvature, *Oct.*, 1165
 tumors of, benign, *Oct.* 1073
 ulcer of, hour-glass stomach in, *Oct.*, 1165

Stone. *See Calculus*

ephedrine contraindicated in, *June*, 674
 - - - - -

Subastragalar arthrodesis in fractures of os calcis, *Dec.*, 1480
 Subcervical glands, *June*, 524
 Subclavian aneurysm, *Oct.*, 973
 Subcortical mastectomy, estimation of, *June*, 653
 Subglenoid dislocation, anterior, with fracture of greater tuberosity of humerus, *June*, 549
 Subhepatic abscess, metastatic, subsequent to ischiorectal abscess, *Oct.*, 1069
 - - - - -

Syndrome, Brown-Séquard, *April*, 251
 Frou, *April*, 251
 Horner's, in diverticulosis of esophagus *Dec.*, 1259
 Syphilis of brain with Jacksonian convulsions of right arm, *June*, 631
 of leg, tertiary, contrasted with elephantiasis, *Aug.*, 772
 of liver disclosed by laparotomy, *June*, 620
 pathologic fracture in, *June*, 568, *Dec.*, 1352
 rôle of, in three surgical cases, *June*, 617
 Syphilitic osteochondritis, *June*, 568
 osteomycetis of ulna, *June*, 617
 Syringomyelia pathologic fracture in, *June*, 568 *Dec.*, 1363

TIBIA dorsalis, pathologic fractures *June* 568, *Dec.*, 1362

scaphoid, epiphysitis of pathologic fracture in, *Dec.* 1359
 pictures of, *Dec.*, 1477 1485
 undescended, double *April*, 193

Bevan's operation, *April* 193
 Tetany from thyroidectomy, *Oct.*, 1066

method of spinal anesthesia in pulmonary surgery, 96
 for hypospadias, *April*,

<p>Tumors of conus medullaris and cauda equina, April, 251</p> <p>of gastro-intestinal tract, unusual, Feb., 23</p> <p>of ovary, pseudomyxoma peritonei secondary to, Feb., 61</p> <p>of posterior fossa, transtent approach in, Dec., 1427, 1438</p> <p>of spinal cord, April, 233</p> <p> extradural, April, 233</p> <p> intramedullary, " "</p> <p> unusual, Feb., 13</p> <p>of stomach, benign, 1073</p> <p>Typhoid fever, agranulocytosis and, differentiation, April, 421</p> <p>Ulcer, duodenal, hemorrhage in, management, Aug., 799</p> <p>indications for surgery, Aug., 799</p> <p>perforated, Aug., 703</p> <p> management, Aug., 799</p> <p>posterior gastro-enterostomy for, Aug., 802</p> <p>pyloroplasty for, Aug., 801</p> <p>treatment, medical vs surgical, Aug., 797</p> <p> where medical treatment has failed, Aug., 800</p> <p>Gastric, excision of, combined with posterior gastro-enterostomy, Feb., 14</p> <p>hour-glass stomach in, Oct., 1165</p> <p>Ulceration and scarring of neck after irradiation, tube flap in, Feb., 89</p> <p>Ulcerative arteritis complicating ul-</p>	<p>Ureterography, uroselectan in, June, 441</p> <p>Ureterotomy, vaginal, for ureteral calculus, June, 533</p> <p>Urethritis, chronic, granular, and</p> <p> and septate vagina, Oct., 1041</p> <p>fibroids of, radium for temporary hemostasis in, Aug., 725</p> <p>prolapse of, complete, Mayo's vaginal hysterectomy for, Oct., 1216</p> <p> Ward's modification, Oct., 1217</p> <p> in elderly women Oct., 1207</p> <p>retrodisplacement of, Pankow's operation, June, 471</p> <p>Vagina, septate, with double cervix and double uterus, Oct., 1041</p> <p>Vaginal fistula in dermoid cysts of ovary, Feb., 151</p> <p>hysterectomy, Mayo's, for complete prolapse of uterus, Oct., 1216</p> <p> Ward's modification, Oct., 1217</p> <p>under spinal anesthesia June, 585</p> <p> ureteral calculus, as, Feb.,</p> <p>Vertebra, cervical, fracture of, method of application of plaster cast, April, 329</p> <p>Vesical neck obstruction, June, 523</p> <p> Collings' operation, June, 528</p> <p>etiology June, 524</p>
--	---

Vesicovaginal fistula using the supra
pubic transvesical operation for
June 683

Von Recklinghausen's disease of bone
Paget's disease and differentiation
April 401

THE
SURGICAL CLINICS
OF
NORTH AMERICA

VOLUME 10, 1930
WITH 608 ILLUSTRATIONS

PHILADELPHIA AND LONDON
W. B. SAUNDERS COMPANY

Copyright 1930 W. B. SAUNDERS COMPANY. ALL RIGHTS RESERVED.
PUBLISHED BI-MONTHLY (TEN NUMBERS A YEAR) BY W. B. SAUNDERS COMPANY, 1717 WASHINGTON
SQUARE, PHILADELPHIA.

MADE IN U. S. A.



CONTENTS OF VOLUME 10

February 1930

MAYO CLINIC NUMBER

	PAGE
Charles H. Mayo and Claude F. Dixon LEFTEAL TRANSPLANTATION FOR EXSTROPHY OF THE BLADDER	1
E. Starr Judd, James M. Marshall and Shattuck W. Hartwell MELODIAL FISTULA GASTRO-INTESTINAL HEMORRHAGE IN A CASE OF APPENDICITIS AND A CASE OF CHRONIC CHOLECYSTITIS WITH CHOLELITHIASIS EXCISON OF GASTRIC LICER AND POSITION OF GASTROENTEROSTOMY LESION OF THE KIDNEYS	7
Donald C. Balfour and Archibald H. McIndoe LUNG TUMORS OF THE GASTRO-INTESTINAL TRACT	23
Melvin S. Henderson INTRA-ARTICULAR FRACTURE OF THE HIP. SUBACUTE OSTOMYELITIS AND ENDOTHELIOMA OF THE LOWER END OF THE FEMUR. SLIPPING EPIPHYSE OF HEAD OF LEFT FEMUR. RECON- STRUCTION SHOULDER OPERATION FOR CONGENITAL LOCATION OF THE LEFT HIP. OLD TRAUMATIC DISLOCATION OF THE LEFT HIP	33
Henry W. Meyerding Vol. 8	49
James C. Masson and Robert A. Hamrick PERITONITIS PERITONITIS OF OVARY OR Ovary. AN ANALYSIS OF THIRTY CASES	61
James C. Masson and Harold D. Taylor MUSCLE PONTANEOUS ARTERY ANEURYSM	77
Cases from the Clinic of Harold E. Lillie assisted by Henry L. Williams, Jr.	
	81
	83
	85
	86
	87
Gordon R. New SCAR AND ULTRASOUND OF THE NECK AFTER IRRA. TON RECONSTRUCTION OF THE UPPER LIP AND CHEEK. RECONSTRUCTION OF THE MUSCLE OF THE NECK IN ZOMBIET OF THE JAW. ENDOSCOPY OF THE LYMPH NODE	89
Frederick A. Fligl MELASMA PIGMENTATION OF THE FACE. PIGMENTED MELASMA OF THE FACE REFLECTIONS OF THE FACE INFLAMMATION EPILYSIS EPIGLOTTIS OF THE MANDIBLE	101
J. Markowitz and Frank C. Mann CARDIOVASCULAR REFLEXES	115
Albert C. Broders and Elizabeth Wilson KERATOMA. A LESION OFTEN MISTAKEN FOR SEBACRO-SYSTOMA	127
Harry H. Bowring THE INTRAMURAL RESINER IN THE TREATMENT OF CASES OF CARCINOMA OF THE LUNG WITH RADON	131

CONTENTS OF VOLUME 10

5

Clinic of Dr Edwin M Miller <i>Presbyterian Hospital</i>	PAGE
TWO CASES OF STRANGULATED HERNIA DUE TO RUPTURED APPENDIX OF SUPRACONDYLAR FRACTURE OF THE HUMERUS IN A CHILD	375
Clinic of Dr C B Huggins <i>Albert Merritt Billings Hospital</i>	
HYDROCEPHALUS (FOUR CASES)	383
Clinic of Dr Chester C Guy <i>Illinois Central Hospital</i>	
PACET'S DISEASE ITS DIFFERENTIATION FROM METASTATIC CARCINOMATOSIS OF BONE	399
Clinic of Drs Wilhelm C Hueper and Lester E Garrison, <i>Department of Pathology and of Surgery Loyola University School of Medicine and Mercy Hospital</i>	
AGRANULOCYTOSIS AND ITS SURGICAL ASPECT	407

June, 1930

NEW YORK NUMBER

Clinic of Drs Eugene H Pool and Roland W Hipsley <i>New York Hospital</i>	PAGE
THE EFFECTS AND RESULTS OF SPLENECTOMY IN A VARIETY OF CONDITIONS	429
Clinic of Dr Edwin Beer, <i>Mt Sinai Hospital</i>	
LEORPECTAN AS AN INTRAVENOUS PYELOGRAPH CYSTOGRAPH MEDIUM (SWICK)	441
Clinic of Dr Howard Lillenthal <i>Mt Sinai Hospital and New York Infirmary for Women and Children</i>	
I LUNG ABSCESS AND EMPYEMA IN A CHILD SIX WEEKS OLD II CAPNOPLEXY OF THE LEFT KIDNEY RESSECTION OF THE UPPER THIRD OF THE KIDNEY III A CASE OF ABSCESS OF THE LEFT UPPER PULMONARY LOBE THORACOTOMY AND DRAINAGE	451
Clinic of Dr Charles Langdon Gibson <i>First (Cornell) Surgical Division of the New York Hospital</i>	
THE DIAGNOSIS OF CHRONIC APPENDICITIS	467
Clinic of Dr Walton Martin <i>St Luke's Hospital</i>	
PREGNANCY FOLLOWING ENucleATION OF BILATERAL OVARIAN DERMOIDS AND PARKER'S OPERATION FOR RETRODISPLACEMENT OF THE UTERUS	471
Clinic of Dr Charles E Farr <i>New York Hospital</i>	
LIPOMA OF THE COLON ABERRANT PANCREAS	477 483
Clinic of Dr William Francis Moran <i>Department of Tuberculosis Metropolitan Hospital (Director of Service Dr George C Orsman Director of Surgery Dr William Francis Moran)</i>	
SURGERY IN SELECTED TYPES OF PULMONARY TUBERCULOSIS	489
Clinic of Dr Thomas H Russell <i>New York Post-Graduate Medical School and Hospital</i>	
INTRALALVULAR HEMIA	509
Clinic of Dr Winfield Scott Pugh <i>City Hospital</i>	
VERTEbral OBSTRUCTION CERVICAL CANCER ITS REMOVAL BY VAGINAL LABORATORY	523 531
Clinic of Dr Guilford S Dudley <i>Bellevue Hospital</i>	
VERTEbral NEURINOMA CYSTOMA OF THE LIVER LUMBOOPERITIVE EVACUATION INJURY LITHIASIS LARVOMYIASIS	539 541 541 545 547
Clinic of Dr Charles Murray Gray <i>Broad Street and Pan American Hospital</i>	
ANTERIOR SHOULDER DISLOCATION WITH FRACTURE OF THE GREATER TUBEROSITY OF THE HUMERUS	549
FRACTURE OF THE NECK OF THE ASTRAFALUS	553
COMPOUND FRACTURE OF THE LEG WITH FRACTURE OF THE PATELLA AND SEVERE CHRONIC OSTHEOMYELITIS OF TIBIA WITH PATHOLOGIC FRACTURE	555
LATHOLEMIC FRACTURE	559
Clinic of Dr Arthur Korda <i>Hospital for Ruptured and Crippled</i>	
RECONSTRUCTION OF THE EXTREME CRITICAL LIGAMENT OF THE KNEE JOINT	577

Winchell McK. Craig	PAGE
UNUSUAL TUMORS OF THE SPINAL CORD	161
Claude F. Dixon	
PERFORATION OF THE DUODENUM, CHRONIC INTERSTITIAL CYSTITIS AND CHRONIC GRANULAR URETHRITIS, SUBACUTE APPENDICITIS AND HYPERTHYROIDISM	157
Virgil S. Counsler	
COMPLICATIONS OF DERMOID CYSTS OF THE OVARY	151
CHEMICAL HYSTERECTOMY	155
Bayard T. Horton	
A STUDY OF THE VESSELS OF THE EXTREMITIES, BY THE INJECTION OF MERCURY	159
Frederick L. Smith	
POSTOPERATIVE TREATMENT OF ABDOMINAL ACTINOMYCOSIS	171
<hr/>	
April, 1930	CHICAGO NUMBER
<hr/>	
Clinic of Dr. Arthur Dean Bevan, <i>Presbyterian Hospital</i>	PAGE
TWO CASES OF GALLSTONE DISEASE	175
CONGENITAL PYLORIC STENOSIS	183
APPENDITIS	191
DOUBLE UNDESCENDED TESTES	191
CARCINOMA OF THE BREAST	203
Clinic of Dr. Kellogg Speed, <i>Presbyterian Hospital</i>	
TUMOR OF THE CHEST WALL	213
TWO INSTANCES OF SMALL JOINT INFECTION IN ADULTS	225
Clinic of Drs. Percival Bailey and Paul C. Bucy, <i>From the Department of Surgery University of Chicago</i>	
TUMORS OF THE SPINAL CANAL	233
Clinic of Dr. Carl B. Davis, <i>Presbyterian Hospital</i>	
PATCHET CLOSURE	239
INJURY TO THE ABDOMEN WITH AN EXPLOSION OF A VESICLE	262
Clinic of Drs. David C. Straus and Henry H. Rubin, <i>Michael Reese Hospital</i>	
ANALYSIS OF ONE HUNDRED CONSECUTIVE THYROIDECTOMIES FOR GOITER WITH HYPER-THYROIDISM	267
Clinic of Dr. Golder L. McWhorter, <i>Presbyterian Hospital</i>	
OPERATIVE TREATMENT FOR EXTENSIVE HYPOSPIADIAS	275
LIGATION OF BOTH THE FEMORAL ARTERY AND VEIN IN THROMBO-ANGITIS OBITERANS	283
REPORT OF THREE CASES	
Clinic of Dr. Gatewood, <i>Presbyterian Hospital</i>	
APPENDITIS IN OLD AGE	303
INFECTED CYST OF THE TRACHEA	309
Clinic of Dr. George M. Curtis, <i>Albert Merritt Building Hospital</i>	
INTRATHORACIC GOITER	313
Clinic	
- - -	325
- - -	329
- - -	333
- - -	337
- - -	343
- - -	347
- - -	351
Clinic of Dr. Bernard Portis, <i>Michael Reese Hospital</i>	
A CASE OF CORONARY THROMBOSIS SIMULATING AN ACUTE SURGICAL CONDITION OF THE ABDOMEN	355
REPORT OF FIVE CASES OF ELIMINATING APPENDICITIS IN CHILDREN WITH A LOW LEUKOCYTE COUNT	359
Clinic of Dr. Ralph Boerne Bettman, <i>From the Surgical Service Michael Reese Hospital</i>	
CLINIC ON MECKEL'S DIVERTICULUM	363

CONTENTS OF VOLUME 10

7

Clinic of Dr. Willis C. Campbell Dr. B. L. S. C. Campbell et al. Memphis, Tenn.	PAGE
FEUON OF TUBERCULOSIS JOINTS	823
Clinic of Dr. Alton Ochsner From the Department of Surgery Tulane Med. & School New Orleans	
THE USE OF IODIZED OIL IN THE TREATMENT OF BRONCHECTASIS	843
Clinic of Drs. Alton Ochsner and I. M. Gage From the Department of Surgery Tulane Univ. & Med. & School and Charity Hosp. of New Orleans	
OSTEOGENIC SARCOMA DEVELOPING IN OSTEOIS DEFORMANS (PAGET'S DISEASE OF THE BONE)	841
Clinic of Dr. J. M. Mason S. V. & H. H. man and the Children's Hospital Birmingham Alabama	
HERNIA	859
INTUSUSCEPTION	883
PREPARATION OF THE JAUNDIED PATIENT FOR OPERATION ON THE BILIARY TRACT CHOLECYSTOSTOMY WITH REMOVAL OF STONES FROM GALLBLADDER AND CYSTIC DUCT	885
ABSCESSES OF THE RIGHT FRONTAL LOBE OF THE BRAIN FROM OSTEOMYELITIS OF THE FRONTAL BONE ORIGINATING IN THE LEFT FEMORAL CANALS	889
Clinic of Dr. Irvin Abell S. Jo. abell and Lorraine Ky	
CARDIOPATHY	901
CARDIOPATHY IN THE OPHAGEAL SACCULATION AND DYSTROPHIC	901
DYSTROPHIC LESION OF ESOPHAGUS	905
HALLER HERNIA OF THE DIAPHRAGM WITH DILATATION OF THE CARDIA AND ESOPHAGUS	909
Clinic of Dr. R. L. Payne S. V. & H. Hospital of Norfolk & Va.	
EPIDEMIC CARCINOMA	913
Clinic of Dr. LeGrand Guerry Columbia Hospital Columbia S. C.	
RECONSTRUCTION OF THE BILE PASSAGES	929
SMOKE FOLLOWING REMOVAL OF LACTEAL DRAIN AFTER CHOLECYSTECTOMY	933
LEFT WOUND OF THE LACTEAL DRAIN. DR. ROGER G. DUGGITY, ASSOCIATE	939
ANUS AND LACRIMA	943
Clinic of Dr. G. A. Hendon Louisville City Hospital	
CURE TREATMENT OF PERITONITIS	945
LETHARGY	957

October 1930

PACIFIC COAST NUMBER

Foreword	PAGE
Clinic of Dr. Rexwold Brown C. S. Hospital San Jose California	963
TRAUMATIC EMPTY TRAUMATIC MUSCULAR SPLEEN AND ABSCESS	965
TRAUMATIC MUSCULAR SPLEEN AND ABSCESS	967
POWDER KERATINE OF RENAL TUBULE	969
SCARABAEUS INDIA AND ANTI TUBER	971
Clinic of Dr. Samuel L. Goldblick Everett Clinic Washington	
INFLAMMATION	973
Clinic of Drs. Samuel L. Goldblick and Rachel F. Hoffstadt Everett Clinic Everett Washington	
A THERAPY FOLLOWED BY CURE AND CURE FOLLOWED BY FAILURE	979
Clinic of Dr. Arthur B. Glickman Hospital of the Good Samaritan and Good Hope Hospital Los Angeles California	
ABDOMINAL VISCEROSPLENOMEGALY	981
Clinic of Drs. Walter C. Chidester and Kirk H. Prindle Mayo Hospital of Hospital of Mayo Clinic Rochester	
TRAUMATIC RENAL BLADDER WITH COMPLICATING FRACTURES	995
Clinic of Dr. Walter C. Chidester Mayo Hospital of San Mateo California	
ITALIAN VALVE AND A BLOODY VESICA	1001
Clinic of Dr. Foster K. Collins Hollywood and Los Angeles Hospital Los Angeles California	
ANUS CURE	1005

Clinic of Dr. Lillian K. P. Farber, <i>Woman's Hospital</i>	PAGE
A REPORT OF THE MAJOR OPERATION (VAGINAL HISTERECTOMY) PERFORMED ON TWO PATIENTS EACH OVER SEVENTY YEARS OF AGE AND DONE UNDER SPINAL ANESTHESIA	581
Clinic of Drs. William L. Sneed and H. Eugene Reading, <i>Fifth Avenue Hospital</i>	
FRACTURES OF THE SPINE	595
Clinic of Dr. Ira Cohen, <i>From the Service of Dr. Charles H. Elsberg, Mount Sinai Hospital</i>	
THE ROLE OF SYPHILIS IN THREE SURGICAL CASES	617
Clinic of Dr. Charles J. Imperatori, <i>New York City Hospital</i>	
NOVOCAINIC FOREIGN BODIES IN THE BRAIN	625
Clinic of Dr. Morris K. Smith, <i>From the Thyroid Clinic and Surgical Services of St. Luke's Hospital</i>	
THYROID CASES	639
Clinic of Dr. Edmonde D. Neer, <i>New York City Hospital</i>	
AN ESTIMATION OF THE SACROCTITAL MASTECTOMY	653
Clinic of Dr. Lee M. Hurd, <i>Fifth Avenue Hospital</i>	
CHRONIC INFECTION OF THE NASAL ACCESSORY SINUSES	663
Contribution by Dr. Gaston Labat, <i>New York City</i>	
THE TREND OF SCARIFICATION BLOCKS	671
Clinic of Dr. Henry G. Falk, <i>Harlem Hospital</i>	
SPRAGUE TRANSFUSION OPERATION FOR VESICOVAGINAL FISTULA	683
OPERATION FOR VESICOVAGINAL FISTULA AND RECTOVAGINAL FISTULA ON THE SAME PATIENT	689

August, 1930

SOUTHERN NUMBER

Clinic of Dr. W. D. Haggard, <i>Vanderbilt University and St. Thomas Hospitals</i>	PAGE
INTRATHORACIC GOITER	695
PERFORATED DUODENAL ULCER	703
CONTOUR FOR COMPLETE OBSTRUCTION IN RECURRING CARCINOMA OF THE DESCENDING COLON: MILESI'S OPERATION SECOND INTESTINAL OBSTRUCTION ENTEROSTOMY RECOVERY	709
ENTEROSTOMES CUT OF ILEUM CAUSING OBSTRUCTION IN AN INFANT	713
SKIN GRAFTING FOR COMPLETE AVULSION OF THE SCALP	719
Clinic of Dr. C. Jeff Miller, <i>From the Department of Gynecology Tulane University School of Medicine and the Charity Hospital, New Orleans</i>	
RADITIN AS A TEMPORARY HEMOSTATIC MEASURE IN A LARGE UTERINE FIBROID	723
THROMBOFLEBITIS OF BOTH LEGS FOLLOWING MANUAL REMOVAL OF THE PLACENTA	729
ABDOMINAL PREGNANCY AFTER CEASERIAN SECTION FOR ECLAMPSIA	733
Clinic of Dr. Barney Brooks, <i>Vanderbilt University Medical School, Nashville</i>	
ANEURYSM OF THE AXILLARY ARTERY	741
Clinic of Dr. Hubert A. Royster, <i>Rex and St. Louis Hospitals, Raleigh, N. C.</i>	
ANEURYSM OF THE BRACHIAL ARTERY: RECONSTRUCTIVE ENDO-ANEURYSMOTOMY	757
HIGH ANEURYSM OF THE SCATIUM ARTERY SIMULATING A SARCOMA OF THE BUTTOCK	763
FIBROSARCOMA OF THE ABDOMINAL WALL	769
CONTRASTING DIAGNOSES	771
Clinic of Dr. Lebon Mays, <i>From the Department of Surgery Tulane University School of Medicine and the Charity Hospital, New Orleans</i>	
GIBONACOMA PROBABLY OF RETROPERITONEAL ORIGIN	775
COMPRESSION FRACTURES OF THE SPINAL CORD	781
GAS BACILLUS INFECTION	789
Clinic of Dr. Stuart McGuire, <i>McGuire Clinic, Richmond, Virginia</i>	
MEDICAL VS. SURGICAL TREATMENT OF DUODENAL ULCER	797
Clinic of Dr. Carrington Williams, <i>McGuire Clinic, Richmond, Virginia</i>	
CONGENITAL DEFECTS OF THE ANTERIOR ABDOMINAL WALL	805
Clinic of Dr. W. Lowndes Peplé, <i>McGuire Clinic, Richmond, Virginia</i>	
RETROPERITONEAL FISTULA	811

December 1930

PHILADELPHIA NUMBER

Clinic of Dr. John B. Deaver <i>Local and Ho pital</i> A CLINICAL LECTURE ON CANCER OF THE RECTUM	PAGE 1235
Bronchoscopic and General Surgical Clinic of Drs. Chevalier Jackson and W. Wayne Babcock <i>Temple University Ho pital</i>	
DISSECTION OF THE ESOPHAGUS ONE-STAGE OPERATION WITH ESOPHAGOSCOPIC AS INSTANCE	1249 1265 1271 1273
	1279
	1285
	1287
Clinic of Dr. John H. Jopson, Dr. Norman S. Rothschild, Associate Surgeon of the <i>Adelaide Ho pital</i> <i>University of Pennsylvania</i>	
OPEN SAFETY PIN IN THE PORTION OF IP OPEN IN CHRONIC EMPYEMA TREATED BY THE MULTIPLE STAGE (KELLER) METHOD	1289 1293
CARCINOMA OF THE COLON TREATED BY THE MULCE TECHNIC	1301
Clinic of Dr. John Weston Garnett <i>Graduate Ho pital</i> <i>University of Pennsylvania</i>	
SO-CALLED "S" IN NORMAL I. R. ITIS	1309
CHRONIC ANAL SPHINCTER SPASMS AS A CAUSE OF CONSTIPATION	1319
A CASE OF GYANDER AND EUDERMATOCHITIS	1325
A CASE OF INTER-DORSAL NEURALGIA TREATING AN ACUTE INTRABDOMINAL CATAS- TRACTUS	1329
Clinic of Drs. Eddleidge L. Flanson and V. W. Murray Wright <i>University of Penn- sylvania Ho pital</i>	
PATHOLOGIC FRACTURES	1335
Clinic of Dr. George P. Muller <i>University of Pennsylvania Ho pital</i>	
SPLENECTOMY IN THE MARY TERNICIO'S ANEMIA	1377
Clinic of Dr. Edward J. Klopp <i>Service of Dr. John H. Gibbon, J. F. Morris and Penn- sylvania Ho pital</i>	
INTESTINAL TUMORS	1389
Clinic of Drs. Robert H. Ivy and Lawrence Curtis <i>From the Ho pital of the Graduate School of Med. at University of Pennsylvania</i>	
COMPLICATED FRACTURES OF THE MANDIBLE	1411
Neurological Clinic of Dr. Temple Fay <i>Temple University Ho pital</i>	
THE MANAGEMENT OF TUMORS OF THE POSTERIOR FOSSA BY THE TRANSTENTORIAL AP- PROACH	1421
Clinic of Dr. Eugene P. Pendleton <i>From the Department of Roentgenology Ho pital of the University of Pennsylvania</i>	
THE VALUE OF AND INDICATIONS FOR ENCEPHALOGRAPHY AND VENTRICULOGRAPHY WITH INJECTION OF THE TECHNIC	1466
Clinic of Dr. Edward T. Crosson <i>From the A. P. C. A. and the Hospital Ho pital</i>	
TRAUMA OF THE TALAR SCAPHOID AND OF THE OS CALCIS	1477
Clinic of Dr. Ashley P. C. Ashhurst, Dr. John W. Klopp, Clinical Assistant of the Ho pital	
THROMBOMA OF THE ABDOMINAL AORTA OF THE RETRO-RECTAL HEMORRHOIDS, PROLAPSE OF THE RECTUM, NITROGEN AND STEROL AND	1489
Clinic of Dr. Thomas J. Ryan <i>Ho pital of the University of Pennsyl- vania Ho pital</i>	
ACUTE RENAL DISEASE	1505
Clinic of Drs. L. Keeler Ferguson and John Paul North <i>From the Surgical Service of the Ho pital of the University of Pennsylvania and the Hospital Ho pital</i>	
EXPERIENCE WITH THE USE OF PLASTER AND INTRACRANIAL ANESTHESIA FOR UPPER AB- DOMINAL OPERATIONS. A STUDY OF 10 CASES	1511

Clinic of Dr. L. Eloesser, <i>Stanford Surgical Service, San Francisco Hospital</i>	PAGE
CLOSURE OF BRONCHIAL FISTULA	1011
Clinic of Dr. J. Earl Else, <i>University of Oregon Medical School</i>	
ACUTE NONTHROMBOEMBOLIC PANCREATITIS	1031
Clinic of Drs. Edgar L. Gilcrest and Thomas F. Muller, <i>University of California Hospital</i>	
TWO CASES OF SEPTATE VAGINA, DOUBLE CERVIX, AND DOUBLE UTERUS	1041
Clinic of Dr. W. B. Holden, <i>University of Oregon Medical School</i>	
CONTRASTING CLINICAL FEATURES OF ABSCESS OF LIVER AND SUBPHRENIC ABSCESS	1049
Clinic of Dr. Emilie F. Holman, <i>From the Department of Surgery, Stanford University Medical School</i>	
THE TREATMENT OF PERSISTENT PAROTID FISTULAE BY SECTION OF THE AFRICULOPOTAL NERVE. REPORT OF TWO CASES	1053
Clinic of Dr. James R. Judd, <i>Queen's Hospital Honolulu T. II</i>	
THREE UNUSUAL MANIFESTATIONS OF INFECTION OF THE LYMPHATICS	1059
Clinic of Dr. Maurice Kahn, <i>Good Samaritan Hospital Los Angeles California</i>	
ENDOCYSTIC MYOMA	1073
Clinic of Dr. Brian T. King, <i>Seattle Washington</i>	
TECHNIC OF THYROIDECTOMY	1081
Clinic of Dr. Andrew Stewart Lobingier, <i>Good Samaritan Hospital, Los Angeles, California</i>	
ACUTE OBSTRUCTION OF THE JEJUNUM CAUSED BY A FIBROUS BOLUS	1099
Clinic of Dr. Charles D. Lockwood, <i>Pasadena Hospital, Pasadena California</i>	
PLASTIC SURGERY OF THE EAR	1103
Clinic of Drs. A. O. and Ralph H. Loe, <i>Seattle Washington</i>	
BRONCHOBILIARY FISTULA	1109
Clinic of Dr. A. Aldridge Matthews, <i>St. Luke's Hospital, Spokane Washington</i>	
THROMBOANGIOTIC OBSTRUCTION	1119
Clinic of Dr. Charles E. Phillips, <i>Hollywood Hospital, Los Angeles California</i>	
ABSCESS OF THE LUNG	1133
Clinic of Dr. Frederick Leet Reichert, <i>From the Department of Surgery, Stanford University Medical School</i>	
EPILEPSY DUE TO AN ARTERIOVENOUS ANEURYSM OF THE BRAIN	1141
Clinic of Dr. A. J. Scholl, <i>St. Vincent's Hospital, Los Angeles, California</i>	
THREE CASES OF CARCINOMA OF THE KIDNEY ATYPICAL IN TYPE	1151
Clinic of Dr. Charles T. Sturgeon, <i>Good Samaritan Hospital Los Angeles California</i>	
HOUR-GLASS STOMACH DUE TO AN ULCER OF THE LESSER CURVATURE	1165
Clinic of Dr. George W. Swift, <i>Swedish Hospital Seattle Washington</i>	
TUMORS OF BRAIN	1171
EXTRADURAL DERMOID CYST OF THE LEFT PARIETAL REGION	1181
Clinic of Dr. W. A. Taylor, <i>The Taylor Richardson-Hicks Clinic Ellensburg, Washington</i>	
FRACTURES OF THE SPINE	1187
Clinic of Drs. C. G. Toland and W. P. Kroger, <i>St. Vincent's Hospital Los Angeles, California</i>	
CANCER OF THE THYROID	1191
Clinic of Dr. Raymond E. Watkins, <i>From the Department of Gynecology, University of Oregon Medical School</i>	
PROLAPSE OF UTERUS IN ELDERLY WOMEN	1207
Clinic of Drs. Alanson Weeks and G. D. Delprat, <i>Saint Luke's Hospital, San Francisco California</i>	
CASE OF OSTEOCHONDROMA OF THE LEFT GLENOID REGION. OPERATION. RECOVERY	1223
Clinic of Dr. Park Weed Willis, <i>Seattle General Hospital Seattle Washington</i>	
RECURRENT ANEURYSM OF ABDOMINAL AORTA WITH A LEFT RETROPERITONEAL HEMATOMA. SYMPTOMS SUGGESTIVE OF A RIGHT LACTEAL CALCULUS	1231

December, 1930

PHILADELPHIA NUMBER

Clinic of Dr. John B. Deaver, Lankenau Hospital A CLINICAL LECTURE ON CANCER OF THE RECTUM	PAGE 1235
Bronchoscopy and General Surgical Clinic of Drs. Chevalier Jackson and W. Wayne Babcock, Temple University Hospital	
BROCHOSCOPY	1249
GENERAL SURGICAL CLINIC	1265
CARCINOMA OF THE COLON	1271
CARCINOMA OF THE RECTUM	1273
CARCINOMA OF THE STOMACH	1279
CARCINOMA OF THE LIVER	1285
CARCINOMA OF THE PANCREAS	1287
Clinic of Dr. John H. Jopson, Dr. Norman S. Rothschild, Associate Surgeon, Graduate Hospital, University of Pennsylvania	
OPEN SATURN PIN IN POLYPSIS TORTOIS OF UTERUS	1289
CHRONIC EMPYEMA TREATED BY THE MULTIPLE STAGE (KELLER) METHOD	1293
CARCINOMA OF THE COLON TREATED BY THE MIRELIC TECHNIC	1301
TUBERCULOSIS	1309
TUBERCULOSIS	1319
TUBERCULOSIS	1325
TUBERCULOSIS	1329
Clinic of Drs. Eldridge L. Eliason and V. W. Murray Wright, University of Pennsylvania Hospital PATHOLOGIC FRACTURES	1333
Clinic of Dr. George P. Muller, University of Pennsylvania Hospital SPLENECTOMY IN PRIMARY PRINCIPLES ANEMIA	1337
Clinic of Dr. Edward J. Klopp, Service of Dr. John H. Gibbon, Jefferson and Pennsylvania Hospitals INTESTINAL TUMORS	1339
Clinic of Drs. Robert H. Ivy and Lawrence Curtis, From the Hospital of the Graduate School of Medicine, University of Pennsylvania COMPLICATED FRACTURES OF THE MANIBUR	1411
Neurological Clinic of Dr. Temple Fay, Temple University Hospital THE MANIBUR OF TUMORS OF THE INTRINSIC FOSSA BY THE TRANSTENTORIAL APPROACH	1427
Clinic of Dr. Eugene P. Pendergrass, From the Department of Radiology, Hospital of the University of Pennsylvania THE VALUE OF AND INDICATIONS FOR ELECTROGRAPHY AND VENTRICULOGRAPHY WITH DISCUSSION OF THE TECHNIC	1461
Clinic of Dr. Edward T. Crosson, Service of Dr. A. P. C. Ashurst, Episcopal Hospital FRACTURES OF THE TARSAL SCAPHOID AND OF THE OS CALCIUS	1477
Clinic of Dr. Ashley P. C. Ashurst, Dr. John W. Klopp, Clinical Assistant, Episcopal Hospital TREATMENT OF SURGICAL DEFECTS OF THE RECTUM. HEMORRHOIDS, PROLAPSE OF THE RECTUM IN CHILDREN AND FISTULA IN ANO	1489
Clinic of Dr. Thomas J. Ryan, Jefferson Hospital ACUTE SUPPURATIVE OSTEOMYELITIS	1503
Clinic of Drs. L. Kreser Ferguson and John Paul North, From the Surgical Services of Dr. F. J. Dugan, Hospital of the University of Pennsylvania and Philadelphia General Hospital EXPERIENCES WITH THE USE OF SPLENCHNIC AND SPINAL ANESTHESIA FOR UTERINE ABORTION IN MIDLATENT PHASE. A STUDY OF 140 CASES	1511
INDEX TO VOLUME 10	1529

Clinic of Dr. L. Eloesser, <i>Stanford Surgical Service, San Francisco Hospital</i>	PAGE
CLOSURE OF BRONCHIAL FISTULE	1011
Clinic of Dr. J. Earl Else, <i>University of Oregon Medical School</i>	
ACUTE NONHEMORRHAGIC PANCREATITIS	1031
Clinic of Drs. Edgar L. Gilcreest and Thomas F. Muller, <i>University of California Hospital</i>	
TWO CASES OF SEPTATE VAGINA, DOUBLE CERVIX AND DOUBLE UTERUS	1041
Clinic of Dr. W. B. Holden, <i>University of Oregon Medical School</i>	
CONTRASTING CLINICAL FEATURES OF ABSCESS OF LIVER AND SUBPHRENIC ABSCESS	1049
Clinic of Dr. Emile F. Holman, <i>From the Department of Surgery Stanford University Medical School</i>	
THE TREATMENT OF PERSISTENT FAINTED FISTULAE BY AVASCULARISATION OF THE ATRICULOTEMPORAL NERVE. REPORT OF TWO CASES	1055
Clinic of Dr. James R. Judd, <i>Queen's Hospital, Honolulu, T. H.</i>	
THREE UNUSUAL MANIFESTATIONS OF INFECTION OF THE LYMPHATICS	1059
Clinic of Dr. Maurice Kahn, <i>Good Samaritan Hospital Los Angeles California</i>	
ENDOCASTRIC MYOMA	1063
Clinic of Dr. Brian T. King, <i>Seattle Washington</i>	
TECHNIC OF THYROIDECTOMY	1061
Clinic of Dr. Andrew Stewart Lobringier, <i>Good Samaritan Hospital Los Angeles California</i>	
ACUTE OBSTRUCTION OF THE STOMACH CAUSED BY A FIBROUS BOLUS	1079
Clinic of Dr. Charles D. Lockwood, <i>Pasadena Hospital, Pasadena California</i>	
PLASTIC SURGERY OF THE EAR	1083
Clinic of Drs. A. O. and Ralph H. Loe, <i>Seattle Washington</i>	
BRONCHOBILIARY FISTULA	1089
Clinic of Dr. A. Aldridge Matthews, <i>St. Luke's Hospital, Spokane Washington</i>	
THROMBO-EMBOLIC OBSTETRIS	1119
Clinic of Dr. Charles E. Phillips, <i>Hollywood Hospital Los Angeles California</i>	
ABSCESS OF THE LUNG	1135
Clinic of Dr. Frederick Leet Reichert, <i>From the Department of Surgery, Stanford University Medical School</i>	
EPILEPSY DUE TO AN ARTERIOVENOUS ANEURYSM OF THE BRAIN	1141
Clinic of Dr. A. J. Scholl, <i>St. Vincent's Hospital Los Angeles California</i>	
THREE CASES OF CARCINOMA OF THE KIDNEY ATYPICAL IN TYPE	1151
Clinic of Dr. Charles T. Sturgeon, <i>Good Samaritan Hospital Los Angeles California</i>	
HOUR-GLASS STOMACH DUE TO AN ULCER OF THE LESSER CURVATURE	1165
Clinic of Dr. George W. Swift, <i>Swedish Hospital Seattle Washington</i>	
TUMOR OF BRAIN	1171
EXTRADURAL DERMOID CYST OF THE LEFT PARIETAL REGION	1183
Clinic of Dr. W. A. Taylor, <i>The Taylor-Richardson Hukis Clinic Ellensburg Washington</i>	
FRACTURES OF THE SPINE	1187
Clinic of Drs. C. G. Toland and W. P. Kroger, <i>St. Vincent's Hospital Los Angeles, California</i>	
CANCER OF THE THYROID	1201
Clinic of Dr. Raymond E. Watkins, <i>From the Department of Gynecology University of Oregon Medical School</i>	
PROLAPSE OF UTERUS IN ELDERLY WOMEN	1207
Clinic of Drs. Alanson Weeks and G. D. Delprat, <i>St. Luke's Hospital San Francisco, California</i>	
CASE OF OSTEOCHONDROMA OF THE LEFT GLUTEAL REGION OPERATION RECOVERY	1221
Clinic of Dr. Park Weed Willis, <i>Seattle General Hospital Seattle, Washington</i>	
REPIRED ANEURYSM OF ABDOMINAL AORTA WITH A LEFT RETROPERitoneAL HEMIATOMA SYMPTOMS PREGESTIVE OF A RIGHT LATEAL CALCULUS	1231

December, 1930

PHILADELPHIA NUMBER

Clinic of Dr. John B. Deaver <i>Lankenau Hospital</i>	PAGE
A CLINICAL LECTURE ON CANCER OF THE RECTUM	1235
Bronchoscopic and General Surgical Clinic of Drs. Chevalier Jackson and W. Wayne Babcock <i>Temple University Hospital</i>	
DIVERTICULOSIS OF THE ESOPHAGUS ONE-STAGE OPERATION WITH ESOPHAGOSCOPIC ASSISTANCE	1249
	1265
	1271
	1273
	1279
	1285
	1287
Clinic of Dr. John H. Jopson, Dr. Norman S. Rothschild Associate Surgeon <i>Graduate Hospital, University of Pennsylvania</i>	
OPEN SAFETY PIN IN FOURTH PORTION OF DUODENUM	1289
CHRONIC EMPYEMA TREATED BY THE MULTIPLE STAGE (KELLER) METHOD	1293
CARCINOMA OF THE COLON TREATED BY THE MIKULICZ TECHNIC	1301
Clinic of Dr. John Berton Garnett <i>Graduate Hospital, University of Pennsylvania</i>	
SO-CALLED SUBCRANIAL BURSITIS	1309
CHRONIC ANAL SPINDERTHEMSES AS A CAUSE OF CONSTIPATION	1319
A CASE OF LYMPHADENOSIS ERYTHRODERMOPHYDROTIS	1325
A CASE OF INTERCOSTAL NEURALGIA SIMULATING AN ACUTE INTRABDOMINAL CATAPROCTUS	1329
Clinic of Drs. Eldridge L. Ellason and V. W. Murthy Wright <i>University of Pennsylvania Hospital</i>	
PATHOLOGIC FRACTURES	1335
Clinic of Dr. George P. Muller <i>University of Pennsylvania Hospital</i>	
Splenectomy in PRIMARY PERNICIOUS ANEMIA	1377
Clinic of Dr. Edward J. Klopp Service of Dr. John H. Gibbon <i>Jefferson and Pennsylvania Hospitals</i>	
INTESTINAL TUMORS	1389
Clinic of Drs. Robert H. Ivy and Lawrence Curtis From the Hospital of the Graduate School of Medicine <i>University of Pennsylvania</i>	
COMPLICATED FRACTURES OF THE MANDIBLE	1411
Neurosurgical Clinic of Dr. Temple Fay <i>Temple University Hospital</i>	
THE MANAGEMENT OF TUMORS OF THE POSTERIOR FOSSA BY THE TRANSTENTORIAL APPROACH	1427
Clinic of Dr. Eugene P. Pendergrass From the Department of Roentgenology Hospital of the University of Pennsylvania	
THE VALUE OF AND INDICATIONS FOR ENCEPHALOGRAPHY AND VENTRICULOGRAPHY WITH DISCUSSION OF THE TECHNIC	1461
Clinic of Dr. Edward T. Crossan Service of Dr. A. P. C. Ashhurst <i>Episcopal Hospital</i>	
FRACTURES OF THE TARSAL SCAPHOID AND OF THE OS CALCIS	1477
Clinic of Dr. Astley P. C. Ashhurst Dr. John W. Klopp Clinical Assistant <i>Episcopal Hospital</i>	
THE COMMON SURGICAL DISEASES OF THE RECTUM HEMORRHOIDS PROLAPSE OF THE RECTUM IN CHILDREN AND FISTULA IN ANO	1489
Clinic of Dr. Thomas J. Ryan <i>U. S. Leprosarium Hospital</i>	
ACUTE SUPPURATIVE OSTEOMYELITIS	1505
Clinic of Drs. L. Kraeber Ferguson and John Paul North From the Surgical Services of Dr. F. L. Lissner Hospital of the University of Pennsylvania and Philadelphia General Hospital	
EXPERIENCES WITH THE USE OF SPLANCHNIC AND SPINAL ANESTHESIA FOR UPPER ABDOMINAL OPERATIONS A STUDY OF 150 CASES	1511

CONTENTS OF VOLUME 10

Clinic of Dr. L. Elbesser, <i>Stanford Surgical Service, San Francisco Hospital</i>	PAGE
CLOSURE OF BRONCHIAL FISTULA	1011
Clinic of Dr. J. Earl Else, <i>University of Oregon Medical School</i>	
ACUTE NONTHROMBOEMBOLIC PANCREATITIS	1031
Clinic of Drs. Edgar L. Gilcreest and Thomas F. Mullen, <i>University of California Hospital</i>	
TWO CASES OF SEPTATE Vagina, DOUBLE CERVIX AND DOUBLE UTERUS	1041
Clinic of Dr. W. B. Holden, <i>University of Oregon Medical School</i>	
CONTRASTING CLINICAL FEATURES OF ABSCESS OF LIVER AND SCALARIC ABSCESS	1049
Clinic of Dr. Emilie F. Holman <i>From the Department of Surgery, Stanford University Medical School</i>	
THE TREATMENT OF PERSISTENT PAROTID FISTULAE BY AVULSION OF THE ALCATLOM- PORAL NERVE - REPORT OF TWO CASES	1055
Clinic of Dr. James R. Judd <i>Queen's Hospital Honolulu, T. H.</i>	
THREE UNUSUAL MANIFESTATIONS OF INFECTION OF THE LYMPHATICS	1059
Clinic of Dr. Maurice Kahn <i>Good Samaritan Hospital, Los Angeles, California</i>	
ENDOASTRIC MOLDA	1073
Clinic of Dr. Brian T. King, <i>Seattle, Washington</i>	
TECHNIC OF TURNOVERECTOMY	1081
Clinic of Dr. Andrew Stewart Lobringier, <i>Good Samaritan Hospital, Los Angeles, California</i>	
ACUTE OBSTRUCTION OF THE JEJUNUM CAUSED BY A FIBROUS BOLUS	1099
Clinic of Dr. Charles D. Lockwood, <i>Pasadena Hospital, Pasadena, California</i>	
PLASTIC SURGERY OF THE EAR	1103
Clinic of Drs. A. O. and Ralph H. Lee <i>Seattle, Washington</i>	
BRONCHOBILIARY FISTULA	1109
Clinic of Dr. A. Aldridge Matthews, <i>St. Luke's Hospital, Spokane, Washington</i>	
THROMBO-ANGITIS OBITERANS	1119
Clinic of Dr. Charles E. Phillips, <i>Hollywood Hospital, Los Angeles, California</i>	
ABSCESS OF THE LUNG	1133
Clinic of Dr. Frederick Leet Reichert <i>From the Department of Surgery, Stanford University Medical School</i>	
EPILPSY DUE TO AN ARTERIOVENOUS ANEURYSM OF THE BRAIN	1141
Clinic of Dr. A. J. Scholl <i>St. Vincent's Hospital, Los Angeles, California</i>	
THREE CASES OF CARCINOMA OF THE KIDNEY, ATYPICAL IN TYPE	1151
Clinic of Dr. Charles T. Sturgeon, <i>Good Samaritan Hospital, Los Angeles, California</i>	
IRON-GLASS STOMACH DUE TO AN ULCER OF THE LESSER CURVATURE	1165
Clinic of Dr. George W. Swift <i>Seaside Hospital, Seattle, Washington</i>	
TUMORS OF BRAIN	1171
EXTRARENAL DERMOID CYST OF THE LEFT PARIETAL REGION	1183
Clinic of Dr. W. A. Taylor <i>The Taylor-Richardson-Huhs Clinic, Ellensburg, Washington</i>	
FRACTURES OF THE SPINE	1187
Clinic of Drs. C. G. Toland and W. P. Kroger, <i>St. Vincent's Hospital, Los Angeles, California</i>	
CANCER OF THE THYROID	1201
Clinic of Dr. Raymond E. Watkins, <i>From the Department of Gynecology, University of Oregon Medical School</i>	
PROLAPSE OF UTERUS IN ELDERLY WOMEN	1207
Clinic of Drs. Alanson Weeks and G. D. Delpat <i>Saint Luke's Hospital, San Francisco, California</i>	
CASE OF OSTEOCHONDROMA OF THE LEFT GLUTEAL REGION - OPERATION - RECOVERY	1223
Clinic of Dr. Park Weed Willis, <i>Seaside General Hospital, Seattle, Washington</i>	
RETRITED ANEURYSM OF ABDOMINAL AORTA WITH A LEFT RETROAORTAL HEMATOMA SYMPTOMS SUGGESTIVE OF A RIGHT URETERAL CALCULUS	1231

December, 1930

PHILADELPHIA NUMBER	
Clinic of Dr. John B. Deaver <i>Lankenau Hospital</i>	PAGE
A CLINICAL LECTURE ON CANCER OF THE RECTUM	1235
Bronchoscopic and General Surgical Clinic of Drs. Chevalier Jackson and W. Wayne Babcock <i>Temple University Hospital</i>	
- - - - -	1249
- - - - -	1265
- - - - -	1271
- - - - -	1273
- - - - -	1279
- - - - -	1285
- - - - -	1287
Clinic of Dr. John H. Jopson Dr. Norman S. Rothschild Associate Surgeon <i>Graduate Hospital University of Pennsylvania</i>	
OPEN SAFETY PIN IN FOURTH PORTION OF DUODENUM	1289
CHRONIC EMPYEMA TREATED BY THE MULTIPLE STAGE (KELLER) METHOD	1293
CARCINOMA OF THE COLON TREATED BY THE MIKULICK TECHNIC	1301
- - - - -	1309
- - - - -	1319
- - - - -	1325
- - - - -	1329
Clinic of Drs. Eldridge L. Ellason and V. W. Murray Wright <i>University of Pennsylvania Hospital</i>	
PATHOLOGIC FRACTURES	1335
Clinic of Dr. George P. Muller <i>University of Pennsylvania Hospital</i>	
SPLENECTOMY IN PRIMARY PERNICIOUS ANEMIA	1377
Clinic of Dr. Edward J. Klopp Service of Dr. John H. Gibbon <i>Jefferson and Pennsylvania Hospitals</i>	
INTESTINAL TUMORS	1389
Clinic of Drs. Robert H. Ivy and Lawrence Curtis <i>From the Hospital of the Graduate School of Medicine University of Pennsylvania</i>	
COMPLICATED FRACTURES OF THE MANDIBLE	1411
Neurosurgical Clinic of Dr. Temple Fay <i>Temple University Hospital</i>	
THE MANAGEMENT OF TUMORS OF THE POSTERIOR FOSSA BY THE TRANSTENTORIAL APPROACH	1421
Clinic of Dr. Eugene P. Pendergrass <i>From the Department of Radiology Hospital of the University of Pennsylvania</i>	
THE VALUE OF AND INDICATIONS FOR ENCEPHALOGRAPHY AND VENTRICULOGRAPHY WITH DISCUSSION OF THE TECHNIC	1461
Clinic of Dr. Edward T. Crossan Service of Dr. A. P. C. Ashhurst <i>Episcopal Hospital</i>	
FRACTURES OF THE TARSAL SCAPHOID AND OF THE OS CALCIS	1477
Clinic of Dr. Astley P. C. Ashhurst Dr. John W. Klopp Clinical Assistant <i>Episcopal Hospital</i>	
THREE COMMON SURGICAL DISEASES OF THE RECTUM: HEMORRHOIDS, PROLAPSE OF THE RECTUM IN CHILDREN AND FISTULA IN ANO	1489
Clinic of Dr. Thomas J. Ryan <i>Misericordia Hospital</i>	
ACUTE SUPPURATIVE OSTOMYELITIS	1505
Clinic of Drs. L. Kreer Ferguson and John Paul North <i>From the Surgical Services of Dr. F. L. Edason Hospital of the University of Pennsylvania and Philadelphia General Hospital</i>	
EXPERIENCES WITH THE USE OF SPLENCHNIC AND SPINAL ANESTHESIA FOR UPPER ABDOMINAL OPERATIONS: A STUDY OF 150 CASES	1511
INDEX TO VOLUME 10	1529

Clinic of Dr. L. E. Hoesser, Stanford Surgical Service, San Francisco Hospital		PAGE
CLOSURE OF BRONCHIAL FISTULA		1011
Clinic of Dr. J. Earl Else, University of Oregon Medical School		
ACUTE NONHEMORRHAGIC PANCREATITIS		1051
Clinic of Drs. Edgar L. Gilcreest and Thomas F. Mullen, University of California Hospital		
TWO CASES OF SEPTATE VAGINA, DOUBLE CERVIX, AND DOUBLE UTERUS		1041
Clinic of Dr. W. B. Holden, University of Oregon Medical School		
CONTRASTING CLINICAL FEATURES OF ABSCESS OF LIVER AND SUBHEPATIC ABSCESS		1049
Clinic of Dr. Emile F. Holman, From the Department of Surgery, Stanford University Medical School		
THE TREATMENT OF PERSISTENT PAROTID FISTULAS BY AVICTION OF THE ATRICULOPALMATE NERVE. REPORT OF TWO CASES		1055
Clinic of Dr. James R. Judd, Queen's Hospital, Honolulu T. H.		
THREE UNUSUAL MANIFESTATIONS OF INFECTION OF THE LYMPHATICS		1049
Clinic of Dr. Maurice Kahn, Good Samaritan Hospital, Los Angeles, California		
ENDOGASTRIC MYOMA		1053
Clinic of Dr. Brian T. King, Seattle, Washington		
TECHNIC OF THYROIDECTOMY		1081
Clinic of Dr. Andrew Stewart Lobringier, Good Samaritan Hospital, Los Angeles, California		
ACUTE OBSTRUCTION OF THE JEJENUM CAUSED BY A FIBROUS BOLUS		1099
Clinic of Dr. Charles D. Lockwood, Pasadena Hospital, Pasadena, California		
PLASTIC SURGERY OF THE EAR		1103
Clinic of Drs. A. O. and Ralph H. Loe, Seattle, Washington		
BRONCHOBILIARY FISTULA		1109
Clinic of Dr. A. Aldridge Matthews, St. Luke's Hospital, Spokane, Washington		
THROMBO-ANGITIS OBliterans		1119
Clinic of Dr. Charles E. Phillips, Hollywood Hospital, Los Angeles, California		
ABSCESS OF THE LUNG		1135
Clinic of Dr. Frederick Leet Reichert, From the Department of Surgery, Stanford University Medical School		
EPILEPSY DUE TO AN ARTERIOVENOUS ANEURYSM OF THE BRAIN		1141
Clinic of Dr. A. J. Scholl, St. Vincent's Hospital, Los Angeles, California		
THREE CASES OF CARCINOMA OF THE KIDNEY. ATYPICAL IN TYPE		1151
Clinic of Dr. Charles T. Sturgeon, Good Samaritan Hospital, Los Angeles, California		
IRON-GLASS STOMACH DUE TO AN ULCER OF THE LESSER CurvATURE		1165
Clinic of Dr. George W. Swift, Swedish Hospital, Seattle, Washington		
TISSUE OF BRAIN		1171
EXTRADURAL DERMOID CYST OF THE LEFT PARIETAL REGION		1185
Clinic of Dr. W. A. Taylor, The Taylor Richardson-Hicks Clinic, Ellensburg, Washington		
FRACTURES OF THE SPINE		1187
Clinic of Drs. C. G. Toland and W. P. Kroger, St. Vincent's Hospital, Los Angeles, California		
CANCER OF THE THYROID		1201
Clinic of Dr. Raymond E. Watkins, From the Department of Gynecology, University of Oregon Medical School		
PROLAPSE OF UTERUS IN ELDERLY WOMEN		1207
Clinic of Drs. Alanson Weeks and G. D. Delprat, Saint Luke's Hospital, San Francisco, California		
CASE OF OSTEOCHONDROMA OF THE LEFT GLUTEAL REGION. OPERATION. RECOVERY		1223
Clinic of Dr. Park Weed Willis, Seattle General Hospital, Seattle, Washington		
RETRODUCED ANEURYSM OF ABDOMINAL AORTA WITH A LEFT RETROAORTAL HEMATOMA. SYMPTOMS SUGGESTIVE OF A RIGHT UTERINE CALCULUS		1231

December 1930

PHILADELPHIA NUMBER

Clinic of Dr. John B. Deaver <i>Lankenau Hospital</i>	PAGE
A CLINICAL LECTURE ON CANCER OF THE RECTUM	1235
Bronchoscopy and General Surgical Clinic of Drs. Chevalier Jackson and W. Wayne Babcock <i>Temple University Hospital</i>	
	1249
	1264
	1271
	1273
	1279
	1285
	1287
Clinic of Dr. John H. Jopson, Dr. Norman S. Rothschild, Associate Surgeon <i>Cadwalader Hospital, University of Pennsylvania</i>	
ON A SAFETY PIN IN FOURTH PORTION OF DUODENUM	1289
CHRONIC EMPYEMA TREATED BY THE MULTIPLE STAGE (KELLES) METHOD	1293
CARCINOMA OF THE COLON TREATED BY THE MULLER TECHNIQUE	1301
Clinic of Dr. John Burton Carnett <i>Cadwalader Hospital, University of Pennsylvania</i>	
SO-CALLED STRABISMUS OF EYES	1309
CHRONIC ANAL SPINCTERUM AS A CAUSE OF CONSTIPATION	1319
A CASE OF CYANOTROPHIC (SEUDOHERMANN) HODGKIN'S	1325
A CASE OF INTRACOSTAL NEUROBLAST SIMULATING AN ACUTE INTRABDOMINAL CATAPLEXY	1329
Clinic of Drs. Fidridge L. Ellison and V. W. Murray Wright <i>University of Pennsylvania Hospital</i>	
PATHOLOGY OF FRACTURES	1335
Clinic of Dr. George P. Muller <i>University of Pennsylvania Hospital</i>	
SPLENECTOMY IN PRIMARY PERNICIOUS ANEMIA	1377
Clinic of Dr. Edward J. Klopp, Service of Dr. John H. Gibbon <i>Jaffray and Pennsylvania Hospital</i>	
INTRASINAL TUMORS	1389
Clinic of Drs. Robert H. Ivy and Lawrence Curtis, From the Hospital of the Graduate School of Medicine <i>University of Pennsylvania</i>	
COMPLICATED FRACTURES OF THE MANDIBLE	1411
Neurosurgical Clinic of Dr. Temple Fay <i>Temple University Hospital</i>	
THE MANAGEMENT OF TUMORS OF THE POSTERIOR FOSSA BY THE TRANSVENTRICAL APPROACH	1421
Clinic of Dr. Eugene P. Pendergrass, From the Department of Roentgenology, Hospital of the University of Pennsylvania	
THE VALUE OF AND INDICATIONS FOR ENCEPHALOGRAPHY AND VENTRICULOGRAPHY WITH IODINE DYES IN THE TREATMENT	1461
Clinic of Dr. Edward T. Crossan, Service of Dr. A. P. C. Akin, at Episcopal Hospital	
FRACTURES OF THE TALAR SCAPHOID AND OF THE OS CALCIS	1477
Clinic of Dr. Astley P. C. Ashurst, Jr., John W. Klopp, Clinical Assistant <i>Episcopal Hospital</i>	
TYPE COMMON IN ALL SEASONS OF THE RECTUM. HEMORRHOIDS PROLAPSE OF THE RECTUM IN CHILDREN AND FETUS	1489
Clinic of Dr. Thomas J. Ryan, Jr., Clinical Assistant <i>Episcopal Hospital</i>	
ACUTE PELVIC OSTEOMYELITIS	1505
Clinic of Drs. L. Kraemer Ferguson and John Paul North, From the Surgical Services of Dr. F. L. Ladd, at the Hospital of the University of Pennsylvania and Philadelphia General Hospital	
EXPERIENCES WITH THE USE OF SULFANILAMIC AND SPINAL ANESTHESIA FOR UPPER ABDOMINAL OPERATIONS. A STUDY OF 150 CASES	1511
INDEX TO VOLUME 10	1529



A NEW BOOK—

CHRISTOPHER'S MINOR SURGERY



book indispensable to the practicing surgeon and

He has written a new "Minor Surgery" that brings you today's improved methods of executing these procedures today's accepted drugs, today's improved instruments and refined technic. You can follow his advice with assurance

You can follow him not only with assurance, but also with ease and complete satisfaction. He gives you the technic of each procedure in rich detail. Instruments and their manipulation are described and illustrated. Preoperative care is given. Complications are foreseen and averted. Varied methods are given—medical and surgical—to help you fit the treatment to the individual case.

The Plan. The opening chapters give you a general discussion of injuries—closed wounds, foreign bodies, burns, furuncles and carbuncles, injuries by electricity, circulatory disturbances and gangrene. Then Dr. Christopher takes up individually the various regions of the body, giving separate chapters to each and telling you the proper procedures in the injuries, infections, tumors and deformities that occur.

There are over 600 illustrations—demonstrative illustrations!

By FREDERICK CHRISTOPHER, M.D., F.A.C.S. Associate in Surgery at North Western University Medical School; Attending Surgeon, Prudential Hospital, Evansville, Indiana. Octavo of 684 pages with over 600 illustrations and 405 figures. Cloth \$6.00 net.

Published by W. B. SAUNDERS COMPANY

Modern Orthopedics

CAMPBELL'S ORTHOPEDIC SURGERY



Campbell's Orthopedic Surgery is a comprehensive and practical manual of orthopedic treatment. It is the result of a lifetime of study and practice by Dr. William C. Campbell, Professor of Orthopedic Surgery at the University of Toronto. The book is divided into two main parts: the first part deals with the treatment of the various orthopedic conditions, and the second part is a detailed study of each member or part, including a detailed study of the normal.

Treatment is presented with a clarity and simplicity rarely found in books on this subject. The book is not a catalogue of methods but rather a definite detailing of the technic of those methods which Dr. Campbell has himself found of value in orthopedic practice.

There is included not only the operative interference of the knife, but also the use of mechanical methods. Here Dr. Campbell stresses in text and practice, the great importance of properly constructed and intelligently applied apparatus. The advice on after-care enables you to realize the full benefits of the treatment.

... the promise of result is
... in treatment,
... as well as

By William C. Campbell, M. D., F. A. C. S., Professor of Orthopedic Surgery, University of Toronto. Ontario volume of 350 pages, with 307 illustrations. Cloth, \$3.50 net.

Published by W. B. SAUNDERS COMPANY

